

Operative Classification of Brain Arteriovenous Malformations

A. BELTRAMELLO, P. ZAMPIERI, G.K. RICCIARDI, A. PASQUALIN, A. NICOLATO, F. SALA, E. PIOVAN, M. GEROSA

Department of Neuroradiology and Neurosurgery Verona, Italy

Key words: brain AVM, classification, treatment, scoring

The first description of brain arteriovenous malformations (AVMs) can be found in the observations of Luschka¹ and Virchow² in the mid 19th century: they were generally categorized as vascular hamartomas. It is believed that the majority of these lesions are congenital in origin, arising between three and eight weeks of gestation³⁻⁵. Morphologically, they resemble the normal anastomotic plexuses formed during the early embryogenesis of the brain vascular system. Several recent studies have revealed possible factors involved in the formation and pathogenesis of AVMs. In particular, the gene that results in the production of endothelin-1, the potent vasoconstrictor agent involved in vascular cell growth, has been found to be repressed in cerebral AVMs; this may be the possible cause of the abnormal autoregulation found in AVMs⁶.

Other agents, implicated in angiogenesis and endothelial proliferation, like the vascular endothelial growth factor, have been shown to increase and be potentially involved in the pathogenesis of AVMs⁷. AVMs usually occur in sporadic fashion in approximately 0.5-1% of the population (about 1/10 the frequency of intracranial arterial aneurysms)^{6,8}.

They are direct connections of one or more arteries to one or more draining veins, without

an intervening capillary bed with three major components: arterial feeders, nidus and venous drainage; the association with aneurysms is well documented, occurring between 6% and 20% of patients^{4,9-11}.

As knowledge regarding AVMs has progressed, classification systems have been proposed and refined^{12,13}.

Brain arteriovenous malformations are complex pathologies. Not only the origin of these lesions but also the pathophysiological significance of morphological factors is not fully understood today. In addition, the term brain AVM is commonly used to subsume different types of AV-shunting vascular brain pathologies. This complexity makes it difficult to understand or predict natural history and even more difficult to assess a therapeutic risk.

This complexity underlines the need for a "clear" classification that would be simple enough to be used worldwide and comprehensive enough to represent the full complexity of these lesions.

Classification systems of any medical disorder enhance and standardise communication, may provide insight into pathophysiology and assist in developing and controlling therapeutic strategies. To become universally accepted, a proposed classification should include estab-



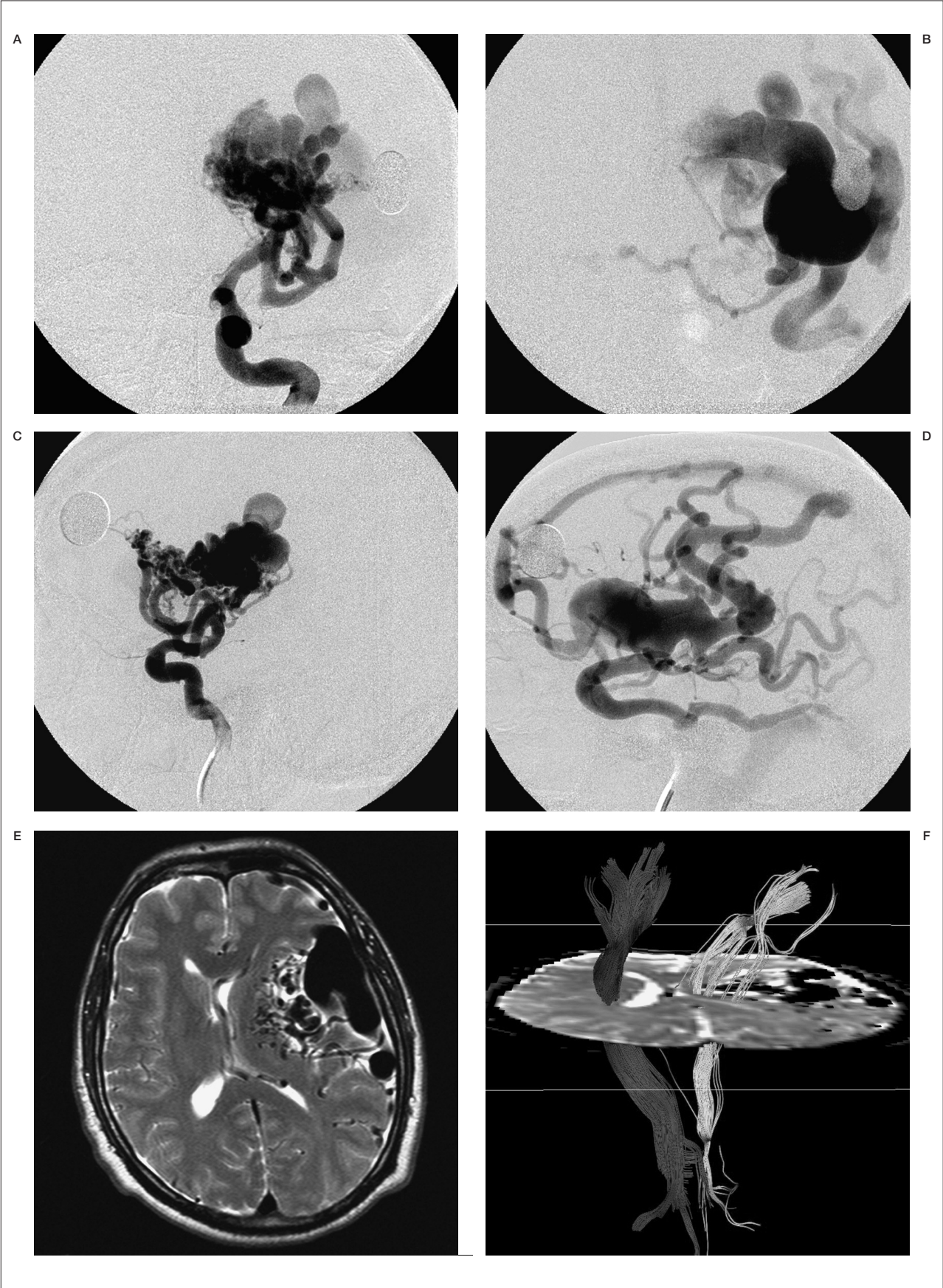

lished data, remain logical and convey information clearly.

Classification systems of AVMs have considered angioarchitectural features including size, location, number and distribution of feeding vessels, pattern of venous drainage, flow and the amount of blood steal from the surrounding brain¹⁴⁻¹⁶.

Modern DSA and MR techniques permit a better delineation of a given AVM, resulting in a more accurate classification (figures 1 and 2).

Numerous grading schemes have been proposed based on the characteristics of a given AVM, in an attempt to determine the associated risk of bleeding¹⁷. However, the available classifications are so different that comparisons between various series are extremely difficult. It is important to note that this risk is twofold: one must consider both the risk associated with the natural history and the specific features of a patient with an individual AVM and the risk associated with the specific morphology of that given AVM. After weighing up these factors, the specialist can recommend the best treatment option (surgical, endovascular or radiosurgical) to the patient, tailored to his case.

As far as natural history is concerned, intracranial haemorrhage is the most feared and common presentation (65% of cases)¹⁸ to be faced in the management of the patient. To sum up, the risk for intracranial hemorrhage due to an AVM is about 3% per year^{19,20} with a mortality and major morbidity rate of less than 30%. Other authors report lower morbidity/mortality rates²¹; the lifetime calculated risk of haemorrhage is 105 minus the patient's age in years²².

According to most authors features predicting haemorrhage are a history of bleeding^{19,23-26} and a series of angioarchitectural patterns: a single draining vein^{10,27,28}, especially if deep (basal ganglia and posterior fossa); diffuse AVM nidus¹⁰; the recognition of intranidal aneurysms^{31,32} and arterial supply via perforators³³.

In our institution, we use a so-called brain AVM Cumulative Score, made up of the sum of

Table 1A,B **Brain AVMs intention to treat score (ITS: 0-12)**

A) Patient Features (0-6)

		Score
Age (yrs)	>65	2
	>50 <65	1
	<50	0
Previous Hemorrhages	No	2
	Yes	0
Neurological Deficits	No	1
	Yes	0
Patient's Firm Intention to be Treated	No	1
	Yes	0

B) AVM Characteristics (0-6)

		Score
Small Size	No	1
	Yes	0
Deep Brain Location	No	1
	Yes	0
Exclusive Deep Venous Drainage	No	2
	Yes	0
Associated Aneurysm/Varix	No	2
	Yes	0

Table 2 **Brain AVMs treated in the Department of Neurosurgery of Verona (period 2000-2006).**

Treatment Modality	N° of Patients	Percentage of Total
Direct radiosurgery	179	56%
Direct surgery	23	7%
Combined treatment *	115	37%
Total	317	
*endovascular treatment alone or in association with radiosurgery or surgery		

Table 3 **Spetzler and Martin Surgical risk grading system** (reproduced from J Neurosurg 65: 476-483, 1986).

AVM Features		Score
Size cm	Small (<3 cm)	1
	Medium (>3 <6 cm)	2
	Large (>6 cm)	3
Eloquence of Adjacent Brain	Non eloquent	0
	Eloquent	1
Pattern of venous drainage	Superficial only	0
	Deep	1

Figure 1 Left temporal-insular AVM. A,B) Digital subtraction angiography. Early and late anteroposterior view. C,D) Lateral view. E) T2 weighted axial MR scan. F) Similar T2 weighted section with Diffusion Tensor Tractography superimposition demonstrating the displacement and dispersion of the left corticospinal tract (green) by the AVM. Right corticospinal tract (brown) is normal.



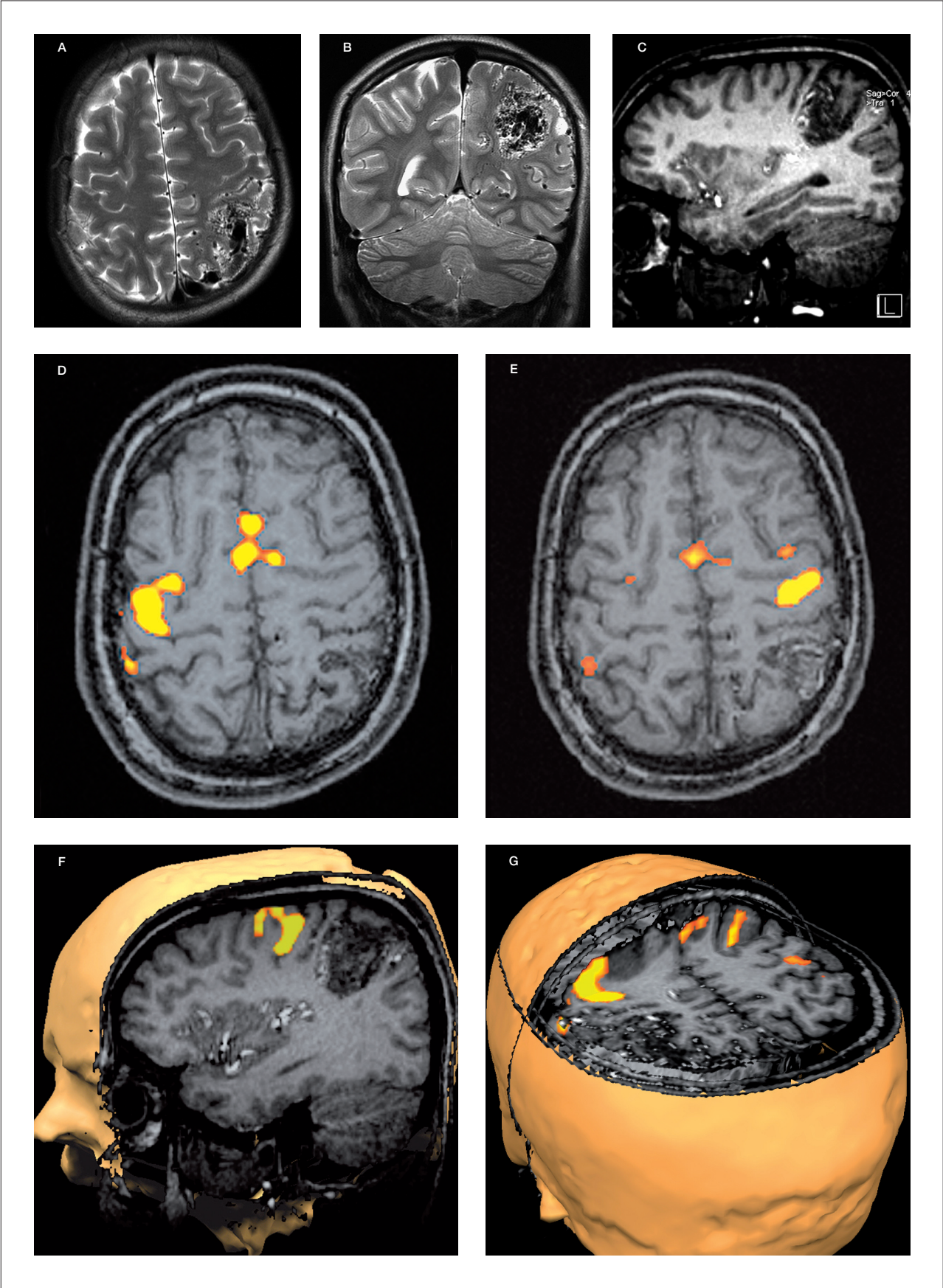

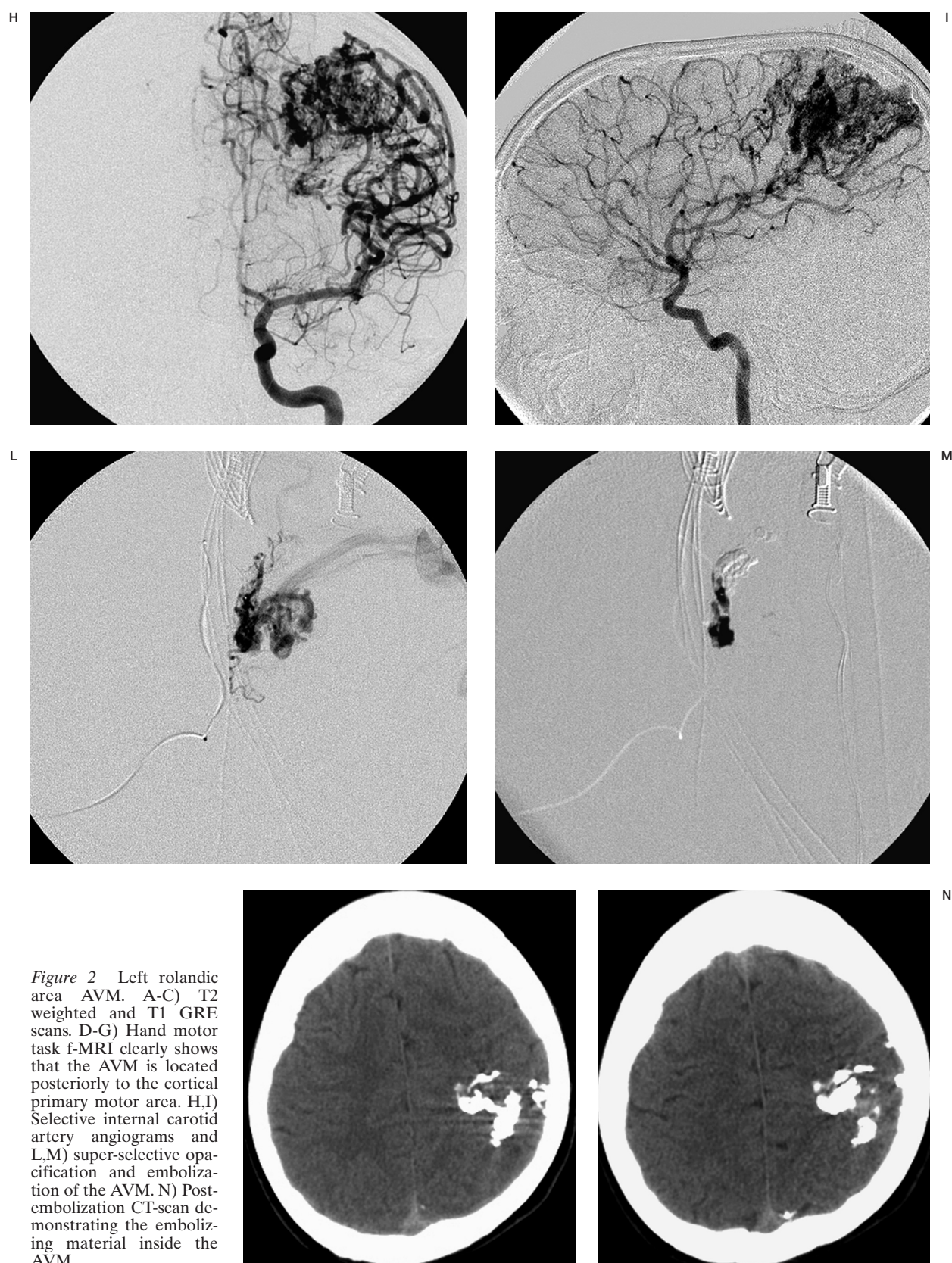

Figure 2 Left rolandic area AVM. A-C) T2 weighted and T1 GRE scans. D-G) Hand motor task f-MRI clearly shows that the AVM is located posteriorly to the cortical primary motor area. H,I) Selective internal carotid artery angiograms and L,M) super-selective opacification and embolization of the AVM. N) Post-embolization CT-scan demonstrating the embolizing material inside the AVM.



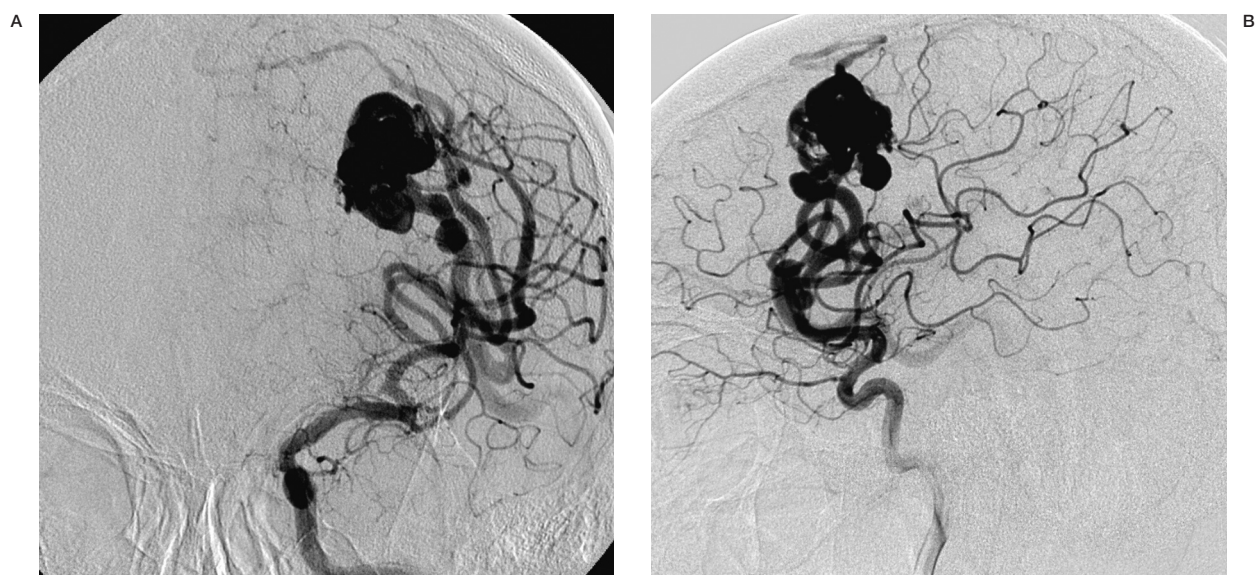

ITS			
PATIENT FEATURES		AVM CHARACTERISTICS	
			Score
Age (yrs)	>50 <65	Small Size	<10 cm ³ 0
Previous Hemorrhage	yes	Deep Brain Location	no 1
Neurological Deficits	no	Exclusive Deep Venous Drainage	no 2
Firm Patient Willing	yes	Associated Aneurysm/Varix	no 2
			5
			2
ITS: 7			

TRS			
Surgery		Radiosurgery	
			Score
Size	Small	Volume	>5 <10cm ³ 2
Eloquence of Adjacent Brain	yes		2
Pattern of Venous Drainage	Superficial Only	Embolization	
		Volume cm3	<10 1
		Eloquence	yes 1
		Perforators	no 1
			2
			2
CS: ITS 7 + TRS 2 = 9 → Treatment recommended			

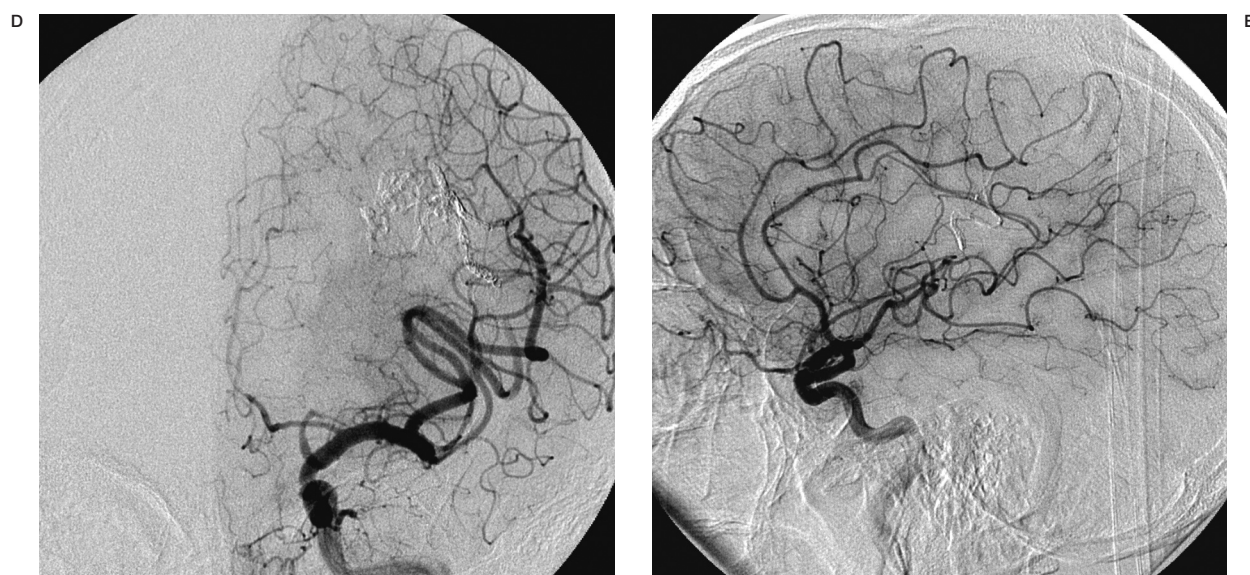

Figure 3 60-year-old male; left frontal hemorrhage with aphasia. A,B) Antero-posterior and lateral DSA showing a left pre-rolandic AVM with a 9 cm³ approximate volume. Feeders are coming from pre-frontal and pre-central branches of the MCA. Venous drainage is superficial. C) ITS, TRS and CS scores for this patient. D,E) Anteroposterior and lateral post-embolization DSA.

an Intention to Treat Score (ITS) and Treatment Risk Score (TRS). Even though these scores combine morphological AVM features with clinical/physiological factors, their use can be justified by the achievement of a single simple score, the “core” of the process of decision-making of the single patient (treatment or abstention, type of treatment).

“Intention to Treat Score (ITS) “ is made up of the sum of scores deriving from patient features and AVM characteristics. patient features are: age (>65 yrs: 2; >50 <65 yrs: 1; <50 yrs: 0); history of a hemorrhage (no: 2; yes: 0); neurologic deficits not related to a previous haemorrhage (no: 1; yes: 0); patient’s firm intention to

be treated, important from a psychological point of view (no: 1; yes: 0). avm characteristics are: small size, volume less than 10 ml (no: 1; yes: 0); deep brain location (no: 1; yes: 0); exclusive deep venous drainage (no: 2; yes: 0); associated aneurysm or varix (no: 2; yes: 0) (Table 1).

From the total of patient score (0 - 6) and avm characteristics score (0 - 6), the ITS is calculated, ranging from 0 to 12.

In our Department the decision on which option (surgery, radiosurgery, embolization or very frequently-combined treatments) would be best for the patient, is made after assessment by all the members of the AVM team

Table 4 Brain AVMs Treatment Risk Score (TRS: 1-5). A) Surgery, B) Radiosurgery, C) Embolization

	Grade	Score	Volume cm ³	Score			Score
Spetzler-Martin Modified	I	1	< 5	1	Volume cm ³	<10 >10	1 2
	II	2	> 5 <10	2	Eloquence	No Yes	0 1
	III	3	> 10 <20	3	Perforators	No Yes	0 1
	IV	4	> 20 <30	4	Unfavorable Angio-architecture	No Yes	0 1
	V	5	> 30	5			
	One point minus if low flow						



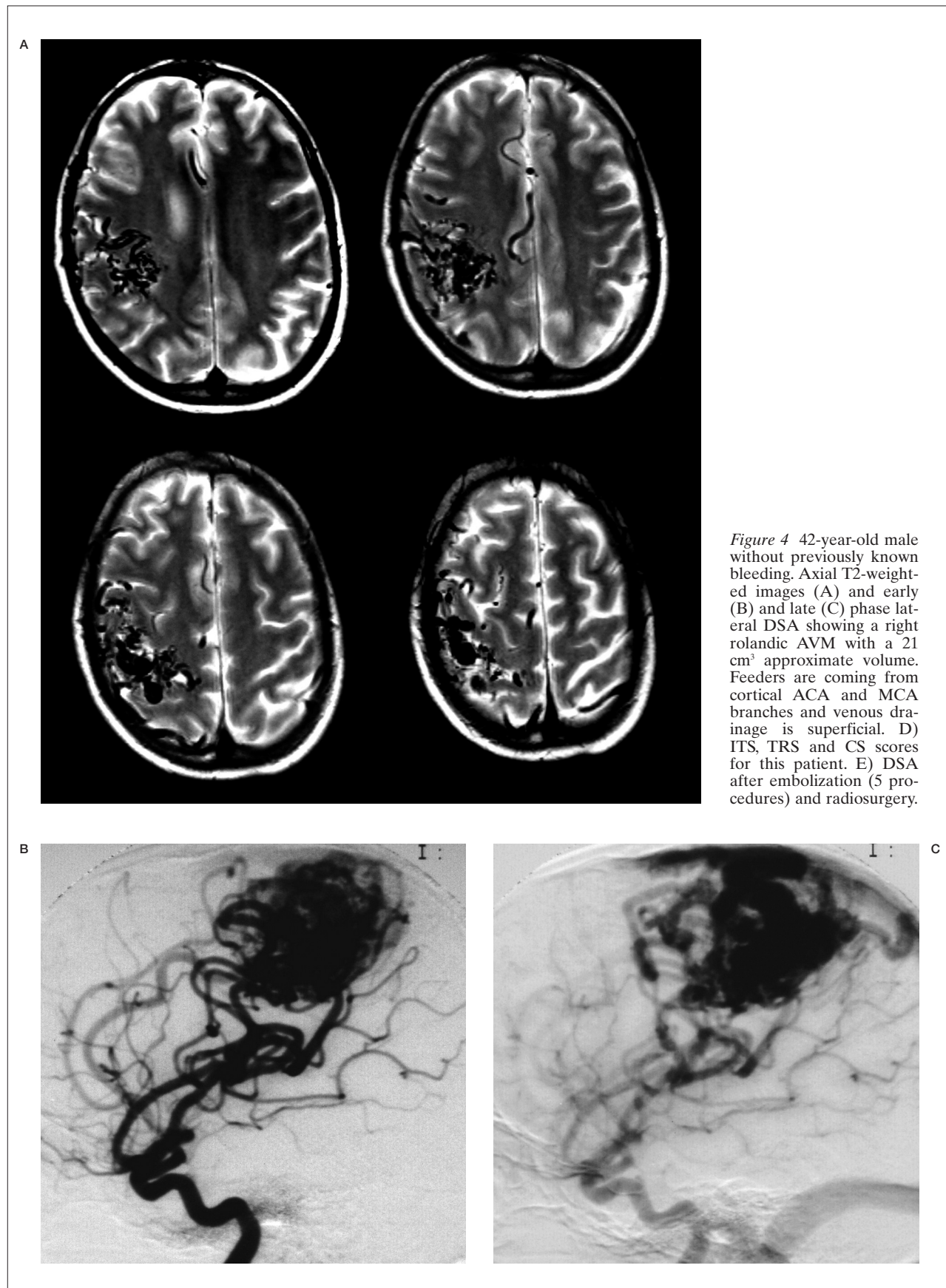

D

ITS

PATIENT FEATURES			AVM CHARACTERISTICS		
		Score			Score
Age (yrs)	< 50	0	Small Size	no	1
Previous Hemorrhage	no	2	Deep Brain Location	no	1
Neurological Deficits	no	1	Exclusive Deep Venous Drainage	no	2
Firm Patient Willing	yes	0	Associated Aneurysm/Varix	no	2
		3			6


ITS: 9

TRS

Surgery			Radiosurgery		
		Score			Score
Size	Medium	2	Volume	> 20 < 30 cm ³	4
Eloquence of Adjacent Brain	yes	1			4
Pattern of Venous Drainage	Superficial Only	0	Embolization		
		3	Volume cm ³	> 10 > 20	2
			Eloquence	yes	1
			Perforators	no	0
					3

CS: ITS 9 + TRS 3 = 12 → Treatment recommended with significant risk

E



F

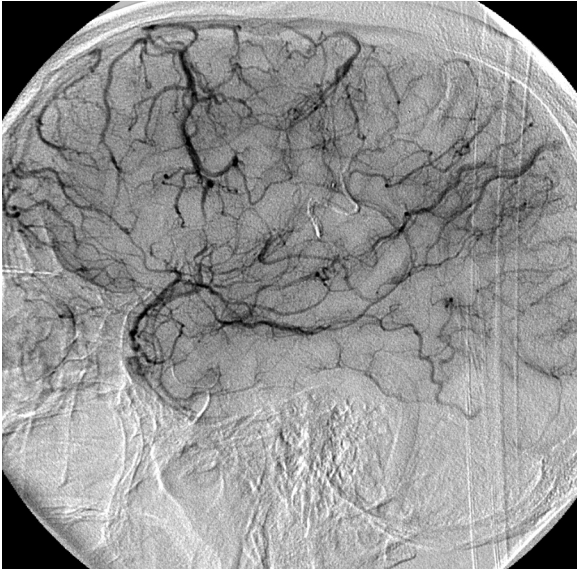


Table 5 Brain AVMs Cumulative Score (CS = 1-17: ITS (0-12) + TRS (1-5)) and recommended strategy.

1 - 10 Treatment recommended
11 - 12 Treatment offered with significant risk
13 - 17 Treatment not recommended

considering also the patient's preference (of no less importance) (Table 2).

For each brain AVM to be treated, a "Treatment Risk Score (TRS)" ranging from 0 to 5 is calculated, irrespective of the choice of surgery, radiosurgery or embolization.

The most popular grading scheme for predicting surgical risk is the system described by Spetzler and Martin in 1986³⁴ which divides patients into five risk categories on the basis of three AVM features: size (1-3), eloquence of location (0,1) and pattern of venous drainage (0,1) (Table 3). The grade of any particular lesion is the sum of its score for each of these three characteristics, ranging from grade I (simplest and lowest risk) to grade V (most complex and highest risk). Using this classification, permanent morbidity and mortality ranged from 0 for patients with grade I AVMs to 17% for grade V AVMs³⁵.

In our Department the Spetzler-Martin classification is used, with the variation that grade III AVMs with the presence of lenticulo-striate arterial supply (gr. III b AVMS) are scored IV as grade IV AVMs (Table 4A), due to the demonstrated increased risk of surgical complications associated with the presence of perforators feeding the AVM³⁴.

Like the grading scheme of Spetzler and Martin, by far the most popular and widely accepted, we propose two other grading schemes scoring 1 – 5 both for radiosurgery and embolization, respectively.

The main feature in predicting radiosurgical risk both for radionecrosis and/or failure of treatment is the volume of the AVM nidus. On the other hand, in our experience, based on more than 250 treated AVMs^{36,37}, reduced nidal flow (both spontaneous or decreased by embolization) is associated with a higher post-RS obliteration rate, also occurring in a shorter time. Analyzing the results of our personal experience, we assigned a higher score to larger volume AVMs (<5 cm³: 1; >5 <10 cm³: 2; >10 <20 cm³: 3; >20 <30 cm³: 4; >30 cm³: 5). One point is subtracted if the AVM has a low flow (for example: a 13 cm³ AVM is scored 2 – not 3 – if it is a low-flow AVM) (Table 4B).

In our experience³³, the four main factors predicting embolization risk are: volume (<10 cm³: 1; >10 <20 cm³: 2; >20 cm³: 3), eloquence (not eloquent: 0; eloquent: 1) and the presence of perforators as feeders (no perforators: 0; perforators: 1) and the presence of "unfavourable" angio-architecture such as very loopy arteries in the neck or "comb vessels" as feeders (unfavourable 0; favourable: 1) (Table 4C).

The Cumulative Score (CS) is calculated from the total of ITS (0-12) and TRS (1-5) scores: according to this, with a score from 1 to 10, treatment is strongly recommended, with 11 to 12 treatment is offered but with a significant risk and with 13 to 17 no treatment is recommended (Table 5).

The use of this simple operative classification is of great assistance to our team (endovascular-surgical-radiosurgical) in decision-making regarding treatment and, above all, results with improved patient counselling (figures 3,4).

References

- 1 Luschka H: Cavernose Blutgeschwulst des Gehirns. *Virchows Arch* 6: 458-470, 1854.
- 2 Virchow R: Die Krankhaften Geschwulste. In: A. Hirschwald, Berlin 1863.
- 3 Challa VR, Moody DM, Brown WR: Vascular malformations of the central nervous system. *J Neuropathol Exp Neurol* 54: 609-621, 1995.
- 4 Garretson HD: Intracranial arteriovenous malformations. In: RH Wilkins, SS Rengachary (Eds) *Neurosurgery*. McGraw-Hill, New York: 2433-2442, 1996.
- 5 McCormick WF: The pathology of vascular ("arteriovenous") malformations. *J Neurosurg* 24: 807-816, 1966.
- 6 Rhoten RL, Comair YG et Al: Specific repression of the preproendothelin-1 gene in intracranial arteriovenous malformations. *J Neurosurg* 86: 101-108, 1997.
- 7 Hatva E, Jaaskelainen J et Al: The endothelial cell-specific receptor tyrosine kinase is upregulated in the vasculature of arteriovenous malformations. *J Neuropathol Exp Neurol* 55: 1124-1133, 1996.
- 8 Johnson PC, Wascher TM et Al: Definition and pathologic features. In: IA Awad, DL Barrow, IL Park Ridge (Eds) *Cavernous malformation*. American Association of Neurological Surgeons: 1-11, 1993.
- 9 Fisher WS: Concomitant intracranial aneurysms and arteriovenous malformations. In: RH Wilkins, SS Rengachary (Eds) *Neurosurgery*. McGraw-Hill, New York: 2429-2432, 1996.
- 10 Pollock BE, Flickinger JC et Al: Factors that predict the bleeding risk of cerebral arteriovenous malformations. *Stroke* 27: 1-6, 1996.
- 11 Solomon RA: Vascular malformations affecting the nervous system. In: SS Rengachary, RH Wilkins (Eds) *Principles of neurosurgery*. Mosby-Year Book, Chicago 1994.
- 12 Houdart E, Gobin YP et Al: A proposed angiographic classification of intracranial arteriovenous fistulae and malformations. *Neuroradiology* 35: 381-385, 1993.
- 13 Valavanis A, Schubiger O, Wichmann W: Classification of brain arteriovenous malformation nidus by magnetic resonance imaging. *Acta Radiol Suppl* 369: 86-89, 1986.
- 14 Berenstein A, Lasjaunias PL, Brugge K: Clinical and Endovascular Treatment Aspects in Adults. In: *Surgical Neuroangiography*. Vol 2 Springer-Verlag, Heidelberg 2004.
- 15 Valavanis A, Yasargil MG: The endovascular treatment of brain arteriovenous malformations. *Adv Tech Stand Neurosurg* 24: 131-214, 1998.
- 16 Valavanis A, Pangalu A, Tanaka M: Endovascular treatment of cerebral arteriovenous malformations with emphasis on the curative role of embolisation. *Schw. Arch. Neurol. Psych.* 155: 341-347, 2004.
- 17 Martin N, Vinters H: Pathology and grading of intracranial vascular malformations. In: DL Barrow (Ed): *Intracranial vascular malformations*. American Association of Neurological Surgeons: 1-30, 1990.
- 18 Brown RD, Jr, Wiebers DO et Al: The natural history of unruptured intracranial arteriovenous malformations. *J Neurosurg* 68: 352-357, 1988.
- 19 Ondra SL, Troupp H et Al: The natural history of symptomatic arteriovenous malformations of the brain: a 24-year follow-up assessment. *J Neurosurg* 73: 387-391, 1990.
- 20 Biondi A, Le Jean L et Al: Fatal hemorrhagic complication following endovascular treatment of a cerebral arteriovenous malformation. Case report and review of the literature. *J Neuroradiol* 33: 96-104, 2006.
- 21 Choi JH, Mast H et Al: Clinical outcome after first and recurrent hemorrhage in patients with untreated brain arteriovenous malformation. *Stroke* 37: 1243-1247, 2006.
- 22 Kondziolka D, McLaughlin MR, Kestle JR: Simple risk predictions for arteriovenous malformation hemorrhage. *Neurosurgery* 37: 851-855, 1995.
- 23 Brown RD, Jr, Wiebers DO et Al: Frequency of intracranial hemorrhage as a presenting symptom and subtype analysis: a population-based study of intracranial vascular malformations in Olmsted County, Minnesota. *J Neurosurg* 85: 29-32, 1996.
- 24 Crawford PM, West CR et Al: Arteriovenous malformations of the brain: natural history in unoperated patients. *J Neurol Neurosurg Psychiatry* 49: 1-10, 1986.
- 25 Graf CJ, Perret GE, Torner JC: Bleeding from cerebral arteriovenous malformations as part of their natural history. *J Neurosurg* 58: 331-337, 1983.
- 26 Hartmann A, Mast H et Al: Determinants of staged endovascular and surgical treatment outcome of brain arteriovenous malformations. *Stroke* 36: 2431-2435, 2005.
- 27 Miyasaka Y, Yada K et Al: An analysis of the venous drainage system as a factor in hemorrhage from arteriovenous malformations. *J Neurosurg* 76: 239-243, 1992.
- 28 Turjman F, Massoud TF et Al: Correlation of the angioarchitectural features of cerebral arteriovenous malformations with clinical presentation of hemorrhage. *Neurosurgery* 37: 856-860; discussion 860-852, 1995.
- 29 Mast H, Young WL et Al: Risk of spontaneous haemorrhage after diagnosis of cerebral arteriovenous malformation. *Lancet* 350: 1065-1068, 1997.
- 30 Stapf C, Mast H et Al: Predictors of hemorrhage in patients with untreated brain arteriovenous malformation. *Neurology* 66: 1350-1355, 2006.
- 31 Marks MP, Lane B et Al: Hemorrhage in intracerebral arteriovenous malformations: angiographic determinants. *Radiology* 176: 807-813, 1990.
- 32 Turjman F, Massoud TF et Al: Aneurysms related to cerebral arteriovenous malformations: superselective angiographic assessment in 58 patients. *AJNR Am J Neuroradiol* 15: 1601-1605, 1994.
- 33 Beltramello A, Zampieri P et Al: Combined Treatment of Brain AVMs: Analysis of Five Years (2000-2004) in the Verona Experience. *Interventional Neuroradiology* 11: 63-72, 2005.
- 34 Spetzler RF, Martin NA: A proposed grading system for arteriovenous malformations. *J Neurosurg* 65: 476-483, 1986.
- 35 Hamilton MG, Spetzler RF: The prospective application of a grading system for arteriovenous malformations. *Neurosurgery* 34: 2-6; discussion 6-7, 1994.
- 36 Nicolato A, Lupidi F et Al: Gamma knife radiosurgery for cerebral arteriovenous malformations in children/adolescents and adults. Part I: Differences in epidemiologic, morphologic, and clinical characteristics, permanent complications, and bleeding in the latency period. *Int J Radiat Oncol Biol Phys* 64: 904-913, 2006.
- 37 Nicolato A, Lupidi F et Al: Gamma Knife radiosurgery for cerebral arteriovenous malformations in children/adolescents and adults. Part II: Differences in obliteration rates, treatment-obliteration intervals, and prognostic factors. *Int J Radiat Oncol Biol Phys* 64: 914-921, 2006.

A. Beltramello, M.D.
Department of Neuroradiology
and Neurosurgery
Ospedale Civile Maggiore
Borgo Trento
Piazzale A. Stefani, 1
37126 Verona, Italy