

Hydrocephalus Secondary to Hydrodynamic Disequilibrium in an Adult Patient with a Choroidal-Type Arteriovenous Malformation

J.O. EBINU, C.C. MATOUK, M.C. WALLACE, K.G. TERBRUGGE, T. KRINGS

Departments of Surgery and Medical Imaging, The University of Toronto Brain Vascular Malformation Study Group, The Toronto Hospital, Western Division; Toronto, ON, Canada

Key words: arteriovenous malformation, hydrocephalus, dementia

Summary

We describe an adult patient with an unruptured choroidal-type arteriovenous malformation (AVM) associated with progressive hydrocephalus. There was no evidence of mechanical obstruction of the ventricular system by the AVM nidus itself or a draining vein. However significant reflux into periventricular and transmedullary veins was demonstrated. Following partial targeted embolization of the AVM, no further reflux was observed, the patient's clinical deficits resolved, and the hydrocephalus improved. We suggest a hydrodynamic disorder as a potential pathomechanism of hydrocephalus in this adult patient with an unruptured AVM.

Introduction

Brain arteriovenous malformations (AVMs) are defined as abnormal collections of arteries and veins without an intervening capillary bed¹. Typically, these lesions are discovered after an intracranial hemorrhage or new-onset seizure². Neonate and infant, patients with unruptured AVMs, or more commonly, high-flow, pial arteriovenous or vein of Galen malformations, may present with hydrocephalus³⁻⁵. This presentation is exceedingly rare in adults harboring unruptured pial AVMs⁶⁻¹¹. Geibprasert et al. have recently reported on eight patients (six adults and two children) with unruptured brain AVMs presenting with hydrocephalus⁶. In this

series, the most common pathomechanism of hydrocephalus was mechanical obstruction of the ventricular pathways by an engorged draining vein or the AVM nidus itself. Only two patients (one adult and one child) with hydrocephalus presented without mechanical ventricular obstruction. The purported pathomechanism of hydrocephalus in these two patients was a hydrodynamic disequilibrium resulting from occluded dural sinuses that led to venous congestion and impaired absorption of cerebrospinal fluid (CSF)¹². Here we describe an adult patient with an unruptured choroidal-type AVM with reflux into the periventricular and transmedullary veins. This patient presented with progressive hydrocephalus that improved after partial targeted embolization of the AVM and elimination of the venous reflux. This case provides further support for the hypothesis of a hydrodynamic disorder as a pathomechanism of hydrocephalus in adult patients with unruptured brain AVMs.

Case Report

Clinical Presentation

A 61-year-old man presented to medical attention with a five-month history of subjective gait instability. Otherwise, he was neurologically intact. An initial MRI brain showed hydrocephalus with evidence of mild transependymal edema (Figure 1A,B). Abnormal vascular flow

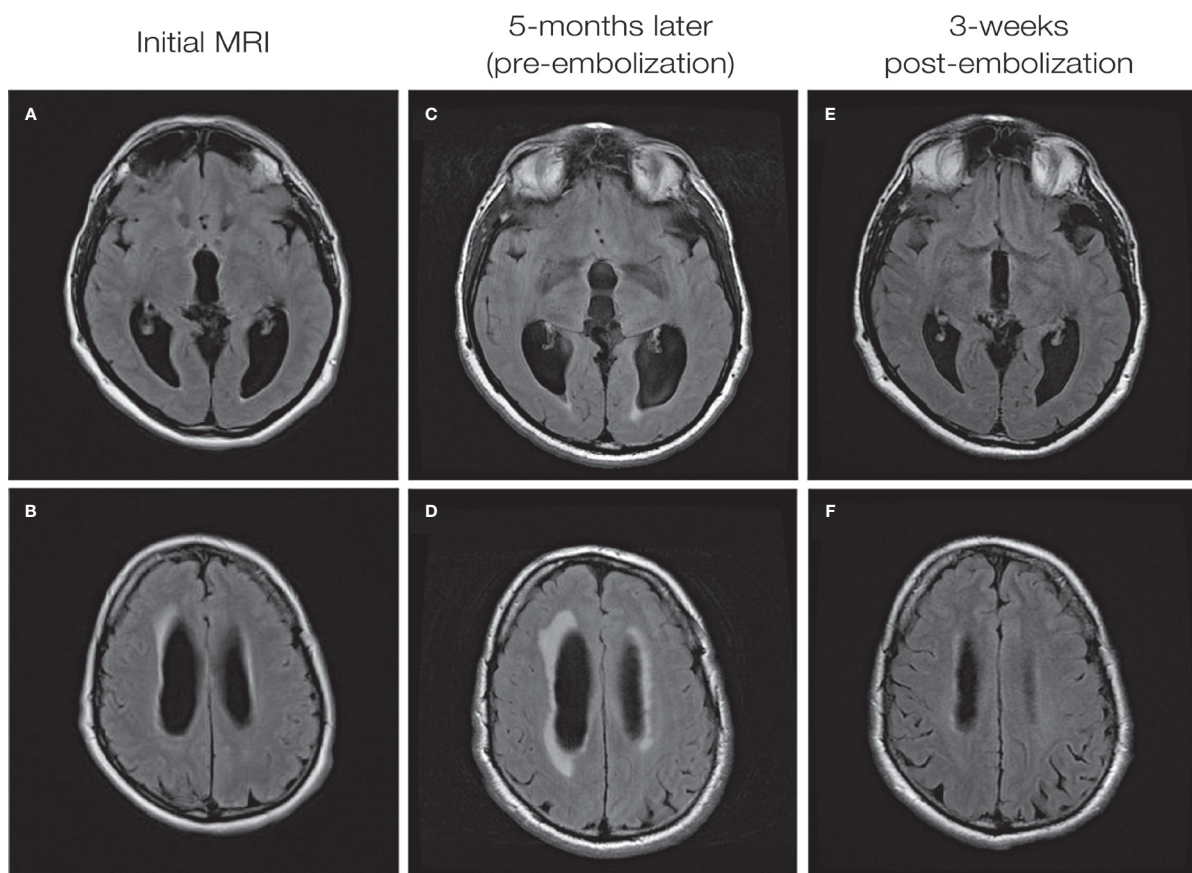

Figure 1 Axial FLAIR MRI performed at the time of presentation to medical attention (A and B), at the time of symptom progression (C and D), and 3-weeks (E and F) post-embolization. Note the progression of ventricular size and transependymal edema prior to treatment, and near resolution of hydrocephalus 3-weeks after partial targeted embolization of the choroidal-type AVM.

voids were noted in the region of the posterior third ventricle suggestive of an underlying vascular malformation (Figure 2A). Importantly, engorged periventricular and transmedullary veins were demonstrated, bilaterally (Figure 3). A 2-cm choroidal-type AVM was confirmed at conventional cerebral angiography. As suggested on the MRI, early venous reflux into distended periventricular and transmedullary veins was demonstrated (Figure 2B).

Over the next five months, the patient's gait instability worsened and was now accompanied by short-term memory and concentration problems. Repeat MRI brain demonstrated significant worsening of the hydrocephalus with significantly increased transependymal edema (Figure 1C,D). As previously demonstrated (Figure 2A), there was no evidence of mechanical obstruction of the ventricular system by a draining vein or the AVM nidus itself; however, the engorged periventricular and transmedul-

lary veins appeared to be more prominent. Together, these findings suggested a hydrodynamic disorder as a putative pathomechanism of the patient's hydrocephalus secondary to venous congestion and impaired CSF reabsorption¹². Given the patient's relatively rapid clinical deterioration, the decision was therefore made to proceed with partial targeted embolization of the AVM with the objective of reducing the degree of arteriovenous shunting and thereby ameliorating the venous hypertension, CSF malabsorption, and resultant hydrocephalus. The patient would then be referred for gamma knife radiosurgery as a definitive treatment for the AVM.

Intervention

Repeat catheter angiography again confirmed the choroidal-type AVM with promi-

nent arterial feeders derived from the posterior choroidal arteries, bilaterally. A smaller, but important, arterial contribution was also derived from dural branches including (1) tentorial branches originating from the cavernous segment of the internal carotid arteries, bilaterally, and (2) middle meningeal artery branches originating from the external carotid arteries, bilaterally. Successful glue embolization (50% Histoacryl: 50% lipiodol) was performed of three vascular pedicles supplying the AVM nidus originating from the posterior cerebral arteries, bilaterally. Post-embolization control injections confirmed significantly reduced arteriovenous shunting with elimination of early reflux into the periventricular and transmedullary veins (Figure 2D). This was deemed a satisfactory result. Attempts at further embolization via the tentorial branches originating from the internal carotid arteries, bilaterally, proved unsuccessful as a result of significant proximal tortuosity and an inability to achieve a stable, distal microcatheter position.

Post-Embolization

Over the course of one week, the patient's neurocognitive decline was completely reversed and his gait instability significantly improved. An MRI brain performed three weeks post-embolization demonstrated a significant reduction in ventricular size with near complete resolution of transependymal edema (Figure 1E,F). The AVM nidus was also smaller in size consistent with reduced arteriovenous shunting (Figure 2C). Importantly, the previously demonstrated periventricular and transmedullary veins were no longer distended (Figure 2D). He is scheduled to undergo a second round of embolization to treat the hydrocephalus while awaiting definitive treatment for his AVM by gamma knife radiosurgery.

Discussion

Hydrocephalus in association with brain AVMs is most frequently secondary to intraventricular hemorrhage or subarachnoid hemorrhage with impaired CSF reabsorption². In unruptured brain AVMs, however, associated hydrocephalus occurs by alternative mechanisms⁶⁻¹¹. Geibprasert et al. recently reported on eight patients with unruptured AVMs and

associated hydrocephalus⁶. The most common cause of hydrocephalus in the six adult patients was mechanical obstruction of the ventricular pathways by the AVM nidus itself or a deep draining vein. Alternatively, in two patients (one adult and one child), hydrocephalus resulted from a hydrodynamic disequilibrium. This hydrodynamic concept of hydrocephalus is based on the fact that CSF is absorbed not only via arachnoid granulations (Pacchionian bodies), as in the widely accepted bulk flow theory, but also via physiological transependymal flow at the level of the brain capillaries. Increased venous pressures in the periventricular and transmedullary veins, as a consequence of arteriovenous shunting towards periventricular and transmedullary veins in this patient, would therefore impede efficient CSF absorption by reducing the pressure gradient between the capillary bed and surrounding CSF spaces. This pathomechanism may help explain hydrocephalus and/or progressive dementia-like syndromes in adult patients with associated cranial dural arteriovenous shunts with cortical venous reflux¹⁶⁻¹⁹. It is already a well-described pathomechanism in the pediatric population; in particular, neonates and infants with vein of Galen AVMs or high-flow pial shunts³⁻⁵. In these very young, the arachnoid granulations are not yet fully matured, and CSF absorption is entirely dependent on a hydrodynamic mechanism. In some choroidal AVMs, increased CSF production may be a contributory factor, although this is decidedly rare, and difficult to substantiate²⁰. Geibprasert et al. reported on a single adult patient who presented with hydrocephalus and an unruptured cerebellar AVM⁶. Mechanical ventricular obstruction was absent. Occlusion of the straight sinus was demonstrated with re-routing of venous drainage into cerebellar veins and severe posterior fossa congestion. The purported pathomechanism of hydrocephalus in this patient was hydrodynamic disequilibrium.

To the best of our knowledge, this is therefore only the second report to provide empirical evidence for hydrodynamic disequilibrium as a pathomechanism of hydrocephalus in an adult patient with an unruptured AVM. The practical relevance of this finding is that partial, targeted embolization of the AVM may represent a first-line treatment option for slowly progressive hydrocephalus in this patient population⁶. This statement is buttressed by the higher than usual complication rate observed with ventriculoperi-



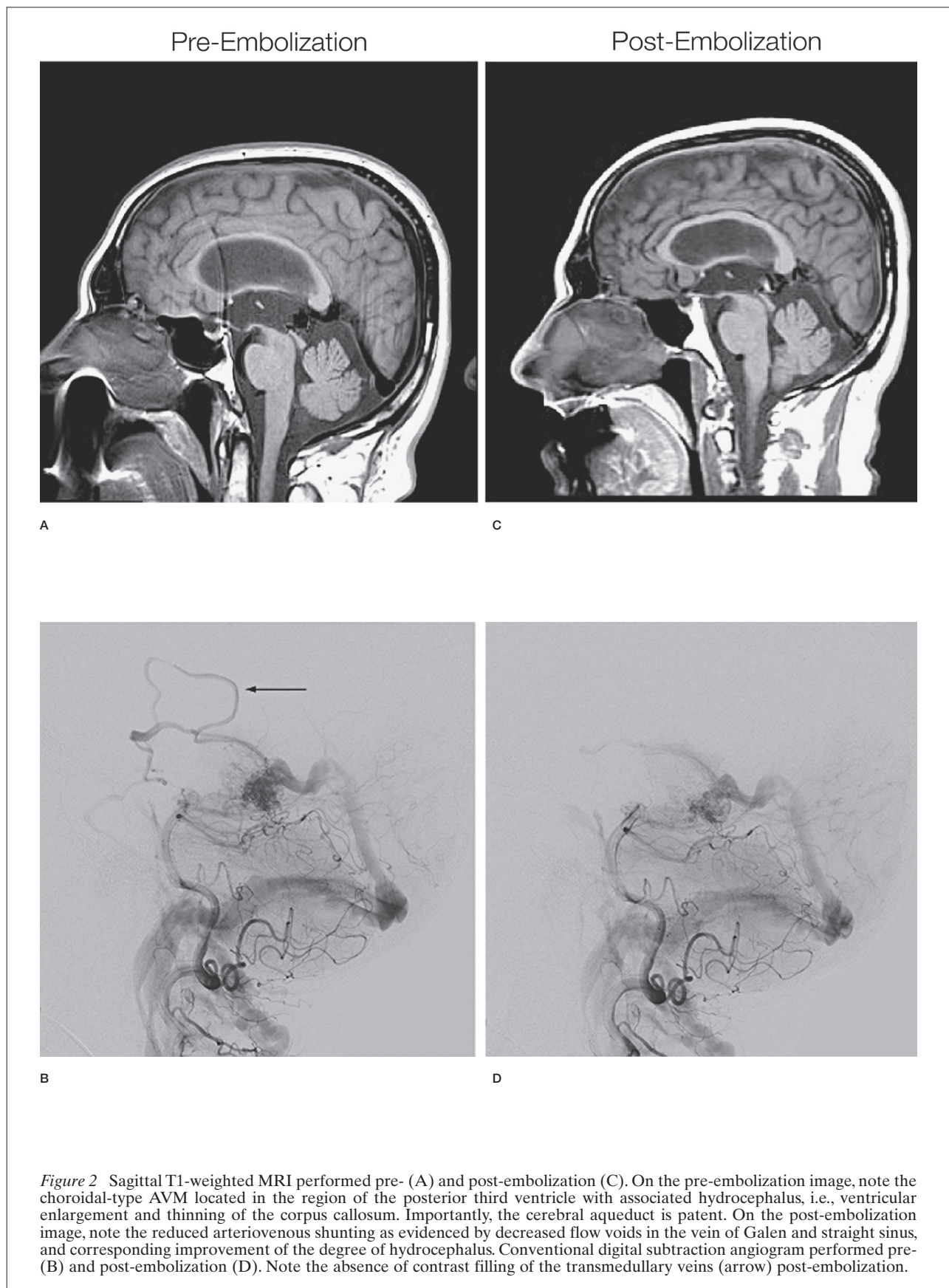

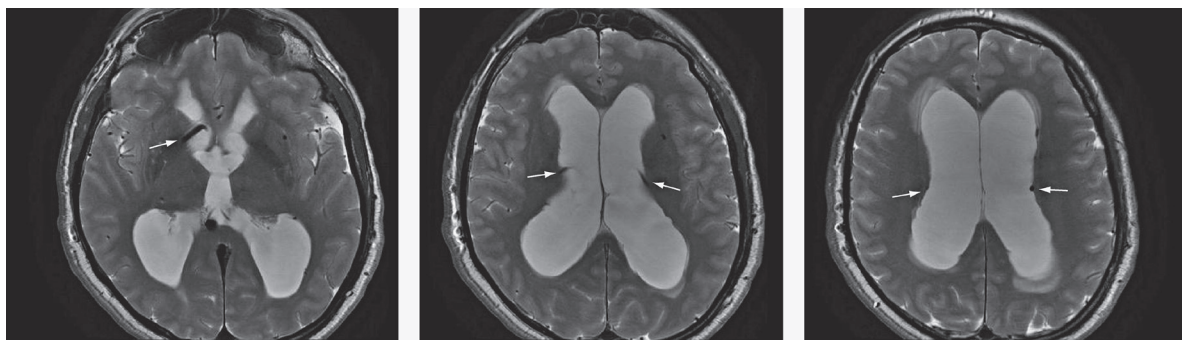

Figure 3 Axial T2-weighted MRI performed at the time of presentation to medical attention. Note the bilateral demonstration of engorged periventricular and transmedullary veins (arrows).

toneal shunting in patients with an underlying arteriovenous shunting lesion. Ventricular drainage, i.e., external ventricular drain insertion, ventriculoperitoneal shunting, or third ventriculostomy, should be reserved for refractory or life-threatening hydrocephalus.

Acknowledgement

The authors thank the members of the Toronto Brain Vascular Malformation Study Group for many fruitful discussions and critical review of the manuscript.

References

- 1 Lasjaunias P, Berenstein A, terBrugge K. Surgical neuroangiography: Clinical and endovascular treatment aspects in adults. New York: Springer; 2004.
- 2 Choi JH, Mohr JP. Brain arteriovenous malformations in adults. *Lancet Neurol*. 2005; 4: 299-308.
- 3 Rodesch G, Malherbe V, Alvarez H, et al. Nongalenic cerebral arteriovenous malformations in neonates and infants. Review of 26 consecutive cases (1982-1992). *Childs Nerv Syst*. 1995; 11: 231-241.
- 4 Alvarez H, Garcia Monaco R, Rodesch G, et al. Vein of galen aneurysmal malformations. *Neuroimaging Clin N Am*. 2007; 17: 189-206.
- 5 Krings T, Ozanne A, Chng SM, et al. Neurovascular phenotypes in hereditary haemorrhagic telangiectasia patients according to age. Review of 50 consecutive patients aged 1 day-60 years. *Neuroradiology*. 2005; 47: 711-720.
- 6 Geibprasert S, Pereira V, Krings T, et al. Hydrocephalus in unruptured brain arteriovenous malformations: Pathomechanical considerations, therapeutic implications, and clinical course. *J Neurosurg*. 2009; 110: 500-507.
- 7 Liu HM, Wang YH, Chen YF, et al. Endovascular treatment of brain-stem arteriovenous malformations: Safety and efficacy. *Neuroradiology*. 2003; 45: 644-649.
- 8 Lobato RD, Lamas E, Cordobes F, et al. Chronic adult hydrocephalus due to uncommon causes. *Acta Neurochir (Wien)*. 1980; 55: 85-97.
- 9 Mindea SA, Yang BP, Batjer HH. Unruptured arteriovenous malformation in a patient presenting with obstructive hydrocephalus. Case report and review of the literature. *Neurosurg Focus*. 2007; 22: E11.
- 10 Pribil S, Boone SC, Waley R. Obstructive hydrocephalus at the anterior third ventricle caused by dilated veins from an arteriovenous malformation. *Surg Neurol*. 1983; 20: 487-492.
- 11 U HS, Kerber C. Ventricular obstruction secondary to vascular malformations. *Neurosurgery*. 1983; 12: 572-575.
- 12 Greitz D. Radiological assessment of hydrocephalus: New theories and implications for therapy. *Neurosurg Rev*. 2004; 27: 145-165; discussion 166-147.
- 13 Krings T, Hans FJ, Geibprasert S, et al. Partial "targeted" embolisation of brain arteriovenous malformations. *Eur Radiol*. 2010; 20: 2723-2731.
- 14 Greitz D. Paradigm shift in hydrocephalus research in legacy of dandy's pioneering work: Rationale for third ventriculostomy in communicating hydrocephalus. *Childs Nerv Syst*. 2007; 23: 487-489.
- 15 Bulat M, Klarica M. Recent insights into a new hydrodynamics of the cerebrospinal fluid. *Brain Res Rev*. 2011; 65: 99-112.
- 16 Dehdashti AR, Matouk CC, Terbrugge K, et al. Clues to dural arteriovenous fistulas in patients with progressive dementia. *Can J Neurol Sci*. 2010; 37: 532-534.
- 17 Hurst RW, Marcotte P, Raps EC, et al. Dural arteriovenous fistulas involving the superior sagittal sinus: Acute presentation with intracranial hemorrhage. *Surg Neurol*. 1998; 49: 42-46.
- 18 Lasjaunias P, Chiu M, ter Brugge K, et al. Neurological manifestations of intracranial dural arteriovenous malformations. *J Neurosurg*. 1986; 64: 724-730.
- 19 Willinsky R, Terbrugge K, Montanera W, et al. Venous congestion: An mr finding in dural arteriovenous malformations with cortical venous drainage. *Am J Neuroradiol*. 1994; 15: 1501-1507.
- 20 Carleton CC, Cauthen JC. Vascular ("arteriovenous") malformations of the choroid plexus. *Arch Pathol*. 1975; 99: 286-288.
- 21 Esparza J, Lobato RD, Munoz MJ, et al. Giant cerebral arteriovenous malformation producing a noncommunicating hydrocephalus. *Surg Neurol*. 1981; 15: 76-80.

Timo Krings, MD, PhD
Departments of Surgery and Medical Imaging
The Toronto Hospital, Western Division
399 Bathurst Street - Toronto, ON, CANADA, M5T 2S8
Tel.: +1 416-603-5562 - Fax: +1 416-603-4257
E-mail: timo.krings@uhn.on.ca