

## Case Report

# Superficial Palmar Arch Aneurysm after Carpal Tunnel Decompression, a Rare Complication: A Case Report

**S. Gull, R. A. J. Spence, and W. Loan**

*Belfast City Hospital, Lisburn Road, Belfast, BT9 7AB, UK*

Correspondence should be addressed to S. Gull, drsada92@hotmail.com

Received 23 September 2010; Accepted 24 January 2011

Academic Editor: W. Roy Smythe

Copyright © 2011 S. Gull et al. This is an open access article distributed under the Creative Commons Attribution License, which permits unrestricted use, distribution, and reproduction in any medium, provided the original work is properly cited.

False aneurysms of the palmar arteries are rare. They are usually associated with traumatic injuries to the hand vasculature. We present a case of superficial palmar arch aneurysm (SPAA), complicating carpal tunnel decompression which presented as a pulsatile mass at the site of previous surgery. Initial diagnosis was made on clinical examination and confirmed on doppler ultrasound (US) and computed tomographic angiography (CTA). The feeding vessel of the aneurysm was subsequently occluded using coil embolization.

## 1. Case Presentation

An 80-year-old male presented with a pulsatile mass (Figure 1) in his left hand 3 weeks following an open carpal tunnel decompression under general anaesthetic with tourniquet application. Tourniquet application time was less than 30 minutes, and it was released after wound closure and application of pressure dressing. Patient was discharged 24 hours after the surgery, and warfarin was restarted 72 hours after surgery with low molecular weight heparin cover.

His early postoperative course was complicated by surgical site abscess formation that was drained on postoperative day 7. There were no signs or symptoms of an embolic phenomenon secondary to infective endocarditis, since he was clinically well with no signs of generalised sepsis.

The patient had a past medical history of pulmonary embolism for which he was on warfarin along with previous ischaemic heart disease and minor asthma.

A Doppler ultrasound of his hand was performed which revealed arterial blood flow within the pulsatile swelling. CTA confirmed the lesion to be a pseudoaneurysm of the superficial palmar arch. Once the diagnosis was established, the patient's case was discussed in the vascular multidisciplinary meeting. He was provided with the options of open operative procedure under general anaesthesia versus endovascular technique, the latter was chosen by patient.

Hence, coil embolization of both sides of the palmar arch (Figures 2 and 3) was carried out. A postprocedural US confirmed no flow into the aneurysm. His recovery was uneventful, and he was symptom free at 3-week followup.

An initial diagnosis of mycotic aneurysm was made on the basis that patient initially presented with an abscess at the wound site on 7th postoperative day. This was drained in accident and emergency department under local anaesthetics. And the subsequent swelling appeared 2 weeks later.

The patient did not have any history suggesting he suffered from "hypotenar hammer syndrome", since he was a retired librarian, and there was no history of trauma to hand in the past.

## 2. Treatment

After informed consent for an endovascular procedure, the patient's arm was supported in abduction, prepared, and draped, and the brachial artery was accessed under ultrasound guidance in antegrade direction. A 4 French sheath was inserted, and 5000 international units of heparin were given.

Angiography, initially from the ulnar artery, confirmed the ultrasound and CTA findings, demonstrating a defect



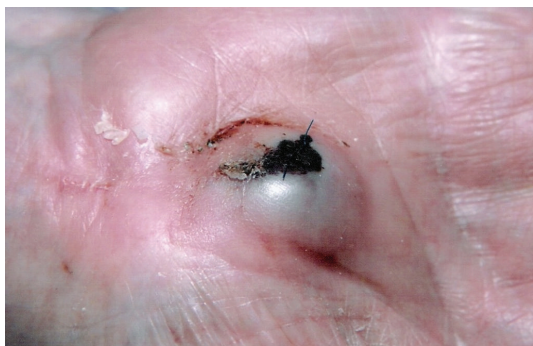

FIGURE 1: Pre-embolization picture of the swelling.

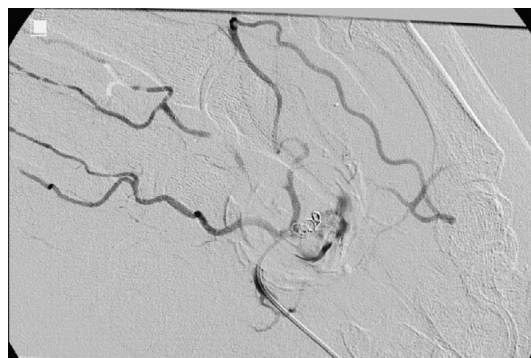

FIGURE 2: Coil in place in the pseudoaneurysm.

in the mid portion of the palmar arch, feeding the pseudoaneurysm. A coaxial, 3 French (3F) microcatheter, and guide wire combination (Progreat, Terumo Japan) was used for angiography of the palmar arch. It proved impossible to pass the neck of the pseudoaneurysm with a guide wire, and, therefore, the feeding artery was coiled (Tornado, Boston Scientific, USA) just to the ulnar side of the pseudoaneurysm (Figure 2).

In order to fully isolate the pseudoaneurysm, the radial artery was then selected, again using a 3F microcatheter. The vessel was coiled very close to the pseudoaneurysm from the radial approach, without affecting the digital branches (Figure 3).

A completion angiogram confirmed successful exclusion of the pseudoaneurysm.

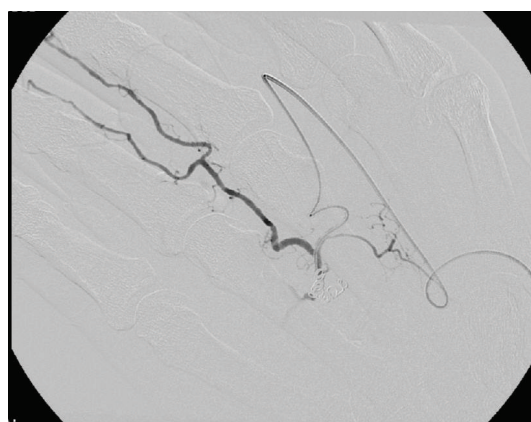

FIGURE 3: Postcoiling CTA confirming no flow in neck of pseudoaneurysm.

### 3. Discussion

A pseudoaneurysm arises when a vessel wall is disrupted and surrounding tissues contain the resulting haematoma, whereas a true aneurysm involves dilation of the vessel including all layers of its wall [1].

A pseudoaneurysm in the hand is rare, most resulting from injury to a digital artery [2–5].

The superficial palmar arch is a rare site for a pseudoaneurysm, often leading to delayed or inaccurate diagnosis [6]. This condition is suspected when a pulsatile mass progressively increases in size [1]. Pseudoaneurysms are well-documented complications after surgery [7], arterial puncture, and trauma [7] and can develop after any procedure that causes partial disruption of vessel wall. A case of pseudoaneurysm of the digital artery of the thumb associated with baseball injury has been reported [5].

Contrast enhanced computerized tomography angiography and high-resolution duplex colour Doppler are useful to confirm diagnosis. Angiography remains the most accurate way to delineate the anatomical detail of the pseudoaneurysm and its collateral circulation [8]. However, angiography is controversial because of the potential complications, such as the risk of distal embolization [1].

Magnetic resonance angiogram is a useful and noninvasive imaging modality [9]. Surgical treatment comprises

resection with arterial ligation [10] or arterial reconstruction [2, 3].

Restoration of the normal blood flow is preferable, especially in children [1]. All these investigations are equally helpful in making the diagnosis; in our case, US was performed followed by CT, but this can be changed according to local protocol of the unit.

Currently, very little has been published regarding SPAA. There have been 8 reported cases of SPAA in the English language literature, and none have been reported as a complication of a carpal tunnel release. In this case, the underlying aetiology may be resulting from surgical trauma or a complication of an infected hematoma. A criticism can be made that the decision to restart the patient's warfarin could have contributed to the complication in the early postoperative period.

Endovascular embolization is an effective, minimally invasive technique for treating this rare complication. In our case, endovascular embolization was considered the first option after a discussion in multidisciplinary team meeting. Other options usually are open ligations, which involve complex microvascular surgery, open thrombectomy, and transversal arteriotomies; it was felt that an interventional radiological approach was most appropriate in this case.

## References

- [1] D. Franck, S. Christophe, and P. Michel, "False aneurysm of the palmar arch in a child," *Journal of Pediatric Surgery*, vol. 39, no. 1, pp. 117–119, 2004.
- [2] J. Cron, C. Saliou, and J. N. Fabiani, "Traumatic aneurysm of the ulnar artery in a child," *Injury*, vol. 28, no. 5-6, pp. 401–403, 1997.
- [3] M. Cromheecke, A. M. Van Straalen, and A. Damen, "Traumatic aneurysm of a common digital artery," *Journal of Hand Surgery*, vol. 22, no. 3, pp. 416–418, 1997.
- [4] N. Eugenidis, F. Kink, and M. Anabitarte, "False traumatic aneurysms of the radial and palmar arteries," *Radiology*, vol. 121, no. 2, pp. 331–332, 1976.
- [5] W. Miyamoto, S. Yamamoto, T. Inoue, and Y. Uchio, "False aneurysm of a proper digital artery caused by repetitive microtrauma in a 16-year-old baseball player," *Archives of Orthopaedic and Trauma Surgery*, vol. 129, no. 1, pp. 61–64, 2009.
- [6] A. Sakamoto and K. Arai, "False aneurysm of the superficial palmar arch in a child: a case report," *Cases Journal*, vol. 2, no. 7, article 7985, 2009.
- [7] A. Rege Sameer, S. Nachnani Jagdish, G. Hanchate Vijay, S. Jain Manoj, S. Rohondia Omprakash, and M. Samant Deedar, "Pseudoaneurysm of palmar arch—a rare occupational complication," *Indian Journal of Occupational and Environmental Medicine*, vol. 7, no. 1, pp. 30–31, 2003.
- [8] Y. A. Slesarenko, A. B. Dagum, and L. C. Hurst, "False aneurysm of the superficial palmar arch causing acute carpal tunnel syndrome," *Orthopedics*, vol. 30, no. 6, pp. 493–494, 2007.
- [9] W. I. Sterett, "Pseudoaneurysm of the superficial palmar arch: a case report," *Journal of Bone and Joint Surgery A*, vol. 78, no. 7, pp. 1089–1091, 1996.
- [10] H. E. Kleinert, G. C. Burget, J. A. Morgan, J. E. Kutz, and E. Atasoy, "Aneurysms of the hand," *Archives of Surgery*, vol. 106, no. 4, pp. 554–557, 1973.