

ARTICLE

Immunocytochemical Localization of Sex Steroid Hormone Receptors in Normal Human Mammary Gland

Sijie Li, Bing Han, Guojin Liu, Songyun Li, Johanne Ouellet, Fernand Labrie, and Georges Pelletier

Molecular Endocrinology and Oncology Research Center, Laval University Hospital Research Center, Quebec City, Quebec, Canada (SiL,BH,SoL,JO,FL,GP), and First Hospital of Jilin University, Changchun, People's Republic of China (SiL,BH,GL)

SUMMARY The sex steroids, estrogens, progesterone, and androgens, all play a role in mammary development and function. To precisely identify the sites of action of these steroids, we studied the localization of the estrogen receptor α (ER α) and ER β , the progesterone receptor A (PRA) and PRB, and androgen receptors (AR) in the normal human mammary gland. Immunocytochemical localization of ER α , ER β , PRA, PRB, and AR was performed with reduction mammaplasty specimens from premenopausal women. ER α , PRA, PRB, and AR were localized mostly to the inner layer of epithelial cells lining acini and intralobular ducts, as well as to myoepithelial cells scattered in the external layer of interlobular ducts. AR was also found in some stromal cells. ER β staining was more widespread, resulting in epithelial and myoepithelial cells being labeled in acini and ducts as well as stromal cells. These results suggest that all sex steroids can directly act on epithelial cells to modulate development and function of the human mammary gland. Estrogens and androgens can also indirectly influence epithelial cell activity by an action on stromal cells. (*J Histochem Cytochem* 58:509–515, 2010)

KEY WORDS

breast
steroid receptors
estrogen
androgen
progesterone

THE SEX STEROID HORMONES (estrogens, progesterone, and androgens) exert important roles in the development and function of the mammary gland. Estrogen is known to induce duct, connective tissue, and blood vessel growth, while progesterone is involved in lobulo-alveolar development (Lydon et al. 1995; Fendrick et al. 1998; Hofseth et al. 1999; Aupperlee et al. 2005b; Aupperlee and Haslam 2007). Several study observations suggest that androgens may suppress the growth of mammary epithelium (Korkia and Stimson 1997; Zhou et al. 2000; Dimitrakakis et al. 2003; Von Schoultz 2007). The effects of each of these steroid hormones are mediated through binding to their cognate receptors, estrogen receptors (ER), progesterone receptors (PR), and androgen receptors (AR), respectively. All steroid hormone receptors belong to a nuclear receptor superfamily of ligand-dependent transcription factors (Tsai and O'Malley 1994; Mangelsdorf et al. 1995; Shyamala et al. 1999; Leonhardt et al. 2003;

Bolander 2004). The nuclear receptors are modular in construction, having four to five distinct domains: (1) an N-terminal A/B region, (2) a DNA-binding C region, (3) a hinge D region, (4) a ligand-binding E region, and occasionally (5) an F region extending beyond the E region. The specific functions of steroid hormone receptors are believed to be dependent on tissue- and cell-specific contexts (Graham and Clarke 2002; Aupperlee et al. 2005b). There are two receptors for estrogens, ER α and ER β . The two ERs, which are highly homologous, are derived from two separate genes (Enmark et al. 1997). Progesterone has two receptors, PRA and PRB. The two PR receptors are transcribed from the same gene, through alternative promoter usage (Clarke and Sutherland 1990). So far, only one AR type has been reported. To better understand the effects of steroid hormones on the mammary gland, investigators have studied the expression and distribution of sex steroid hormone receptors in the rodent and human mammary gland.

Correspondence to: Dr. Georges Pelletier, Oncology and Molecular Endocrinology Laboratory, CHUL Research Center, 2705 Laurier Boulevard, Québec, QC, Canada G1V 4G2. E-mail: georges.pelletier@crchul.ulaval.ca

Received for publication July 14, 2009; accepted December 4, 2009 [DOI: 10.1369/jhc.2009.954644].

© 2010 Li et al. This article is distributed under the terms of a License to Publish Agreement (<http://www.jhc.org/misc/ltopub.shtml>). JHC deposits all of its published articles into the U.S. National Institutes of Health (<http://www.nih.gov/>) and PubMed Central (<http://www.pubmedcentral.nih.gov/>) repositories for public release twelve months after publication.

In the mouse mammary gland, ER α expression was detected in luminal epithelial cells and stromal compartments, but no staining was seen in the myoepithelium (Shyamala et al. 2002). The cells that stained positively for ER β were in the luminal cell and basal cell population. Fat cells were also weakly stained for ER β . PRA and PRB expression are temporally and spatially separated during murine mammary gland development from puberty through pregnancy, lactation, and involution (Zeps et al. 1999). PRA is expressed predominantly in the adult virgin mouse mammary gland, while PRB is expressed predominantly during pregnancy, mainly in alveolar epithelial cells (Aupperlee et al. 2005b).

In the rat mammary gland, ER α -immunoreactive cells were detected only in the epithelium lining terminal end buds, alveolar buds, ducts, or lobules (Russo et al. 1999), while ER β staining was found mainly in the nuclei of all the epithelial cells and of some stromal cells (Saji et al. 2000). By using immunohistochemical methods, Aupperlee et al. (2005a) detected PRA and PRB expression in rat mammary gland. PRA expression was restricted to luminal epithelial cells, while PRB was expressed in both luminal and myoepithelial cells (Kariagina et al. 2007).

In human breast, it has been reported that ER α is expressed in a minority of luminal epithelial cells and not at all in any of the other cell types (Petersen et al. 1987; Clarke et al. 1997; Anderson and Clarke 2004). ER β has been localized in the nuclei of luminal epithelial, myoepithelial, endothelial, and stromal cells (Speirs et al. 2000,2002; Shaw et al. 2002). We have reported that in the human mammary gland, ER α and ER β immunoreactivity was present in the nuclei and to a lesser degree in the cytoplasm of epithelial cells of acini and interlobular ducts (Pelletier and El-Alfy 2000), the cytoplasmic staining for ER β being more prominent than that observed for ER α . It has been reported that PRA and PRB were both coexpressed at similar levels in normal human mammary gland throughout the menstrual cycle by dual immunofluorescence (Mote et al. 2002). All PR staining of epithelial cells was nuclear, and no cytoplasmic staining was detected. Ruizeveld de Winter et al. (1991) have reported that AR immunoreactivity is localized in nuclei of epithelial cells in acini and ducts of human mammary gland. Myoepithelial cells were not immunostained. On the other hand, Kimura et al. (1993) found staining for AR not only in epithelial cells but also in myoepithelial cells in acini and ducts.

So far, there has been no report on the cellular and subcellular expression of the different sex steroid receptors in the same human mammary gland specimens. The aim of our study was to evaluate the pattern of expression and distribution of sex steroid receptors ER α , ER β , PRA, PRB, and AR in mammary glands of premenopausal women.

Materials and Methods

Mammary Gland Tissue Preparation

This study was approved by the institutional review board at Laval University Medical Center. All patients signed informed consent forms before participation in this research project. Samples of mammary gland tissue from 17 patients were obtained at surgery for reduction mammoplasty. All the patients were premenopausal (14–43 years of age) and did not receive any hormonal treatments for at least 6 months prior to surgery. The specimens used in the present immunocytochemical studies had a volume of ~ 2.5 cm³. They were fixed in 4% paraformaldehyde in 0.2 M phosphate buffer (pH 7.4) within 15 min after dissection. The average fixation time was 12 hr. The tissues were then dehydrated through increasing concentrations of ethanol, cleared in toluene, and embedded in paraffin. In each case, at least three separate tissue specimens were studied, and the results were consistent.

Immunocytochemistry

Paraffin sections (5- μ m thick) were deparaffinized, hydrated, and treated with 3% H₂O₂ in methanol (pH 7.6) for 15 min. Sections were then heated in a microwave oven for antigen retrieval, using citrate buffer (pH 5.5) as previously described (Tacha and Chen 1994). The sections were then incubated overnight at 4°C with ER α , ER β , PRA, PRB, and AR antibodies at the dilutions indicated in Table 1. After samples were incubated with the appropriate biotinylated anti-immunoglobulin serum (anti-mouse for ER β , PRA, and PRB; anti-rabbit for ER α and AR) for 2 hr at room temperature, they were incubated with peroxidase-labeled streptavidin (Signet Laboratories, Inc.; Dedham, MA) for 2 hr at room temperature. Control sections were incubated with antibodies preabsorbed with an excess of corresponding antigens (10^{-6} M). Sections were lightly counterstained with hematoxylin and dehydrated through an ethanol series, followed by exposure to toluene and mounting.

Scoring of Immunoreactivity

Data were generated from independent observations by three of the present authors (SL, BH, and GP). Divergences were resolved by joint examination of the

Table 1 Primary antibodies

Antibody	Dilution	Source	Catalog no.
ER β	1:200	Abcam (Cambridge, MA)	SC-543
ER α	1:1000	Santa Cruz Biotechnology (Santa Cruz, CA)	Ab288
PRA	1:50	Medicorp (Montreal, Canada)	MS-197
PRB	1:50	Medicorp	MS-192
AR	1:500	Santa Cruz Biotechnology	SC-816

slides. Since the cells located in the external layer of acini and ducts are likely myoepithelial cells, we analyzed only positive cells belonging to the inner layer of acini and ducts. We counted the number of immunostained cells from 300 to 400 cells in three randomly chosen fields of each tissue regardless of the intensity of reactivity. We then calculated the mean percentage of labeled cells (labeling index).

Results

Localization of ER α and ER β

ER α immunoreactivity was detected in the nuclei of $\sim 10\%$ (range, 5–28%) of epithelial cells in acini and

interlobular ducts. Positive cells were located mostly in the inner layer of epithelial cells in acini. They were distributed as scattered cells or formed a continuous layer in contact with the acinar lumen (Figure 1A). In the interlobular ducts, a few positive nuclei were seen in the external layer of epithelial cells (Figure 1B). No cytoplasmic staining could be detected. In 4 of 17 cases, we found a few stained stromal cells. The immunostaining for ER β was detected in the nuclei of $\sim 80\%$ (range, 70–85%) of luminal epithelial cells in acini and interlobular ducts (Figures 1C and 1D). Positive cells were also found in the outer layer of acini and ducts. Those cells were considered myoepithelial cells. We also detected weak to moderate cytoplasmic

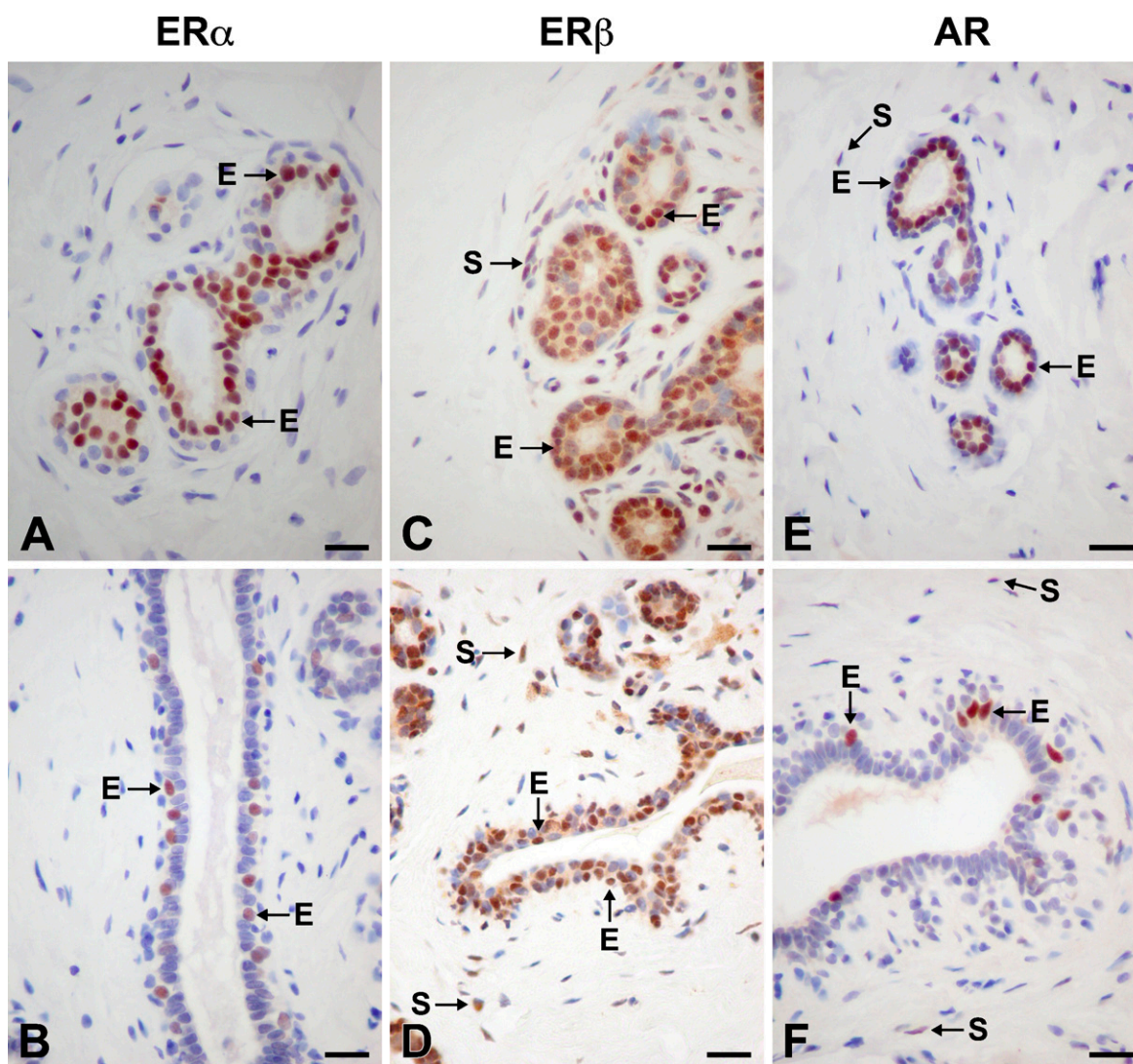

Figure 1 Immunolocalization of ER α (A,B), ER β (C,D), and AR (E,F) in human mammary gland. ER α nuclear staining is found in the inner layer in acini (A) and the outer layer in an interlobular duct (B). ER β staining is observed in nuclei of epithelial cells in both inner and outer layers in acini and ducts (C,D), as well as in stromal cells. The cytoplasm of epithelial cells is also clearly labeled. AR immunoreactivity is detected in nuclei of epithelial cells in the inner layer of acini (E) and outer layer of interlobular duct (F). A few stromal cells are also immunostained. E, epithelial cells; S, stromal cells. Bar = 20 μ m.

staining in all positive epithelial cells in acini and ducts. Nuclear staining was also seen in stromal cells, endothelial cells, and lymphocytes.

Localization of AR

About 20% (range, 5–31%) of epithelial cells were immunolabeled, the labeling being restricted to nuclei. Cells were found to be dispersed or formed the internal layer in both acini and intralobular ducts (Figure 1E). In the interlobular ducts, labeled cells were mostly myoepithelial cells (Figure 1F). Some stromal cells also exhibited nuclear staining.

Localization of PRA and PRB

Similar patterns of expression were observed for PRA and PRB, with ~7% (range, 1–27%) of epithelial cells in acini and ducts being labeled. With both antibodies, strong nuclear staining was detected (Figures 2A–2D). Weak to modest staining for PRA was also observed in the cytoplasm of reactive cells (Figures 2A and 2B). In the acini, positive cells were found in the inner layer of epithelial cells (Figures 2A and 2C). In the interlobular ducts, cells staining for either PRA or PRB were located in the outer layer and were then considered myoepithelial cells (Figures 2B and 2D). No stromal cells appeared to be stained, while a few positive lymphocytes were found in 3 of 17 cases.

In all cases, immunolabeling was completely abolished by immunoabsorption of the antibody with the corresponding antigen (data not shown).

Discussion

The human adult female breast consists of a branching, tree-like network of ducts and acini lined by a continuous layer of epithelial cells surrounded by a layer of myoepithelial cells (Russo and Russo 1987). In the present study, we demonstrate the cellular localization of the sex steroid receptors in the adult human mammary gland, using specific antibodies to ER α , ER β , PRA, PRB, and AR, respectively. ER α immunoreactivity was found mostly in epithelial cells of acini and ducts, ~10% of epithelial cells being labeled. It is interesting to note that positive cells were located in the inner layer of epithelial cells in the acini and intralobular ducts, while in the interlobular ducts, positive cells were located in the outer layer. We could occasionally find labeled stromal cells. This finding is in contrast with previous results showing that ER α was detectable only in the nuclei of luminal epithelial cells of ducts and lobules and not at all in any of the other cell types in the mammary gland (Petersen et al. 1987; Clarke et al. 1997). Our observations are in agreement with those from a previous report by Shoker et al. (1999) indicating that ER α expression is low (6% to 8%) in mammary gland epithelial cells in premenopausal women. It has also been previously demonstrated that the human mammary gland contains a small but distinct population of ER α -positive cells, consisting of ~7% of the total epithelial cell population (Petersen et al. 1987). Moreover, 87% of the ER α -positive cells were luminal epithelial cells or occupied an intermediate position in

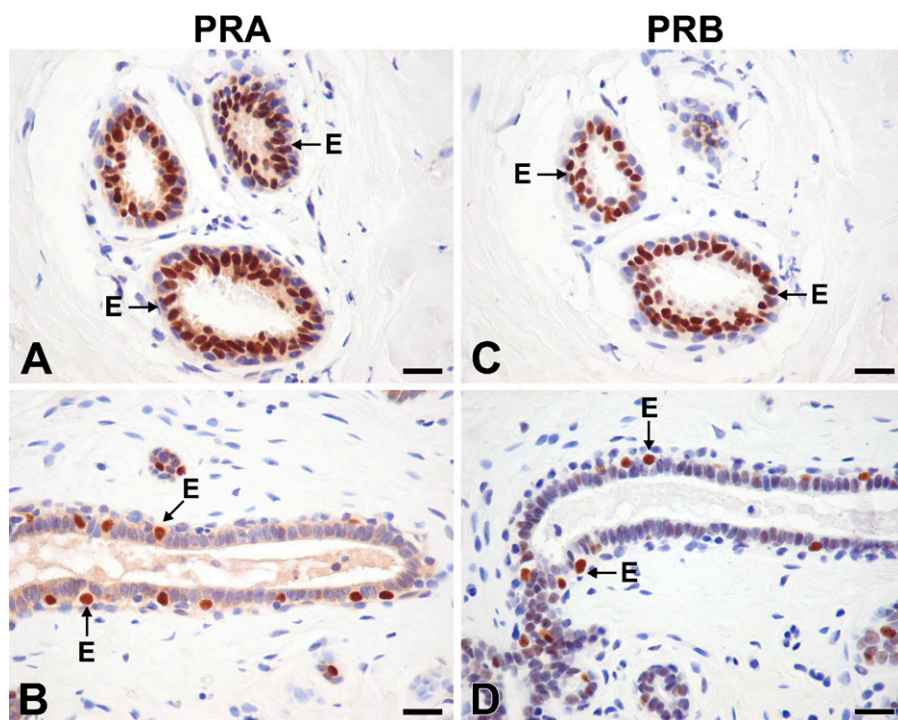

Figure 2 Immunolocalization of PRA (A,B) and PRB (C,D) in human mammary gland. PRA-immunostained nuclei are found in the inner layer of acini and the outer layer of interlobular ducts. Cytoplasmic labeling is also detected in the PRA-expressing cells. PRB staining is restricted to nuclei. As for PRA, the immunopositive cells and the inner layer of acini and outer layer of interlobular ducts are observed. No stromal cells were labeled with either antiserum. E, epithelial cells. Bar = 20 μ m.

the duct wall. Studies of rhesus monkey mammary gland have shown that ER α expression in epithelial cells was decreased and that ER β expression increased during the menstrual cycle (Cheng et al. 2005). On the other hand, it has been shown that in the human mammary gland, ER α expression was at the lowest level in the luteal phase without any variations in ER β expression during the menstrual cycle (Shaw et al. 2002). In the present study, all reduction mammoplasty samples were from premenopausal patients whose menstrual status was unknown, so that we did not attempt to correlate ER receptor expression with the hormonal status of the patients.

In comparison with the expression of ER α , the expression of ER β appears much more widespread, ~70–85% of epithelial cells being positive. Our results with ER β staining are in accordance with previous results showing that ER β is detectable in the nuclei of luminal epithelial, myoepithelial, and endothelial cells and in fibroblasts (Shaw et al. 2002; Speirs et al. 2002). In the rat mammary gland, ~60–70% of epithelial cells expressed ER β at all stages of breast development (Saji et al. 2000). The widespread distribution of ER β suggests multiple roles for ER β in the mammary gland. Information for the respective role of ER α and ER β has been obtained from gene knockout mice. Mammary glands from the ER α knockout (α ERKO) mouse were undeveloped, possessing only a rudimentary ductal structure that emanated from the nipple (Korach et al. 1996; Bocchinfuso and Korach 1997; Bocchinfuso et al. 2000). In contrast, ER β knockout (β ERKO) mice appeared to undergo normal mammary development (Krege et al. 1998). These results demonstrate that the ER α receptor alone is both necessary and sufficient to mediate the morphogenic effects of estrogen on the mammary epithelium. However, it seems likely that ER β plays a dispensable role in the normal mammary gland. In mammary gland hyperplasia, the ratio of ER α to ER β in cases that progressed to carcinoma was significantly higher than in cases that did not progress, suggesting that ER β could modulate ER α transcriptional activity (Shaaban et al. 2005).

In the present study, the staining of both PRA and PRB was detected in the nuclei of ~7% epithelial cells of lobules and ducts. Moreover, PRA immunoreactivity was also observed in the cytoplasm of epithelial cells and occasionally in some lymphocytes. Previous reports showed that PRA and PRB were expressed at similar levels in normal human mammary gland without any variations throughout the menstrual cycle (Mote et al. 2002; Branchini et al. 2009). It has also been reported that PRA and PRB were expressed in very similar patterns during the menstrual cycle in the rhesus monkey mammary gland (Cheng et al. 2005). The expression of both PR types was low in the early follicular stage and increased during late follicular and luteal phases (Cheng

et al. 2005). In the virgin mouse mammary gland, when ductal development is active, the only PR protein isoform expressed was PRA. PRB was abundantly expressed during alveologenesis observed during pregnancy. PRA and PRB colocalization occurred only in a small percentage of cells (Aupperlee et al. 2005b). It has been demonstrated that unequal and nonoverlapping expression of PRA and PRB may be one mechanism contributing to the different activities of PR protein in the mouse (Mote et al. 2006). With the use of PR-null mutant mice (Lydon et al. 1995), PRAKO mice (Mulac-Jericevic et al. 2000), PRBKO mice (Mulac-Jericevic et al. 2003), PRA transgenic mice (Shyamala et al. 1998), and PRB transgenic mice (Shyamala et al. 2000), it has been shown that PRB may mainly mediate ductal branching and lobuloalveolar growth, while PRA may mediate ductal growth in the mouse. According to *in vitro* studies of human breast cancer cell lines, the functional outcome of progesterone signaling is determined by the ratio between PRA and PRB expression (Graham et al. 2005). It has also been shown that the PRA:PRB ratio is very high in breast cancer (Graham et al. 1995; Mote et al. 2002). Recently it has been reported that PRA expression in human breast was decreased during pregnancy, while PRB expression was not significantly modified (Taylor et al. 2009). All these results suggest that PRA and PRB play different roles in the mammary gland.

In the present study, AR immunoreactivity was detected in the nuclei of inner epithelial cells of lobules and myoepithelial cells of interlobular ducts. Some stromal cells also exhibited nuclear staining. Our results agree well with previous findings indicating that AR mRNA is detected in mammary epithelium as well as in scattered stromal cells (Zhou et al. 2000). Ruizeveld de Winter et al. (1991) have reported that inner ductal epithelial lining cells showed a moderate staining reaction. In the present study, we observed that ~20% of epithelial cells were immunopositive. In the rhesus monkey mammary gland, AR was expressed in 59–75% of epithelial cells throughout the menstrual cycle (Cheng et al. 2005). In female mice lacking AR, the development of mammary glands is retarded, with reduced ductal branching in prepubertal stages and decreased lobuloalveolar development (Yeh et al. 2003), suggesting involvement of AR in mammary gland maturation. On the other hand, in intact female monkeys, the AR antagonist flutamide induced a 2-fold increase in mammary gland epithelial cell proliferation (Dimitrakakis et al. 2003). These data, although contradictory, strongly suggest that AR might play a role in development and possibly functions of mammary gland. More studies are required to clarify the exact role of androgens in mammary gland function.

In summary, the present findings clearly demonstrate a cell-specific localization of ER α , ER β , PRA, PRB, and AR in the normal human mammary gland, contributing

to the establishment of sites of action of estrogens, progesterone, and androgens. ER α , PRA, PRB, and AR are expressed mainly in the inner layer of epithelial cells in the lobules and in the outer layer of epithelium in the interlobular ducts. ER α and AR are also expressed in stromal cells. The expression of ER β is more widespread, being detected not only in most of epithelial cells throughout mammary gland but also in stromal cells.

Literature Cited

- Anderson E, Clarke RB (2004) Steroid receptors and cell cycle in normal mammary epithelium. *J Mammary Gland Biol Neoplasia* 9:3–13
- Aupperlee M, Kariagina A, Osuch J, Haslam SZ (2005a) Progesterone and breast cancer. *Breast Dis* 24:37–57
- Aupperlee MD, Haslam SZ (2007) Differential hormonal regulation and function of progesterone receptor isoforms in normal adult mouse mammary gland. *Endocrinology* 148:2290–2300
- Aupperlee MD, Smith KT, Kariagina A, Haslam SZ (2005b) Progesterone receptor isoforms A and B: temporal and spatial differences in expression during murine mammary gland development. *Endocrinology* 146:3577–3588
- Bocchinfuso WP, Korach KS (1997) Mammary gland development and tumorigenesis in estrogen receptor knockout mice. *J Mammary Gland Biol Neoplasia* 2:323–334
- Bocchinfuso WP, Lindzey JK, Hewitt SC, Clark JA, Myers PH, Cooper R, Korach KS (2000) Induction of mammary gland development in estrogen receptor- α knockout mice. *Endocrinology* 141:2982–2994
- Bolander FF Jr (2004) *Molecular Endocrinology*. 3rd ed. London, Elsevier Academic Press, 125–146
- Branchini G, Schneider L, Cericatto R, Capp E, Brum IS (2009) Progesterone receptors A and B and estrogen receptor α expression in normal breast tissue and fibroadenomas. *Endocrine* 35:459–466
- Cheng G, Li Y, Omoto Y, Wang Y, Berg T, Nord M, Vihko P, et al. (2005) Differential regulation of estrogen receptor (ER) α and ER β in primate mammary gland. *J Clin Endocrinol Metab* 90:435–444
- Clarke CL, Sutherland RL (1990) Progesterone regulation of cellular proliferation. *Endocr Rev* 11:266–301
- Clarke RB, Howell A, Potten CS, Anderson E (1997) Dissociation between steroid receptor expression and cell proliferation in the human breast. *Cancer Res* 57:4987–4991
- Dimitrakakis C, Zhou J, Wang J, Belanger A, Labrie F, Cheng C, Powell D, et al. (2003) A physiologic role for testosterone in limiting estrogenic stimulation of the breast. *Menopause* 10:292–298
- Enmark E, Peltö-Huikko M, Grandien K, Lagercrantz S, Lagercrantz J, Fried G, Nordenskjöld M, et al. (1997) Human estrogen receptor β -gene structure, chromosomal localization, and expression pattern. *J Clin Endocrinol Metab* 82:4258–4265
- Fendrick JL, Raafat AM, Haslam SZ (1998) Mammary gland growth and development from the postnatal period to postmenopause: ovarian steroid receptor ontogeny and regulation in the mouse. *J Mammary Gland Biol Neoplasia* 3:7–22
- Graham JD, Clarke CL (2002) Expression and transcriptional activity of progesterone receptor A and progesterone receptor B in mammalian cells. *Breast Cancer Res* 4:187–190
- Graham JD, Yager ML, Hill HD, Byth K, O'Neill GM, Clarke CL (2005) Altered progesterone receptor isoform expression remodels progesterone responsiveness of breast cancer cells. *Mol Endocrinol* 19:2713–2735
- Graham JD, Yeates C, Balleine RL, Harvey SS, Milliken JS, Bilous AM, Clarke CL (1995) Characterization of progesterone receptor A and B expression in human breast cancer. *Cancer Res* 55:5063–5068
- Hofseth LJ, Raafat AM, Osuch JR, Pathak DR, Slomski CA, Haslam SZ (1999) Hormone replacement therapy with estrogen or estrogen plus medroxy progesteroneacetate is associated with increased epithelial proliferation in the normal postmenopausal breast. *J Clin Endocrinol Metab* 84:4559–4565
- Kariagina A, Aupperlee MD, Haslam SZ (2007) Progesterone receptor isoforms and proliferation in the rat mammary gland during development. *Endocrinology* 148:2723–2736
- Kimura N, Mizokami A, Oonuma T, Sasano H, Nagura H (1993) Immunocytochemical localization of androgen receptor with polyclonal antibody in paraffin-embedded human tissues. *J Histochem Cytochem* 41:671–678
- Korach KS, Couse JF, Curtis SW, Wasburn TF, Lindzey JK, Kimbro KS, Eddy EM, et al. (1996) Estrogen receptor gene disruption: molecular characterization and experimental and clinical phenotypes. *Recent Prog Horm Res* 51:159–188
- Korkia P, Stimson GV (1997) Indications of prevalence, practice and effects of anabolic steroid use in Great Britain. *Int J Sports Med* 18:557–562
- Krege JH, Hodgin JB, Couse JF, Enmark E, Warner M, Mahler JF, Sar M, et al. (1998) Generation and reproductive phenotypes of mice lacking estrogen receptor β . *Proc Natl Acad Sci USA* 95:15677–15682
- Leonhardt SA, Boonyaratankornkit V, Edwards DP (2003) Progesterone receptor transcription and non-transcription signaling mechanisms. *Steroids* 68:761–770
- Lydon JP, DeMayo FJ, Funk CR, Mani SK, Hughes AR, Montgomery CA Jr, Shyamala G, et al. (1995) Mice lacking progesterone receptor exhibit pleiotropic reproductive abnormalities. *Genes Dev* 9:2266–2278
- Mangelsdorf DJ, Thummel C, Beato M, Herrlich P, Schutz G, Umesono K, Blumberg B, et al. (1995) The nuclear receptor superfamily: the second decade. *Cell* 83:835–839
- Mote PA, Arnett-Mansfield RL, Gava N, deFazio A, Mulac-Jericevic B, Conneely OM, Clarke CL (2006) Overlapping and distinct expression of progesterone receptors A and B in mouse uterus and mammary gland during the estrous cycle. *Endocrinology* 147:5503–5512
- Mote PA, Bartow S, Tran N, Clarke CL (2002) Loss of co-ordinate expression of progesterone receptors A and B is an early event in breast carcinogenesis. *Breast Cancer Res Treat* 2:163–172
- Mulac-Jericevic B, Lydon JP, DeMayo FJ, Conneely OM (2003) Defective mammary gland morphogenesis in mice lacking the progesterone receptor B isoform. *Proc Natl Acad Sci USA* 100:9744–9749
- Mulac-Jericevic B, Mullinax RA, DeMayo FJ, Lydon JP, Conneely OM (2000) Subgroup of reproductive functions of progesterone mediated by progesterone receptor-B isoform. *Science* 289:1751–1754
- Pelletier G, El-Alfy M (2000) Immunocytochemical localization of estrogen receptors α and β in the human reproductive organs. *J Clin Endocrinol Metab* 85:4835–4840
- Petersen OW, Hoyer PE, van Deurs B (1987) Frequency and distribution of estrogen receptor-positive cells in normal, nonlactating human breast tissue. *Cancer Res* 47:5748–5751
- Ruizeveld de Winter JA, Trapman J, Vermeij M, Mulder E, Zegers ND, van der Kwast TH (1991) Androgen receptor expression in human tissues: an immunohistochemical study. *J Histochem Cytochem* 39:927–936
- Russo J, Ao X, Grill C, Russo IH (1999) Pattern of distribution of cells positive for estrogen receptor α and progesterone receptor in relation to proliferating cells in the mammary gland. *Breast Cancer Res Treat* 53:217–227
- Russo J, Russo IH (1987) Development of the human mammary gland. In Neville MC, Daniel CW, eds. *The Mammary Gland*. New York, Plenum Publishing, 67–93
- Saji S, Jensen EV, Nilsson S, Rylander T, Warner M, Gustafsson JA (2000) Estrogen receptors α and β in the rodent mammary gland. *Proc Natl Acad Sci USA* 97:337–342
- Shaaban AM, Jarvis C, Moore F, West C, Dodson A, Foster CS (2005) Prognostic significance of estrogen receptor β in epithelial hyperplasia of usual type with known outcome. *Am J Surg Pathol* 29:1593–1599
- Shaw JA, Udokang K, Mosquera JM, Chauhan H, Jones JL, Walker

- RA (2002) Oestrogen receptors alpha and beta differ in normal human breast and breast carcinomas. *J Pathol* 198:450–457
- Shoker BS, Jarvis C, Clarke RB, Anderson E, Hewlett J, Davies MP, Sibson DR, et al. (1999) Estrogen receptor-positive proliferating cells in the normal and precancerous breast. *Am J Pathol* 155: 1811–1815
- Shyamala G, Chou YC, Louie SG, Guzman RC, Smith GH, Nandi S (2002) Cellular expression of estrogen and progesterone receptors in mammary glands: Regulation by hormones, development and aging. *J Steroid Biochem Mol Biol* 80:137–148
- Shyamala G, Louie SG, Camarillo IG, Talamantes F (1999) The progesterone receptor and its isoforms in mammary development. *Mol Genet Metab* 68:182–190
- Shyamala G, Yang X, Cardiff RD, Dale E (2000) Impact of progesterone receptor on cell-fate decisions during mammary gland development. *Proc Natl Acad Sci USA* 97:3044–3049
- Shyamala G, Yang X, Silberstein G, Barcellos-Hoff MH, Dale E (1998) Transgenic mice carrying an imbalance in the native ratio of A to B forms of progesterone receptor exhibit developmental abnormalities in mammary glands. *Proc Natl Acad Sci USA* 95: 696–701
- Speirs V, Adams IP, Walton DS, Atkin SL (2000) Identification of wildtype and exon 5 deletion variants of estrogen receptor β in normal human mammary gland. *J Clin Endocrinol Metab* 85: 1601–1605
- Speirs V, Skliris GP, Burdall SE, Carder PJ (2002) Distinct expression patterns of ER alpha and ER beta in normal human mammary gland. *J Clin Pathol* 55:371–374
- Tacha DE, Chen TY (1994) Modified antigen retrieval procedure: calibration technique for microwave ovens. *J Histotechnol* 17: 365–366
- Taylor D, Pearce CL, Hovanessian-Larsen L, Downey S, Spicer DV, Bartow S, Pike MC, et al. (2009) Progesterone and estrogen receptors in pregnant and premenopausal non-pregnant normal human breast. *Breast Cancer Res Treat* 118:161–168
- Tsai MJ, O'Malley BW (1994) Molecular mechanisms of action of steroid/thyroid receptor superfamily members. *Annu Rev Biochem* 63:451–486
- Von Schoultz B (2007) Androgens and the breast. *Maturitas* 57:47–49
- Yeh S, Hu YC, Wang PH, Xie C, Xu Q, Tsai MY, Dong Z, et al. (2003) Abnormal mammary gland development and growth retardation in female mice and MCF7 breast cancer cells lacking androgen receptor. *J Exp Med* 198:1899–1908
- Zeps N, Bentel JM, Papadimitriou JM, Dawkins HJ (1999) Murine progesterone receptor expression in proliferating mammary epithelial cells during normal pubertal development and adult estrous cycle. Association with $\text{er}\alpha$ and $\text{er}\beta$ status. *J Histochem Cytochem* 47:1323–1330
- Zhou J, Ng S, Adesanya-Famuyiwa O, Anderson K, Bondy CA (2000) Testosterone inhibits estrogen-induced mammary epithelial proliferation and suppresses estrogen receptor expression. *FASEB J* 14:1725–1730