

REVIEW ARTICLE

Current Diagnosis and Treatment of Spondylodiscitis

Rolf Sobottke, Harald Seifert, Gerd Fätkenheuer, Matthias Schmidt, Axel Goßmann, Peer Eysel

SUMMARY

Introduction: Infection of the spinal column is rare, and often recognized and treated too late. Spondylodiscitis is osteomyelitis of the spine and can cause severe symptoms. Hospital mortality is in the region of 2% to 17%.

Methods: Selective literature review and results of the authors' own research.

Results: The incidence of pyogenic spondylodiscitis is around 1 : 250 000, which represents around 3% to 5% of osteomyelitis as a whole. 10% to 15% of all vertebral infections can be ascribed to exogenous spondylodiscitis, with *Staphylococcus aureus* as the commonest pathogen, 2% to 16% of which are reported to be MRSA (methicillin-resistant *S. aureus*). Catheter-related, nosocomial infection with MRSA is a key cause for spondylodiscitis. 50% of all skeletal tuberculooses are found in the spine.

Discussion: Spondylodiscitis should be borne in mind in cases of diffuse back pain and non-specific symptoms. MRI is the diagnostic modality of choice for detecting spondylodiscitis. Thanks to precise monitoring of conservative treatments and primarily stable surgical techniques, prolonged immobilization of the patient is no longer necessary nowadays.

Dtsch Arztebl Int 2008; 105(10): 181–7
DOI: 10.3238/arztebl.2008.0181

Key words: spondylitis, spondylodiscitis, vertebral osteomyelitis, spinal infection, spine

Spondylitis is osteomyelitis of the spinal column. This is defined as infection accompanied by destruction of the vertebral bodies, starting at the endplates, but with secondary involvement of the intervertebral discs. The term "spondylodiscitis" means primary infection of the intervertebral disc by a pathogen, with secondary infection of neighboring vertebral bodies. At diagnosis, inflammatory changes in both the vertebral bodies and intervertebral discs are usually evident in the x-ray, so that the origin of the bacterial infection is no longer clear. For this reason, both terms are used (1–5).

The average period between the first symptoms and diagnosis has been reported to be two to six months (3–10). This delay is because the symptoms are often diffuse. During primary medical care, the patients are frequently thought to be suffering from degenerative diseases of the spinal column. They are then treated correspondingly, even though the prognosis is better with early diagnosis.

The prognosis of spondylodiscitis was unfavorable before antibiotics became available. Even today, it is potentially fatal. Current studies report that the mean time in hospital is from 30 to 57 days and that hospital mortality is from 2% to 17% (3, 7–9, 11, 12).

This review article is based on a selective review of the literature and on our own research.

Path of infection

A distinction is made between endogenous and exogenous paths of infection. Endogenous spondylodiscitis is mostly preceded by infection distant from the vertebral bodies. This infection is then spread by the blood, leading to colonization of one or several vertebral bodies by the pathogen. In principle, dissemination can be through either the arteries or the veins. Inflammation usually spreads in the ventral sections of the spinal column. The primary focus of infection is frequently no longer recognizable when spondylodiscitis is diagnosed in the clinic. Exogenous spondylodiscitis can be caused by operations or by injections near the spinal column. On the other hand, spinal column infections can also arise from the lymphatic system and be continuously spread by this (1, 3).

Klinik und Poliklinik für Orthopädie der Universität zu Köln: Dr. med. Sobottke, Prof. Dr. med. Eysel

Institut für medizinische Mikrobiologie, Immunologie und Hygiene der Universität zu Köln: Prof. Dr. med. Seifert

Klinik I für Innere Medizin, Klinische Infektiologie, Klinikum der Universität zu Köln: Prof. Dr. med. Fätkenheuer

Klinik und Poliklinik für Nuklearmedizin der Universität zu Köln: PD Dr. med. Schmidt

Institut für Radiologische Diagnostik der Universität zu Köln: Dr. med. Goßmann

BOX

Relative frequency of pathogens causing non-specific spondylodiscitis (Nolla et al. [9])

Staphylococci, 39%

- Staphylococcus aureus, 36%
- Staphylococcus epidermis, 3%

Gram-negative bacteria, 39%

- Escherichia coli, 23%
- Pseudomonas aeruginosa, 5%
- Eikenella corrodens, 3%
- Proteus mirabilis, 3%

Streptococci, 19%

- Streptococcus sanguis, 8%
- Streptococcus agalactiae, 5%

Spectrum of pathogens

Possible pathogens include bacteria, fungi, or (more rarely) parasites. Most infections are bacterial. Depending on the pathogen, a distinction is made between specific and non-specific spondylitis (1, 5, 6) (box).

The most frequent bacterial pathogen is Staphylococcus aureus, with an incidence of between 30% and 80% (1, 5–10, 12, 14).

Specific spondylitis always occurs by the endogenous path. Skeletal tuberculosis is found in 3% to 5% of HIV-negative tuberculosis patients and in up to 60% of HIV-positive tuberculosis patients (15). Half of all skeletal tuberculosis occur in the spinal column (15, 16).

Epidemiology

The incidence of non-specific spondylodiscitis is about 1 : 250 000 (1, 3, 5), corresponding to about 3% to 5% of all cases of osteomyelitis (1, 3, 5–7). Men are up to three times more often affected than women (3, 4, 6–9, 11, 12, 14).

Although patients may be in any age group, spondylodiscitis is most frequent in the fifth to seventh decades of life (4, 6, 8, 9, 11–14, 17).

Spondylodiscitis may occur after lumbar operations on intervertebral discs; the frequency depends on the invasiveness of the operation and is given as between 0.1% and 0.6% for microsurgical operations and from 1.4% to 3% for macrosurgical operations (5, 18–20). 10% to 15% of all vertebral infections can be ascribed to exogenous spondylodiscitis (3, 4, 8, 14, 17).

Predisposition

Predisposing factors include age, multimorbidity, diabetes mellitus, cardiovascular diseases, obesity, renal failure, chronic hepatitis, rheumatic diseases, chronic steroid intake, cancer, administration of immunosuppressives, preceding systemic diseases, old tuberculosis, prior visceral operations, sickle cell anemia, drug abuse, and HIV (3–9, 14, 17).

Differential diagnoses

Differential diagnoses include erosive osteochondrosis, osteoporotic and pathological fracture, cancer-related destruction, ankylosing spondylarthritis, and Scheuermann's disease.

Diagnosis

Clinical examination

The clinical examination includes inspection concentrating on local changes and taking a detailed neurological status. There is typically pain on heel strike, impaction, and percussion, but little local pain on pressure. The patient takes a relieving posture and avoids stressing the ventral sections of the spinal column. In particular, inclination and re-erection are described as being painful.

Laboratory

The laboratory parameters to be determined are leukocytes, C-reactive protein (CRP), and erythrocyte sedimentation rate (ESR). In patients with acute disease, there is a massive increase in the inflammation parameters and in the ESR. In patients with chronic disease, these may be normal or exhibit threshold increases. There may be no leukocytosis, but a marked increase in CRP is typical (1, 5).

Radiology

Conventional x-rays – If a patient suffers from diffuse pain in the spinal column, the first investigation is to take a conventional x-ray, although this procedure is unreliable in the early phase of spondylodiscitis, as there are usually no skeletal changes (1, 6, 14). Even in the

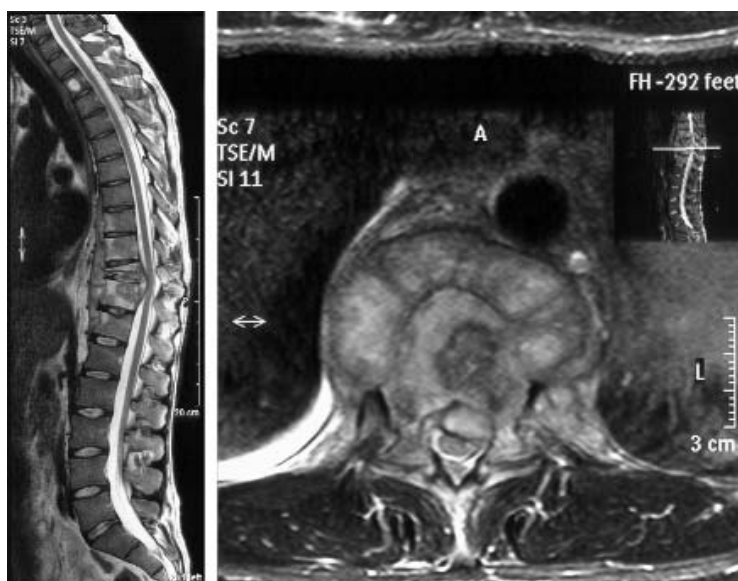

Figure 1: MRI: sagittal and axial cross-sections: T1 and contrast medium in a patient with specific spondylitis (atypical mycobacteria: *Mycobacterium xenopi*) at the level of thoracic vertebral body 10

later stages, the radiological changes may only be slight and may be impossible or difficult to distinguish from degenerative diseases of the spinal column.

Magnetic resonance imaging (MRI) – MRI is the diagnostic procedure of choice if spondylodiscitis is suspected. This provides an image of the whole length of the spinal column, so that infection of other sections can also be detected. This procedure also reliably detects any spread of the inflammation to the paravertebral or spinal space (13, 14, 21, 22) (*figure 1*).

Computed tomography (CT) – Computed tomography is inferior to magnetic resonance imaging with respect to the specificity and sensitivity in the diagnosis of spondylitis (13, 14, 21, 22). On the other hand, computed tomography provides a much more detailed image of bone destruction (14). Moreover, computed tomography can provide good images of paravertebral abscesses after administration of contrast medium (14). Computed tomography is indicated when magnetic resonance imaging is not possible, perhaps because the patient wears a cardiac pacemaker.

Multiple phase scintigraphy – With skeletal scintigraphy, it is not possible to distinguish between infections of the bone and activated osteochondroses. This is therefore not the diagnostic method of first choice (23). On the other hand, a normal skeletal scintigram provides very reliable evidence for the absence of osseous inflammation.

Inflammation scintigraphy with labeled leukocytes or Tc-99m-labeled antibodies – Leukocyte scintigraphy is a supplement to multiphase scintigraphy, in which radioactively labeled native blood cells or (now preferably) Tc-99m-labeled anti-granulocyte antibodies are used to detect inflammatory changes in bone tissue. However, anti-granulocyte antibodies also label hematopoiesis in the bone marrow, so that the spinal column is subject to physiological enrichment. Inflammation scintigraphy is therefore more suitable for the extremities.

Positron emission tomography with fluorine-18 fluorodeoxyglucose (F-18 FDG PET) – F-18 FDG PET is of increasing importance in the diagnosis of spondylodiscitis. There is hardly any physiological enrichment of F-18 FDG in the bone marrow or the spinal column, so that inflammatory processes are imaged as "hot spots." The degree of uptake of F-18 FDG is linked to the enhancement of glucose metabolism in the inflammatory cells. The advantages of F-18 FDG PET include the rapid imaging and the relatively low exposure to radiation (3.7 to 7.4 mSv) (23). In contrast to MRI, it is perfectly possible to distinguish between initial spondylodiscitis and degenerative changes in the vertebral body endplates. On the other hand, specific differentiation from malignant processes may present a problem (23, 24) (*figure 2, table*).

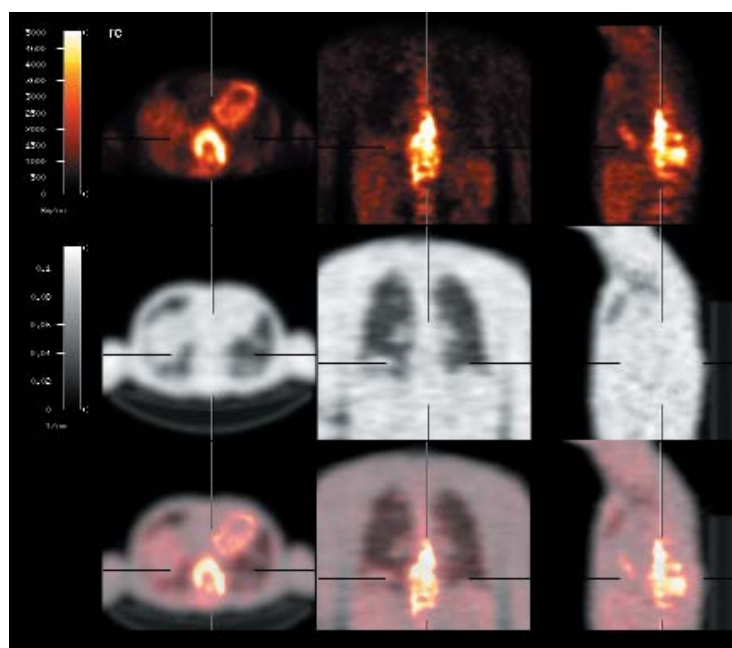

Figure 2: Fluorine-18 fluorodeoxyglucose PET (FDG PET) shows marked excess enrichment over several segments (circa thoracic vertebral bodies 9 to 12), with a standard uptake value (SUV max) of 9.1.

Pathogen detection

Specific antibiotic therapy is one of the keystones of spondylodiscitis treatment and this necessitates specific identification of the decisive pathogen and determination of its sensitivity to antibiotics. Overall, the pathogen can be detected in 49% to 83% of cases – more often in acute than in chronic cases. One of the main reasons for failure to identify the pathogen is prior systemic antibiotic therapy (3, 4, 7, 8, 10). For this reason, it is particularly important only to start antibiotic therapy after the material for the microbiological diagnosis has already been isolated. If antibiotic treatment had already started, the authors have considered its discontinuation for some days up to the puncture of the focus of infection, coupled to close monitoring of the course of the disease.

Blood culture – Blood culture is the easiest procedure to detect the pathogen. A positive culture can be expected in as many as 70% of patients not previously treated with antibiotics. The authors recommend that at least two to three pairs of blood cultures should be taken. The pathogen is often successfully detected, not only in the acute phase of fever or with septic disease, but also in clinically bland cases and afebrile patients (9).

Biopsy – Other possible ways of detecting the pathogen are to use a percutaneous punch under anesthesia and CT-guided fine needle puncture. The latter can be performed during the same session, to lay a drain to reduce stress on the abscess. A disadvantage of CT-guided puncture is that it gives relatively low quantities of tissue, so that pathogens are only successfully detected in about half of the patients (2, 3, 9).

TABLE

Overview of sensitivity and specificity (1, 5, 23, 24, 25)

Percentage	Native x-Ray	Scintigraphy	Inflammation Scintigraphy	F-18 FDG PET	Magnetic Resonance Imaging
Sensitivity	82	90	–	100	96–100
Specificity	57	78	31–76	–	92

Intraoperative sampling – Intraoperative removal of tissue samples is the most reliable method of detecting the pathogen, as it gives relatively large quantities of tissue (3–6, e1). The pathogen detection rate is then about 75% (9) (*figure 3*).

Treatment

Basic principle

Because of the very inhomogenous group of patients and the differences in treatment, the establishment of standard therapeutic guidelines is only possible to a limited extent (e7). There have not yet been any prospective randomized trials and the level of evidence for treatment recommendations does not exceed level C (e7).

The essential elements for successful treatment leading to cure of spondylodiscitis are the fixation of the affected section of the spinal column, antibiotic therapy, and (depending on the severity of the condition) debridement and decompression of the spinal canal. If at all possible, specific intravenous antibiotic therapy should only be started after the pathogen has been detected and the resistogram prepared. If the patient is extremely ill and treatment is urgently required, blood cultures are taken and therapy is started with the antibiotics appropriate for the commonest pathogens for spondylodiscitis – *Staphylococcus aureus* and *Escherichia coli*. There are no published standard guidelines for the duration of the antibiotic therapy. It is generally recommended to administer the antibiotics for at least two to four weeks and parenterally – as the bioavailability is usually better then.

The individual patient can be switched earlier to oral administration, if his or her general condition has improved and the clinical chemical inflammation parameters have normalized or greatly improved. Oral antibiotic therapy is possible if the active substance has high oral bioavailability, as is the case with the fluoroquinolones, clindamycin, and linezolid. Linezolid is particularly indicated for the treatment of MRSA infections, although treatment over several weeks may cause problems, because of the risk of hematological side effects (9, e2).

Oral antibiotic therapy for a period of six weeks to three months is recommended for non-specific spondylodiscitis (1, 5, 6, 8, 11, e2, e3).

The duration of treatment should be extended for patients at risk. The authors perform antibiotic therapy for up to six weeks after normalization of the inflammation parameters.

If there is a strong suspicion of tubercular spondylodiscitis, tuberculostatic therapy can be initiated. However, the course of the disease in these cases is mostly not particularly fulminant, so that one can wait for the result of the pathogen diagnosis. To assure care and prevent recurrences, the antitubercular chemotherapy should last for 18 to 24 months, although there are no unambiguous prospective scientific data on the matter.

If there is a fungal infection, appropriate antimycotic treatment must be started (e4). In general, it is difficult to detect fungi as pathogens of spondylodiscitis and antimycotic therapy presents problems. Ooij et al. therefore recommend early surgery (e5).

Treatment must also obviously include effective analgesia, as some patients suffer severe pain.

Conservative treatment

Conservative treatment can be considered if the clinical symptoms and destruction are relatively mild or the risk of operation appears to be too great (4, 7). As the patients with this disease are mostly older and in poorer general condition, the option of a conservative procedure is often worth considering. The main problem in conservative treatment is to achieve adequate fixation of the affected section of the spinal column. Reclining orthoses distribute the stress over the unaffected spinal column joints, thus decreasing stress in the infected ventral area (5). The patient can be fully

FIGURE 3



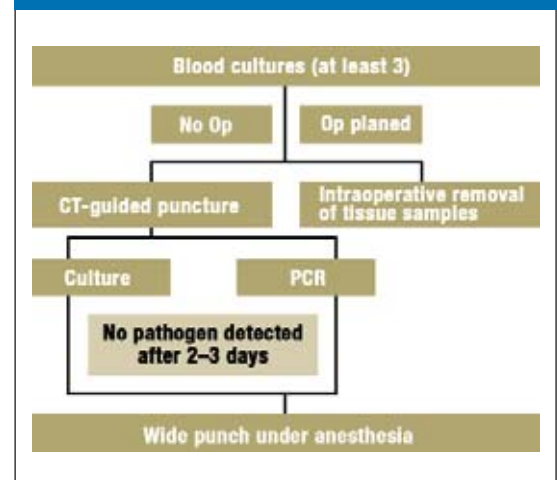

Algorithm for the intraoperative removal of tissue samples

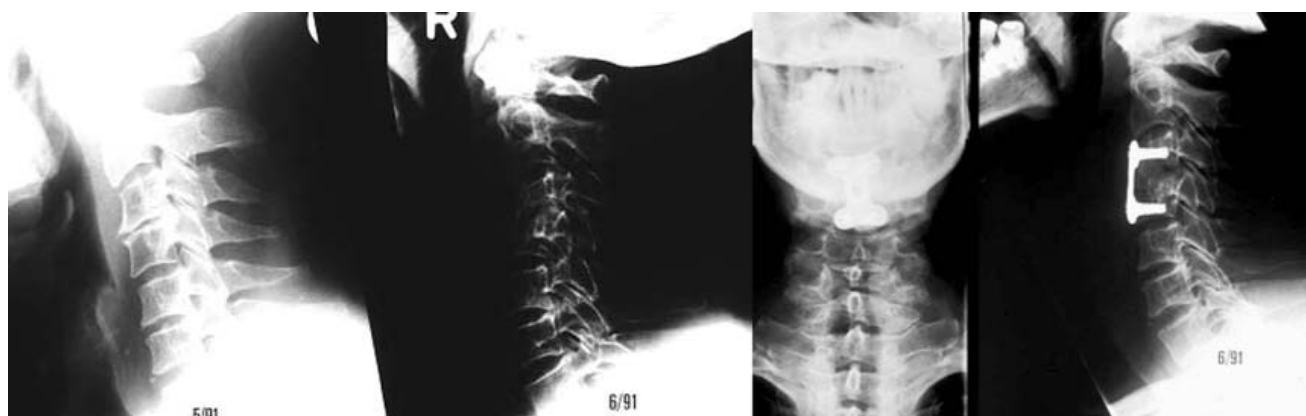

Figure 4: Cervical non-specific spondylodiscitis in cervical vertebral bodies 3/4 and postoperative native radiological follow-up with properly positioned bone span and plate

mobilized in the orthosis. If however there are major defects in the ventral column or the lower lumbar column or the lumbosacral border is affected, the necessary fixation can only be achieved by at least six weeks' bed rest (1, 5). The mobilization of the patient is only recommended once osseous infiltration becomes visible. Aside from the risk of immobilization, there is a high rate of pseudoarthroses (16% to 50%), which may eventually lead to kyphotic malposition and chronic pain syndrome (1–5). If there is no fusion reaction, continuing destruction, or no clinical improvement, it is not promising to continue conservative treatment beyond four to six weeks (4, 5, 7). Although protracted bed rest used to be prescribed, this practice is now being abandoned.

Surgery

Indications for emergency surgery in spondylodiscitis include losses in neurological function and sepsis, instability, threatened or current deformities, intraspinal space-occupying lesions, unclear etiology with possible malignant processes, and failure of conservative therapy. Relative OP indications are uncontrollable pain and the patient's lack of compliance with conservative treatment (1, 3, 5, 6, 11).

The objectives of the operation are to remove the septic focus, simultaneously to detect the pathogen and to stabilize the infected section of the spinal column, followed by formation of fused vertebrae. This provides a more reliable and more rapid treatment of the consequences of the infection. Rapid postoperative mobilization is also possible (2, 4, e1).

The established standard procedure involves debridement and span interposition, followed by instrumented stabilization. This has the advantages of more rapid postoperative mobilization and lower rates of pseudoarthroses and kyphotic malposition (3–5).

The implantation of osteosynthesis material in an infected wound area can lead to microbial colonization of the metal surface and persistent infection. This risk is reduced by thorough debridement, with simultaneous application of an antibiotic carrier (1). Titanium implants are now mostly used and these are

apparently not associated with an increased rate of recurrence (10, e6).

The recommendations for the operative strategy are still a highly controversial issue (1, 3–8, 10, 11). The operation for spondylodiscitis can be monolateral or bilateral. The monolateral operation has the advantage that the patient can recover from the first operation. The second operation then takes place one or two weeks later, depending on how well the patient has recovered.

There is also a variety of recommendations for osteosynthetic stabilization. There are recommendations for purely ventral, purely dorsal, or combined dorsoventral (or ventrodorsal) stabilization (1–7, 10, 11) (figures 4, 5).

Prognosis

There are frequently residual symptoms after either conservative or operative treatment of spondylodiscitis.

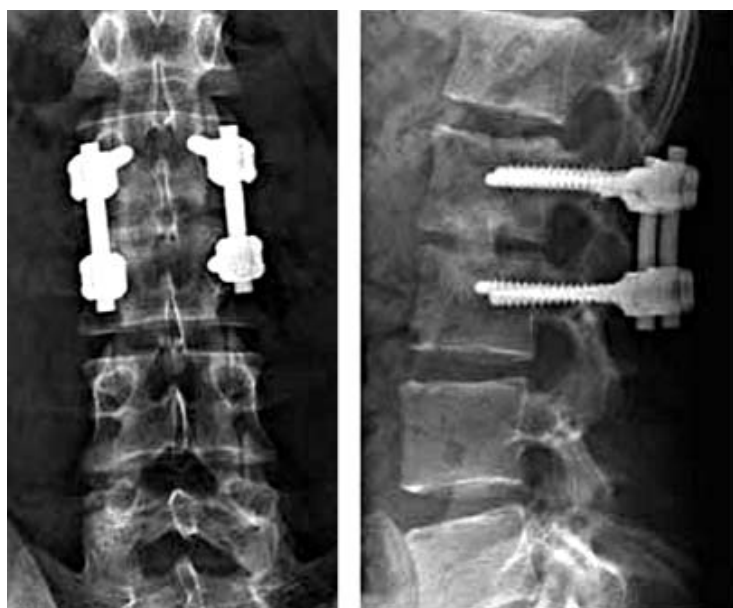

Figure 5: Three month postoperative native radiological follow-up after bilateral dorsoventral spondylosis of thoracic vertebral bodies 2 and 3



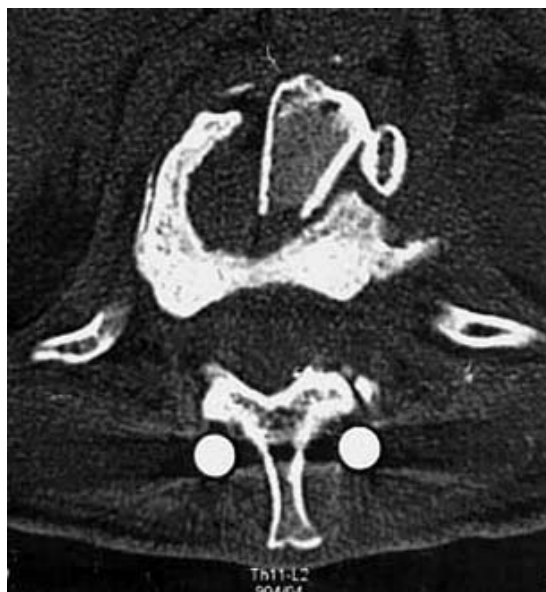

Figure 6: CT in recurrent spondylodiscitis one year after dorsoventral fusion

These are due to destruction and secondary degeneration of the neighboring segments after the inflammation has subsided. Using the questionnaire Short Form 36 (SF-36), Woertgen et al. performed a non-randomized, retrospective study of the neurological results and the health-related quality of life on 62 patients with spondylitis 16.4 months after either conservative treatment (45%) or surgery (55%). The authors showed that motor deficits persisted in 30% of patients with preoperative neurological deficits, and hypesthesia in 90%. They also reported that the quality of life was much lower than for the normal population. The patients who had been operated exhibited a somewhat better quality of life and significantly better patient satisfaction (12). Lerner et al. found that the neurological situation was improved in 76% of 25 spondylodiscitis patients with neurological deficits after 2.6 years, although there was no change in 20%. Ability to walk could be restored in 75% of patients with acute cross-section (10). Similar results have been reported in other publications (3, 17).

The rate of recurrence has been reported as lying between 0% and 7% (2–4, 10, 11, 17). At a follow-up after a mean of 5.4 years, Frangen et al. found five patients in a group of 69 who were suffering from recurrent spondylodiscitis (3) (*figure 6*).

Conflict of interest statement

Professor Seifert has received lecture honoraria and travel funds from Pfizer. The other authors declare that there is no conflict of interest in the sense of the guidelines of the International Committee of Medical Journal Editors.

Manuscript received on 27 April 2007, revised version accepted on 26 November 2007.

Translated from the original German by Rodney A. Yeates, M.A., Ph.D.

REFERENCES

1. Cramer J, Haase N, Behre I, Ostermann PAW: Spondylitis und Spondylodiscitis. Trauma und Berufskrankheit 2003; 5: 336–41.
2. Eysel P, Hopf C, Meurer A: Korrektur und Stabilisierung der infektbedingten Wirbelsäulendeformität. Orthopädische Praxis 1994; 11: 696–703.
3. Frangen TM, Källicke T, Gottwald M et al.: Die operative Therapie der Spondylodiscitis. Eine Analyse von 78 Patienten. Der Unfallchirurg 2006; 109: 743–53.
4. Klöckner C, Valencia R, Weber U: Die Einstellung des sagittalen Profils nach operativer Therapie der unspezifischen destruirenden Spondylodiscitis: ventrales oder ventrodorsales Vorgehen – ein Ergebnisvergleich. Orthopäde 2001; 30: 965–7.
5. Eysel P, Peters KM: Spondylodiscitis. In: Peters KM, Klosterhalfen B (eds.): Bakterielle Infektionen der Knochen und Gelenke. Stuttgart: Enke 1997; 52–93.
6. Müller EJ, Russe OJ, Muhr G: Osteomyelitis der Wirbelsäule. Orthopäde 2004; 33: 305–15.
7. Schinkel C, Gottwald M, Andress H-J: Surgical Treatment of Spondylodiscitis. Surgical Infections 2003; 4: 387–91.
8. Butler JS, Shelly MJ, Timlin M, Powderly WG, O'Byrne JM: Non tuberculous pyogenic spinal infection in adults: a 12-year-experience from a tertiary referral centre. Spine 2006; 31: 2695–700.
9. Nolla JM, Ariza J, Gomez-Vaquero C, Fiter J et al.: Spontaneous pyogenic vertebral osteomyelitis in non-drug-users. Semin Arthritis Rheum 2002; 31: 271–8.
10. Lerner T, Hackenberg L, Rösler S, Joosten U, Halm H, Liljenqvist U: Operative Therapie der unspezifischen und spezifischen Spondylodiscitis. Z Orthop 2005; 143: 204–12.
11. Linhardt O, Matussek J, Refior HJ, Krödel A: Long-term results of ventro-dorsal versus ventral instrumentation fusion in the treatment of spondylitis. Int Orthop 2006 May 17; (Epub ahead of print, PMID: 16708233).
12. Woertgen C, Rothoerl RD, Englert C, Neumann C: Pyogenic spinal infections and according to the 36-Item Short Form Health Survey. J Neurosurg Spine 2006; 4: 441–6.
13. Chang MC, Wu HTH, Lee CH, Liu CL, Chen TH: Tuberculous spondylitis and pyogenic spondylitis: comparative magnetic resonance imaging features. Spine 2006; 31: 782–8.
14. Maiuri F, Iaconetta G, Gallicchio B, Manto A, Briganti F: Spondylodiscitis: clinical and magnetic resonance diagnosis. Spine 1997; 22: 1741–6.
15. Moon MS: Tuberculosis of the spine. Controversies and a new challenge. Spine 1997; 22: 1791–7.
16. Tuli SM: General principles of osteoarticular tuberculosis. Clin Orthop 2002; 398: 11–9.
17. Heyde CE, Boehm H, El Saghir H, Tschöke SK, Kayser R: Surgical treatment of spondylodiscitis in the cervical spine: a minimum 2-year follow-up. Eur Spine J 2006; 15: 1380–7.
18. Lindholm TS, Pyökkänen P: Discitis following removal of intravertebral disc. Spine 1982; 7: 618–22.
19. Osti OL, Frazer RD, Roberts B, Vernon-Roberts B: Discitis after discography. The role of prophylactic antibiotics. J Bone Joint Surg Br 1990; 72: 271–4.
20. Krämer J, Hasenbring M, Theodoridis T, Wilke H: Bandscheibenbedingte Erkrankungen. 5. Auflage. Stuttgart: Thieme 2006; 273.
21. Glaser C, Matzko M, Reiser M: Chronische Infektionen des Skelettsystems. Radiologe 2000; 40: 547–56.
22. Wilkström M, Vogel J, Rilling N: Die infektiöse Spondylitis. Radiologe 1997; 37: 139–44.
23. Risse JH, Grünwald F, Gassel F, Biersack HJ, Schmitt O: Fluorine-18-fluoro-deoxyglucose positron emission tomography findings in

- spondylodiscitis: preliminary results. Eur Spine J 2001; 10: 534–9.
24. Stumpe K, Zanetti M, Weishaupt D, Hodler J, Boos N, Schulthess GK: 1.FDG Positron Emission Tomography for differentiation of degenerative and infectious endplate abnormalities in the lumbar spine detected on MR-imaging. AJR 2002; 179: 1151–7.
25. Modic MT, Feiglin DH, Piraino DW et al.: Vertebral osteomyelitis. assessment using MR. Radiology 1985; 157: 157–66.

Corresponding author

Dr. med. Rolf Sobotke
Klinik und Poliklinik für Orthopädie der Universität zu Köln
Joseph-Stelzmann-Str. 9
50924 Köln, Germany
sobottke@gmx.de



For e-references please refer to:
www.aerzteblatt-international.de/ref1008

REVIEW ARTICLE

Current Diagnosis and Treatment of Spondylodiscitis

Rolf Sobottke, Harald Seifert, Gerd Fätkenheuer, Matthias Schmidt, Axel Goßmann, Peer Eysel

E-REFERENCES

- e1. Eysel P, Hopf Ch, Vogel I, Rompe JD: Primary stable anterior instrumentation or dorsoventral spondylodesis in spondylodiscitis? Results of a comparative study. *Eur Spine J* 1997; 6: 152–7.
- e2. Lew DP, Waldvogel FA: Osteomyelitis. *Lancet* 2004; 364: 369–79.
- e3. Lazzarini L, Lipsky BA, Mader JT: Antibiotic treatment of osteomyelitis: what have we learned from 30 years of clinical trials? *Int J Infect Dis* 2005; 9: 127–38.
- e4. Kim CW, Perry A, Currier B, Yaszemski M, Garfin S: Fungal infections of the spine. *Clin Orthop Relat Res* 2006; 444: 92–9.
- e5. Ooi J A, Beckers JM, Herpers MJ, Walenkamp GH: Surgical treatment of aspergillus spondylodiscitis. *Eur Spine J* 2000; 9: 75–9.
- e6. Oga M, Arizono T, Takasita M, Sugioka Y: Evaluation of the risk of instrumentation as a foreign body in spinal tuberculosis. *Spine* 1993; 18: 1890–4.
- e7. Grados F, Lescure FX, Senneville E, Flipo RM, Schmit JL, Fardellone P: Suggestion for managing pyogenic (non-tuberculous) discitis in adults. *Joint Bone Spine* 2007; 74: 133–9.