

The patient underwent EUA rectum; no abscess, fissure or fistula was found. Rigid sigmoidoscopy revealed diffuse non-specific redness of the rectal mucosa just beyond the dentate line. Random biopsies were taken. Post operatively the patient continued to experience severe pain and remained incontinent.

Pathology showed multiple fragments of rectal mucosa heavily infiltrated by a diffuse and sheeted proliferation of lymphoid cells with intermediate sized nuclei and little cytoplasm. The appearances were those of Non-Hodgkin's lymphoma - intermediate to high grade B-cell type. CT scan revealed significant soft tissue thickening of the anus extending into the proximal rectum. Maximum size measured 7cm. There was a suspicious lesion in the liver, which was confirmed to be lymphomatous on targeted ultrasound scan. There was no evidence of lymphadenopathy.

Due to liver involvement and infiltration around the anus the patient was started on chemotherapy (CHOP). The pain and incontinence all but disappeared after the first dose of chemotherapy and the tumour shrank significantly. Only slight thickening remained in the bowel wall at end of 2 years on repeat CT scan. The liver lesion remained unchanged. The patient remains well and asymptomatic after four years.

Discussion: Most cases of perianal pain are due to fissure in ano, perianal abscess, fistula in ano and low rectal or infiltrating carcinoma of the anal canal.

Lymphoma of the rectum is a rare condition and accounts for less than 1% of rectal malignancies. Involvement of the anal canal and the sphincters is even rarer.^{1,2} Lymphoma of the rectum accounts for only 4% of GI lymphomas.³ Primary colorectal lymphoma may present in a myriad of ways including perianal pain 9%, incontinence 2% or simply as an incidental finding 9%.⁴

This patient's perianal pain did not seem unusual at the beginning. The history of incontinence did raise the possibility of an infiltrating malignancy but the short one week history and the absence of any induration on examination led us to believe otherwise. The patient had no other constitutional symptoms to direct us towards the diagnosis of a malignancy or even abscess. The difference in the examination findings between different examiners and absence of an obvious cause such as fissure or abscess raised suspicions towards an unusual cause.

Conclusion: Careful EUA and random rectal biopsy may be indicated in all patients with acute perianal pain with no evidence of usual causes such as abscess, fissure and fistula.

Chaitanya Mehta*, *Senior House Officer*

David McCrory, *Consultant Surgeon*

Department of Surgery Whiteabbey Hospital. Newtownabbey. BT37 9RH. United Kingdom

chaitanyamehta@hotmail.com

1. Perry PM, Cross RM, Morson BC. Primary malignant lymphoma of the rectum (22 cases). *Proc R Soc Med* 1972;**65**(1):72.
2. Devine RM, Beart RW, Wolff BG. Malignant lymphoma of the rectum. *Dis Colon Rectum* 1986;**29**(12):821-824.

3. Wychulis AR, Beahrs OH, Woolner LB. Malignant lymphoma of the colon. *Arch Surg* 1966;**93**(2):215-25.
4. Shepherd NA, Hall PA, Coates PJ, Levison DA. Primary malignant lymphoma of the colon and rectum. A histological and immunohistochemical analysis of 45 cases with clinicopathological correlations. *Histopathology* 1988;**12**(3):235-52.

Peritoneal encapsulation: presenting as small bowel obstruction in an elderly woman.

Editor,

Small bowel obstruction is one of the common surgical emergencies. It is most often due to adhesions following previous operations or obstructed hernias. Peritoneal encapsulation is one of the very rare causes of intestinal obstruction, often diagnosed at laparotomy. This condition is largely asymptomatic and found incidentally at laparotomy or autopsy. Only a few cases have been reported in the literature and presentation as bowel obstruction is extremely rare. We report a case of peritoneal encapsulation presenting as a small bowel obstruction following herniation of the bowel loop through the sac in an elderly woman. Awareness of this condition will facilitate proper management.

Case report: An 82 yr old woman presented with three days history of lower abdominal pain, progressive abdominal distension and vomiting. She was previously investigated with barium enema for intermittent lower abdominal pain, which showed diverticular disease involving the sigmoid colon. There was no previous history of open abdominal operation, peritonitis or prolonged use of beta-blockers. Physical examination showed asymmetrical abdominal distension involving mainly right lower and mid abdomen. There was mild tenderness in the right iliac fossa with palpable bowel loops, and a reducible right femoral hernia. Abdominal X-ray showed a few dilated small bowel loops in the lower abdomen (fig 1). Inflammatory markers were mildly raised, otherwise blood investigations were unremarkable.

A provisional diagnosis of partial obstruction was made. She was treated conservatively overnight but symptoms gradually worsened. An obstructed femoral hernia was suspected and an emergency laparotomy performed. There was a shiny white peritoneal layer behind the peritoneum and bowel from the duodeno-jejunal flexure to the ileocaecal junction was found to be encased in a sac. A loop of terminal ileum was herniated through the sac with a tight constriction. The sac was excised with the release of the intestinal loop. Peritonitis developed post-operatively and at repeat laparotomy, small bowel loops were grossly distended throughout their length and were densely matted and adherent to the ischaemic terminal ileum loop and mesentery. A long segment of ileal loop was resected and a jejuno-colic anastomosis established, and a duodenal tear repaired. Postoperatively she developed pulmonary oedema, hypoproteinaemia, and hypoalbuminaemia and died from a chest infection. A post-mortem was not performed. Histology of the sac was not available but the morphological features were consistent with peritoneal encapsulation.

Discussion: Peritoneal encapsulation is a rare developmental abnormality in which part or the entire small bowel is encased in an accessory sac derived from the yolk sac. This is attached



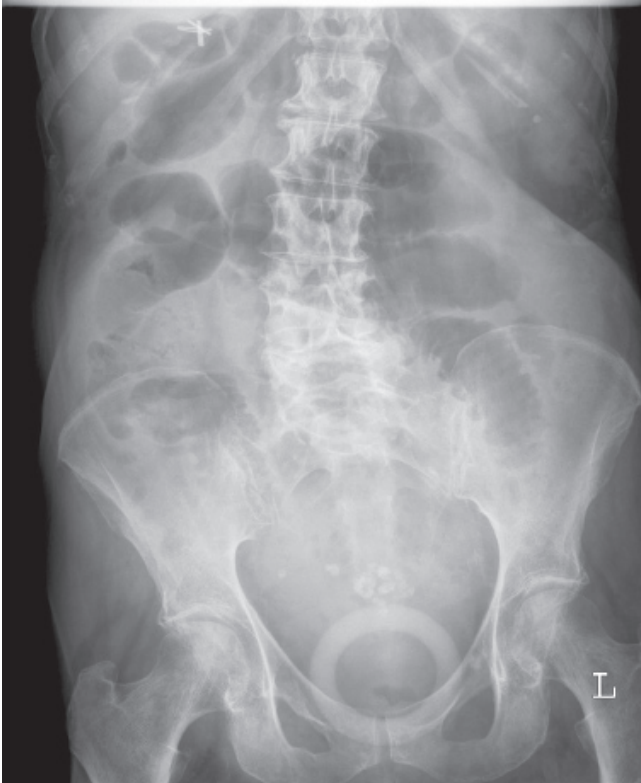

Preoperative abdominal X-ray showing dilated small bowel loops

to the ascending and descending colon laterally, the transverse mesocolon superiorly and merges with posterior parietal peritoneum inferiorly. The membrane has two openings, one around the duodenal-jejunal flexure and the other at the ileocaecal junction. Greater omentum covers the sac but is not attached to it. It was first described by Cleland in 1868. Less than 20 cases have been reported and the diagnosis was made incidentally in most of these¹. The condition is largely asymptomatic, but some cases have presented as bowel obstruction¹.

Diagnosis may be impossible preoperatively. Naraynsingh² described two clinical signs, which help in diagnosis; a fixed, asymmetrical distension of the abdomen, which does not vary with peristaltic activity and a difference in the consistency of the abdominal wall to palpation. Both these findings can also be present in abdominal cocoon (Idiopathic sclerosing encapsulating peritonitis - SEP). Plain radiography in peritoneal encapsulation is usually normal or can show features of obstruction. Computed tomography may visualise the membrane. The membrane is not adhered to the inner bowel loops. When encountered during the exploration for bowel obstruction, it can be removed and excised easily.

Peritoneal encapsulation, Idiopathic SEP (abdominal cocoon) and SEP of known cause are different rare pathological conditions. Cases have been reported with features of abdominal cocoon as peritoneal encapsulation.³ Tsunoda⁴ described a case of idiopathic SEP combined with peritoneal encapsulation proposing a congenital theory for abdominal cocoon; a chronic inflammatory process of "developmental peritoneal encapsulation" which looks like a cocoon. The consistent siting of the lesion with invariable involvement of

the ileocaecal junction also supports the idea of developmental abnormality in abdominal cocoon⁵.

Foo⁶ reported 10 cases of small bowel obstruction in young girls who had an obstruction due to a membrane covering the small intestine, which they described as "Abdominal Cocoon". The fibrous membrane showed signs of chronic inflammation and it was postulated that the condition is due to the retrograde menstruation with sub clinical viral primary peritonitis, resulting in the development of an encapsulating membrane on the intestine. Since then it has been described in all age groups and genders. It is not restricted to the tropics or subtropics.

Abdominal cocoon (Idiopathic SEP) is thought to be an acquired condition of unknown aetiology. It usually presents as bowel obstruction either by extra luminal compression by a constricting band or by torsion of the bowel. Development of sclerosing encapsulating peritonitis has also been reported from various known causes. Cases of small bowel obstruction due to sclerosing encapsulating peritonitis in patients on long-term proctolol have been described as early as 1974.^{7,8} It was a well recognized complication of proctolol and it is no longer in use. Other common causes include peritoneal dialysis and peritoneo-venous shunting. It is reported rarely in patients with tuberculosis, sarcoidosis, familial Mediterranean fever, gastro intestinal malignancy, protein-S deficiency, after liver transplantation, fibrogenic foreign material and latinised thecomas.

Various imaging findings have been described for abdominal cocoon, including delayed bowel transit, peritoneal and bowel calcification, bowel wall thickness, loculated ascites and circumscribed mass of bowel loops conglomerated in one area⁹ (cauliflower sign). A thick fibrinous membrane surrounding the bowel loops can be visualised by CT scan while it also gives information on the degree of obstruction and the types of bowel loops involved¹⁰. In peritoneal encapsulation the membrane is free from underlying bowel loops and the histology of the sac is predominantly mesothelial with or without chronic inflammation or fibrosis¹. A thick fibrocollagenous membrane encasing the bowel loops along with some internal adhesions characterises the sac in the abdominal cocoon. At times it may be difficult to peel it off or excise it without perforating the bowel.

The diagnosis is intra-operative in majority of cases and excision of the sac with enterolysis is all that is required. Bowel resection may be necessary if the membrane cannot be stripped atraumatically or with obvious gangrene of the bowel. Recently there have been reports of SEP secondary to chronic peritoneal dialysis treated successfully with immunosuppressive therapy and tamoxifen⁹. Both peritoneal encapsulation and idiopathic SEP are rarely documented and poorly understood surgical problems. A better awareness of these conditions will facilitate the proper management if encountered as an emergency. Distinction between these two entities is still not clear and needs further study.

The authors have no conflict of interest

Jagannath M Sherigar*, *SpR General Surgery*

Brendon McFall, *SpR General Surgery*

Jaweed Wali, *Locum Consultant Surgeon*

Department of General Surgery, Causeway Hospital,
Coleraine, United Kingdom. BT52 1HS

*9 Knockbracken Park, Coleraine, BT52 1WP

jsmala@yahoo.com

1. Mordehai J, Kleiner O, Kirshtein B, Barki Y, Mares AJ. Peritoneal encapsulation: a rare cause of bowel obstruction in children. *J Pediatr Surg* 2001;**36**(7):1059-61.
2. Naraynsingh V, Maharaj D, Singh M, Ramdass MJ. Peritoneal encapsulation: a preoperative diagnosis is possible. *Postgrad Med J* 2001;**77**(913):725-6
3. Sieck JO, Cowgill R, Larkworthy W. Peritoneal encapsulation and abdominal cocoon. Case reports and a review of the literature. *Gastroenterology* 1983;**84**(6):1597-1601.
4. Tsunoda T, Mochinaga N, Eto T, Furui J, Tomioka T, Takahara H. Sclerosing encapsulating peritonitis combined with peritoneal encapsulation. *Arch Surg* 1993;**128**(3):353-5.
5. Marinho A, Adelusi B. The abdominal cocoon case report. *Br J Obstet Gynaecol* 1980;**87**(3):249-50.
6. Foo KT, Ng KC, Rauff A, Foong WC, Sinniah R Unusual small intestinal obstruction in adolescent girls: the abdominal cocoon. *Br J Surg* 1978;**65**(6):427-30.
7. Brown P, Baddeley H, Read AE, Davies JD, McGarry J. Sclerosing peritonitis, an unusual reaction to a beta-adrenergic-blocking drug (practolol). *Lancet* 1974;**2**(7895):1477-81
8. Holland P. Sclerosing encapsulating peritonitis in chronic ambulatory peritoneal dialysis. *Clin Radiol* 1990;**41**(1):19-23
9. Rajagopal AS, Rajagopal R. Conundrum of the cocoon: report of a case and review of the literature. *Dis Colon Rectum* 2003;**46**(8):1141-3.
10. Gupta S, Shirahatti RG, Anand J. CT findings of an abdominal cocoon. *AJR Am J Roentgenol* 2004;**183**(6):1658-60.



Committee on Publication Ethics (COPE) – Seminar 2007

9.30am–4.30pm Friday 16 March 2007, BMA House, London, UK

The theme of this year's seminar is "How can editors and publishers encourage ethical behaviour and transparency?", with the emphasis very much on prevention. Invited speakers will discuss authorship problems, plagiarism and image manipulation. The new features of the COPE website will be demonstrated with interactive workshops on common ethical and editorial dilemmas.

Editors, authors and all those interested in improving the standard of publication ethics are welcome.

The seminar will include:

- A publisher's perspective from Chris Graf of Blackwell Publishing Ltd
- Ana Marusic (Croatian Medical Journal) will discuss how form design affects authorship declarations
- What's in a picture? The temptation of image manipulation
- Recent developments in plagiarism detection software
- COPE's new website features – including COPE's new flow charts
- Interactive workshops on duplicate publication, authorship disputes, fabrication of data, plagiarism and unethical research.
- Opportunities to network with other editors and share your experiences and challenges

The seminar is free for COPE members and £30.00 for non-members. Numbers are limited and early booking is advisable. For registration or more information please contact the COPE Secretary at cope@bmjgroup.com or call 020 7383 6602.

For more information on COPE see www.publicationethics.org.uk