## LETTERS TO THE EDITOR

### Hashimoto's encephalopathy responding to plasmapheresis

A 47 year old man presented to the emergency department of our hospital. He was born in Uruguay, but had lived in Australia for many years and had not travelled overseas recently. He had no relevant medical history or record of illicit drug use. He had a 2 week history of a coarse, postural tremor of the upper limbs and an unsteady gait and was brought to hospital after an unwitnessed fall at home. On arrival he was alert but "irritable"; shortly thereafter he had a generalised seizure, which was treated with intravenous diazepam and phenytoin. Several hours later he had failed to regain consciousness: he was breathing spontaneously, with roving eyes, absent oculocephalic reflexes, generalised hypertonia and hyperreflexia, bilateral extensor plantar responses, was afebrile, and had no neck stiffness. He was intubated for airway management and had a normal precontrast and postcontrast cerebral CT. A lumbar puncture disclosed normal CSF pressure (15 cm H<sub>2</sub>O), with a high protein (1.34 g/l) but normal cell count and glucose. Angiography of the vertebrobasilar system was normal. Intravenous heparin was started, and later intravenous acyclovir. After extubation, he had ongoing cognitive impairment and remained generally hyperreflexic with extensor plantar responses. His admission was characterised by a fluctuating, but slowly improving, delirium. He had short term memory deficits, visual and auditory hallucinations, and paranoid delusions. His upper limb tremor persisted and he had a second generalised seizure. His EEG was diffusely slow without epileptiform activity; this later improved. C-reactive protein was 58 mg/l but other investigations were normal or negative, including routine haematology and biochemistry, erythrocyte sedimentation rate, ANA, ANCA, HIV, and syphilis serology, carotid Doppler studies, brain MRI (precontrast and postcontrast), transoesophageal echocardiography, and CSF culture (including herpes simplex virus polymerase chain reaction). By discharge, his mental function had improved and he was taking clonazepam, phenytoin, carbamazepine, and haloperidol.

He presented again 3 weeks later with worsening generalised tremulousness. He was oriented but distractible. His CSF pressure was raised (21 cm H<sub>2</sub>O) and protein was again high (1.06 g/l). Serum B12, folate, and TSH concentrations were normal and anticardiolipin antibodies were negative. His mental state fluctuated dramatically—from coherent, to agitated, to stuporose—often over a 24 hour period; his command of English paralleled his mental state. Despite being euthyroid, his antimicrosomal and antithyroglobulin antibody titres were markedly raised (figure, point A). A diagnosis of Hashimoto's encephalopathy was made and treatment with intravenous methylprednisolone was commenced, followed by oral prednisolone and azathioprine. His level of consciousness improved, as did his memory,



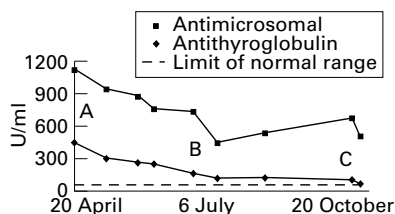

Titres of antithyroid antibodies over a 6 month period. Treatment with corticosteroids and azathioprine was started at diagnosis (A). Plasmapheresis was performed at B and C.

and he was able to perform simple arithmetic. He was discharged from hospital, but 4 weeks later he had not returned to his premorbid level of functioning, with an ongoing tremor and difficulties feeding and dressing himself. Additional treatment was considered necessary, and the patient had a course of plasmapheresis (four exchanges, total 26.8 litres), with the rationale being to remove the presumed pathogenic humoral antibody. The volume of plasma exchanged per treatment was 1.5 times to twice the total plasma volume, and the number of exchanges was consistent with the treatment of other autoimmune neurological disorders.

His condition improved after the first plasma exchange, and by the end of treatment he was able to dress and feed himself and converse in English. He was able to return to part time work as a cleaner. This clinical improvement was accompanied by a further decline in antibody concentrations (figure, point B). He remained well, with slowly rising antibody titres, but when another seizure occurred plasmapheresis (three exchanges, total 21.0 litres) again resulted in a decline in antibody concentrations (figure, point C) and clinical improvement. He continued taking prednisolone and azathioprine throughout this time. He remained euthyroid and had no goitre.

The patient later had a further relapse, associated with generalised seizures. A trial of intravenous gammaglobulin was without effect and his condition again improved promptly with plasmapheresis. When last seen in the outpatient clinic he was clinically well, had no further seizures, and was taking prednisolone, azathioprine, sodium valproate, topiramate, and warfarin. He was building a barbecue at home and his wife thought he was as well as he had ever been. Two days later he was found dead at home by his wife. Initial postmortem examination failed to find a definite cause of death and further pathological investigations are proceeding.

After the initial report by Brain *et al* in 1966,<sup>1</sup> there have been several other individual case reports and series of patients with neurological syndromes associated with high titres of antithyroid antibodies. Our patient followed the typical course described in other cases of Hashimoto's encephalopathy, with tremor and seizures, fluctuating encephalopathy, high CSF protein, and a diffusely abnormal EEG.<sup>2-4</sup> Although abnormalities in brain MRI have been described,<sup>3,5</sup> other patients have had normal MRI,<sup>3,4</sup> as did our patient. The unique feature of the present case was the patient's clinical and serological improvement with plasmapheresis, a treatment that has not been previously described in connection with this condition. The pathogenesis of Hashimoto's encephalopathy remains unclear. Several theories have been proposed, including a generalised abnormal-

ity of the immune system, cerebral vasculitis, recurrent demyelination, or a toxic effect of thyrotropin releasing hormone on the CNS.<sup>3,4</sup> It is clear, however, that an abnormality of thyroid function itself cannot explain this condition, as many patients described in the literature are euthyroid either at the time of presentation or relapse. An autoimmune basis is suggested by the high concentrations of antithyroid antibodies and improvement with immunosuppressive therapy. The precise role of antithyroid antibodies is also unclear: if they are to be implicated as pathogenic, then it is surprising that more cases of encephalopathy are not seen in patients with Hashimoto's thyroiditis. It is possible that the antithyroid antibodies in Hashimoto's encephalopathy are a surrogate marker for other, as yet unknown, antibodies that cross the blood-brain barrier and initiate an autoimmune encephalopathy. Various immunosuppressive treatments have been used in this condition, including corticosteroids, azathioprine, cyclophosphamide, and intravenous immunoglobulin.<sup>2,4,5</sup>

This patient's clinical course demonstrates that the response to corticosteroids may be incomplete and that additional clinical and serological improvement can be achieved with the use of plasmapheresis. It is unclear whether the patient's death was related to his underlying neurological condition. If it was, then it is a further indication of the unpredictable course and outcome of Hashimoto's encephalopathy.

We thank Dr R Lindeman for his assistance with plasmapheresis.

P M BOERS  
J G COLEBATCH

Institute of Neurological Sciences, Level 2, High Street  
Building Prince of Wales Hospital, Randwick, New  
South Wales 2031, Australia, and The University of  
New South Wales, Sydney, Australia

Correspondence to: Dr P Boers  
P.Boers@unsw.edu.au

- 1 Lord Brain, Jellinek EH, Ball K. Hashimoto's disease and encephalopathy. *Lancet* 1966;ii:512-14.
- 2 Shaw PJ, Walls TJ, Newman PK, *et al*. Hashimoto's encephalopathy: a steroid-responsive disorder associated with high antithyroid antibody titres—report of 5 cases. *Neurology* 1991;41:228-33.
- 3 Kothbauer-Margreiter I, Sturzenegger M, Komor J, *et al*. Encephalopathy associated with Hashimoto thyroiditis: diagnosis and treatment. *J Neurol* 1996;243:585-93.
- 4 Peschen-Rosin R, Schabet M, Dichgans J. Manifestation of Hashimoto's encephalopathy years before onset of thyroid disease. *Eur Neurol* 1999;41:79-84.
- 5 Bohnen NILJ, Parnell KJ, Harper CM. Reversible MRI findings in a patient with Hashimoto's encephalopathy. *Neurology* 1997;49:246-7.

### Meningoencephalitis after streptokinase treatment

The mechanisms underlying allergic reactions to streptokinase treatment can be divided into three major groups: immediate IgE mediated (type I), immune complex deposition (type III), and antiorgan antibody mediated (type II). Apart from cerebral haemorrhage the only previously reported neurological complication of streptokinase therapy is the Guillain-Barré syndrome.<sup>1</sup> We present a case of meningoencephalitis after streptokinase therapy.

A 52 year old man presented with classic features of an acute anterior myocardial infarction. Treatment with oral aspirin and intravenous streptokinase was initiated. Fif-

## Cerebrospinal fluid changes during treatment

	Week 0	Week 2	Week 4
CSF Protein (g/l)	0.98	0.87	0.74
CSF Leucocytes ( $\times 10^9/l$ )	170	94	50
CSF Lymphocytes (%)	20	50	100
CSF Neutrophils (%)	80	50	0
CSF Glucose (mmol/l)	4.6	5.1	8.0
Blood glucose (mmol/l)*	11.8	9.8	10.7

\*Blood glucose measured simultaneously with CSF glucose.

teen minutes later he developed a diffuse erythematous skin rash, pyrexia of 39°C, a tender, swollen throat, and became hypotensive. The streptokinase infusion was discontinued and intravenous hydrocortisone and chlorpheniramine were administered. His symptoms settled within 24 hours. He made an uncomplicated recovery and was discharged after 5 days. Two days later he returned with a painful, swollen throat and a similar rash, which again responded to hydrocortisone and chlorpheniramine treatment. Four days later, 11 days in total after the streptokinase, he developed general malaise, an occipital headache of gradual onset, double vision, vomiting, and word finding difficulty. There was no photophobia, neck stiffness, or skin rash, but he had a pyrexia of 40°C, an abbreviated mental test score of 7 out of 10 (he failed to recall the date, current year, and prime minister), bilateral sixth nerve palsies, an indistinct left optic disc, mild dysarthria, and an expressive dysphasia. Muscle power, reflexes, and sensation were normal. Investigations included a normal brain CT, plasma glucose of 15.3 mmol/l, leucocyte count of  $20.6 \times 10^9/l$  (79% neutrophils), otherwise normal routine biochemistry and haematology, electroencephalographic evidence of a diffuse encephalopathic process, and CSF values in keeping with an infective process (table, week 0). Treatment with broad spectrum intravenous antibiotics, intravenous acyclovir, and insulin was begun. Despite this he developed inappropriate behaviour, progressing to coma requiring ventilatory support. Further investigations showed negative cultures of both blood and CSF, no serological evidence of a viral infection, raised C reactive protein to 17.9 mg/l, normal autoantibody screen, normal serum angiotensin converting enzyme concentrations, no serological evidence of syphilis, no CSF oligoclonal bands, and CSF values progressing through a pleomorphic to a monomorphic state (table, week 2 and 4). A gradual recovery over 8 weeks was made and he was well enough for discharge, but he was left with disabling symptoms of urinary incontinence, depression, and cognitive dysfunction. Further outpatient investigations included brain MRI, which disclosed only a minor degree of cortical atrophy, a raised titre of GM1 antibody to 1:800 (normal 1:200), and a negative titre of GQ1b antibody.

We think that this is the first reported case of a meningoencephalitis after streptokinase treatment. Our patient experienced an immediate IgE mediated allergic reaction within minutes of streptokinase administration; 7 days later he developed a serum sickness-like allergic reaction consistent with immune complex formation and deposition between streptokinase and pre-existing antibodies to streptokinase. Although these events have been described previously in 3.5%–4.4% of patients after streptokinase, neurological dysfunction as part of an allergic reaction has not previously been reported.<sup>2</sup> Guillain-Barré syndrome occurs some 10–14 days after

streptokinase treatment; it is characterised by GM1 antibodies and is thought to be autoimmune mediated. Although our patient had strongly positive GM1 antibodies, there was no clinical evidence to support this diagnosis. GM1 antibodies have also been documented in other autoimmune conditions, such as systemic lupus erythematosus.<sup>3,4</sup> Therefore, their presence in our patient suggests an autoimmune response to the streptokinase. Because our patient had no further skin rash or arthritic symptoms, and the CSF findings and clinical features were in keeping with isolated central neurological involvement the cause of the meningoencephalitis was most likely autoimmune in origin and not vasculitic. Our patient is unique in that he had all three of the reported "allergic" reactions after streptokinase therapy; immediate, serum sickness-like, and autoimmune. In future, meningoencephalitis occurring as a complication of streptokinase therapy should be borne in mind.

S T WAHID

R W BILOUS

Department of Diabetes and Endocrinology, South Tees Acute Hospitals NHS Trust, South Cleveland Hospital, Middlesbrough, Cleveland, TS4 3BW, UK

D LILIC

Department of Clinical Immunology

P K NEWMAN

Department of Neurology

Correspondence to: Dr S T Wahid

- 1 Barnes D, Hughes RAC. Guillain-Barre syndrome after treatment with streptokinase. *BMJ* 1992;304:1225.
- 2 Lee HS, Yule S, McKenzie A, et al. Hypersensitivity reactions to streptokinase in patients with high pre-treatment anti-streptokinase antibodies and neutralisation titres. *Eur Heart Journal* 1993;14:1640–3.
- 3 Taylor BV, Gross L, Windebank AJ. The sensitivity and specificity of anti-GM1 antibody testing. *Neurology* 1996;47:951–5.
- 4 Zeballos RS, Fox RI, Cheresh DA, et al. Anti-glycophospholipid autoantibodies in rheumatological disorders. *J Clin Lab Anal* 1994;8:378–84.

## Atypical course of neuropathic

## Gaucher's disease: follow up from early infancy until adulthood

Gaucher's disease<sup>1</sup> is caused by a deficiency in glucocerebrosidase which gives rise to the accumulation of glucosylceramide (glucocerebroside) in the lysosomes of cells mainly found in the reticuloendothelial system. Type 1, the chronic adult form, is the most frequent, and characterised by splenomegaly, hepatomegaly, pancytopenia, and skeletal degeneration, but does not involve neurological manifestations. Type 2, also called acute neuronopathic, is an early infantile form, usually terminating life in 1 or 2 years. Type 3 is a chronic form which affects the nervous system, usually in late childhood or adolescence. We report here the case of a patient with Gaucher's disease who was diagnosed in early infancy (6 months) in a paediatric insti-

tution. He was followed up again between the ages of 26 and 34, a period during which he benefited from enzyme substitutive therapy.

This male patient had no familial history of Gaucher's disease. Pregnancy and birth were normal. At 6 months, he presented with dysfunction of ocular motility in the vertical gaze, oculocephalic asynergy, hepatosplenomegaly, and was found to carry Gaucher's cells in his bone marrow. Abnormal gait and pyramidal signs followed around 4 years of age. There was a macular cherry red spot. Acid phosphatases were increased at that age. Nevertheless, there were no abnormalities of staturoponderal milestones and no cognitive dysfunction. He went to school until the age of 16.

The patient was seen at the age of 26. He had difficulties in walking which progressively worsened and falls became frequent. He could, however, walk without aid and work as a clerk. He also complained of paroxysmic dyspnoea. Neurological examination displayed a static and kinetic cerebellar syndrome associated with a tetrapyramidal syndrome. Falls were mainly due to paroxysmic dystonic movements of the legs. Attacks of dyspnoea were also concomitant with paroxysmic and abnormal contractions of the abdominal musculature which were considered of dystonic origin. The paroxysmic manifestations were not as brisk as myoclonus and were actually reinforcements of abnormal dystonic postures which could be seen in both the arms and legs. Both dystonia and cerebellar syndrome were responsible for a dysarthria. A tremor of the head and of the arms was seen. There was an oculomotor paralysis. Voluntary movements were abolished in both vertical and horizontal gaze. The oculocephalic movements were, however, preserved, although at a very low speed and low amplitude, in the horizontal movements. The abdominal echography showed the absence of hepatomegaly, but the size of the spleen was increased (18.5 cm along its major axis). There were no radiographic bone abnormalities. Bone scintigraphy was also normal. Neuropsychological testing showed the following: Binois-Pichot test for cognitive capacities 91/100; Wechsler test for memory 80/100. There was a slowness of thought, but no significant defect. Behavioural abnormalities were noted with impulsivity and aggressivity. Clastic attacks were reported by his family. Brain MRI and EEG were normal. An ECG and cardiac echography were also normal.  $\beta$  Glucosidase<sup>2</sup> was diminished in leucocytes (0.45 Units; normal 6.5–10.5 Units) and in cutaneous fibroblasts (23 Units; normal 80–370 Units). The haemogram was normal except for a thrombocytopenia with 71 000 cells/mm<sup>3</sup>. Acid phosphatases were increased (10.0 Units; normal 2.2–8.14 Units). Chitotriosidase when tested after 4 years of treatment, was still clearly increased (1012 Units; normal mean 20 Units).

The healthy parents, of Italian origin, were not consanguineous. They were tested for  $\beta$  glucosidase in leucocytes<sup>2</sup>; the concentrations were 4.1 Units for the father and 3.0 Units for the mother. The brother and sister refused testing.

Genomic DNA was analysed and partially sequenced. The patient gave informed consent according to bioethics in French Law and the Declaration of Helsinki. The presence of the L444P and D409H mutations was detected exactly as described in Boot *et al.*<sup>3</sup> The NciI restriction enzyme was used for the mutation L444P and the Styl restriction



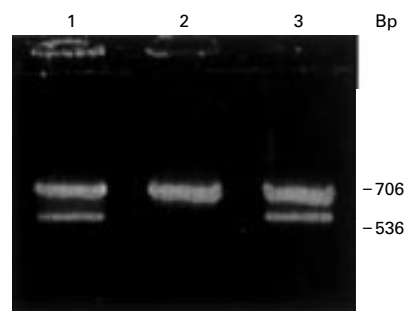

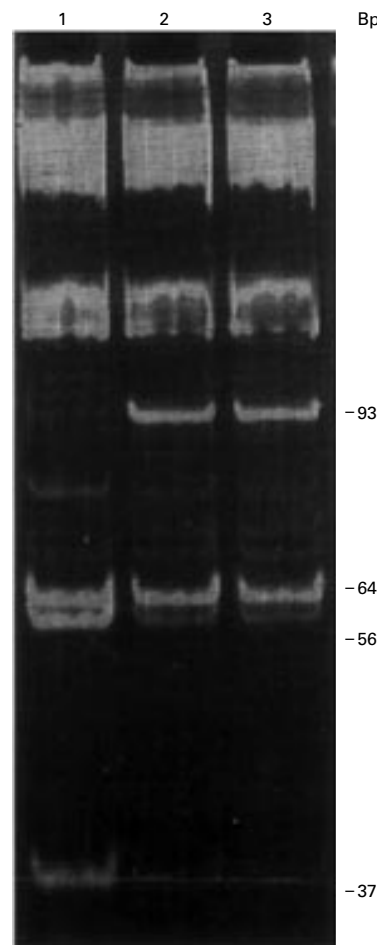

Mutation analysis of the glucocerebrosidase (GC) gene. Father (lane 1); mother (lane 2); patient (lane 3). Genomic DNA was isolated from leucocytes and the GC mutations were performed by restriction enzyme digestions on polymerase chain reaction amplification of genomic DNA exactly as described by Boot *et al.*<sup>3</sup>. The upper panel shows the analysis of the L444P mutation. The control fragment is 706 bp and the mutant fragments are 536 and 170 bp (the latter is not shown). The father and the patient were heterozygous for the L444P mutation. The lower panel shows the analysis of the D409H mutation. The control fragments are 396, 156, 64, 56 and 37 bp and the mutant fragments are 396, 153, 93, and 64 bp. The mother and the patient were heterozygous for the D409H mutation.

enzyme for the mutation D409H. The figure legend describes the way each mutation altered the restriction digest pattern.

The treatment was started at the age of 27 by the cerebroside  $\beta$  glucosidase of placental origin alglucerase (Ceredase, Genzyme, Cambridge, MA, USA), with 60 Units/kg body weight, by intravenous perfusion every 2 weeks until the age of 31. After this period, alglucerase was replaced by the recombinant enzyme imiglucerase (Cerezyme, Genzyme, Cambridge, MA, USA) and the patient has been treated up to the present (age 34) with the same posology and an identical time interval. Thus the patient has been treated for 8 years so far.

The propositus was heterozygous for the L444P and the D409H mutations. Sequencing showed that the patient did not have other point mutations. His father carried the L444P mutation and his mother the D409H mutation (figure). Informed consent was obtained for genetic studies.

The treatment was well tolerated. No antibodies against either form of the enzyme were found. The asthenia rapidly disappeared. His spleen, still hypertrophied at the age of 28, was found to be normal (7.5 cm for the great axis) at the age of 31. The aggravation of the gait stopped. The ophtalmoplegia remained unchanged. The paroxysmic dystonic manifestations disappeared. The tremor of the head and of the arms had also decreased in intensity. During this period, the only new medications were the substitutive enzymatic therapy and carbamazepine (600 mg/day). We are aware of the fact that the prescription of carbamazepine may in itself ameliorate paroxysmic dystonic manifestations. No clastic attacks occurred after 2 years of the treatment. At the age of 34, neuropsychological evaluation was as follows: mini mental state examination score 25/30; Mattis scale for memory 23/25; Wisconsin test for verbal fluency: 2/6. Conceptualisation was correct for precise tasks. Brain MRI was still normal except for a slight cortical atrophy. There was a normal concentration of thrombocytes: 110 000/mm<sup>3</sup> after 6 months and between 130–150 000/mm<sup>3</sup> thereafter. Acid phosphatases tested at the age of 28 were normal (2.7 Units). The patient and his family noted a great improvement in his behaviour and dependency.

In infancy, this patient presented with the apparent type 2 acute neuronopathic form. Although death usually occurs by 2 years of age in the infantile form,<sup>4</sup> this patient is still alive, and able to lead a nearly normal life with a professional activity. In type 3 Gaucher's disease, neurological signs develop between 6 and 15 years of age although there are some cases with earlier manifestations.

The number of mutations involved in Gaucher's disease is great.<sup>4,5</sup> The L444P mutation is often associated with a more severe neurological manifestation. Patients carrying the L444P mutation and the D409H mutation have been reported to develop a form of type 3 Gaucher's disease in which the oculomotor signs are predominant and the visceral symptoms are discrete. This case differed significantly from these other cases.

In conclusion, the patient had a neurological form of Gaucher's disease and could be evaluated over 3 decades. Before enzyme substitutive therapy, the patient and his family reported a progressive deterioration of his neurological state. When he was treated, visceral and haematological symptomatology became normal; and there was a stabilisation or even a slight improvement of his neurological symptoms as well as modification of mood and behaviour, allowing a better integration

in social life. Thus some patients with Gaucher's disease with early neuronopathic manifestation may have a benign course and profit considerably from enzyme supplementation.

We acknowledge Mrs Marri Verhoek for her skilful contribution. The follow up was performed in collaboration with the French Evaluation Committee for Treatment of Gaucher disease (CETG), who we also gratefully acknowledge. This work was possible through grant PHRC AOA 94033 from Assistance-publique-Hôpitaux de Paris, and grants from the lysosomal disease association VML and the Caisse Nationale de Prévoyance CNP.

N BAUMANN  
M LEFÈVRE  
JC TURPIN

Laboratoire de Neurochimie INSERM Unit 495,  
Salpêtrière Hospital, 47 Boulevard de l'Hôpital,  
75651 Paris cedex 13, France

B FONTAINE  
H HOSSEINI

Fédération de Neurologie /INSERM CjF 97/11  
Salpêtrière Hospital, 47 Bd de l'Hôpital,  
75651 Paris cedex 13, France

H AERTS

S VAN WEELY  
Department of Biochemistry, Faculty of Medicine,  
Academic Medical Center University of Amsterdam,  
Meibergdreef 15, 1105 AZ Amsterdam,  
The Netherlands

Correspondence to: Dr N Baumann  
baumann@ccr.jussieu.fr

- 1 Lyon G, Adams RD, Kolodny EH. *Neurology of hereditary metabolic diseases of children*. Second Edition. McGraw-Hill, New-York, 1996.
- 2 Wenger DA, Williams C. Screening for lysosomal disorders. In: FA Hommes, ed. *Techniques in diagnostic human biochemical genetics. A laboratory manual*. New York: Wiley-Liss, 1991:587–617.
- 3 Boot RG, Hollak CEM, Verhoek M, *et al.* Glucocerebrosidase genotype of Gaucher patients in the Netherlands: limitations in prognostic value. *Hum Mutat* 1997;10:548–58.
- 4 Stone DL, Tayebi N, Orvisky E, *et al.* Glucocerebrosidase gene mutations in patients with type 2 Gaucher disease. *Hum Mutat* 2000;15:181–8.
- 5 Horowitz M, Zimran A. Mutations causing Gaucher disease. *Hum Mutat* 1994;3:87–96.

#### Creutzfeldt-Jakob disease in a young person with valine homozygosity at codon 129: sporadic or variant?

To date there have been 52 reported cases of variant Creutzfeldt-Jakob disease (vCJD) in the United Kingdom. All cases that have undergone genetic investigation have been methionine homozygotes at codon 129 in the prion protein (PrP) gene. There has been speculation as to whether valine homozygosity or heterozygosity at codon 129 confers resistance to vCJD, delays clinical onset of disease,<sup>1</sup> or may lead to a clinical syndrome distinct from cases of CJD described so far.<sup>2</sup> Here we report on a young patient with CJD who was a valine homozygote at codon 129.

A previously well 27 year old electrical engineer complained that he had difficulty concentrating at work. His wife noticed that he had become more forgetful and increasingly agitated which she attributed to stress at work. He was seen in December 1997 and at this stage appeared anxious and with communication difficulties in that he could understand what his wife was saying to him but could not understand anyone else. Neurological examination was otherwise unremarkable. Haematology and biochemistry, a cranial CT, and an EEG were normal. He was diagnosed as having an anxiety state and referred to a psychiatrist who thought that an



organic brain syndrome was more likely. By February 1998 it was clear that he had a receptive and expressive dysphasia and right extensor plantar response. Thyroid function, B12 and folate, an autoimmune screen, protein electrophoresis, serum copper, serum caeruloplasmin, heavy metal screen, porphyrin screen, IgA antibodies to gliadin, serological tests for *Treponema* and human immunodeficiency virus tests were all normal. Protein in CSF was mildly raised at 0.62 g/l and contained 2 white cells/mm<sup>3</sup>. Oligoclonal bands and CSF 14-3-3 protein were negative. Repeat EEG demonstrated a left hemispheric slow wave focus, cranial MRI showed atrophy of the whole of the left hemisphere, and a SPECT perfusion scan demonstrated marked underperfusion of the posterior temporoparietal cortex on the left. A tonsillar biopsy for protease resistant PrP was negative. The open reading frame of the prion protein gene demonstrated no mutations. The codon 129 genotype was valine homozygous.

By October 1998 he was dependent on his wife for dressing, toileting, and feeding. He was mute with eyelid apraxia, generalised myoclonus, marked primitive reflexes with Gegenhalten tone in the limbs, and bilateral extensor plantar responses. In March 1999 he was in a state of akinetic mutism and died in August 1999. Necropsy disclosed cerebral atrophy, and neuropathological studies showed a spongiform encephalopathy which was most marked in the basal ganglia, with widespread neuronal loss and gliosis. No amyloid plaques were identified. Immunocytochemistry showed a positive reaction in a reticular and perineuronal distribution in the cerebral cortex and the cerebellum, but no PrP plaques were present. Immunocytochemistry for PrP on lymphoid tissue in the spleen and appendix was negative. Western blot analysis of frozen cerebral tissue showed a PrP<sup>RES</sup> type 1 pattern.<sup>3</sup>

Early age of onset, protracted psychiatric prodrome, and duration of illness distinguish variant CJD clinically from sporadic CJD. Two possible explanations arise for the case described. Firstly, the case represents sporadic CJD, of which there have only been two cases younger than 30 in the United Kingdom since 1970.<sup>4</sup> Neuropathological review of these two earlier cases has found changes in the brain consistent with sporadic CJD; full clinical and genetic data are not available on these cases, but neither showed evidence of PrP<sup>RES</sup> accumulation in lymphoid tissues. The lack of characteristic neuropathology of vCJD in the brain, the absence of detectable PrP in the tonsil appendix and spleen, together with a PrP<sup>RES</sup> type 1 pattern in the cerebral cortex all provide supportive evidence for this being a case of sporadic CJD, similar to the other rare cases occurring in valine homozygotes with a type 1 PrP<sup>RES</sup>.<sup>3</sup> A less likely explanation is that this case may represent bovine spongiform encephalopathy (BSE) infection in a valine homozygous person without the characteristic pattern of PrP glycosylation occurring in BSE and related disorders in animals and humans.<sup>5</sup> This case emphasises the importance of detailed clinical, neuropathological, genetic, and biochemical studies in all cases of suspected CJD, particularly in young people with a valine homozygous or heterozygous codon 129 PrP genotype. Further investigation of such cases by strain typing studies may be required to establish their relation to the BSE agent.

We acknowledge Dr MW Head, NCJDSU; Professor J Collinge, MRC Prion Unit and Department of Neurogenetics, Imperial College School of Medicine at St Mary's, London; and Dr RJS Wise, MRC Cyclotron Unit, Imperial College School of Medicine, Du Cane Road, London, UK.

C E M HILLIER

J G LLEWELYN

Department of Neurology, University Hospital of Wales, Heath Park, Cardiff CF4 4XW, Wales, UK

J W NEAL

Department of Neuropathology

J W IRONSIDE

Department of Neuropathology, NCJDSU, Western General Hospital, Crewe Road, Edinburgh EH4 2XU, Scotland, UK

Correspondence to: Dr C E M Hillier  
charlie.hillier@cdsc.wales.nhs.uk

- 1 Zeidler M, Stewart G, Cousens SN, *et al*. Codon 129 genotype and new variant CJD. *Lancet* 1997;350:668.
- 2 Hill AF, Desbruslais M, Joiner S, *et al*. The same prion protein strain causes vCJD and BSE. *Nature* 1997;389:448-9.
- 3 Parchi P, Giese A, Capellari, *et al*. Classification of sporadic Creutzfeldt-Jakob disease based on molecular and phenotypic analysis of 300 subjects. *Ann Neurol* 1999;46:224-33.
- 4 The National Creutzfeldt-Jakob Disease Surveillance Unit and Population Sciences School of Hygiene and Tropical Medicine. CJD Surveillance in the UK; eighth annual report 1999. 2000; 8:1-53.
- 5 Collinge J, Sidle KCL, Meads J, *et al*. Molecular analysis of prion strain variation and the aetiology of new variant CJD. *Nature* 1996;383:685-90.

### Multiple sclerosis treatment trial precipitates divorce

We have noted an unusually high rate of divorce among participants in a recent small treatment trial of multiple sclerosis.<sup>1</sup> Of the 29 patients in the study, 19 were married at entry. During the 18 months of follow up, six patients (31%) became involved in divorce proceedings. In four of these, the unaffected spouse left the marriage for another partner. There was a transient breakdown in one other marriage, which did not lead to divorce, after an extramarital affair by the unaffected partner. Since the study ended, there has been one further divorce after an affair by the unaffected spouse. Those patients who became divorced were not distinguishable by their disability, the efficacy of their treatment, or the duration of their disease or marriage.

The divorce rate in this study, equivalent to an annual rate of 21% of married couples, is considerably greater than the annual divorce rate in the United Kingdom for age and sex matched married couples of 2.4%-3.1%.<sup>2</sup> Physical disability due to any cause is a risk factor for divorce<sup>3</sup> and multiple sclerosis is no exception.<sup>4</sup> However, this effect is not sufficient explanation to account for the exceptionally high divorce rate seen during this study. In one Australian study, the most severely disabled patients with multiple sclerosis were four times more likely to have been divorced than the less disabled; but even among the most disabled the prevalence of divorce was only 13%-18% of all prevalent patients.<sup>5</sup> We suggest that participation in a treatment trial indirectly precipitates divorce, by exposing marital dissatisfaction in the unaffected spouse. One possible explanation may be that trial participation focuses attention on the affected spouse's disability. Alternatively, perhaps the frequent attentions of an interested medical team during a trial relieve the unaffected partner of a sense of responsibility towards his or her spouse. Another

interpretation might be that recruitment to therapeutic trials is biased towards those patients who perceive a greater degree of dissatisfaction with their personal situation. To the best of our knowledge, in no previous treatment trial in multiple sclerosis, nor indeed of any other disease, has such a high rate of divorce been noted.

In the light of these findings it may be prudent to make patients and their spouses (or partners) aware, during the recruitment interviews for clinical trials, of the strains which participation may expose in their relationship.

A COLES

J DEANS

A COMPSTON

Department of Neurology, Box 165, Addenbrooke's Hospital, Cambridge CB2 2QQ, UK

Correspondence to: Dr A Coles

Alasdair.coles@talk21.com

- 1 Coles A J, Wing M, Molyneux P, *et al*. Monoclonal antibody treatment exposes three mechanisms underlying the clinical course of multiple sclerosis. *Ann Neurol* 1999;46:296-304.
- 2 Divorces, 1985-1998: sex and age at marriage. Organisation. Statbase Dataset. Taken from table 4.5 published in Marriage, divorce and adoption statistics (series FM2). Office for National Statistics.
- 3 Eriksen W, Natvig B, Bruusgaard D. Marital disruption and long-term work disability. A four-year prospective study. *Scand J Public Health* 1999;27:196-202.
- 4 Stenager E, Stenager EN, Knudsen L, *et al*. Multiple sclerosis: the impact on family and social life. *Acta Psychiatr Belg* 1994;94:165-74.
- 5 Hammond SR, McLeod JG, Macaskill P, *et al*. Multiple sclerosis in Australia: socioeconomic factors. *J Neurol Neurosurg Psychiatry* 1996;61:311-3.

### Allodynia: a sensory analogue of motor mirror neurons in a hyperaesthetic patient reporting instantaneous discomfort to another's perceived sudden minor injury?

Parietal injury may affect spatial cognition in at least three ways: right sided damage may cause left inattention (unilateral neglect), whereby the patient ignores or fails to attend to objects or events on the contralateral (left) side of extrapersonal space<sup>1</sup>; in a rare extension of this disorder, the patient may also experience the presence (often fluctuating) of an additional, supernumerary or phantom limb<sup>2</sup>—for example, a further arm at the midline in addition to a normal one on the right, and a paralysed, neglected, or "missing" one on the left. Finally, in the Gerstmann syndrome there may be, after left parietal damage, simultaneously, left-right disorientation, acalculia, agraphia, and problems with finger (or other body part) localisation or identification. Conversely, with amputation or loss (even congenital) of a limb in an otherwise healthy individual, a phantom limb may be experienced,<sup>3</sup> with the vivid hallucinatory experience of the continued presence of that limb; parietal mechanisms have again been invoked.

The parietal cortex interconnects with the ventral premotor cortex which, as area F5 in monkeys, contains neurons that discharge both when an animal grasps or manipulates objects, and when it sees another individual making similar actions.<sup>4</sup> These "mirror neurons" seem to represent a system that matches observed events to similar, internally generated actions, and thus forms a link, as the authors note, between observer and actor.

In humans, areas in the left inferior frontal and right superior parietal cortex become active both when producing and when seeing finger movements in others.<sup>1</sup> Could similar mirror activity arise in a purely sensory context, such that a person, due maybe to inhibitory failure, may experience pain in a finger or limb when seeing sudden trauma (for example, a blow) to a corresponding area in another person? We report the anecdotal account, from a widow, of her late husband's apparent experience of such "mirror pain" or, as we would suggest, "allodynia".

The deceased, a long time smoker, died in late February 1993 with the diagnosis of "extensive metastatic carcinomatosis", antecedent cause, "carcinoma of the right lung". (The widow, however, questions the lung cancer diagnosis, and claims that symptoms of serious rheumatoid disease involving cervical spine and dysphagia were misinterpreted.) As a consequence of increasing pain and stiffness beginning in the neck and upper body, and chest symptoms, he underwent radiography of the cervical spine and chest in August 1990, disclosing opacity in the right lung and slight tracheal deviation; he had increasing difficulty swallowing with food inhalation. Unwillingly, he underwent radiotherapy in early November 1990 to alleviate dysphagia, although according to the widow subsequent gastroscopy indicated that this may have been unnecessary.

He was reported to be very sensitive to touch; even the slightest hand contact gave the impression of sharp fingernails. Of particular interest was his widow's recent observation that "If I slightly knocked my finger, spontaneously showing him, he would immediately grasp his own finger and say "don't do that" (meaning not to show him); He actually felt it. If I merely commented (that I had knocked my finger), there was no such reaction". In interview, she recounted other similar events. The experience was suddenly immediate and intense, and, apparently, qualitatively similar to the hypersensitivity occasioned by actual contact. She had initially contacted one of us (JLB) after hearing a radio broadcast by him of phantom limb phenomena, and wondered whether an analogous mechanism of some kind may have been operating with her late husband.

Although mirror motor neurons may be fundamentally important in learning to act, an adaptive role is far less obvious for perceiving another's pain. Perhaps during infancy avoidance of noxious stimuli is facilitated by early recognition of pain in others. Alternatively the phenomenon may merely be adventitious consequence of disruption of convergent sensory systems. Thus hyperalgesia, where a light touch induces an unpleasant sensation in the same person, is typically attributed to dysfunction of convergent sensory neurons in the neuraxis, though any of several CNS levels may be involved. However where, as here, a separate person is implicated, there may be additional limbic involvement, given the rather intensely emotional aversive aspects of the sensory experience.

Unfortunately no CT or MRI seem to have been performed of the brain, but it is probable that there was fairly widespread CNS involvement. He had also, apparently, experienced head trauma in the war. It would be of interest to know whether similar "allodynia" has been seen after known damage that includes left inferior cortex (opercular region), or the rostralmost region of the right superior parietal lobule.<sup>5</sup> It would

also be interesting to get persons, normal or hyperalgesic, to note reactions to noxious stimuli in others while judging the intensity of mildly aversive tactual stimuli they receive themselves.

J L BRADSHAW

Neuropsychology Research Unit, Department of Psychology, GPO Box 17, Monash University, Victoria 3800, Australia

J B MATTINGLEY

Department of Psychology, School of Behavioural Science, University of Melbourne, Parkville, Victoria 3010, Australia

Correspondence to: Professor J Bradshaw  
j.l.bradshaw@sci.monash.edu.au

- Robertson IH, Marshall JC, eds. *Unilateral neglect: clinical and experimental studies*. Hove: Lawrence Erlbaum Associates, 1993.
- Halligan P, Marshall JC, Wade DT. Three arms: a case of supernumerary phantom limb after right hemisphere stroke. *J Neurol Neurosurg Psychiatry* 1993;56:159-66.
- Ramachandran VS, Blakeslee S. *Phantoms in the brain*. NY: Morrow, 1998.
- Rizzolatti G, Arbib MA. Language within our grasp. *Trends Neurosci* 1998;21:188-94.
- Iacoboni M, Woods RP, Brass M, et al. Cortical mechanisms of human imitation. *Science* 1999; 286:2526-8.

### Acquired hepatocerebral degeneration: full recovery after liver transplantation

Liver diseases may give rise to variable degrees of neurological impairment, which mostly consist of the syndrome of hepatic encephalopathy, due to the toxic effect of ammonia on the brain during episodes of liver decompensation. In a minority of patients, repeated episodes of liver failure can lead to a chronic progressive encephalopathy, not necessarily related to hyperammonaemia, known as acquired hepatocerebral degeneration (AHD).<sup>1</sup> The pathogenesis of AHD is unclear, but the relation with the acute form of hepatic encephalopathy seems a crucial point. Cerebral deposition of manganese may have a pathogenetic role. The disease may

appear after one or more episodes of hepatic coma or, rarely, become manifest in the absence of them. Neuropathology typically discloses degenerative changes in the basal ganglia. The modern techniques of neuroimaging disclose these lesions *in vivo*.<sup>2</sup> The clinical picture varies, neuropsychiatric changes and movement disorders usually being prominent. The syndrome is poorly responsive to medical therapy, thus being considered largely irreversible.

We report on a patient with AHD who was cured by liver transplantation.

A 59 year old man came to us in November 1997 for a neurological consultation before inclusion in the waiting list for liver transplantation. He had a history of chronic hepatic disease—alcohol and HCV related liver cirrhosis—which had begun some years before. No familial hepatic or neurological diseases were reported. In 1995 he had an episode of hepatic encephalopathy, consisting in somnolence and confusion lasting 36 hours. At the time of examination, the patient had stopped alcohol consumption 1 year before; liver failure was grade C-10 of the Child-Pugh classification. Copper balance was normal. Neurological examinations and EEG gave normal results. The patient was put on the waiting list for liver transplantation. In February and March 1998, he had two episodes of mild ascites with signs of encephalopathy (confusion and asterixis), both reversed by medical therapy. In April 1998 the patient began to complain of sleep disorders, tremor, dysarthria, motor slowness, and subtle cognitive dysfunction, not reversed by medical therapy for hepatic dysfunction. On 6 June 1998, his neurological suitability for liver transplantation was reconsidered. He seemed alert, oriented, and cooperative, with a slight slowness of psychomotor activity. The neurological examination showed hypomimia, dysarthria, bradykinesia, oral dyskinesia, and mild bilateral hand tremor. Neuropsychological examination showed a remarkable impairment of information processing control (attention, vigi-

### Neuropsychological testing before and after liver transplantation (LT)

Test	Cut off	Score* before LT	Score* after LT (3 months)	Score* After LT (12 months)
Information processing control:				
Attentional matrices (visual search)	31	9	40.2	47.2
Trail making form A: time	93	84	66	27
Trail making form B: time	282	275	168	81
Stroop: word				
Time	38	76	19	15
Errors	2	0	0	0
Colour				
Time	35	58	29	31
Errors	1	4	1	0
Colour/word				
Time	80	124	130	85
Errors	9	10	13	22
Letter A cancellation: errors	9	24	15	5
Digit symbol substitution	19	12	19	18
Auditory reaction times (ms)		281	220	197
Visual reaction times (ms)		423	340	339
Word fluency (F, A, S)	17.3	17.3	26.3	29.3
Raven's coloured matrices (1947)	18.9	19.3	20.3	22.3
Memory:				
Digit span	3.7	4.5	5.5	5.5
Corsi's blocks	3.7	3.7	3.7	3.7
Immediate visual memory	13.8	12.4	16.4	13.4
Rey's 15 words:				
Short term	28.5	37.4	49.4	45.4
Long term	4.7	11.2	12.2	9.2
Paired associate learning	6.5	10	11.5	11
Story recall	4.7	10.6	12.1	4.5
Supraspan spatial learning	5.7	4	14.6	8.7

\*Corrected for age and schooling when needed.

lance, psychomotor speed, intelligence) with sparing of memory (table). An EEG disclosed diffuse slow activity. Cerebral MRI showed circumscribed bilateral lucencies on the lentiform nuclei on T1 weighted images. On 10 July liver transplantation was performed, with a successful course and a rapid improvement of the neurological disturbances. Immunosuppressive treatment with cyclosporine did not induce neurological complications. One month after liver transplantation only a mild dysarthria persisted. An EEG was normal. A neuropsychological assessment 3 months after surgery showed a remarkable improvement in the cognitive performances, especially in information processing control tasks (table), whereas cerebral MRI was unchanged. Twelve months later, neurological examination was normal and cerebral MRI disclosed a reduction of basal ganglia lucencies. Neuropsychological testing documented a slight further improvement in control functions of information processing, with a slight decline in some memory performances (table). No other neurological problems emerged during subsequent months.

This patient had an AHD presenting with movement and cognitive disorders. The first consisted in disabling movement disorders, with severe bradykinesia and dysarthria. The cognitive impairment included both a decreased functioning of the frontal executive functions and single function deficits (especially visuospatial abilities and language), conveying a picture of "hepatic dementia". Cerebral MRI documented the basal ganglia lesions usually seen in AHD.<sup>2</sup> Both the clinical and the neuroradiological abnormalities were reversed by liver transplantation. After surgery, the recovery from neurological impairment was prompt and complete, whereas neuroimaging improvement occurred later. This outcome resembles that previously seen in a patient with Wilson's disease.<sup>3</sup> Despite the different pathogenesis, the similarities between AHD and Wilson's disease are remarkable for pathological lesions and clinical and neuroradiological presentation.<sup>1,2</sup> Liver transplantation has been reported to reverse neurological manifestations in most patients with Wilson's disease.<sup>3</sup> Liver transplantation in AHD is confined to two cases. A cirrhotic patient with improved chronic cognitive and motor disorders after liver transplantation was described in 1970.<sup>4</sup> Twenty years later, Powell *et al*<sup>5</sup> reported a case of successful liver transplantation in AHD. Their patient had a significant improvement in intellectual functions and chronic neurological signs early after surgery. Our present finding confirms these positive results and also documents that neuroradiological abnormalities are reversible. It is conceivable that both Wilson's disease and AHD are characterised by an early stage neuropathological process mainly affecting the basal ganglia, where MRI detectable hepatocerebral degeneration is slowly reversible and liver transplantation can rapidly improve neurological symptoms. The duration of the disease does not seem to be a crucial factor, as patients with long standing encephalopathy may also recover after liver transplantation both in AHD<sup>5</sup> and in Wilson's disease.<sup>3</sup> This conclusion has pathogenetic and therapeutic implications: the presence of signs and symptoms of chronic hepatocerebral degeneration, both in Wilson's disease and in the acquired non-Wilsonian form, should not be considered a contraindication for liver trans-

plantation and surgery may be the elective treatment for the neurological syndrome.

We are indebted to Dr Katia Mattarozzi who administered the neuropsychological tests.

A STRACCIARI  
M GUARINO  
P PAZZAGLIA

Neurological Service, S Orsola-Malpighi University  
Hospital, via Albertoni 15, 40138 Bologna, Italy

G MARCHESINI  
Department of Internal Medicine, Unit of Metabolic  
Diseases

P PISI  
Clinical Department of Radiological and  
Histocytopathological Sciences

Correspondence to: Dr A Stracciari  
neuro@orsola-malpighi.med.unibo.it

- Victor M, Adams RD, Cole M. The acquired (non-Wilsonian) type of chronic hepatocerebral degeneration. *Medicine* 1965;44:345-96.
- Hanner JS, Li KCP, Davis GL. Acquired hepatocerebral degeneration: MR similarity with Wilson's disease. *J Comput Assist Tomogr* 1988;12:1076-7.
- Stracciari A, Tempestini A, Borghi A, *et al*. Effect of liver transplantation on neurological manifestations in Wilson disease. *Arch Neurol* 2000;57:384-6.
- Parkes J, Murray-Lyon I, Williams R. Neuropsychiatric and electroencephalographic changes after transplantation of the liver. *Q J Med* 1970;156:515-27.
- Powell EE, Pender MP, Chalk JB, *et al*. Improvement in chronic hepatocerebral degeneration following liver transplantation. *Gastroenterol* 1990;98:1079-82.

## CORRESPONDENCE

### Unexpected sudden death after lateral medullary infarction

I read with interest the study of Fitzek *et al*,<sup>1</sup> which included 15 patients with lower brain stem infarction. One patient with a "complete Wallenberg's syndrome" (No 15) died during the period of observation. Details on that patient's death are not included in the paper.

Through personal communication with the authors I have learned that their patient No 15, a 69 year old man, died unexpectedly 14 days after an acute brain stem infarction. Because the family refused a necropsy, we do not know with certainty whether some other acute process was involved in the patient's death. However, an ECG and chest radiograph after presentation had been normal.

Recent reports<sup>2-5</sup> have described patients who experienced unexpected sudden cardiorespiratory arrest several days after lateral medullary infarction, at a time when they were convalescing well and were stable medically and neurologically after a stroke which caused minimal motor disability. The reports have speculated about mechanisms by which cardiorespiratory arrest occurred; cardiac arrhythmia is among these.<sup>4</sup>

Although I do not know many pertinent details surrounding the death of the 69 year old man described by Fitzek *et al*,<sup>1</sup> I speculate that his death may have resulted from cardiorespiratory arrest caused by an intermediate event in which the lateral medullary infarction and surrounding brain tissue disturbance

(possibly ischaemic penumbra) influenced brain stem cardiac and respiratory centres together with autonomic pathways in a manner which at this time is not understood.

A recent neuropathological study<sup>6</sup> of five patients disclosed similar characteristic ischaemic lesions in the solitary tract nuclei of the medulla after subacute hypoperfusion of the brain during acute heart failure. It was speculated that these medullary lesions had in turn caused autonomic instability which precipitated death in each case. It is plausible that ischaemic lesions of the solitary tract nuclei result initially with some lateral medullary infarctions, and that such lesions may in turn precipitate some occurrences of cardiorespiratory arrest.

J H JASTER

Delta Medical Center, 1905 Harbert Avenue,  
Memphis, TN 38104, USA

- Fitzek S, Fitzek C, Marx J, *et al*. Blink reflex R2 changes and localisation of lesions in the lower brainstem (Wallenberg's syndrome): an electrophysiological and MRI study. *J Neurol Neurosurg Psychiatry* 1999;67:630-6.
- Jaster JH, Porterfield LM, Bertorini TE, *et al*. Cardiac arrest following vertebralbasilar stroke. *Journal of the Tennessee Medical Association* 1995;88:309.
- Jaster JH, Porterfield LM, Bertorini TE, *et al*. Stroke and cardiac arrest [letter]. *Neurology* 1996;47:1357.
- Jaster JH, Smith TW. Arrhythmia mechanism of unexpected sudden death following lateral medullary infarction. *Tenn Med* 1998;91:284.
- Jaster JH, Smith TW, Glickman AM. A medullary syndrome characterized by wild arm ataxia [letter]. *Neurology* 2000;55:321.
- DeCaro R, Parenti A, Montisci M, *et al*. Solitary tract nuclei in acute heart failure. *Stroke* 2000;31:1187-93.

### Postictal psychosis related regional cerebral hyperfusion

I wish to comment on the postictal psychosis related regional cerebral hyperperfusion reported by Fong *et al*.<sup>1</sup> Based on the their findings of hyperperfusion on SPECT within the time frame of postictal psychosis, the authors argue against the hypothesis that postictal psychosis is a psychic manifestation of a Todd's phenomenon. Two previous studies have shown a focal increase in cerebral blood flow on brain imaging during traditional motor Todd's paresis.<sup>2,3</sup> An angiogram during a Todd's paresis may demonstrate a vascular "blush" perhaps representing loss of cerebrovascular autoregulation at the site of the epileptic focus.<sup>2</sup> Hence, hyperperfusion may signal hypofunction, and the findings of Fong *et al* are indeed consistent with postictal psychosis as a Todd's equivalent.

The strongest argument that postictal psychosis is not a Todd's equivalent is the delayed onset of psychosis compared with the decrescendo course of Todd's motor, cognitive, and visual phenomena.<sup>4,5</sup>

L S BOYLAN

Department of Neurology, New York University,  
New York, NY, USA

- Fong GC, Fong KY, Mak W, *et al*. Postictal psychosis related regional cerebral hyperfusion. *J Neurol Neurosurg Psychiatry* 2000;68:100-1.
- Yarnell PR. Todd's paralysis: a cerebrovascular phenomenon? *Stroke* 1975;6:301-3.
- Kimura M, Sejima H, Ozasa H, *et al*. Technetium-99m-HMPAO SPECT in patients with hemiconvulsions followed by Todd's paralysis. *Pediatr Radiol* 1998;28:92-4.
- Helmchen C, Steinhoff BJ, Dichgans M. Variants of Todd's paralysis: postictal apraxia and prolonged postictal hemineglect. *Nervenarzt* 1994;65:700-3.



- 5 Hentschel F. Postictal hemianopia as a special form of Todd's paresis. *Psychiatr Neurol Med Psychol* 1980;32:745-7.

#### Fong replies:

We thank Boylan very much for the interesting letter provoking a second thought on the pathogenesis of postictal psychosis. Our data showed a definite increase in regional cerebral blood flow (rCBF) in both patients with postictal psychosis. As pointed out by Boylan, postictal psychosis may or may not be secondary to Todd's paralysis. In fact, the clinical features of postictal psychosis point against the hypothesis of Todd's phenomenon being the underlying pathophysiology.

We think that the underlying mechanism of postictal psychosis is due to activation of a subcortical circuit. In our patients, the antiepileptic agents were restarted after a bout of secondary generalised tonic-clonic seizures. The re-institution of anticonvulsant drugs may cause a preferential suppression of abnormal cerebral cortical activities and hence normalise the surface EEG recording. In turn, it may result in a gradual build up of abnormal electrical activities propagating via subcortical neuronal networks which is shown by cerebral SPECT studies as areas of enhanced rCBF. This can explain the characteristic lucid interval of postictal psychosis<sup>1</sup> and the activation of subcortical circuits may cause clinical psychosis.<sup>2</sup>

To understand the pathophysiology of postictal psychosis, we wish to study the electrical activities of patients with postictal psychosis by intracranial electrodes and regional cerebral metabolism by cerebral PET.

G C Y FONG

Division of Neurology, Queen Mary Hospital,  
102 Pokfulam Road, Hong Kong  
cyfong.medicine@graduate.hku.hk

- 1 Toone BK. The psychoses of epilepsy. *J Neurol Neurosurg Psychiatry* 2000;69:1-4.
- 2 Cummings JL. Anatomic and behavioral aspect of frontal-subcortical circuits. *Ann NY Acad Sci* 1995;769:1-13.

#### HTLV-I and HIV infections of the CNS in tropical areas

I read with interest the recent article by Cabre *et al.*<sup>1</sup> I make three comments on the section of the review pertaining to HIV disease. I disagree with the statement made on page 551 that chorea is pathognomonic of toxoplasmosis encephalitis in patients with AIDS. Chorea may also occur in patients with AIDS dementia complex (ADC).<sup>2</sup> Secondly, there are several errors in table 2. Fluconazole is not given as 400 mg four times a day for acute cryptococcal meningitis therapy but rather as 400 mg/day; fluconazole is not given as 200 mg four times a day for suppressive therapy but rather as 200 mg/day; pyrimethamine is not given at 50-100 mg four times a day for acute toxoplasmosis therapy nor is folinic acid at 10 mg four times a day or sulfadiazine 4-8 g four times a day but rather pyrimethamine 50-100 mg/day, folinic acid 10 mg/day, and sulfadiazine 4-8 g/day; pyrimethamine for suppressive therapy is not given at 25-75 mg four times a day but rather as 25-75 mg/day and folinic acid should be given at a dose of 10 mg/day; the toxoplasmosis prophylactic dose of trimethoprim 160 mg with sulfamethoxazole is one tablet per day. Finally, the statement on page 552 "antiretroviral therapy can only improve ADC symptoms" is no longer correct.

Significant improvement in ADC symptoms, signs, and function (to the point where some patients can return to full-time work) is now possible with highly active antiretroviral therapy.<sup>2</sup>

B J BREW

Department of Neurology and Neurosciences,  
St Vincent's Medical Centre, 376 Victoria Street,  
Darlinghurst, University of New South Wales, Sydney,  
Australia 2010

- 1 Cabre P, Smadja D, Cabie A, *et al.* HTLV-I and HIV infections of the central nervous system in tropical areas. *J Neurol Neurosurg Psychiatry* 2000;68:550-7.
- 2 Brew BJ. AIDS dementia complex. In: Marra C, ed. *Neurologic Clinics of North America, Infections of the Nervous system* 1999;17:861-81.

#### Statistics and analysis of the Camino ICP monitor

We have concerns about the mathematics, accuracy of the data, and conclusions in the paper by Martinez-Manas *et al.*<sup>1</sup> This paper reports on a prospective study of the accuracy and complications of the Camino intracranial pressure monitor.

The authors have been lax in their use of English, failing to differentiate between their use of the words "patients" and "probes". This would not be such a problem if they had only reported on one probe per patient, which should have been part of the protocol of the study. They have also used the verbs "to calibrate" and "to zero" interchangeably when in fact they mean "to zero"; thus the devices need to be "zeroed" before insertion not "calibrated".

The paper reports on 108 probes in 101 patients. Details of patients should relate to 101 individuals therefore; for instance, there could not be 65 males and 43 females. There are numerous mistakes throughout the paper in the basic calculation of percentages. For instance 66 cases of head injury (fig 1) out of the 108 indications for monitoring do not account for 71% of implantations and three positive cultures from 16 subdural devices do not account for 10.7%. Furthermore, the precision suggested by the use of decimal places in reporting percentage data is totally unwarranted.

There is also concern about the failure rate of probes from the authors' analysis of infection rates and zero drift, which was performed on only 63%, and 52% of the total number of inserted probes respectively. The protocol should have included procedures to minimise this. It may be that there was a high failure rate of the catheters but this is not reported. More details should be given to ascertain whether any bias is likely to have been introduced by excluding so many probes.

Figure 3 suggests huge drifts (-24 mm Hg to +35 mm Hg) that are clinically significant and unacceptable, with 39% of probes tested failing to comply with the manufacturer's specifications. The authors demonstrated that there was no correlation between duration of monitoring and zero drift which is in agreement with previous work.<sup>2</sup> However, the authors fail to highlight the fact that regardless of the duration of monitoring, 23% of probes tested had a zero drift of  $\geq \pm 10$  mm Hg, which is clearly unacceptable.

The representation of the data as mean, median, and SD in table 3 is misleading as it is clear from fig 3 that there is a wide distribution of both positive and negative offsets. Consequently, a near zero mean drift is

likely to occur even though the magnitude of the zero drift in individual cases is large. Clinically, it is the zero drift from a single patient that is important and not the zero drift of a series of probes.

The recommendation to change the catheter if a long monitoring period is expected to allow for rezeroing is not held up by the data shown in fig 3, which would suggest that there is more likely to be a larger zero drift than the manufacturer's specification in the early days.

B A GREGSON

Department of Neurosurgery, University of Newcastle upon Tyne, STICH Office, Ward 31 (North Wing), Newcastle General Hospital, Westgate Road, Newcastle upon Tyne NE4 6BE, UK

K BANISTER

I R CHAMBERS

Regional Medical Physics Department

Correspondence to: Dr B A Gregson  
stich@ncl.ac.uk

- 1 Martinez-Manas R, Santamarta D, de Campos J, *et al.* Camino intracranial pressure monitor: prospective study of accuracy and complications. *J Neurol Neurosurg Psychiatry* 2000;69:82-6.
- 2 Piper I, Barnes A. Re-assessment of the Camino intracranial pressure sensor: a bench test study after catheter removal from the patient. *Br J Neurosurg* 1999;13:114.

## BOOK REVIEWS

**Abnormal Cortical Development and Epilepsy: from Basic to Clinical Science.** By R SPREAFICO, G AVANZINI, and F ANDERMANN. (Pp 324, £39.00). Eastleigh: John Libbey, 1999. ISBN 0 86916 579 5.

One of the most interesting fields of research in epilepsy in the past 5 years or so has concerned cortical dysgeneses. In some series of chronic epilepsy, overt dysgenesis underlies 15% of all epilepsies, and more subtle forms might account for some apparently cryptogenic cases. This book is therefore timely. It is a record of the proceedings of a conference held in Venice in October 1997, within the framework of the Mariani Foundation Colloquia in Childhood Epilepsy. The book is organised into sections on cortical development, animal models, electroclinical imaging and neuropathological studies, genetics, and surgical treatment. The faculty and chapter authors are distinguished figures in this research field largely from the United States, Canada, and Italy.

The recognition of the importance of these conditions in epilepsy has been due to the introduction of structural MRI and also the advances in understanding of the processes of cortical development. The second field particularly is one in which advances are being made rapidly, both clinically and in the laboratory, and the authors and editors do a superb job in marshalling this information into a readable and well organised form. I found many of the chapters exceptionally interesting. The heavy emphasis on molecular genetics and pathology is appropriate in this area and is a model for how the modern topics of epilepsy should be approached.

My only reservation about the book is that in this fast moving field some of the basic science and genetic data are already out of date,

but otherwise the information is of high standard. The clinical chapters are exemplary, however, and I particularly enjoyed the two fascinating chapters on surgery for epilepsy in cases with dysgenesis. A minor grumble about the book is not about the content, but the poor standard of book production (a common trend in medical books), with for instance horrible margins and without a list of contributors. In all other ways though, this is a superb book, and one which I thoroughly and wholeheartedly recommend to both clinical and basic scientists. It is a definitive contribution to this important area.

SIMON SHORVON

**The Autonomic Nervous System and its Effectors.** By A BRADING. (Pp 370, £59.50). Oxford: Blackwell Science, 1999. ISBN 0 632 02624 3.

There is something about the autonomic nervous system that causes undergraduate students and doctors alike to lose interest, switch off and for their eyes to glaze over. Professor Alison Brady suggests in her preface that this is due to “uninspired teaching and inadequate coverage in many textbooks”. Although one can only imagine that Professor Brady is an exception to the first generalisation, this book, an obvious labour of love, is a brave attempt to correct the second.

The text is best suited to the physiology undergraduate student, medical or otherwise. Certain chapters will also appeal to the specialist registrar starting out in areas such as cardiology, respiration, gastroenterology and, of course, neurology. It is concisely written in a style that is willing the student to stay with her, to follow her logic and read on and beautifully illustrated with clear diagrams and cartoons as well as many good quality electron micrographs.

Although Brading herself is based in Oxford, much of Gaskell and Langley’s pioneering study of the autonomic nervous system was in Cambridge around 100 years ago. This book begins with a historical overview to set what follows in historical perspective. Then follow chapters on anatomy, neuromuscular, and synaptic transmission, the molecules involved and their function, and finally, the relevant body systems. This is not a clinical textbook but mention is made of possible pharmacological manipulation of the autonomic nervous system where appropriate.

If you have always wanted to get to grips with the autonomic nervous system but have found the available literature too dry or antiquated, now’s your chance!

GILLIAN HALL

**Manual of Nerve Conduction Studies.** By R M BUSCHBACHER. (Pp 296, US\$49.95). New York: Demos Medical, 1999. ISBN 1 888799 36 6.

This book, by its own admission, is neither a comprehensive textbook nor teaching manual. The author’s stated intention is for it “to be a bedside reference to which to quickly look up how to perform a technique ... or to look up reference values...”. It is just that—a reference book or paper data base of up to date normal values. In the case of commonly collected data, this is tabulated with respect

to age, sex, height (F waves), and body mass index. In all cases, the number of subjects, machine settings, and skin temperature are documented.

Ideally all EMG departments would collect and compile their own normal values but in reality this seldom happens. Given this failing, this is the book for the purest who, for example, wishes to check that his lateral antebrachial cutaneous sensory peak latency falls within two standard deviations of the mean. Or whether that slight apparent prolongation of median F waves is acceptable in the young, six foot something basketball player. As such, it is a useful reference book to be found on the shelf of your EMG laboratory, if not actually always with you by the bedside.

Its wider appeal for the novice or junior practising electrophysiologist is its descriptions and diagrams detailing electrode positioning and examples of typical, expected waveforms. It is for this reason that I might find myself with this book at the bedside, especially for some of those more obscure cutaneous sensory nerves.

Buschbacher intends his book to be a practical manual with lists of acceptable differences, helpful hints, references, and pointers to additional reading and alternative techniques as well as space for the operator to make his or her own observations.

GILLIAN HALL

**The Clinical Neuropsychiatry of Multiple Sclerosis.** By A FEINSTEIN. (Pp 204, £40.00). Cambridge: Cambridge University Press, 1999. ISBN 0 521 57274 6.

This is a clear, basic textbook outlining the main neuropsychiatric syndromes prevalent in patients with multiple sclerosis. It can be divided into three main sections. (1) an introductory chapter summarising briefly the pathogenesis, pathology, and clinical features of multiple sclerosis and concentrating on some useful definitions and guidelines for diagnosis, (2) four chapters on the psychiatry of multiple sclerosis—namely, depression, bipolar affective disorder, pathological laughing, and crying and psychosis, and (3) five chapters on cognitive changes in multiple sclerosis, specifically examining their nature, detection, course, and neuroimaging correlates. The emphasis of the book is thus predominantly on the cognitive dysfunction associated with multiple sclerosis. This is a well presented section with a clear and comprehensive review of research in this area. By contrast, it is somewhat disappointing that the section on psychiatry of multiple sclerosis is so small, particularly as depression in multiple sclerosis is, according to the author, more prevalent than cognitive dysfunction. Again, this psychiatry section is clear and structured (with summary points at the end of each chapter) detailing DSM-IV definitions of the above disorders, providing some treatment guidelines, and incorporating illustrative case vignettes. However, the focus on DSM-IV categories as well as the perspective that is taken mainly from the multiple sclerosis rather than from the psychiatry aspect, results in some limitations to the given account.

There is also a regrettable disregard for the non-English literature, particularly on the association between depression and multiple sclerosis (for example, the great book by Ombredane). The range of psychiatric symptoms and syndromes seen in patients with

multiple sclerosis (for example, anxiety symptoms, fatigue, irritability syndromes, adjustment reactions, personality effects, etc) is not covered and there is little on the description of such psychopathology. Similarly, discussion on the nature of the association between psychiatry and multiple sclerosis is restricted and superficial (despite excellent papers in English where this is treated in depth). Explanations for a lack of clear association between multiple sclerosis and psychiatric problems, are focused on the variability inherent in multiple sclerosis and the diversity of its course. Other possible explanations—for example, relating to the nature of the psychopathology itself, or the way in which it is elicited—are not explored.

Overall, the main contribution of this book is in the chapters on cognitive changes in multiple sclerosis which are clearly and concisely presented. It will be useful for anyone involved in the management of patients with multiple sclerosis.

I S MARKOVÁ

**Memory Disorders in Psychiatric Practice.** Edited by G E BERRIOS and J R HODGES. (Pp 520, £39.95). Cambridge: Cambridge University Press, 2000. ISBN 0 521 57671 7.

Until the end of the 19th century little distinction was made between complaints of poor memory due to disorders that have since been shown to be organic in nature and memory disturbances of a less certain prominence—for example, Ganserian states. Since then, and increasingly over the past decade, memory disorder as a clinical concept has narrowed to embrace only those disorders in which memory impairment can be objectively demonstrated and measured. The authors deplore this development and the main purpose and thrust of this volume is to rectify it. They, a psychiatrist and a neurologist, together run a memory “complaints” clinic and this is fitting as it is the diverging pattern taken by these two clinical disciplines as much as the emergence of cognitive neuropsychology that is responsible for the fragmentation of the clinical concept of memory disorder.

The contributions are from psychologists, psychiatrists, and neurologists; some are clinicians, some researchers; a third are from Cambridge. The book is divided into thirds. The first sector comprises general underpinning topics—for example, historical aspects, neuropsychology of memory etc. A chapter on the psychopharmacology is particularly good value.

The rationale for the second section is less clear. Chapters on organic disorders—for example, transient global amnesia—rub shoulders with chapters on depressive pseudodementia and on the functional psychoses. But it contains some of the best contributions. A better summary of the dementias would be hard to achieve in the space available. Likewise De Renzi on the amnesia syndrome. The Cambridge Clinic is described with the authority that comes from assessing 100 patients a year over 8 years (although the number of self report scales used in the psychiatric assessment must be a computational nightmare).

The final section is given over to the “clinically disenfranchised” areas of memory disorder. Paradoxically, given the authors stance, this is the least successful part of the book.



The choice of topic is sometimes surprising: flashbulb and flashback memories may be of interest in their own right, but they are unlikely to figure prominently in most memory clinics and sit rather awkwardly here. There is little on the effect of normal aging on memory or on alcohol related memory disorders. The writing is at times uneven and in too many chapters detailed accounts of historical development take precedence over contemporary analysis. There are nevertheless useful contributions on the neuropsychological investigation of malingering and a refreshingly pragmatic chapter on recovered and forced memories.

This is a book which, although something of a curate's egg, approaches memory as a clinical subject with a breadth and comprehensiveness unlikely to be found elsewhere. It is to be strongly recommended, not least for those already engaged or planning to set up memory clinics and to psychiatrists with a desire to learn more about higher mental function.

BRIAN TOONE

#### **An Atlas of Peripheral Nerve Pathology.**

By ROSALIND KING. (Pp 217, £125). Published by Arnold, London, 1999. ISBN 0-340-586664.

Whether it is because peripheral nerve has a limited repertoire of responses to pathological insults or whether it is because advances in other areas of neuropathology have sidelined interest, for many years peripheral nerve disease has been the Cinderella of that specialty. Indeed there have been very few monographs on this subject since Roy Weller first published his *Pathology of Peripheral Nerve* in 1977. Now, with an increase in knowledge of peripheral nerve disease, and advances in electron microscopy and the genetics of inherited neuropathies, the publication of this *Atlas of Peripheral Nerve Pathology* is timely.

Broadly the book is divided into two sections. In the first the author takes us through the normal light and ultrastructural appearance of peripheral nerve. There then follow chapters on biopsy techniques and importantly a section devoted to artefact. After chapters on morphometry and abnormal structure of peripheral nerve the reader is led into the second section which is devoted to pathological changes. In summary, there are sections on the pathology of the axon, myelin sheath, Schwann cell, interstitium, and vasa nervorum.

This is a handsome well illustrated book with good quality and well annotated photomicrographs, many in colour. The electron micrographs are clear and crisp. The text is well referenced and indexed. This book is primarily an atlas so it would be unfair to criticise deficiencies in the text. However a discussion on the indications for nerve biopsy with some suggested guidelines would have been useful and I think some mention should have been made of the procedure's potential complications.

This book has obvious appeal to clinicians with an interest in disease of the peripheral nerves and to neuropathologists, but the generalist in both specialties will find it useful. For such a heavily illustrated book it is reasonably priced at £125.

DAVID J DICK

**Central Nervous System Angitis.** By JAMES W SCHMIDLEY. (Pp240, £70.00). Published by Butterworth Heinemann, Oxford, 2000. ISBN 0 7506 7153 X.

Schmidley's book on CNS angitis is an absolute gem. He concisely summarises the salient information about various rare and often puzzling conditions that affect the blood vessels of the brain. The writing is clear and lively and easy to read and digest. After summarising the data, Schmidley always lets the reader know where he stands on issues. He reviews the major common features of each condition and yet also mentions unusual and rare features and often illustrates with excerpts from individual patients.

The book begins with a rather in depth but concise review of the clinical and pathological features and the diagnosis and treatment of isolated CNS angitis. Included is an excellent chapter on pathogenesis which reviews complex immunological theories in a very readable summary form. Later chapters deal with postpartum angitis, cases of supposed angitis diagnosed by angiography, and various infectious and systemic and ocular disorders that have been posited or proved to include angitis of the brain's vasculature. Coverage of individual disorders such as neurosarcoidosis, Behçet's disease, scleroderma, Eales' disease, etc includes concise but data rich summaries. The entire book covers 165 pages of text. The illustrations are excellent and there are many useful tables that contain summaries of the data. The reference list is extensive.

Schmidley emphasises several very important points that are not widely known to neurologists. I mention only a few here. (1) Isolated CNS angitis rarely presents as a stroke. (2) The angiographic findings that radiologists dub as vasculitis are quite non-specific and are found in various non-angitic conditions. (3) Angiograms are often normal in patients with isolated CNS angitis because the vessels (arteries and veins) involved are usually quite small and the brain imaging findings in this condition are very non-specific. Isolated CNS angitis can only be confidently diagnosed by biopsy. (4) Stroke is almost never the first presentation of polyarteritis nodosa or temporal arteritis. (5) Most strokes in patients with lupus erythematosus are not attributable to a CNS vasculitis. (6) The brain lesions in Behçet's syndrome are probably related to a meningoencephalomyelitis rather than a true angitis.

I recommend this little book highly to all neurologists. It will prove very handy when confronted with difficult patients of undiagnosed brain diseases and will be useful when looking up the key findings and literature references in patients suspected of having any form of systemic or CNS angitis.

LOUIS R CAPLAN

**Monographs in Clinical Neuroscience. Volume 17: Drug Treatment of Migraine and Other Headaches.** Edited by H C DIENER. (Pp 372, US\$191.50). Published by Karger, Basel, 2000. ISBN 3 8055 6971 8.

In the past decade, many new treatments for migrainous headache have been developed and marketed. The flow has slowed up in the past year or two, not least because several good theoretical ideas have not proved valuable in clinical practice, and the comprehensive review of current drugs is therefore

timely. Professor Christopher Diener, who has published distinguished research on the pathophysiology of headache as well as its treatment, has assembled a panel of authorities to review all current treatments for migraine, both analgesic and prophylactic. At the end of the book there are individual chapters on cluster headache, tension headache, paroxysmal hemicranias, drug induced headache, and post-traumatic headache.

In the main section of the book on migraine, all the triptans are covered, including almotriptan and frovotriptan, which have yet to reach the market, as well as opioids and the different drugs used in prophylaxis, including flunarizine, valproate, and gabapentin. The industry based pharmacologist who developed each drug gives an account of its theoretical properties, and then one of the principal clinicians responsible for the trials reviews its role in clinical practice. Each chapter is thoroughly referenced, and the book will prove to be an excellent source of references to classic trials. There is some duplication within the pairs of chapters, and occasionally commercial pride seems to inhibit a truly independent discussion of the merits of the drugs. Much of the clinical material, inevitably, amounts to a catalogue of trials that does not lend itself to easy consecutive reading. Some of the senior academic clinicians make valuable comments—notably Goadsby emphasising the 2 and not the 4 hour response data for naratriptan, Ferrari on the analysis of recurrence rates for different drugs, and Tfelt-Hansen and Saxena on the limited likely role of 5HT<sub>2</sub> receptor inhibition on the mechanism of successful prophylaxis. Jim Lance distils a lifetime's experience of migraine prophylaxis into six pages. The reviews of simple analgesics in tension headache by Schoenen, and of post-traumatic headache by Keidel are excellent, providing material difficult to find elsewhere.

In many respects this is an outstanding book. It provides an invaluable source of published evidence for the treatment of patients with headache—it needs some dedication to read it through, but it would be a useful addition to every departmental library.

R C PEATFIELD

**Management of Persons with Chronic Neurologic Illness.** Edited by MARK N OZER. (Pp 353, £45.00). Published by Butterworth Heinemann, Oxford, 2000. ISBN 0 7506 7005 3.

This multiauthor book aims to provide physicians with an approach to the management of patients with chronic neurological disease.

The first part of the book describes a general approach to the management of neurologically disabling conditions, with three chapters entitled *Nature of the problem, Character of the solution and Measurement of effectiveness*. The first describes the prevalence of disability with particular reference to the United States and then goes on to describe the nature of the disease, impairment, disability, and handicap, with an interesting discussion of the meaning of illness. The second chapter provides a good overview of a particular approach to rehabilitation. It describes a specific framework that encompasses many of the ideas and concepts that are common to rehabilitation throughout the world. The final chapter considers issues surrounding measurement of outcome.

The second part of the book applies this approach to specific diagnostic groups. The book has been well edited with each of the chapters following the same standard format with the nature of the problems being covered with sections reviewing the epidemiology of the disorder, the nature of the disease, and the associated impairments, disabilities and handicaps followed by sections on the character of the solution discussing management techniques and outcome measurement. A particularly good chapter is on spinal cord injury by Pamela Ballard with very specific descriptions of the impairments, disabilities, handicaps, and quality of life issues associated with spinal cord injury and their management. Other chapters are less coherent which may reflect the fact that for some disorders (spinal injury, multiple sclerosis) rehabilitation approaches are better established than for others. Each of the chapters illustrates the approach using clinical anecdotes. These emphasise the importance of the physician taking a patient centred approach.

Overall this book is worth reading for its description of a rehabilitation approach. The second section is less likely to appeal to neurologists but may have wider appeal to non-neurologically trained physicians working with patients with chronic neurological disease.

DIANE PLAYFORD

**The Biology of the Autistic Syndromes, 3rd Edition.** By CHRISTOPHER GILLBERG and MARY COLEMAN (Pp 330, £60.00). Published by MacKeith Press, London, 2000. ISBN 1 898 68322 0.

The field of autism research has been growing very fast in the past decade. The book reflects the increasing need to understand the complexity of medical findings on the biological basis of the autistic syndromes. The authors provide the readers with a useful framework in which much emphasis is placed on autism as a disease with many causes and a wide range of clinical presentation. A great deal more is known than at the time of writing of the second edition (1992), and this new edition reflects the update at all levels. It is a comprehensive reference book as well as stimulating reading for various disciplines as such as electrophysiology, neuropathology, and brain imaging: currently available studies are summarised and discussed pinpointing limitations and suggesting new relevant questions. The chapter on genetics has been extensively rewritten, and even the lay reader will find useful information about the development of understanding genetic components of autism.

Practising clinicians working with patients affected by the syndrome will find of particu-

lar interest the chapters outlining the clinical picture of autism developing from infancy to adulthood, in addition to those discussing the relation of autism with medical diseases and the phenomenon of comorbidity. Different diagnostic criteria for Asperger syndrome are discussed, and clear guidelines are given for early screening of infants.

I cannot imagine anyone being disappointed by reading this book and, in particular, cognitive psychologists will be flattered by the claim that "the most interesting constructs of the whole field of autism have been generated by cognitive psychologists".

FULVIA CASTELLI

## CORRECTION

Cabre P, Smadja D, Cabić A, *et al.* HTLV-1 and HIV infections of the central nervous system in tropical areas. *J Neurol Neurosurg Psychiatry* 2000;68:550-7. During the editorial process the doses given in table 2 were misquoted. The correct table is as follows:

Table 2 Treatment and prophylaxis of cryptococcosis and toxoplasmosis in HIV infection

	First choice	Alternative
Cryptococcosis:		
Acute infection	Amphotericine B, 0.7 mg/kg/day iv and flucytosine, 100 mg/kg/day orally or iv in 4 divided doses for 2 weeks, then fluconazole, 400 mg orally/day for 8 weeks	Fluconazole, 400 mg orally/day for 10 weeks, or Fluconazole 200-400 mg orally/day for 10 weeks and flucytosine 150 mg/kg/day orally or iv in 4 divided doses for 2 weeks
Suppressive therapy	Fluconazole 200 mg orally/day	Amphotericine B, 0.6-1.0 mg/kg iv/week, or Itraconazole, 200 mg orally/day
Toxoplasmosis:		
Acute infection	Pyrimethamine 100-200 mg loading dose (2 days), then 50-100 mg orally/day plus folinic acid 10 mg orally/day+ sulfadiazine 4-8 g orally/day for at least 6 weeks	Pyrimethamine plus folinic acid plus clindamycin 900-1200 mg iv/6h or 300-450 mg orally/6h for at least 6 weeks, or Trimethoprim 160 mg plus sulfamethoxazole 800 mg/8h orally or iv for at least 6 weeks
Suppressive therapy	Pyrimethamine 25-75 mg orally/day plus folinic acid 10 mg orally/day+sulfadiazine 500-1000 mg orally/6 h	Pyrimethamine plus folinic acid plus clindamycin 300-450 mg orally/6h, or Trimethoprim, 160 mg plus sulfamethoxazole, 800 mg orally/day
Prophylaxis (patients with positive IgG serology and CD4 count <100/mm <sup>3</sup> )	Trimethoprim 160 mg plus sulfamethoxazole 800 mg orally /day	Dapsone 50 mg/day plus pyrimethamine 50 mg/week plus folinic acid 25 mg/week