

LETTERS TO THE EDITOR

Pseudotumour after arteriovenous malformation embolisation

The association between venous outflow obstruction and the development of pseudotumour syndrome is well known, although the mechanism by which the rise in CSF pressure is brought about is less certain. Although there is much evidence that the manifestations are a result of a disturbance of CSF dynamics, previous reports have focused solely on a disturbance to absorption. We present a case in which it is proposed that alterations in CSF formation, and to a lesser extent absorption, are responsible for the development of the syndrome.

At 2 years of age, as part of investigating a familial pattern of abnormal growth, a female child underwent cerebral CT. This showed an unexpected arteriovenous malformation involving the vein of Galen. Although there was no evidence of cardiac failure or hydrocephalus associated with this, assessment by angiography was advised. This, initially declined by the parents, was not undertaken until the age of 5 years when vertigo and intermittent numbness of the left arm and leg had been present for about 12 months.

Angiography showed a deep right temporal lobe arteriovenous malformation consisting of three separate fistulae supplied by the right posterior cerebral and posterior communicating arteries. These drained into a large venous varix which subsequently drained into the Galenic venous system. A cerebral blood flow study showed a steal syndrome affecting the right frontoparietal area, and a decision was made to attempt embolisation. Complete occlusion of the fistulae was achieved by transarterial platinum coil embolisation.

The patient complained of right sided headache for 24 hours after the procedure, resolving with minor analgesia. Brain CT the next day was reported as normal. A full ophthalmological review was undertaken before discharge showing normal fundi and fields.

Ten days after the embolisation the patient presented with a generalised, pounding headache, present since discharge. Examination showed mild left papilloedema, with no focal neurological signs. Brain CT showed a dense nodule measuring 1.6x1.0 mm above the vein of Galen and to the right of this (figure). This was thought to represent the thrombosed varix and possibly thrombosis of the vein of Galen and straight sinus. There was no evidence of hydrocephalus.

At lumbar puncture several days later opening pressure was 27 cm H₂O, with 20 ml CSF of normal composition withdrawn, reducing the pressure to 9 cm H₂O. Acetazolamide was commenced, and at review 3 weeks later the headaches were settling, although occasionally present. Examination was normal; in particular there was now no evidence of papilloedema.

Cerebral angiography at 3 months confirmed obliteration of the fistulae and vein of Galen and poor filling of the straight sinus with no evidence of obstruction to major venous outflow pathways. At this time CSF pressure, via lumbar puncture, was normal.



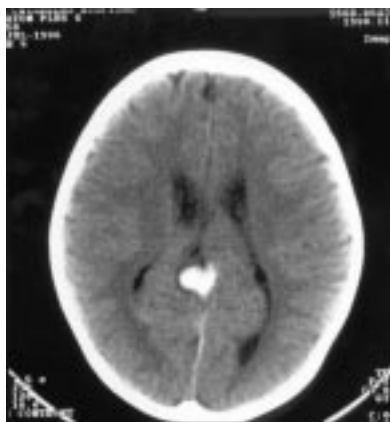

Brain CT at level of vein of Galen demonstrating thrombus.

It is well known that obstruction to a major portion of the cranial venous outflow can produce intracranial hypertension, presumably by impairing CSF absorption across the arachnoid villi.¹ In the present case it would seem that sluggish flow in the venous varix after embolisation has resulted in thrombosis, which has propagated to the vein of Galen. As all investigations seem to have the thrombus confined to this region, a region of relative paucity of arachnoid granulations,² and the major outflow tracts seem normal, it is difficult to accept that impairment of absorption is the mechanism responsible in the current case. An alternative mechanism must be considered.

It is held that one of the determinants of the rate of CSF production is the pressure gradient across the choroid plexus capillaries.³ Reduction in this pressure has been shown to decrease the rate of CSF formation, and it is possible that increases in the transcapillary pressure will, as in other parts of the body, result in increased transudation from the capillaries, leading to increased CSF formation. The malformation in the present case, haemodynamically important enough to result in symptoms of steal, and present since birth, may have resulted in a subnormal transcapillary gradient, and hence a possibly decreased CSF production. If this were the case, with decreased production serving to retard the normal development of absorptive capacity, then the increase in the pressure in the choroid plexus capillaries brought about by both the closure of the fistulae and the subsequent venous thrombosis may have resulted in a rate of CSF production greater than could be handled by the absorptive system. Resolution of the thrombus, recruitment of venous collaterals, and possibly an increase in absorptive capacity would have resulted in the resolution of the syndrome.

Dandy and Blackfan,⁴ in one of the first experiments of its type, attempted to produce hydrocephalus in dogs by ligating the vein of Galen. Their aim was to increase production, rather than impair absorption, of CSF. Their failure, a result conclusively demonstrated by Bedford,⁵ was taken to show that venous obstruction would not result in hydrocephalus. It is, however, worth noting that Bedford⁵ was able to demonstrate both the fact that dogs have extensive collaterals in the Galenic venous system, not present in humans, and that whereas Galenic venous obstruction produced little change, obstruction of the jugular veins resulted in increased CSF formation. Since these experiments little, if

any, work has been done in the area of the relation between CSF formation and venous occlusion.

Although the above report is somewhat speculative, it could serve to explain the facts which at this stage of our understanding of CSF dynamics cannot be adequately accounted for. A case of pseudotumour developing in the setting of minimal venous thrombosis, particularly in part of the venous system not thought to play a major part in the absorption of CSF, must force us to reconsider our opinions as to the relation between venous obstruction and CSF dynamics.

This research was supported by the Madeline Foundation for Neurosurgical Research.

CHRISTOPHER D KOLLAR
Madeline Foundation Laboratory,
University of Sydney, Australia

IAN H JOHNSTON
Department of Neurosurgery, Royal Alexandra
Hospital for Children, Sydney, Australia

Correspondence to: Correspondence to: Dr Christopher Kollar, Madeline Foundation Laboratory, Room 323, Building D06, University of Sydney 2006, Sydney, Australia. Telephone 0061 2 9351 3359; fax 0061 2 9351 4887; kollar@surgey.usyd.edu.au

- 1 Symonds CP. Hydrocephalic and focal cerebral symptoms in relation to thrombophlebitis of the dural sinuses and cerebral veins. *Brain* 1937;60:531-50.
- 2 Clark WEL. On the Pacchionian bodies. *J Anat* 1920;55:40-8.
- 3 Weiss MH, Wertman N. Modulation of CSF production by alterations in cerebral perfusion pressure. *Arch Neurol* 1978;35:527-9.
- 4 Dandy WE, Blackfan KD. Internal hydrocephalus. An experimental, clinical and pathological study. *American Journal of Diseases of Children* 1914;8:406-82.
- 5 Bedford THB. The great vein of Galen and the syndrome of increased intracranial pressure. *Brain* 1934;57:1-24.

False negative polymerase chain reaction on cerebrospinal fluid samples in tuberculous meningitis established by culture

The polymerase chain reaction (PCR) has been reported to be of diagnostic value when performed on CSF samples in tuberculous meningitis.¹⁻⁴ Rapid amplification of *Mycobacterium tuberculosis* specific DNA enables results to be available within 48 hours and can influence treatment decisions.

Recently two patients presented to our hospital with symptoms and signs suggestive of tuberculous meningitis. Examination of CSF disclosed a lymphocytic exudate. Repeated samples were sent to a British referral laboratory where CSF PCR for *M tuberculosis* was reported negative. Despite this, antituberculous treatment was continued for 12 months and both patients responded clinically. Several weeks after the negative PCR result, *M tuberculosis* was cultured on Lowenstein-Jensen slopes from CSF taken from both patients. False negative CSF PCR in tuberculous meningitis established by culture has rarely been reported. The two patients are described to emphasise the dangers of overreliance on PCR in cases of suspected tuberculous meningitis. Premature cessation of treatment would have had tragic consequences for the two patients concerned.

The first patient was a 28 year old Asian man, last in India 8 years previously. He was sent from a clinic to hospital for incision and drainage of two deep seated *Staphylococcus*

aureus abscesses. While an inpatient he complained of headaches and nausea and developed a low grade pyrexia and meningism. Brain CT was normal. Lumbar puncture disclosed a high opening pressure (19 cm CSF), 133 white blood cells/ μ l, predominately lymphocytes, a raised protein (1.61 g/l), and a low CSF/blood glucose ratio (1.7/6.1). A sample of 0.5 ml CSF was sent to a British referral laboratory and PCR for *M. tuberculosis* was negative. Twenty four hours later, because of increasing confusion and agitation, treatment with intravenous acyclovir, antituberculous chemotherapy (600 mg rifampicin, 300 mg isoniazid, 2 g pyrazinamide, and 10 mg pyridoxine daily), and dexamethasone was commenced. Clinically he showed signs of improvement and was discharged home 2 weeks later on the above treatment. A repeat lumbar puncture 4 weeks later showed similar results. A CSF PCR for *M. tuberculosis* was again negative although a fully sensitive *M. tuberculosis* grew 12 weeks later from the first sample on Lowenstein-Jensen slopes.

The second patient was a 21 year old Kenyan woman living in the United Kingdom for 3 years. She presented with a 3 month history of photophobia and occipital headaches. She had no other systemic symptoms. She had had peritoneal tuberculosis diagnosed at the age of 6 years during laparotomy for an appendicectomy and had received antituberculous medication for 1 month only. On examination she had mild neck stiffness and a partial left third cranial nerve palsy. Brain CT was normal. Lumbar puncture results showed a high opening pressure (15 cm CSF), 90 white blood cells/ μ l, predominantly lymphocytes, a raised protein concentration (1.62 g/l), and a low CSF/blood glucose ratio. At the same referral laboratory CSF PCR for *M. tuberculosis* was negative but culture after 8 weeks grew a fully sensitive organism. Despite the negative PCR antituberculous therapy was started empirically. After 2 months of treatment her symptoms had resolved although a partial third nerve palsy remains.

Adequate volumes of both patients' CSF (0.5 ml) were sent to our referral laboratory where the samples were spun and PCR performed using three primer sets and appropriate controls.⁵⁻⁷ The assay included primers for the target IS6110, an insertion sequence normally present in multiple copies in the *M. tuberculosis* genome, which has been used successfully for the detection of *M. tuberculosis* in CSF.^{2,4} Multiple primer sets were used as this is thought to increase the probability of detecting target DNA within a specimen.

Recent studies suggest that CSF PCR for *M. tuberculosis* is more sensitive than culture in cases of clinically suspected tuberculous meningitis that responded to empirical treatment.^{2,4} Some authors have even suggested the usefulness of serial CSF PCR in assessing the efficacy of treatment.^{4,8} False negatives and positives are rarely reported in the literature and unless these results are critically reviewed patients could, tragically, have treatment prematurely stopped or be started on prolonged antituberculous chemotherapy. False negatives occurred in two studies, in which reported CSF PCR sensitivities were 32% and 85%.^{2,3} In one study 6.1% of CSF specimens received from patients with no evidence of tuberculous meningitis were falsely PCR positive.³ These results also show that sensitivity and specificity can vary when different assays and labo-

ratories are used. Claims that PCR can detect 1-10 *M. tuberculosis* organisms "in vitro" seems not to be the case in clinical samples such as CSF.

In the two patients presented above adequate volumes and repeated samples of CSF were assayed using suitable primers and appropriate controls at a British referral laboratory. Results for these two patients show the dangers of overreliance on CSF PCR when tuberculous meningitis is clinically suspected.

We are grateful to Dr Deborah Binzi-Gascoigne of the Leeds mycobacterium laboratory, where the PCR tests were performed and who provided additional information for the manuscript.

M MELZER

T J BROWN

Department of Microbiology, St Thomas' Hospital,
Lambeth Palace Road, London SE1 7EH, UK

J FLOOD

S LACEY

L R BAGG

King George Hospital, Barley Lane, Goodmayes, Essex
IG3 8YB, UK

Correspondence to: Dr M Melzer, Department of Microbiology, St Thomas' Hospital, Lambeth Palace Road, London SE1 7EH, UK.

- Noordhoek GT, Kaan JA, Mulder S, *et al.* Routine application of the polymerase chain reaction for detection of Mycobacterium tuberculosis in clinical samples. *J Clin Pathol* 1995;48:810-14.
- Nguyen LN, Kox LFF, Pham LD, *et al.* The potential contribution of the polymerase chain reaction to the diagnosis of tuberculous meningitis. *Arch Neurol* 1996;53:771-6.
- Seth P, Ahuja GK, Bhanu NV, *et al.* Evaluation of polymerase chain reaction for rapid diagnosis of clinically suspected tuberculous meningitis. *Tuber Lung Dis* 1996;77:353-7.
- Scarpellini P, Racca S, Cinque P, *et al.* Nested polymerase chain reaction for diagnosis and monitoring treatment response in AIDS patients with tuberculous meningitis. *AIDS* 1995;9:895-900.
- Fauville-Dufaux M, Vanfleteren B, De Wit L, *et al.* Rapid detection of non-tuberculous mycobacteria by polymerase chain reaction amplification of 162 base pair DNA fragment from antigen 85. *Eur J Clin Microbiol Infect Dis* 1992;11:797-803.
- Kolk AH, Schuitema AR, Kuijper S, *et al.* Detection of Mycobacterium tuberculosis in clinical samples by using polymerase chain reaction and a nonradioactive detection system. *J Clin Microbiol* 1992;30:2567-75.
- Shankar P, Manjunath N, Lakshmi R, *et al.* Identification of Mycobacterium tuberculosis by polymerase chain reaction. *Lancet* 1990;335:423.
- Lin JJ, Harn HJ. Application of the polymerase chain reaction to monitor Mycobacterium tuberculosis DNA in the CSF of patients with tuberculous meningitis after antibiotic treatment. *J Neurol Neurosurg Psychiatry* 1995;59:175-7.
- Shankar P, Manjunath N, Mohan KK, *et al.* Rapid diagnosis of tuberculous meningitis by polymerase chain reaction. *Lancet* 1991;337:5-7.
- Scarpellini P, Racca S, Cinque P, *et al.* Nested polymerase chain reaction for diagnosis and monitoring treatment response in AIDS patients with tuberculous meningitis. *AIDS* 1995;9:895-900.
- Nguyen LN, Kox LFF, Pham LD, *et al.* The potential contribution of the polymerase chain reaction to the diagnosis of tuberculous meningitis. *Arch Neurol* 1996;53:771-6.
- Seth P, Ahuja GK, Vijaya Bhanu N, *et al.* Evaluation of polymerase chain reaction for rapid diagnosis of clinically suspected tuberculous meningitis. *Tuber Lung Dis* 1996;77:353-7.
- Shawar RM, El-Zaatar FAK, Nataraj A, *et al.* Detection of Mycobacterium tuberculosis in clinical samples by two-step polymerase chain reaction and nonisotopic hybridization methods. *J Clin Micro* 1993;31:61-5.
- Dalovisio JR, Montenegro-James S, Kemmerly SA, *et al.* Comparison of the amplified Mycobacterium tuberculosis (MTB) direct test, Amplicor MTB PCR, and IS6110-PCR for detection of MTB in respiratory specimens. *Clin Infect Dis* 1996;23:1099-6.
- Garcia JE, Losada JP, Gonzalez Villaron L. Reliability of the polymerase chain reaction in the diagnosis of mycobacterial infection. *Chest* 1996;110:300-1.
- Cegielski JP, Devlin BH, Morris AJ, *et al.* Comparison of PCR, culture, and histopathology for diagnosis of tuberculous pericarditis. *J Clin Micro* 1997;35:3254-7.
- Stauffer F, Haber H, Rieger A, *et al.* Genus level identification of mycobacteria from clinical specimens by using an easy-to-handle Mycobacterium-specific PCR assay. *J Clin Micro* 1998;36:614-7.

False negative polymerase chain reaction on cerebrospinal fluid samples in tuberculous meningitis

There have been few studies in the literature concerned solely with the use of the polymerase chain reaction (PCR) to identify *Mycobacterium tuberculosis* DNA directly from CSF.¹⁻⁴ These studies suggest that in some cases, PCR may be more sensitive than culture; however, in the largest study, performed by Nguyen *et al.*,³ specimens from seven patients who were culture positive for *M. tuberculosis* were not positive by PCR. The study did report on 22 culture negative, PCR positive patients, suggesting that PCR can be more sensitive than culture. Studies comparing PCR with culture of *M. tuberculosis* using

other clinical specimens, particularly respiratory specimens, have reported that PCR may be less sensitive than culture for the detection of *M. tuberculosis*⁵⁻⁸ and that the low sensitivity correlated with low colony counts on culture.⁵ Dalovisio *et al.*⁹ also reported that multiple specimens may be required to improve the sensitivity of the test in some patients. In the two cases described above, colonies were seen after incubation for 12 and 8 weeks on LJ slopes, suggesting a low inoculum.

The PCR has been reported to detect the equivalent of 1-10 mycobacteria in vitro testing. However, lower sensitivity is found with clinical specimens.^{5,6} The low sensitivity of PCR may be the result of inhibitors of PCR present in the reaction, poor lysis of mycobacteria, and the uneven distribution of mycobacteria in clinical specimens.^{5,6}

D M GASCOYNE-BINZI

P M HAWKEY

Department of Microbiology, The General Infirmary at
Leeds, Great George Street, Leeds LS1 3EX, UK

Correspondence to: Dr D M Gascoyne-Binzi, Department of Microbiology, The General Infirmary at Leeds, Great George Street, Leeds LS1 3EX, UK.

A novel mutation of the myelin P₀ gene segregating Charcot-Marie-Tooth disease type 1B manifesting as trigeminal nerve thickening

Charcot-Marie-Tooth disease (CMT) is the most common type of hereditary peripheral neuropathy. It is classified into two types based on pathological and electrophysiological findings: type 1 and type 2. CMT type 1 gene loci have been mapped to chromosome 17 (CMT1A), chromosome 1 (CMT1B),¹ another unknown chromosome, (CMT1C) and the X chromosome (CMTX). CMT1B is a rare form of CMT1 associated with mutations of the myelin protein zero (P₀) gene. Mutations in the P₀ gene have recently

been recognised in Dejerine-Sottas disease, peripheral neuropathy with an early onset in childhood, and a more severe phenotype than CMT1. CMT1 and Dejerine-Sottas disease are characterised by thickening of peripheral nerves, and thickening of the cauda equina, nerve roots, and ganglia have often been found.^{2,3} Although cranial nerves are generally spared in CMT, thickening of the acoustic or optic nerve has been reported in some cases. We report here on a Japanese patient who exhibited severe polyneuropathy, bilateral trigeminal thickening on MRI, and an abnormality of the auditory brain stem response. Gene analysis disclosed a novel missense mutation (His81Arg) of P_0 . The cranial nerve involvements in this patient may be associated with the novel missense mutation of P_0 (His81Arg).

A 15 year old Japanese girl presented with CMT disease. She showed delayed motor development. Although she became ambulant at 1 year and 8 months of age, she was never able to run. She was referred to our hospital due to progression of her gait abnormality. Her mentality and higher brain function were normal. Neurological examination disclosed weakness in both proximal and distal muscles of the legs, decreased grasping power, sensory disturbance of distal limbs, and generalised areflexia. Facial sensation, mastication power, and hearing acuity were normal. She also had atrophy of the lower limbs, drop foot, a steppage gait, claw hands and pes cavus deformities. Optic atrophy, incoordination, autonomic dysfunction, and cardiac involvement were not evident.

In laboratory findings, creatinine kinase was 343 IU/l. A peripheral nerve conduction study showed undetectable sensory and motor action potentials in all limbs. Auditory brain stem response showed abnormal prolongation of the I-III interpeak (2.81 ms on the right side, 2.88 ms on the left side). Brain MRI (figure) showed significant thickness of bilateral trigeminal nerves (7 mm) compared with that of controls (3.15 ± 1.62 mm (mean \pm 2 SD), $n=20$). However, other cranial, spinal nerves and roots were not thick on physical examination or MRI study. Sural nerve biopsy was not performed.

Although no detailed familial information was available, her mother (49 years old) showed normal findings on neurological examination and peripheral nerve conduction study.

Blood samples were obtained from the patient and her mother with informed consent. DNA was extracted from the blood by a standard phenol/chloroform protocol.



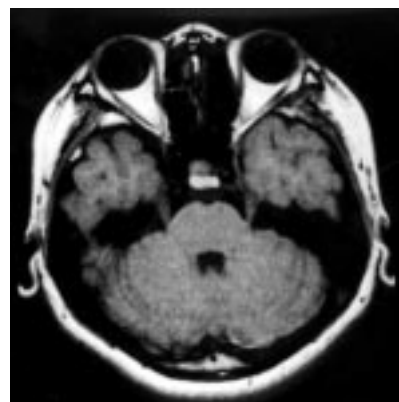

Axial T1 weighted (TR 600/TE 15) brain MRI at 1.5 Tesla of our patient with CMT. Note the thickness of the bilateral trigeminal nerves.

The six exons of the P_0 gene were amplified by the polymerase chain reaction using primers, and analysed by single strand conformational polymorphism (SSCP) and sequencing analyses. DNA sequencing of exon 3 showed a novel point mutation (A^{302} to C at codon 81) resulting in amino acid substitutions of arginine for histidine only in the patient. A DNA duplication in chromosome 17p11.2-p12, including the peripheral myelin protein-22 (PMP 22) gene, was not present. The patient's mother did not show any mutations in the P_0 gene.

CMT type 1 is caused by abnormalities in myelin protein of Schwann cells. Repeated demyelinating and remyelinating responses in the peripheral nerve produce diffusely enlarged diameters of nerves in CMT type 1, and thickening of the cauda equina, nerve roots, and ganglia has also been found.^{2,3} Although blepharoptosis, ophthalmoplegia, facial weakness, deafness, dysphagia, and dysphonia in CMT have been previously reported,² clinical involvement in the cranial nerves is rare and thickening of cranial nerves has not been reported except for the acoustic or optic nerves in some cases.

In the present study, our patient showed severe clinical manifestations of early onset and undetectable conduction velocities. Therefore, this patient was considered to have a severe variant of CMT1 or Dejerine-Sottas disease. Although her facial sensation, mastication power, and hearing acuity were normal, the thickness of bilateral trigeminal nerves on MRI and prolongation of the I-III interpeak intervals in auditory brain stem response were found. The I-III interpeak interval represents the conduction time from the eighth nerve to the pontomedullary portions of the auditory pathway. Prolongation of the auditory brain stem response suggested peripheral conduction delay of the auditory nerve.

Trigeminal neuralgia with CMT has been reported.⁴ In these rare cases, trigeminal neuralgia was inherited, suggesting a partial symptom of CMT. Although some patients were surgically treated, it was not clear whether a thickened trigeminal nerve was present. Moreover, on electrophysiological studies of facial and trigeminal nerves in CMT, Kimura⁵ reported that the sensory component of the trigeminal nerve was relatively spared, despite extremely delayed conduction of the facial nerve. However, the MRI study of our patient suggested that the fifth cranial nerves were subjected to the same pathological process that affects other peripheral nerves.

Our patient showed no DNA duplication on chromosome 17p11.2 and we found a novel mutation (A to C) representing an Arg⁸¹ to His substitution in the P_0 gene. Histidine 81 is conserved among many other species, including cows, rats, chickens, and sharks. This mutant allele was absent in the DNA from 100 controls. Therefore we identified this mutation as pathogenic. Arg⁸¹His was located in exon 3, which codes for the extracellular domain of P_0 . The extracellular domain plays a part in myelin compaction by homophilic interaction and many mutations in this area have been reported. Although the phenotypic variability is related to the position and nature of the P_0 mutation, patients with cranial nerve involvement are rare in CMT with a P_0 mutation. Therefore, the unique thickening of trigeminal nerves and the clinical severity in this patient may be related to this novel missense mutation. A

careful comparison of the clinical, electrophysiological, and histopathological data between patients with CMT should be conducted.

We are indebted to the families studied for their cooperation and support. This work was partly supported by Uehara Memorial Foundation, the Sasaki Health Science Foundation, the Primary Amyloidosis Research Committee, and the Ministry of Education, Science and Culture of Japan 10832002, 18832993.

MASAMI SHIZUKA
YOSHIO IKEDA
MITSUNORI WATANABE
KOICHI OKAMOTO
MIKIO SHOJI

Department of Neurology, Gunma University School of Medicine, 3-39-22 Showa-machi, Maebashi, Gunma 371-8511, Japan

TORU IKEGAMI
KIYOSHI HAYASAKA

Department of Pediatrics, Yamagata University School of Medicine, Yamagata, Japan

Correspondence to: Dr Masami Shizuka, Department of Neurology, Gunma University School of Medicine, 3-39-22 Showa-machi, Maebashi, Gunma 371-8511, Japan. Telephone 0081 27 220 8061; fax 0081 27 220 8068; email mshizuka@news.sb.gunma-u.ac.jp

- Hayasaka K, Himoro M, Sato W, *et al.* Charcot-Marie-Tooth neuropathy type 1B is associated with mutations of the myelin P_0 gene. *Nat Genet* 1993;5:31-4.
- Tyson J, Ellis D, Fairbrother U, *et al.* Hereditary demyelinating neuropathy of infancy: a genetically complex syndrome. *Brain* 1997;120:47-63.
- Choi SK, Bowers RP, Buckthal PE. MR imaging in hypertrophic neuropathy: a case of hereditary motor and sensory neuropathy, type I (Charcot-Marie-Tooth). *Clin Imaging* 1990;14:203-7.
- Coffey RJ, Fromm GH. Familial trigeminal neuralgia and Charcot-Marie-Tooth neuropathy. Report of two families and review. *Surg Neurol* 1991;35:49-53.
- Kimura J. An evaluation of the facial and trigeminal nerves in polyneuropathy: Electrodiagnostic study in Charcot-Marie-Tooth disease, Guillain-Barré syndrome, and diabetic neuropathy. *Neurology* 1971;21:745-52.

Intracranial extracerebral follicular lymphoma mimicking a sphenoid wing meningioma

Primary lymphoma in the brain is uncommon, accounting for only 2% of primary intracranial neoplasms,¹ although its incidence seems to be dramatically increasing.² Leptomeningeal lymphomas are even rarer but have been described^{3,4}; however, no leptomeningeal lymphoma of the follicular type has previously been reported. We present a case of a primary meningeal follicular lymphoma which mimicked a sphenoid wing meningioma, both radiologically and intraoperatively.

A 57 year old Ghanaian woman was referred with a 3 year history of worsening bitemporal headache, followed by a 6 month history of daily right frontal headache lasting for 2-3 hours associated with mild photophobia. There were no reports of seizures, nausea, or other visual disturbances. Her medical history was 3 years of treated hypertension, sickle cell carrier trait, and a cataract extraction. The patient was obese but physical examination was otherwise normal. Neurological examination showed no papilloedema and there were no cranial nerve or long tract signs.

Brain CT showed an enhancing mass consistent with a right sided sphenoid wing



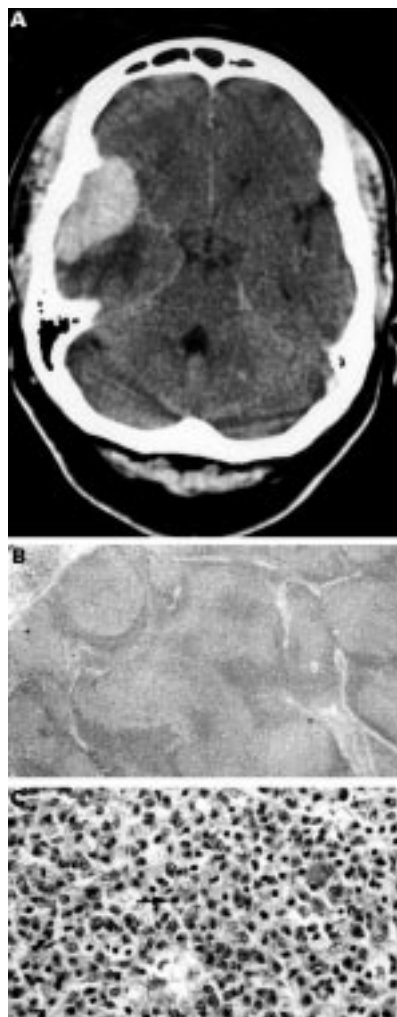

(A) Contrast enhanced CT of the head showing a 6×4×6 cm enhancing mass lesion in the region of the right lesser sphenoid wing. (B, C) Photomicrographs of the surgical specimen. (B) Section through the lesion showing irregular, ill defined lymphoid follicles. Haematoxylin and eosin, original magnification×30. (C) Follicle centre composed of a mixture of centrocytes and centroblasts with mitotic activity (arrow). Haematoxylin and eosin, original magnification×500.

meningioma (figure A). Right pterional craniotomy was performed and a tumour located under and adherent to the overlying dura was identified. It was entirely extracerebral, measuring 6×4×6 cm, with the greyish colour and hard consistency typical of a meningioma. The tumour and the adherent, thickened dura was macroscopically completely removed.

Histologically the lesion consisted of lymphoid tissue with an ill defined follicular architecture (figure B). The follicles varied in size and shape and infiltrated the overlying dura. Follicular centres were composed of a mixture of centrocytes and centroblasts with frequent mitotic figures and apoptotic bodies (figure C). Immunohistochemical staining confirmed that these cells had a B lymphocytic phenotype (CD20 positive) with kappa light chain restriction. Staining for Bcl-2 protein, which is an inhibitor of apoptosis and is expressed in 90% of follicular lymphoma, was found to be positive. The histological appearances and immunohisto-

chemical profile confirmed a follicular lymphoma.

The patient made an uneventful recovery and was referred for staging investigations and consideration of postoperative therapy. An LDH estimation was within normal limits and HIV serology was negative. Whole body CT including repeat CT of the brain did not show any evidence of lymphadenopathy or lymphomatous deposit. Bone marrow examination was declined. Postoperative adjuvant whole brain or localised radiotherapy was discussed with the patient, however, she declined any further intervention. She has been closely reviewed in the follow up clinic and after 6 months there has been no clinical or radiological evidence of relapse.

Primary intracerebral lymphomas represent about 2% of intracranial neoplasms and 2% of all lymphomas. They occur most commonly in the 6th decade of life with a female to male ratio of roughly 2:1.¹ The association between primary intracranial lymphoma and immunodeficiency has long been established, and it is not surprising, therefore, that the incidence has increased 10-fold over the past 3 decades with the onset of transplant surgery and, particularly the AIDS epidemic.² In postmortem studies, these neoplasms are found, on average, in 5.5% of AIDS cases, and malignant cerebral lymphoma is the most common diagnosis of a focal intracranial lesion in patients with AIDS.^{1,3} Malignant primary lymphoma can occur throughout the CNS and they often have a periventricular distribution. Multifocality seems to be more common in patients with AIDS. The CT scan usually shows hyperdense masses with peritumorous oedema and 92% enhance after administration of contrast medium.¹

Leptomeningeal lymphoma is usually encountered as a late complication of systemic non-Hodgkin's lymphoma, although primary leptomeningeal lymphoma is occasionally seen. The prognosis for these tumours is poor.⁴ Diffuse intracranial lymphomas have been mistaken for more common lesions: solitary primary B cell lymphoma of the cerebellopontine angle mimicking acoustic neuroma or meningioma has been reported⁵; Vigushin *et al*⁶ reported a patient with a calcified temporoparietal lymphoplasmacytic lymphoma which resembled a meningioma; however, this tumour was entirely extradural. There is only one previous report of a follicular rather than diffuse intracranial lymphoma: Rubinstein⁷ described a case of follicular lymphoma metastasis found in the dura of a 61 year old man at necropsy.

We found no report of a primary follicular extracerebral lymphoma. Similar radiological and intraoperative appearances of the tumour in our case to sphenoid wing meningioma suggest that this entity should be considered as a rare differential diagnosis.

We thank Professor Francesco Scaravilli, National Hospital for Neurology and Neurosurgery and Dr Mark Napier, The Meyerstein Institute of Oncology, Middlesex Hospital, for their help with this report.

DOMINIC J HODGSON
KAROLY M DAVID
MICHAEL POWELL
Department of Surgical Neurology

JAN L HOLTON
*Department of Neuropathology, The National Hospital
for Neurology and Neurosurgery*

FRANCESCO PEZZELLA
*Department of Pathology, University College Hospital,
London, UK*

Correspondence to: Mr Michael Powell, Department of Surgical Neurology, The National Hospital for Neurology and Neurosurgery, Queen Square, London, WC1N 3BG, United Kingdom. Telephone 0044 171 837 3611; fax 0044 171 209 3875.

- 1 Lantos PL, Vandenburg SR, Kleihues P. Tumours of the nervous system. In: Graham DI, Lantos PL, eds. *Greenfield's pathology*. 6th ed. London: Arnold 1997:766–75.
- 2 Corn BW, Marcus SM, Topham A, *et al*. Will primary central nervous system lymphoma be the most frequently diagnosed brain tumor by the year 2000? *Cancer* 1997;79:2409–13.
- 3 Russell DS, Rubinstein LJ, eds. Nervous system involvement by lymphomas, histiocytes and leukaemias. In: *Pathology of tumours of the nervous system*. 5th ed. London: Edward Arnold, 1989:590–615.
- 4 Lachance DH, O'Neill BP, Macdonald DR, *et al*. Primary leptomeningeal lymphoma: report of nine cases, diagnosis with immunocytochemical analysis, and review of the literature. *Neurology* 1991;41:95–100.
- 5 Shuangshoti S. Solitary primary lymphoma of the cerebellopontine angle: Case report. *Neurosurgery* 1995;36:595–8.
- 6 Vigushin DM, Hawkins PN, Hsuan JJ, *et al*. AL κ amyloid in a solitary extradural lymphoma. *J Neurol Neurosurg Psychiatry* 1994; 57:751–4.
- 7 Rubinstein M. Cranial mononeuropathy as the first sign of intracranial metastasis. *Ann Intern Med* 1970;70:49–54.

Determinants of the copper concentration in cerebrospinal fluid

The measurement of CSF copper concentration can serve as an indicator of brain copper concentration.^{1,2} However, the complex mechanisms by which copper crosses into the CSF, and the factors determining the CSF copper concentration in humans are largely obscure. Copper can pass into and out of the CSF by various mechanisms. For example, active transport through the blood-brain barrier or the blood-CSF barrier, or passive diffusion of the free or the bound fraction (bound to albumin or coeruloplasmin) through the blood-CSF barrier. We studied the factors influencing CSF copper concentration using a stepwise multiple linear regression model. The independent variables were age, plasma coeruloplasmin, CSF/serum albumin ratio, total serum copper concentration, and calculated serum free copper concentration (based on serum coeruloplasmin and total serum copper concentration). The CSF copper concentration was treated as a dependent variable of continuous type. We investigated lumbar CSF samples from 113 patients. These patients had dementia, extrapyramidal, or tremor symptoms; lumbar puncture was performed to exclude Wilson's disease, and none of the patients had the disease. Copper was measured by flameless atomic absorption (Perkin Elmer, HGA 500, Ueberlingen, Germany). Coeruloplasmin was determined nephelometrically (Beckman Array; Beckman Instruments, Brea, CA, USA). The age of the patients was 50.0 (SD 15.5) years; 50 were women and 63 were men. Mean serum coeruloplasmin concentrations were 394.3 (SD 11.7) mg/l. Mean serum copper concentrations were 1194 (SD 335) μ g/l. Mean calculated free copper concentrations in serum were 78.5 (SD 1285) μ g/l. Mean CSF copper concentrations were 14.16 (SD 6.0) μ g/l. The mean albumin ratio (AR) was 6.63×10^{-3} . The mean ratio of calculated serum free copper concentration to total serum copper was 6.6%, the ratio of CSF copper to serum copper was 1.2%, and the ratio of free serum copper to CSF copper was 18%. In the



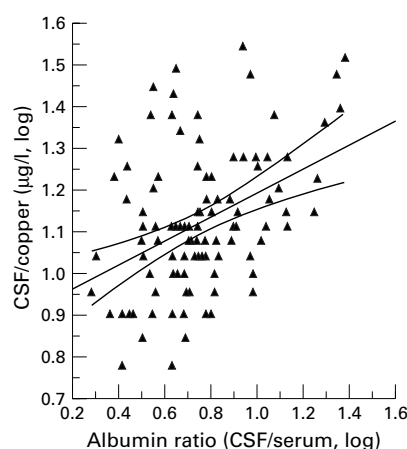

Correlation of blood-CSF barrier (albumin ratio, AR) with total CSF copper concentration (on logarithmic axes). $R=0.46$, $p=0.0001$; 95% confidence bands for the true mean of the total CSF copper concentration are shown.

stepwise linear regression model (F to enter 4.0, F to remove: 3.996), significant positive predictors of the CSF copper concentration were found to be AR ($p=0.0001$) and serum coeruloplasmin ($p=0.0057$). The other independent variables mentioned above showed no statistically significant relation with CSF copper concentration. The figure shows the simple linear regression between CSF/serum albumin ratio and CSF copper concentration (on logarithmic axes; $R=0.46$, $p=0.0001$). The formula for the CSF copper concentration, derived from the multiple linear regression model, is: $\text{copper CSF } (\mu\text{g/l}) = 5.32 \mu\text{g/l} \pm 0.653 \times \text{CSF/serum albumin ratio } (\times 10^{-3}) + 0.012 \times \text{serum coeruloplasmin } (\text{mg/l})$. According to this analysis, CSF/serum albumin ratio and serum coeruloplasmin together determine 25.3% of the variation in CSF copper concentration (adjusted $R^2=0.253$), implying that other (unknown) factors determine the remaining 74.7% of the variation. We have been able to demonstrate here that the CSF copper concentration is determined in a highly significant manner by disturbances in the blood-CSF barrier and by the serum coeruloplasmin concentration. It can be assumed from this that in the case of normal blood-CSF barrier function and a normal serum coeruloplasmin concentration, 29.7% of the measured CSF copper entered the CSF by passive diffusion bound to coeruloplasmin, and only around 0.09% by passive diffusion bound to albumin. In the case of a markedly raised CSF/serum albumin ratio of 20×10^{-3} , this would mean that 60.6% of the measured CSF copper originated from the blood (bound to coeruloplasmin). A variable fraction of the CSF copper concentration, depending on the degree of damage to the blood-CSF barrier, therefore crosses from the blood into the CSF and can be measured there. Our formula would therefore predict, in patients with Wilson's disease with an intact blood-CSF barrier (assuming a CSF/serum albumin ratio of 6.5×10^{-3}), that the CSF copper concentration is actually reduced by 27.4%, when the serum coeruloplasmin concentration falls from its normal value of 394 mg/l to 68 mg/l. In consequence, CSF copper in patients with Wilson's disease is evidently substantially free, implying that a larger fraction than previously assumed of the raised CSF copper in patients with untreated Wilson's disease originates from the brain; the fraction entering the CSF by passive dif-

fusion (bound to coeruloplasmin) tends towards zero. It can be concluded from this that, when the aim of therapy is considered in terms of the total CSF copper concentration, a region around 30% lower than the upper limit of the normal range should be aimed for. This is supported by the clinical finding that patients report feeling better when the CSF copper concentration is below this value. This analysis also shows that the raised copper concentration in the CSF can only originate from the brain. In particular, it is not associated with free serum copper, but evidently only via storage in the brain. The investigation here also shows that, after determining the CSF copper concentration, the coeruloplasmin-bound fraction originating from the plasma should be subtracted according to the formula we have given, or better, all measured copper concentrations in the CSF should be adjusted using the CSF/serum albumin ratio and serum coeruloplasmin concentration. A statistical relation with a low correlation ($p < 0.05$) between CSF protein content and CSF copper was already shown in 1989 in various neurological diseases³; our study shows a much higher significance and, in addition, the effect of serum coeruloplasmin (therefore of bound serum copper). Furthermore, we have been able to determine quantitatively the fraction of CSF copper which enters the CSF across the blood-CSF barrier.

HANS JOERGSTUERENBURG
MATTHIAS OECHSNER
SVEN SCHROEDER
KLAUS KUNZE

Neurological Department, University Hospital
Hamburg-Eppendorf, Germany

Correspondence to: Dr Hans Joerg Stuerenburg, Neurological Department, University Hospital Hamburg-Eppendorf, Martinistrasse 52, 20246 Hamburg, Germany. Telephone 0049 40 4717 4832; fax 0049 40 4717 5086.

- 1 Kodama H, Okabe I, Yanagisawa M, *et al.* Does CSF copper level in Wilson disease reflect copper accumulation in the brain. *Pediatr Neurol* 1988;4:35-7.
- 2 Weisner B, Hartard C, Dieu C. CSF copper concentration: a new parameter for diagnosis and monitoring therapy of Wilson's disease with cerebral manifestation. *J Neurol Sci* 1987; 79:229-37.
- 3 Kapaki E, Segditsa J, Papageorgiou C. Zinc, copper and magnesium concentration in serum and CSF of patients with neurological disorders. *Acta Neurol Scand* 1989;79:373-8.

Solitary intracranial myofibroma in a child

A rare case of solitary interhemispheric myofibroma with excellent outcome in a 20 month old boy is described. The clinicopathological features of this unusual condition are reviewed with emphasis on the CNS manifestations.

A case of congenital fibrosarcoma was first diagnosed by William and Schrum¹ and was subsequently renamed congenital generalised fibromatosis by Stout in 1954² as a distinct form of juvenile fibromatosis characterised by tumour-like nodules involving the skin, soft tissues, bones, and viscera. Based on the ultrastructural and immunohistochemical features of the cell of origin and the occurrence of this condition in infants, as well as congenitally, it was renamed infantile myofibromatosis by Chung and Enzinger in 1981.³ This disorder is considered to represent a hamartomatous myofibroblastic prolif-

eration, although laboratory evidence suggests that it may arise secondary to oestrogen stimulation in utero. Infantile myofibromatosis represents the most common fibrous tumour of infancy and may present with solitary or multicentric lesions. When visceral involvement is present, the multilesional form is termed "generalised". Cases with familial incidence,³ spontaneous regression,^{4,5} and fatal outcome^{3,6} have all been described. Poor outcome has generally been associated with extensive visceral involvement and relates either to mass effect with compression of vital organs and structures, or to pulmonary involvement, when subintimal or submucosal cellular proliferation results in vascular or bronchial obliteration.²

Central nervous system involvement is exceptionally rare and has been reported as a finding in the multicentric type of myofibromatosis.⁶⁻⁹ We describe a solitary interhemispheric myofibroma which presented as an intracranial mass in a 20 month old child. To our knowledge, only one other case of solitary intracranial myofibroma has been reported.¹⁰

A 20 month old Irish boy, the only son of healthy, unrelated parents, was admitted for investigation of a large head. He had one previous hospital admission at the age of 6 weeks for a respiratory tract infection. Transient muscle hypotonia was noted at that time as was his skull circumference of 43 cm. At 6 months there was no hypotonia, neurological examination was normal, and the head circumference was 49 cm. The father's head circumference was 61 cm and he stated that all of his family had "big heads". By 20 months, the patient's head circumference measured 55.6 cm and was diverging from the 97th centile. Brain CT showed a well circumscribed, contrast enhancing mass in the midline and left frontal lobe, with surrounding oedema. There was evidence of left sided hydrocephalus due to displacement of the right foramen of Munro by tumour. The radiological differential diagnosis included a primary meningeal tumour, glioma, and leukaemic deposit. The patient underwent a left frontal craniotomy and a firm, rounded mass was removed from between the hemispheres. The mass was not attached to the falx, but was firmly adherent to the left pericallosal artery. A fragment (4 mm × 2 mm) had to be left attached to the vessel. Postoperatively, he had transient paresis of the right leg, which subsequently resolved completely. Repeat CT 6 months later and at 4 years after the operation showed no evidence of recurrence or mass effect. His head circumference persisted on the 97th centile 4 years after operation. His development and clinical examination otherwise remain normal 6 years after surgery. A younger sibling is normal.

The rounded 3.0 cm mass had a whorled, fibrous, white-yellow cut surface appearance. Microscopically, it consisted of hypercellular fasciculated and storiform areas, alternating with hypocellular, hyalinised regions. Centrally a haemangiopericytoma-like pattern was seen. No mitotic figures were present and there was no evidence of haemorrhage, necrosis, or calcification. The tumour cells appeared to blend with the vessel walls. Immunohistochemical studies showed strong reactivity for vimentin and smooth muscle actin. Scattered cells showed immunoreactivity for desmin. No reactivity was noted for cytokeratin, epithelial membrane antigen, factor VIII, glial fibrillary acidic protein, or

myoglobin. Ultrastructural examination showed elongated cells with surrounding collagen fibrils, some showing intracytoplasmic myofibrils.

Solitary lesions of infantile myofibromatosis are more common than multiple lesions, with twice as many males as females being afflicted, and generally involve the skin and soft tissues, especially of the head and neck.² Solitary lesions are less commonly found in viscera or bones.¹¹ Involvement of the CNS is exceedingly rare and only one other case of a solitary mass is reported¹⁰ along with few cases of CNS involvement in the generalised form of infantile myofibromatosis.^{6-9, 11-13} The prognosis is best for cases with solitary masses and less favourable for multicentric cases, particularly where visceral lesions are present, in which morbidity and mortality derive predominantly from pulmonary involvement or mass effect.

The differential diagnosis for this lesion included meningioma, schwannoma, and haemangiopericytoma. Regionally, the histology was reminiscent of the rare microcystic variant of meningioma. Meningiomas are extremely rare in this age group, this lesion was not meningeal based and such lesions are usually reactive for epithelial membrane antigen unlike this tumour. This lesion, unlike schwannomas, showed no immunoreactivity for S-100 protein. Haemangiopericytoma is a diagnosis of exclusion and shows no reactivity for actin, unlike this tumour.

Prior reports of intracranial involvement by myofibromatosis include patients with widespread systemic involvement and multiple leptomeningeal nodules⁶ in one patient and extradural masses in another,⁸ both of which were fatal at the age of 10 days, a non-fatal⁷ extradural mass in one patient, and a patient with systemic involvement, in which there was recurrence of orbital and temporal lesions 2 years after operation. A single previous case of solitary intracranial myofibroma has been reported¹⁰ in which the patient died within 24 hours of surgery, secondary to cardiorespiratory arrest.

We present a patient with a solitary intracranial myofibroma with an excellent postoperative outcome. Although rare, infantile myofibroma should be included in the differential diagnosis of intracranial neoplasms in children.

We acknowledge the expert assistance of Drs Lucy Roarke and Dr Louis Dehner in diagnosing this case.

C B O'SUILLEABHAIN
C J MARKS
Department of Neurosurgery

D RYDER
Department of Radiology

C KEOHANE
M J O'SULLIVAN
Department of Pathology, University College Cork,
Cork University Hospital, Wilton, Cork, Ireland

Correspondence to: Dr. M.J. O'Sullivan, Lauren V Ackerman Laboratory of Surgical Pathology, Washington University Medical Center, PO Box 8118, 660, South Euclid Avenue, St Louis, MO 63110, USA. Telephone 001 314 362 0101; fax 001 314 362 8950.

1 William JO, Schrum D. Congenital fibrosarcoma. Report of case in newborn infant. *AMA Arch Pathol* 1951;51:548-52

2 Stout, A.P. Juvenile fibromatosis. *Cancer* 1954;7: 953-78.

3 Chung EB, Enzinger FM. Infantile myofibromatosis. *Cancer* 1981;48:1807-18.

4 Maude R, Hennequet A, Loubry P, et al. Fibromatose congenitale diffuse du

nouveau-ne a evolution regressive. *Ann Paediatr (Paris)* 1965;12:692-7.

5 Teng P, Warden MJ, Cohn WL. Congenital generalized fibromatosis (renal and skeletal) with complete spontaneous regression. *J Paediatr* 1963;62:748-53.

6 Zschoch H, Poley F. Angeborene generalisierte Fibromatose. *Zentralblatt allgemeine Pathologie* 1972;116:279-86.

7 Dimmick JE, Wood WS. Congenital multiple fibromatosis. *Am J Dermatopathol* 1983;5:289-95.

8 Adickes ED, Goodrich P, Auchmoedy J, et al. Central nervous system involvement in congenital visceral fibromatosis. *Pediatr Pathol* 1985;3:329-40.

9 Salamah MM, Hammoudi SM, Sadi ARM. Infantile myofibromatosis. *J Pediatr Surg* 1988; 23:975-7.

10 Cardia E, Molina D, Zacccone C, et al. Intracranial solitary-type infantile myofibromatosis. *Childs Nerv Syst* 1993;9:246-9.

11 Wiswell TE, Sakas EL, Stephenson SR, et al. Infantile myofibromatosis. *Pediatrics* 1985;76: 981-4.

12 Altemani AM, Amstalden EI, Martins Filho J. Congenital generalized fibromatosis causing spinal compression. *Hum Pathol* 1985;16: 1063-5.

13 Enzinger F, Weiss S. Fibrous tumors of infancy. In: *Soft tissue tumors*. St Louis: Mosby Year Book Inc, 1995:238-45.

Axonal polyneuropathy and encephalopathy in a patient with verotoxin producing *Escherichia coli* (VTEC) infection

Escherichia coli serotype O157:H7 causes serious food poisoning worldwide, especially in children and elderly people.¹ It is also called verotoxin producing *E coli* (VTEC), which produces a cytotoxic Shiga-like toxin. Gastrointestinal, haemorrhagic, and uraemic effects are well known in VTEC infection,² and neurological problems are likely to be more frequent than is generally recognised.³ Here we describe axonal polyneuropathy and encephalopathy in a young female patient associated with haemolytic-uraemic syndrome caused by VTEC infection.

A 26 year old woman began to have abdominal pain and haemorrhagic diarrhoea. She was admitted to an emergency hospital and diagnosed as having haemorrhagic colitis due to probable food poisoning. Then her urinary volume gradually decreased and serum creatinine increased, and she was transferred to our hospital. On the 9th day she had a high fever of 39.7°C with increased C reactive protein of 7.6 mg/l and a leukocytosis of 17 800/mm³. She was in a state of anuria and her blood analysis showed severe kidney dysfunction (increased serum creatinine of 6.76 mg/l). She had severe anaemia (haemoglobin 6.0 g/dl), fragmentation, and tear drop deformation of red blood cells in the blood smear and increased lactate dehydrogenase concentration of 4095 IU (normal range 230-460 IU), suggestive of haemolytic anaemia. Her platelet count was decreased to 21 000/mm³. The culture of her stool showed the growth of *E coli* O157:H7 and analysis of the bacterial toxins showed the presence of verotoxin, which confirmed the diagnosis of VTEC infection. She was given plasma exchange, continuous haemodialysis, and antibiotics (4 g/day fosfomycin, 600 mg/day levofloxacin, and 2 g/day cefoperazone/sulbactam). Her general status was unchanged for 1 week after admission and she was in a delirious state with visual hallucinations and tonic convulsion, indicative of encephalopathy. Brain CT disclosed mild brain swelling and there were diffuse slow waves in the frontal area on EEG. She was

given 250 mg/day diphenylhydantoin. During the next two weeks her kidney function, haemolytic anaemia, and encephalopathy gradually improved.

After recovery of consciousness she began to complain of numbness of the limbs, manifest in the legs. She described her feet as feeling like frost bite when she was lying on the bed, and this gradually exacerbated to be a burning pain. On examination she was alert and cooperative. Her cranial nerves were normal. Muscle strength was normal and coordination was intact. Deep tendon reflexes were decreased in the four limbs. Sensation for vibration was impaired in the lower legs, but preserved for pin prick, light touch, and joint sensation. Routine laboratory data including haematological studies, serum chemistry, urinalysis, and CSF analysis were normal. Serum concentrations of vitamin B1, B6, and B12 were normal. Nerve conduction studies were carried out on her right limbs, and showed normal findings in the distal latencies, motor conduction velocities, and F wave latencies of the median, ulnar, and tibial nerves, and no evidence of conduction block. However, there were decreased compound muscle action potentials (1.18 mV) and mild slowing of motor conduction velocity (41.0 m/s) in the peroneal nerve. There were also markedly decreased amplitudes of the sensory nerve action potentials in the ulnar (6.46 µV) and sural (0.98µV) nerves. These findings and the clinical features confirmed the diagnosis of sensory dominant, axonal polyneuropathy. She was given 300 mg/day sulindac (an anti-inflammatory agent) and 1500 µg/day mecobalamin (vitamin B12) without effect. Two weeks after administration of 300 mg/day oral mexiletin, her numbness and pain gradually disappeared.

The patient was diagnosed as having VTEC infection, because of a typical history of an acute haemorrhagic colitis, the cultured growth of enterohaemorrhagic *E coli* O157:H7, and the detection of verotoxin in her stool. She had haemolytic-uraemic syndrome (haemolytic anaemia, thrombocytopenia, and uraemia, following diarrhoea), which is the main complication of VTEC infection. Experimentally, vero cells, an immortalised primate kidney cell line, are killed by low doses of verotoxin through the process of apoptosis.^{1,2} Verotoxin shows similar cytotoxicity on human glomerular microvascular endothelial cells via inflammatory mediators such as tumour necrosis factor-α, which induced an increase in the numbers of verotoxin receptors, leading to a microvascular thrombosis.² Our patient was treated with antibiotics, plasma exchange, and continuous haemodialysis, with benefit.

During the course of the disease, our patient was in a delirious state with visual hallucinations and tonic convulsion. She showed mild brain swelling on CT and diffuse slow waves in the frontal area on EEG, evidence of encephalopathy. Previous reports have shown that the incidence of encephalopathy in haemolytic-uraemic syndrome (mostly of VTEC infection) is 30% to 52%,³ including seizures in 17%-44%, altered consciousness in 7%-40%, and paralysis in 1%-16%. Many of the patients, including ours, seemed to have metabolic encephalopathy, but some developed encephalopathy without metabolic abnormalities.³ There is experimental evidence that verotoxin has direct virulence to both endothelial cells and neurons in the nervous system, and its initial lesion is in the hypothalamic areas, then

spreading into the hippocampus and the brainstem.⁴ The convulsions in our patient was successfully treated with 250 mg/day diphenylhydantoin, and her encephalopathy gradually improved during plasma exchange and haemodialysis.

After recovering consciousness, she began to complain of numbness of her limbs, and a burning pain which exacerbated in the night. Nerve conduction studies and the clinical features confirmed the diagnosis of sensory-dominant, axonal polyneuropathy. At this stage metabolic abnormalities were not detected and serum concentrations of vitamins B1, B6, and B12 were normal. Her numbness and tingling sensation ameliorated after 2 weeks administration of 300 mg/day oral mexiletin, an agent with a membrane stabilising effect. Up to now, to our knowledge, peripheral neuropathy has not been reported in VTEC infection other than in one patient, by Hamano *et al.*,⁵ who showed bilateral phrenic nerve palsy for 2 weeks after recovering consciousness. The above experimental evidence suggests that microcirculatory disturbance or direct toxicity to the neuronal cells by verotoxin could cause axonal neuropathy in VTEC infection.

RYUJI SAKAKIBARA
TAKAMICHI HATTORI
KEIKO MIZOBUCHI
SATORU KUWABARA
Department of Neurology

MITSUGU OGAWA
First Department of Internal Medicine, Chiba
University, 1-8-1 Inohana Chuo-ku, Chiba 260,
Japan

Correspondence to: Dr Ryuji Sakakibara, Department of Neurology, Chiba University, 1-8-1 Inohana Chuo-ku, Chiba 260, Japan.

- 1 Cola JE. Clinical, microbiological and epidemiological aspects of *Escherichia coli* O157 infection. *FEMS Immunol Med Microbiol* 1998;20:1-9.
- 2 Arbes GS. Association of verotoxin-producing *E. coli* and verotoxin with hemolytic uremic syndrome. *Kidney Int* 1997;51(suppl):S91-6.
- 3 Sheth KJ, Swink HM, Haworth N. Neurological involvement in hemolytic-uremic syndrome. *Ann Neurol* 1986;19:90-3.
- 4 Fujii J, Yoshida S. Magnetic resonance imaging and histopathological study of brain lesions in rabbits given intravenous verotoxin 2. *Infect Immun* 1996;64:5053-60.
- 5 Hamano S, Nakanishi Y, Nara T. Neurological manifestations in hemorrhagic colitis associated with *Escherichia coli* O157:H7. *No To Hattatsu* 1992;24:250-6. (In Japanese with English abstract.)

Crying spells as symptoms of a transient ischaemic attack

In the absence of depression, crying spells associated with neurological disease usually result from pseudobulbar palsy or, more rarely, from crying seizures. To our knowledge, there are no prior reports of crying spells heralding or signifying a transient ischaemic attack. We report on a patient with prominent cerebrovascular risk factors who had a transient episode of intractable crying and focal neurological findings.

The patient was a 55 year old right handed man who presented with acute, uncontrolled crying spells followed by left sided paraesthesias. Around 6 00 am he awoke with a diffuse, pressure headache and suddenly started crying for no apparent reason. There was no accompanying feeling of sadness. This crying, which involved lacrimation and "sobbing," abruptly ceased after 5 minutes.

Within 30 minutes of his initial crying spell, his headache had resolved but he became aware of numbness over his left face and numbness and pain in his left neck and arm. The numbness was not progressive, and the patient did not complain of paraesthesias in his trunk or left leg. He denied photophobia, nausea or vomiting, blurred vision, visual obscurations, difficulty swallowing, dysarthria, or focal weakness. Over the next 2 to 3 hours, he had five more crying spells, each lasting 5 to 10 minutes, occurring out of context, without precipitating factors or sadness, with an acute onset and offset, and without alteration of consciousness. The patient's left face and arm numbness persisted during and between these crying spells but abruptly resolved shortly after his last crying spell. This patient had hypertension, diabetes mellitus, coronary artery disease, an old myocardial infarction, raised cholesterol concentrations, and a history of heavy smoking.

On examination between recurrent crying spells, his blood pressure was 143/92 with a regular pulse of 62, and there were no carotid bruits. His mental status was normal. Cranial nerve examination disclosed a flattening of the left nasolabial fold and decreased pinprick sensation over his left face with an occasional mild facial twitching. Cranial nerves IX-XII were intact, and gag reflex and palate elevation were normal. He did not have dysarthria or a brisk jaw jerk. The rest of the neurological examination showed mild weakness in his left upper arm, and decreased pinprick and temperature sensation over the left half of his body. His reflexes were +2 and symmetric with downgoing toes.

The patient lacked prior depression, new depressive symptoms, or prior crying spells as an adult except for a single episode during dental anaesthesia. At the time of his admission, he had not had any recent adverse events in his life, and was totally surprised by his reaction.

The patient's crying spells, paraesthesias, and neurological findings entirely resolved within about 3 hours. Routine laboratory tests, ECG, and CT were normal. Two days after admission, MRI disclosed a mild degree of white matter capping over the right frontal horn, and an EEG showed frontal intermittent rhythmic delta activity but no epileptiform changes. Carotid Doppler studies showed atherosclerotic changes without haemodynamically relevant obstruction. He was discharged on antiplatelet therapy with aspirin.

These results suggest that crying spells can be a manifestation of a transient ischaemic attack. He presented with paroxysmal crying spells followed by a left sided hypaesthesia and a mild left sided weakness, all of which resolved. His crying was non-emotional, inappropriate to the context, and did not correspond to his underlying mood. Moreover, the patient had multiple vascular risk factors supportive of a cerebrovascular aetiology for his episode.

The most common cause of pathological crying is pseudobulbar palsy, a complication of strokes and other diffuse or bihemispheric brain damage.¹ Pseudobulbar palsy results from bilateral interruption of upper motor neuron innervation of bulbar motor nuclei and brainstem centres. In addition to crying, pseudobulbar palsy may include dysarthria, dysphagia, bifacial weakness, increased facial and mandibular reflexes, and weak tongue movements. There were no signs or symptoms of pseudobulbar palsy in this patient.

Crying or dacrystic seizures also occur but are rare. These seizures are part of the range of complex partial seizures and usually emanate from the right temporolimbic system.² Crying seizures may result from prior cerebral infarctions.³ Although our patient had mild twitching of his left face, he did not have other evidence suggesting definite seizure activity.

It is likely that this patient had a single transient ischaemic attack with multiple crying spells. The localisation of his attack is unclear; involvement of the right thalamus or neighbouring internal capsule is a possibility. Similar to spells of laughter, spells of crying may occur in relation to unilateral cerebrovascular events. Although most reports of crying after unilateral strokes have reported left hemispheric lesions,⁴ crying also may result from right hemispheric strokes.⁴ Even more similar to our patient, sudden laughing spells, "le fou rire prodromique," rarely precede strokes involving the left capsular-thalamic, lenticular-caudate, or pontine regions.⁵ Our patient may have had a comparable phenomenon from the right hemisphere. The mechanism for this phenomenon may have been temporary activation or stimulation of ischaemic motor pathways.

MARIO F MENDEZ
YURI L BRONSTEIN

Department of Neurology, University of California at
Los Angeles, West Los Angeles Veterans Affairs Medical
Center, Los Angeles, CA, USA

Correspondence to: Dr MF Mendez, Neurobehavior Unit (691/116AF), West Los Angeles V.A. Medical Center, 11301 Wilshire Blvd, Los Angeles, CA 90073, USA. Telephone 001 310 478 3711 ext 42696; fax 001 310 268 4181; email mmendez@UCLA.edu

- 1 Dark FL, McGrath JJ, Ron MA. Pathological laughing and crying. *Aus N Z J Psychiatry* 1996;30:472-9.
- 2 Luciano D, Devinsky O, Perrine K. Crying seizures. *Neurology* 1993;43:2113-7.
- 3 Wong DZ, Steg RE, Furell N. Crying seizures after cerebral infarction [letter]. *J Neurol Neurosurg Psychiatry* 1995;58:480-1.
- 4 House A, Dennis M, Molyneux A, *et al.* Emotionalism after stroke. *BMJ* 1989;298:991-4.
- 5 Carel C, Albuher JF, Manelfe C, *et al.* Fou rire prodromique heralding a left internal carotid artery occlusion. *Stroke* 1997;28:2081-3.

Continuous drop type of orthostatic hypotension

Orthostatic hypotension has usually been evaluated for 2-10 minutes after standing.^{1,2} Multiple system atrophy (MSA: Shy-Drager syndrome) is one of the neurodegenerative diseases which show marked orthostatic hypotension. We studied changes of blood pressure for more than 20 minutes after standing in 30 patients with MSA.

The patients lay down on a tilting table, and an intravenous cannula was introduced into the cubital vein more than 30 minutes before the 25 minute test of 60° head up tilt. Blood pressure and heart rate were recorded every minute with an automatic sphygmomanometer. Patients could clearly be classified into two groups in terms of the time taken to reach the minimum blood pressure. In 12 patients systolic blood pressure fell rapidly, reached a minimum within 5 minutes, and then remained stable or partially recovered (early drop type); whereas, in 13 patients blood pressure fell immediately after tilting but kept decreasing by more than 8 mm Hg from that at 5 minutes (mean 12.8 mm Hg;



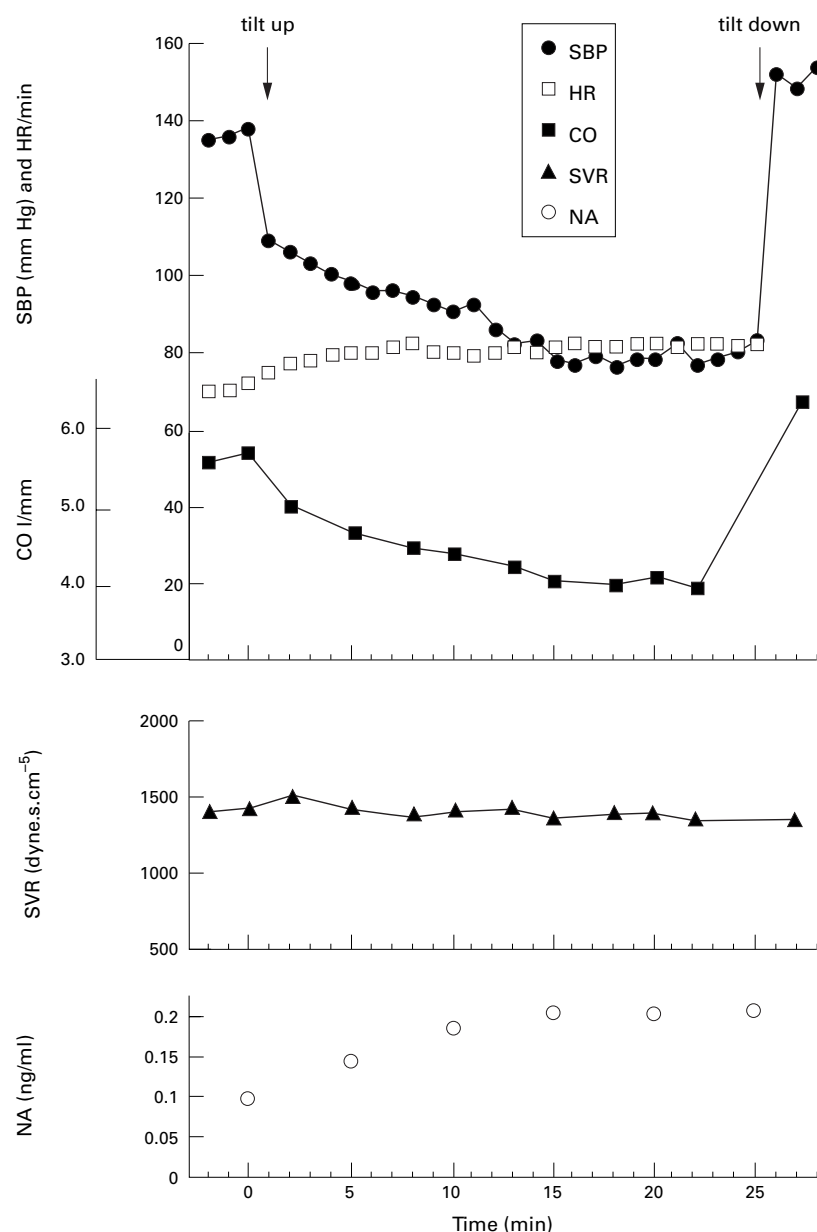

Continuous drop type of orthostatic hypotension during 25 minute tilt up in a patient with MSA. SBP=systolic blood pressure; HR=heart rate; CO=cardiac output; SVR=systemic vascular resistance; NA=plasma noradrenaline concentration.

maximum 74 mm Hg), taking more than 10 minutes to reach the minimum (continuous drop type) (figure). The other five patients could not remain standing for more than 5 minutes because of symptoms of orthostatic hypotension. No patient showed the sudden drop in blood pressure and heart rate seen in vasovagal syncope. In the continuous drop type, there were no decreases between 5 and 20 minutes in heart rate (+2.3 bpm) and the noradrenaline (norepinephrine) level (+0.05 ng/ml) during the decrease in blood pressure. A slight increase in packed cell volume between 5 and 20 minutes was noted (mean=1.4%).

Most patients with continuous drop type orthostatic hypotension reported reduced endurance for more than 10 minutes of exercise (easy fatigability). Two experienced syncope more than 20 minutes after standing.

We used a Swan-Ganz catheter to investigate the haemodynamics in three patients with orthostatic hypotension of the continu-

ous drop type. To prevent the concentration of plasma, saline of calculated volume was infused during tilting. During the continuous decrease in blood pressure, cardiac output proportionally decreased but systemic vascular resistance did not change (figure).

Our results suggest that in many patients with MSA the blood pressure drops continuously on standing. The continuous blood pressure drop is caused by continuous reduction of cardiac output. A part of the mechanism for continuous reduction of cardiac output should be lack of reflex tachycardia and no significant release of noradrenaline which are caused by interruption of the baroreflex arc, as is known in MSA.³ However, further explanation, such as continuous vasodilatation of the volume vessels, is necessary for the difference in mechanisms between the early drop type and the continuous drop type. As we did not record heart rate and blood pressure continuously and did not evaluate ventricular function by echocardi-

graphy, the final conclusion and its interpretation require further study.

We think that more than a 20 minute tilt up study is needed to evaluate orthostatic hypotension and that reduced endurance of exercise and the syncope that occurs some time after standing should be considered symptoms of a continuous drop in blood pressure.

TAKANORI YOKOTA
KAZUTO MITANI
YUKINOBU SAITO
Department of Neurology

TOSHIYUKI ONIKI
Third Department of Internal Medicine, Tokyo Medical
and Dental University, Tokyo 113, Japan

MICHIYUKI HAYASHI
Department of Neurology, Tokyo Metropolitan
Neurological Hospital, Tokyo 183, Japan

Correspondence to: Dr Takanori Yokota, Department of Neurology, Tokyo Medical and Dental University, 1-5-45 Yushima, Bunkyo-ku, Tokyo 113-8519, Japan. Telephone +81-3-5803-5234; fax +81-3-5808-0169.

- 1 Mathias CJ, Bannister R. Investigation of autonomic disorders. In: Bannister R, Mathias CJ, eds. *Autonomic failure. A textbook of clinical disorders of the autonomic nervous system*. Oxford: Oxford Medical Publications, 1992:255-90.
- 2 Low PA. Laboratory evaluation of autonomic failure. In: Low PA, ed. *Clinical autonomic disorders*. New York: Little, Brown, 1993:169-95.
- 3 Oppenheimer D. Lateral horn cells in progressive autonomic failure. *J Neurol Sci* 1980;46: 393-404.

CORRESPONDENCE

Respiratory aspects of neurological disease

An account of respiratory aspects of neurological disease, such as the highly informative one presented,¹ would be incomplete without mention of breathlessness resulting from neurogenic pulmonary oedema, characterised by an "increase in extravascular lung water in patients who have sustained a change in neurological condition".² Neurological disorders associated with this syndrome include subarachnoid haemorrhage, middle cerebral artery stroke, and cerebellar haemorrhage.² Brain stem stroke, acute hydrocephalus due to colloid cyst of the third ventricle, closed head injury, and status epilepticus, were also documented as risk factors in a literature review by Smith and Matthey,² who proposed, on the basis of their own study, that increased pulmonary vascular hydrostatic pressure might be a more significant aetiopathogenic mechanism than increased pulmonary capillary permeability.² A more direct link between neurogenic myocardial damage and pulmonary oedema can be postulated when subarachnoid haemorrhage is complicated by reversible severe left ventricular dysfunction, as documented in two cases reported by Wells *et al.*³

O M P JOLOBE
Department of Medicine for the Elderly,
Tameside General Hospital, Fountain Street,
Ashton under Lyne OL6 9RW, UK

- 1 Polkey MI, Lyall RA, Moxham J, *et al.* Respiratory aspects of neurological disease. *J Neurol Neurosurg Psychiatry* 1999;66:5–15.
- 2 Smith WS, Matthay MA. Evidence for a hydrostatic mechanism in human neurogenic pulmonary oedema. *Chest* 1997;111:1326–33.
- 3 Wells C, Cujec B, Johnson D, *et al.* Reversibility of severe left ventricular dysfunction in patients with subarachnoid haemorrhage. *Am Heart J* 1995;129:409–12.
- 2 M Hadjivassiliou, R A Grünewald, G A B Davies-Jones, *et al.* Clinical, radiological, neurophysiological, and neuropathological characteristics of gluten ataxia. *Lancet* 1999;352:1582–5.
- 3 Harding A E. Idiopathic late onset cerebellar ataxia: a clinical and genetic study of 36 cases. *J Neurol Sci* 1981;51:259–71.

Pellecchia et al reply:

We thank Hadjivassiliou *et al* for their interesting comments on our paper. They suggest that patients with gluten ataxia can be distinguished by the late onset of gait ataxia and the relatively mild upper limb signs. Our results support the finding of a late onset in these patients, but this feature cannot be considered a distinctive one. In fact, in our population 11 out of 24 patients with idiopathic cerebellar ataxia had a late onset, but only three of them were affected by celiac disease.¹ Furthermore, we do not think that celiac patients may be distinguished by mild upper limb signs and coexistent neuropathy; in our study 20 out of 24 patients with idiopathic cerebellar ataxia, including the three patients with celiac disease, had ataxic gait as the presenting and prominent clinical feature. Similarly, nerve conduction studies, performed in 17 out of 24 patients, showed a peripheral neuropathy in nine, including two out of the three patients with celiac disease.¹

We understand that some discrepancies arise comparing our study with that of Hadjivassiliou *et al.* Firstly, only six out of their 28 patients had evidence of cerebellar atrophy on MRI,² whereas all of our patients had cerebellar atrophy. Secondly, many of their patients had a peripheral neuropathy in the absence of cerebellar atrophy.³ This finding could explain the relatively mild upper limb signs. Although two of our three celiac patients had a clinically silent peripheral neuropathy, we think that their ataxia was explained by cerebellar atrophy. Thirdly, we found a high prevalence (12.5%) of celiac disease on duodenal biopsy among patients with idiopathic cerebellar ataxia,¹ whereas none of the six patients with cerebellar atrophy described by Hadjivassiliou *et al* showed histological features of celiac disease.² It would be interesting to know the prevalence of gluten ataxia among all ataxic patients screened for antigliadin by Hadjivassiliou *et al.*

Our series is too small to estimate the sensitivity of both antigliadin and antiendomysium antibodies in gluten ataxia; unfortunately Hadjivassiliou *et al* did not report any data on antiendomysium antibody screening in their patients. On the other hand, we were surprised at the high prevalence of antigliadin antibody positivity (12%) in the normal population studied by Hadjivassiliou *et al* in a previous report.³ This is by contrast with the 2% of antigliadin antibody positivity found in a large population by Catassi *et al.*⁴ Further studies are required to better characterise the syndrome of cerebellar ataxia associated with celiac disease or gluten sensitivity.

M HADJIVASSILIOU
R A GRÜNEWALD
G A B DAVIES-JONES

Department of Neurology, Royal Hallamshire Hospital,
Glossop Road, Sheffield S10 2JF, UK

Correspondence to: Dr G A B Davies-Jones,
Department of Neurology, Royal Hallamshire Hospital,
Glossop Road, Sheffield S10 2JF, UK.

M T PELLECCCHIA
R SCALA
A FILLA
G DE MICHELE
P BARONE

Department of Neurological Sciences, Via S Pansini 5,
80131 Naples, Italy

1 Pellecchia MT, Scala R, Filla A, *et al.* Idiopathic cerebellar ataxia associated with celiac disease: lack of distinctive neurological features. *J Neurol Neurosurg Psychiatry* 1999;66:32–5.

1 Pellecchia MT, Scala R, Filla A, *et al.* Idiopathic cerebellar ataxia associated with celiac disease: lack of distinctive neurological features. *J Neurol Neurosurg Psychiatry* 1999;66:32–5.

- 2 Hadjivassiliou M, Grünewald RA, Chattopadhyay AK, *et al.* Clinical, radiological, neurophysiological, and neuropathological characteristics of gluten ataxia. *Lancet* 1998;352:1582–5.
- 3 Hadjivassiliou M, Gibson A, Davies-Jones GAB, *et al.* Does cryptic gluten sensitivity play a part in neurological illness? *Lancet* 1996;347:369–71.
- 4 Catassi C, Ratsch IM, Fabiani E, *et al.* Coeliac disease in the year 2000: exploring the iceberg. *Lancet* 1994;343:200–3.

Procainamide for faecal incontinence in myotonic dystrophy

We read with interest the article by Abercrombie *et al* which describes the pathophysiology and surgical management of faecal incontinence in two siblings with severe myotonic dystrophy.¹

In the authors' experience, long term results of both medical and surgical management of the faecal incontinence were unsatisfactory, as proved by the fact that postanal sphincter repair restored faecal continence only for a brief time.

The authors' pessimistic conclusions suggest that "faecal incontinence in myotonic dystrophy is difficult to relieve by any currently available treatment other than colostomy". It should be noted, however, that the medical treatment used is not specified in the text.

Our experience with medical treatment using procainamide in a patient with severe myotonic dystrophy and faecal incontinence is less disappointing.² The patient—a 19 year old man—had had his illness diagnosed 4 years earlier on clinical grounds and electrophysiological and genetic tests. Early symptoms of sphincteric impairment developed soon after, including mild stress urinary incontinence and minor episodes of poor control of loose stool.

A complete diagnostic investigation, including physical examination, defecography, and electrophysiological tests of pelvic floor musculature, was performed. At physical examination, digital anorectal evaluation showed low squeeze pressures. A reduced rectal diameter (4.5 cm), anal gaping, and barium loss at rest were found at defecography. Motor evoked potentials elicited by cortical and lumbar magnetic stimulation and recorded from the external anal sphincter³ showed a normal latency and decreased amplitude. Somatosensory evoked potentials after anal stimulation and sacral reflex latency were normal. EMG recording of the external anal sphincter showed, as in the first patient of Abercrombie *et al*, a decreased number of motor units and multiple myotonic discharges. Few motor unit potentials presented polyphasic waveforms and decreased duration and amplitude.

A regular treatment with procainamide (300 mg twice a day) lead to a dramatic improvement of both systemic myotonia and faecal incontinence. A 13 month follow up assessment has shown a stable clinical improvement. Repeated electrophysiological investigation showed disappearance of myotonic discharges at the external anal sphincter, whereas defecography disclosed an improved rectal compliance (5.2 cm in diameter) at capacity and no more than a barium leak on straining.

The pathophysiology of motor disorders of the gastrointestinal tract in myotonic dystrophy is still debated and controversial. Histological study of the external anal sphincter and

the EMG pattern in patients with myotonic dystrophy show a multitude of defects including expression of myotonia, myopathy, muscular atrophy, and neural abnormalities.¹⁻⁴

The possible management of myotonia and some of its clinical manifestations, such as dyspnoea,⁵ by antimyotonic drugs (disopyramide and procainamide), justifies the use of the same pharmacological approach in anal sphincteric dysfunction manifested in a few cases of myotonic dystrophy.

We conclude that treatment of faecal incontinence with procainamide should always be attempted before any surgical option in patients with myotonic dystrophy.

G PELLICIONI

O SCARPINO

Department of Neurology, INRCA, Geriatric Hospital, Ancona, Italy

V PILONI

Department of Radiology, Az. N 7, Ancona, Italy

Correspondence to: Dr Giuseppe Pelliccioni, Department of Neurology, Geriatric Hospital, via della Montagnola, 164, 60100 Ancona, Italy. Telephone 0039 071 8003432; fax 0039 071 8003530; email: o.scarpino@fastnet.it

- 1 Abercrombie JF, Rogers J, Swash M. Faecal incontinence in myotonic dystrophy. *J Neurol Neurosurg Psychiatry* 1998;64:128-30.
- 2 Pelliccioni G, Scarpino O, Piloni V. Faecal incontinence in a patient with myotonic dystrophy: efficacy of procainamide. *Electroencephalogr Clin Neurophysiol* 1997;103:125.
- 3 Pelliccioni G, Scarpino O, Piloni V. Motor evoked potentials recorded from external anal sphincter by cortical and lumbosacral magnetic stimulation: normative data. *J Neurol Sci* 1997;149:69-72.
- 4 Eckardt VF, Nix W. The anal sphincter in patients with myotonic muscular dystrophy. *Gastroenterology* 1991;100:424-30.
- 5 Fitting JW, Leuenberger P. Procainamide for dyspnea in myotonic dystrophy. *Am Rev Respir Dis* 1989;140:1442-5.

Flail arm syndrome or Vulpian-Bernhardt's form of amyotrophic lateral sclerosis

We read with interest the article by Hu *et al*¹ concerning flail arm syndrome, a distinctive variant of amyotrophic lateral sclerosis. The authors presented a subgroup of patients affected by amyotrophic lateral sclerosis that predominantly showed signs of lower motor neuron disease in the upper limbs without significant functional involvement of other regions upon clinical presentation. This subgroup of patients is clinically characterised by the display of progressive atrophy and weakness in the arms with little effect on the bulbar muscles or legs. Atrophy and loss of strength affect the upper limb muscles in a more or less symmetric manner, prevalent in the proximal muscles. The comparative study with the rest of the amyotrophic lateral sclerosis group supplies very interesting details for the physician, such as a clear predominance among men, and a longer median survival. They conclude by suggesting that this syndrome could be a new variant of amyotrophic lateral sclerosis.

Finally, the authors carry out a historical review and refer to the fact that this distinctive amyotrophic lateral sclerosis variant was probably first described by Gowers in 1888, furnished with exquisite graphic illustrations.

To this effect, we draw attention to prior descriptions of the same syndrome, reported

by Vulpian² in 1886, known in Franco-German literature as Vulpian-Bernhardt's form.

In his book *Maladies du Système Nerveux* Vulpian described a patient who showed signs of weakness and symmetric proximal atrophy of neurogenic origin, and called it chronic anterior poliomyelitis. The patient showed symptoms of proximal amyotrophy, and signs of denervation and upper motor neuron involvement. Since then, in those countries and other countries under their influence,^{3,4} we have come to use the eponym of Vulpian-Bernhardt's syndrome to describe those forms of amyotrophic lateral sclerosis with more or less symmetric involvement of the proximal muscles of the upper limbs at the clinical onset.

A certain enigma exists surrounding the characteristic distribution of weakness and muscle atrophy. The reason for the prevalence in the proximal muscles of the upper limbs is unknown. We can furnish little more information in this respect. However, in the 1960s, in the differential diagnosis of this syndrome, it was proposed that the muscles predominantly affected in Vulpian-Bernhardt's form were the deltoideus, the infraespinatus, the supraespinatus, the sternocleidomastoideus, and the teres minor. The predominant involvement in these muscles permitted its distinction from that previously called Erb's dystrophy.⁵

As a consequence of the atrophy of these muscles, the upper limbs adopt a characteristic position, with the shoulders slumped, and the arms, forearms, and hands in pronation.

As the illness progresses, the hand muscles are affected, with atrophy of the following muscles: opponens pollicis, flexor brevis, abductor pollicis brevis, adductor pollicis, interossei, and lumbricales, which leads to the formation of the characteristic Aran-Duchenne hand.

Obviously, signs of corticospinal involvement with hyperreflexia in the lower limbs and Babinski's sign both appear. In the initial stages of the illness, there is no effect on the diaphragm. The presence of signs of involvement of the upper motor neuron, its different clinical evolution, and the data supplied by genetic molecular investigation allow us to distinguish the syndrome previously known as Vulpian-Bernhardt and now rebaptised as flail arm syndrome from other motor neuron syndromes such as of the spinal muscular atrophies, Kennedy's disease, multifocal motor neuropathy, and monomelic amyotrophy.

JOSEP GAMEZ

CARLOS CERVERA

AGUSTIN CODINA

Servicio de Neurología, Hospital Gral Universitari Vall d'Hebron, Passeig Vall d'Hebron 119-135, 08035 Barcelona, Spain

Correspondence to: Dr Josep Gamez, Servicio de Neurología, Hospital Gral Universitari Vall d'Hebron, Passeig Vall d'Hebron 119-135, 08035 Barcelona, Spain. email 12784jgc@comb.es

- 1 Hu MTM, Ellis CM, Al-Chalabri AA, *et al*. Flail arm syndrome: a distinctive variant of amyotrophic lateral sclerosis. *J Neurol Neurosurg Psychiatry* 1998;65:950-1.
- 2 Vulpian A. *Maladies du système nerveux (moelle épinière)*. Vol 2, chapter 23. Paris: Octave Doin, 1886:436.
- 3 Hurvitz L, Lapresle J, Garcin R. Atrophie musculaire neurogène de topographie proximale et symétrique simulant une myopathie. Étude de deux observations. *Rev Neurol (Paris)* 1961;104:98-107.

4 Erbslöh F. In: Bodechtel G, ed. *Differentialdiagnose neurologischer Krankheitsbilder*, 2nd ed. Stuttgart: Georg Thieme Verlag, 1963:676-701.

5 Hallen O. Das Verteilungsschema der scapulohumeralen Formen chronisch progressiver myotrophischer Erkrankungen. Ein Beitrag zur klinischen Differentialdiagnose der Erbschen juvenilen Muskeldystrophie und des Typus Vulpian-Bernhardt der spinalen progressiven Muskelatrophie. *Deutsche Zeitschrift für Nervenheilkunde* 1966;188:1-11.

Pain after whiplash

This latest study from Lithuania¹ is an answer to many questions—namely, that the previous difficulties that these researchers had with identifying the late whiplash syndrome in Lithuania is that they were not looking “in the right place”. As it turns out, the problem is that Lithuanians simply are not behaving the way many in western countries expounding myths of whiplash would like. There are some methodological issues which can be considered, as below, but the lesson of discarding “unsightly” data because it is too disturbing to one's personal view and vested interest in the whiplash controversy has already been taught elsewhere.² Suffice it to say that the truth has been laid bare and we (those of us struggling with epidemic proportions of the late whiplash syndrome in our own countries) now need to enlighten ourselves and put this data to practical use in helping whiplash patients rather than resisting the inevitable.

After completion of the first historical cohort study, this more recent study selects an entirely separate, distinct sample of these “misbehaving” Lithuanians, but in a more intriguing fashion. This is the first true inception cohort study wherein people who have not been preselected by their attendance at emergency departments, or contaminated by therapists or lawyers, can be studied to appreciate the natural evolution of the injury which underlies whiplash associated disorders grades 1 and 2. This is the study's greatest strength. The study has, however, its limitations.

The first consideration is that there were 98 accident victims who reported acute symptoms, and thus were at risk for the late whiplash syndrome. How does this compare with other studies documenting the natural evolution of the late whiplash syndrome? The Swiss study may be useful for comparison because it too has only 117 subjects, yet is much quoted. Setting aside for the moment that the Swiss study is hampered by the selection atrocity of advertising for subjects, and has a host of other reportedly fatal faults³, and giving some benefit of the doubt, the study is said to be an accurate representation of the state of affairs in Switzerland at that time. Yet, in Switzerland, not even 60% manage to recover fully by 3 months and many of these were reporting total disability during that time, whereas the Lithuanians fully recover in 4 weeks or less, with little or no therapy, and no disability. Studies in other western countries disclose an even greater contrast, with 50%–70% of patients reporting pain even after 3–6 months, despite the fact that all these studies are examining the same grades (1 and 2) of whiplash associated disorders.^{4,5} Thus, while the sample size is small in this Lithuanian study, it is comparable with others reporting the prognosis of whiplash, and yet gives a different picture of outcome.

A second consideration is that perhaps these Lithuanians are in very minor collisions. True, some of their vehicles were completely wrecked, but perhaps the vehicles were not very good quality and so were easily damaged. Perhaps that is why this cohort had such a good outcome and only minor injuries. This is an unhelpful consideration however, as studies in Canada have shown that those with absolutely no vehicle damage, in very low velocity collisions, are just as likely to report chronic pain as those in more severe collisions.^{4,5} Lithuanians seem to behave appropriately then for minor collisions (if that is what they indeed had), but Canadians seem unable to behave appropriately. Again, another cultural rift in the rate of recovery from whiplash injury is demonstrated.

Thirdly, there are sex differences and even differences in seat belt usage between this population and some others, but even then, it does not seem to matter what sex, age, and use of seat belts there is in other western countries, none of these preclude chronic pain. In Lithuania, those who were female, and who did not wear seat belts, still insisted on behaving as the rest of the cohort.

Finally, perhaps the Lithuanians simply refuse to report their chronic pain, and chronic pain cannot be studied in other cultures in this way. The Lithuanians have no reluctance to report acute pain, but perhaps for some reason wish to "suffer in silence" in spite of chronic pain and disability. This would be a potential flaw if it was not simultaneously shown in this study that the general Lithuanian population reports the same prevalence, frequency, and character of neck pain and headache as does the general population in western countries.^{1,6} If there were study design barriers to identifying symptoms, the control population would have grossly underreported their symptoms. Indeed, chronic pain can and is reported by studies in many different cultures and languages, including Japan, France, Italy, and others. If researchers in these non-English speaking populations can use simple questionnaires to document the late whiplash syndrome so effectively there, then the same should be possible in Lithuania.

And so, despite the potential limitations of this study as outlined, there is no way to get around the stark realisation that the natural history of the acute whiplash injury in Lithuania is a benign syndrome with 4 weeks or less of pain. Equally compelling is the fact that Lithuania is not the only place where researchers are having difficulty identifying epidemics of chronic pain. Recovery from acute whiplash injury without neurological injury or fracture routinely occurs within 4–6 weeks in Germany⁴ and Greece.⁵ The time has thus come for a reconciliation of these epidemiological observations with our own experience of late whiplash syndrome in western countries. The truth has been laid bare and it is our responsibility to utilise this truth to help prevent the chronic pain and the suffering we otherwise encounter.^{7,8}

R FERRARI
12779-50 Street, Edmonton,
Alberta, T5A 4L8 Canada

1 Obelieniene D, Schrader H, Bovim G, *et al.* Pain after whiplash: a prospective controlled inception cohort study. *J Neurol Neurosurg Psychiatry* 1999;279:84.

2 Ferrari R, Russell AS. Whiplash: heading for a higher ground. A point of view. *Spine* 1999;24:97–8.

- 3 Kwan O, Friel J. A comment on Radanov BP. Common whiplash: research findings revisited [letter]. *J Rheumatol* 1999;26:1205–6.
- 4 Bonk A, Ferrari R, Giebel GD, *et al.* A prospective randomized, controlled outcome study of two trials of therapy for whiplash injury. *Journal of Musculoskeletal Pain* 1999 (in press).
- 5 Partheni M, Constantoyannis C, Ferrari R, *et al.* Prospective cohort outcome study of whiplash injury in Greece. *Journal of Musculoskeletal Pain* 1999 (in press).
- 6 Obelieniene D, Bovim G, Schrader H, *et al.* Headache after whiplash: a historical cohort study outside the medico-legal context. *Cephalalgia* 1998;18:559–64.
- 7 Ferrari R. *The whiplash encyclopedia*. Gaithersburg, Maryland: Aspen, 1999 (in press).
- 8 Ferrari R, Kwan O, Russell AS, *et al.* The best approach to the problem of whiplash? One ticket to Lithuania, please. *Clin Exp Rheumatol* 1999 (in press).

BOOK REVIEWS

Management of Acute and Chronic Pain. Edited by Narinder Rawal. (Pp 230). Published by BMJ Books, London 1998. ISBN 0-7279-1193-7.

This book purports itself to be a comprehensive reference. Certainly the title would suggest so. However, it is clear that this is not a comprehensive text, but a book that is an update on particular timely topics in the field of pain medicine. There are sections on pain mechanisms with a chapter on the pharmacology of acute and chronic pain, and other chapters on postoperative pain, obstetric pain, and acute paediatric pain. There are three further chapters specifically on the management of chronic low back pain, cancer pain, and an overview of interventional pain techniques.

Many of the authors are internationally known and this is perhaps the book's strongest point—one does get a state of the art review and to this end I warmly welcome this book as an addition to the bookshelf to update a busy anaesthetist or pain specialist, though the chapters on chronic low back pain and cancer pain will also be of interest to those in other fields.

The chapter on the anatomy and physiology of pain is excellent in that it has clear explanations and a number of very helpful diagrams. Unfortunately it fails to mention increasing understanding of the role of GABA in mediating analgesia within the spinal cord and furthermore does not mention some of the other neuroplastic changes which are well known to occur in chronic pain states such as central sprouting and phenotypic switching.

The chapter on pharmacology of acute and chronic pain again is well written, but unfortunately a lot of time is spent on non-steroidal drugs. There is a review of the adjuvant drugs such as antidepressants and anticonvulsants that are used in chronic pain, however one is left at the end with a sense of knowing about the drugs but not quite when to use them. There is no mention of the increasing use of gabapentin nor of other drugs that are sometimes used in chronic pain states such as clonidine and other sympatholytic agents or calcium channel blockers.

The chapter on acute postoperative pain management is well written and informative as are the chapters on obstetric and paediatric pain. The chapter on chronic low back pain by Rauck is one of the best I have seen for some time. It is a comprehensive review of both acute and chronic low back pain. It is excellent as it also mentions treatments that are often performed outside the medical specialist arena. I was pleased to see in it the mention of some of the newly evolving techniques such as facet denervations, spinal cord stimulation, and disc denervation. It was a pity that the randomised control trials which have shown facet denervation to be an outstandingly useful technique in chronic low back pain were not mentioned. It was also a pity that the reference to the disc denervation procedure was to another text book rather than any original papers.

The chapter on cancer pain management has been written by internationally known authors and is an excellent summary of the subject. In the section on interventional pain techniques the emphasis was on spinal cord stimulation, radiofrequency, and cryoneurolysis. Again this chapter has been written by an internationally well known author who concentrated on general overview of the techniques rather than a how to do it approach, which I think one would have to go to a bigger text for. In summary I think that this volume would make an excellent addition to the bookshelf of those involved in the treatment and management of pain.

RAJESH MUNGLANI

Neuropathology of Dementing Disorders. Edited by WILLIAM R MARKESBERY. (Pp 405, £125.00). Published by Edward Arnold, London, 1998. ISBN 0-340-59037-8.

This is a really excellent book which is both comprehensive and amazingly up to date, with the inclusion of many references from as late as 1997.

As a clinical neurologist and neuropsychologist with a longstanding interest in the dementias, I found it extremely valuable. The editor has done a very good job in posing a coherence, format, and style, which is often lacking from multicollaborator textbooks.

The title of the book is perhaps a little misleading in that the book includes, as well as traditional neuropathology, a very comprehensive overview of the molecular biology and genetics of the dementias. As would be expected, a considerable proportion of the book is dedicated to Alzheimer's disease with chapters on both the clinical features, genetics, and the neuropathology. The frontotemporal dementias are also well covered and the book includes a chapter on the recent developments related to chromosome 17 linked dementias. There are also sections on progressive supranuclear palsy, Huntington's disease, corticobasal degeneration, dementia with lewy bodies, and prion diseases and vascular dementia.

The editor has managed to persuade many of the world's experts to contribute. For instance, the chapter on prion diseases is by D'Almond and the recent Nobel laureate Prusiner, and the frontotemporal dementias are reviewed by Brun and Gustafson. Genetics of Alzheimer's disease are dealt with by St George-Hyslop and the neuropathology of Alzheimer's disease by Price and coworkers.

The standard of illustrations is excellent and the style generally very readable. I shall certainly find it extremely useful as a work of reference and for teaching purposes. The editor is to be complimented on producing such a delightful work.

JOHN HODGES

Instrumented Spinal Surgery. Principles and Technique. Edited by JÜRGEN HARMS and GIUSEPPE TABASSO. (Pp 198, DM248.00). Published by Georg Thieme Verlag, Stuttgart 1999. ISBN 3-13-110761-8.

I very much enjoyed reviewing this textbook of instrumented spinal surgery written by Giuseppe Tabasso under the auspices of Jürgen Harms. Dr Harms is well known to all spinal surgeons and has made a very important contribution to the development of spinal surgery over the past 20 years, based on strong personal convictions. Many surgeons who manage spinal disorders would not choose to implement all of Professor Harms' solutions but all who have a serious interest in the surgical treatment of the spine admire and are grateful for his contribution. Within this book spinal surgeons will find a rational and practical approach which will allow them to treat a wide range of spinal disorders according to well thought out principles.

The opening chapter describes spinal biomechanics under normal and pathological circumstances mainly by using easily understood drawings and diagrams. Some of these drawings reminded me of images that I have recently seen on an interactive CD ROM that I bought for my 4 year old son. This is not a criticism and I fully support any attempt to simplify the science of biomechanics which is often cloaked in seemingly contradictory jargon. Most spinal surgeons will be able to assimilate the two basic principles which underpin much of instrumented spinal surgery—namely, that the anterior column resists load compression forces and that the

posterior column acts as a tension band which when disrupted should be reconstituted in compression. The remaining chapters cover fracture management, late kyphosis, metastatic tumours, spondylolisthesis, degenerative spinal disease, and infection. Each chapter sets out the principles of management which are illustrated schematically. There then follow case studies illustrated by radiological images including CT and MRI. These have reproduced well and surgeons will admire the technical precision and excellent anatomical reductions illustrated by these clinical cases. It is, however, a source of constant annoyance to spinal surgeons that perfect postoperative films do not always correlate with good clinical results and this discrepancy remains a source of fascination and mystery.

It is in the degenerative spine that this discrepancy between radiological and clinical findings is most apparent and it is partly for this reason that the management of these conditions is often controversial. It is difficult to disagree with much of the logic presented by the authors in planning their interventions but there is a danger that inexperienced surgeons may be misled into adopting complex solutions when often more simple operations will suffice. The authors' description of their approach to failed back surgery syndrome illustrates this problem and the inadequacies of attempting to treat a complex clinical problem by focusing on one aspect of it.

This book will be a useful addition to the shelves of spinal surgery textbooks and many orthopaedic and neurosurgical departmental libraries will wish to buy a copy.

RODNEY LAING

Surgical Disorders of the Peripheral Nerves. Edited by R BIRCH, G BONNEY, and C B WYNN PARRY. (Pp 539, £95.00). Published by Harcourt Brace and Co Ltd. London 1998. ISBN 0 443 04443 0.

I wondered, when I received this book, how I

could possibly say anything adverse about a book written by three such world renowned experts. I have heard them all lecture often and have seen them all at work. They have a vast knowledge and experience of treating disorders of peripheral nerves. In clinic and the operating theatre, they have shown myself and many trainees a clarity in their planning of management of complex problems that humbles one's own thoughts. That clarity has continued in this text book of over 500 pages. The field of peripheral nerve surgery is covered comprehensively, commencing with descriptions of anatomy, physiology, and pathological reaction to injury. This is followed in subsequent chapters with descriptions of approaches to virtually all the main peripheral nerves, and the operative management of brachial plexus injury and outcomes is covered in three detailed chapters. These are followed by chapters on nerve entrapment, neuropathy, iatrogenic injury, and neoplasm within the peripheral nerve. The final section covers electrodiagnosis, pain, nerve recovery, reconstruction techniques, and rehabilitation.

The text is well written, easy to read, and supplemented by some excellent line drawings similar to those used in Lundborg's text. There are detailed plates showing histology and various imaging techniques. Each chapter is comprehensive, containing important historical aspects as well as up to date techniques, and there is an extensive reference section. I would recommend that trainees of all specialties dealing with peripheral nerve injuries should read much of this text and it would be extremely useful as a regular reference. It would also make an important and necessary addition to most medical libraries. All clinicians would be well advised to read the chapters on iatrogenic injuries, not only for the extensive causes of such injuries encompassing all medical and surgical departments, but also for the précis of the changes occurring in medical negligence claims. This text represents good value for money.

IAN WHITWORTH