

CASE REPORTS

polyposis and Gardner syndrome.⁷ The general age range is 6 months to 12 years.

The hyperplasia is characterized radiologically by small, relatively uniform, umbilicated polypoid lesions, involving all or part of the large intestine. Unique for lymphoid hyperplasia is the presence of a small amount of barium in the center of the polyps; that is, an umbilication at the apex of the lymphoid nodule.¹ This umbilication has *not* been observed in multiple polyposis or juvenile polyps of the large intestine.¹

Histologically, the submucosal nodules are composed of lymphoid follicles within the normal mucosal pattern. The follicles consist of mature lymphocytes and reticulum cells with or without germinal centers.⁸

The symptomatology in this condition has included vague abdominal pain, sporadic or recurrent (40 to 80 percent), rectal bleeding (0 to 70 percent), constipation or diarrhea (10 to 40 percent).^{1,3,9} The rectal bleeding has been microscopic as well as macroscopic in nature and may be persistent. Anemia is usually not present. There are no specific laboratory studies.

Because of the earlier confusion with multiple polyposis of the colon, treatment has included radiation therapy or colectomy, as well as prolonged corticosteroid administration.¹ When lymphoid hyperplasia has been diagnosed, no specific treatment is indicated since a spontaneous regression usually occurs within months.^{1,3} If the rectal bleeding persists or if severe abdominal pain occurs in this condition, treatment with corticosteroids (prednisone) can be instituted for two to four weeks.

REFERENCES

1. Franken EA Jr: Lymphoid hyperplasia of the colon. *Radiology* 94:329-334, 1970
2. Capitanio MA, Kirkpatrick JA: Lymphoid hyperplasia of the colon in children. *Radiology* 94:323-327, 1970
3. Louw JH: Polypoid lesions of the large bowel in children with particular reference to benign lymphoid polyposis. *J Pediatr Surg* 3:195-209, 1968
4. Ferran JL, Betoulieres P, Bonnet H, et al: L'hyperplasie lymphoïde du colon—Présentation de deux observations. *Arch Franc Pediat* 32:405-415, 1975
5. Gryboski JD, Self TW, Clemett A, et al: Selective immunoglobulin A deficiency and intestinal nodular lymphoid hyperplasia: Correction of diarrhea with antibiotics and plasma. *Pediatrics* 42:833-837, 1968
6. Hermans PE: Nodular lymphoid hyperplasia of the small intestine and hypogammaglobulinemia: Theoretical and practical considerations. *Fed Proc* 26:1606-1611, 1967
7. Abramson DJ: Multiple polyposis in children. *Surgery* 61:288-294, 1967
8. Gruenwald P: Abnormal accumulation of lymph follicles in the digestive tract. *Am J Med Sci* 208:823-829, 1942
9. Roy CC, Silverman A, Cozzetto FJ: *Pediatric Clinical Gastroenterology*. Saint Louis, The C V Mosby Co, 1975, pp. 381-383
10. Collins JO, Falk M, Guibone R: Benign lymphoid polyposis of the colon: A case report. *Pediatrics* 38:897-899, 1966

Refer to: Kaplan AM, Itabashi HH, Yoshimori R, et al: Cerebral abscesses complicating neonatal *Citrobacter freundii* meningitis. *West J Med* 127:418-422, Nov 1977

Cerebral Abscesses Complicating Neonatal *Citrobacter freundii* Meningitis

ALLEN M. KAPLAN, MD
Phoenix

HIDEO H. ITABASHI, MD
ROBERT YOSHIMORI, MD
MARVIN L. WEIL, MD
Torrance, California

THE CITROBACTER GENUS of bacteria, although once regarded as nonpathogenic, has been responsible for many well-documented pathologic conditions, especially in compromised hosts. These include urinary tract, pulmonary and bone infections;¹ gastroenteritis;² gangrenous ulcer with septicemia,³ perinephric abscess⁴ and meningitis.⁵⁻¹⁰ Species of *Citrobacter* are still a rare cause of meningitis, but several reports have appeared in recent years implicating this group of organisms as the cause of neonatal meningitis with high morbidity and mortality. Development of a cerebral abscess complicating meningitis due to *Citrobacter freundii* has been reported before but without specific bacterial documentation. In this report, we provide bacteriologic and pathologic confirmation of this uncommon but devastating complication.

Report of a Case

A white infant girl was transferred to Harbor General Hospital at the age of six weeks for evaluation and treatment of intractable *Citrobacter freundii* meningitis.

The infant was born to a 24-year-old primipara following a normal term pregnancy and delivery. Birth weight was 3.1 kg (6.8 pounds). The

From the Departments of Pediatric Neurology and Pathology, Harbor General Hospital, Torrance, California.

Submitted, revised, January 21, 1977.

Reprint requests to: Allen M. Kaplan, MD, Department of Pediatrics, Good Samaritan Hospital, 1033 E. McDowell Road, Phoenix, AZ 85006.

CASE REPORTS

infant went home on the third day, where she ate poorly and was lethargic; her crying was reported to be weak. On the fifth day, fever and a bulging fontanelle were noted. That evening right-sided clonic seizures occurred and the infant was admitted to the referring hospital.

On admission, temperature was 99.6°F (37.6°C), respirations 40 per minute, and a pulse rate of 140 beats per minute. Head circumference was 33.5 cm, and the fontanelle was bulging. There were right-sided clonic seizures with ocular deviation to the right. The neck was supple. Muscle tone was generally increased, but no paralysis was noted. Grasp and Moro reflexes were good.

Initial laboratory findings were as follows: Hemoglobin value was 14.2 grams per 100 ml and leukocyte count was 20,700 per cu mm with 59 percent polymorphonuclear leukocytes (PMN), 16 percent lymphocytes, 20 percent monocytes, 4 percent myelocytes and 1 percent eosinophils. Lumbar puncture showed grossly turbid cerebrospinal fluid (CSF). CSF cell count was 17 red cells per cu mm and 1,490 leukocytes per cu mm of which 88 percent were PMN. CSF glucose was 40 mg per 100 ml and total protein was 838 mg per 100 ml. No organisms were seen on stained smear.

The infant was immediately started on a regimen of ampicillin, 200 mg per kg of body weight per day given intravenously, and kanamycin, 15 mg per kg per day given intramuscularly, which led to some clinical improvement but without decrease in the CSF cell count. *Citrobacter freundii* was cultured from the CSF and was found to be resistant to ampicillin. Therapy was then started with cephalothin, 100 mg per kg of body weight per day given intravenously, again without decrease in the CSF cell count. Over the following three weeks the patient received gentamicin given intravenously and intrathecally, chloramphenicol given intravenously, and a second course of ampicillin, all of which failed to clear the CSF of inflammatory cells.

On transfer to Harbor General Hospital, the infant was irritable and had opisthotonos. The pulse rate was 164 beats per minute, respirations 60 per minute and temperature 102.2°F (39°C). Head circumference was 37.5 cm. The fontanelle was full, and there was nuchal rigidity. Liver was palpable 3 to 4 cm below the right costal margin, but the remainder of the general examination findings were within normal limits. Cranial nerves

were intact. There was generalized increase in tone and hyperreflexia. Right-sided decorticate posturing was observed, but a Moro response was symmetrical. Head control, sucking and grasp reflexes were poor.

A lumbar puncture was traumatic, but the CSF glucose value was 24 mg per 100 ml and total protein 266 mg per 100 ml. No organisms were seen on smear, and cultures showed no growth. Serum immunoglobulin levels were as follows: IgA, 32 mg per dl (normal, 4 to 36 mg per 100 ml); IgG, 275 mg per dl (normal 200 to 950 mg per 100 ml); IgM, 125 mg per dl (normal, 20 to 80 mg per 100 ml), and IgD, 0 (normal, 0 to 6 mg per 100 ml). Chest and skull x-rays were normal. An electroencephalogram showed diffuse slowing with epileptogenic foci in the left parietal, left temporal and right parietal regions. A brain scan with Technetium 99m (^{99m}Tc) pertechnetate showed a large "cold" area within an area of increased uptake in the left posterior parietal region consistent with an abscess. Two other smaller areas in the left temporal and right parietal regions were also considered suspicious. Subdural taps were dry. Cerebral angiography showed findings consistent with hydrocephalus but without definite mass effect.

The infant was continued on chloramphenicol therapy, 100 mg per kg of body weight per day given intravenously. Following angiography, frequent seizures were noted which responded poorly to large doses of anticonvulsant medications. In view of the hydrocephalus, an external ventricular shunt with a low pressure Holter valve was placed, but the infant's condition continued to deteriorate. She died at the age of 7½ weeks.

Bacterial Isolation

Three CSF specimens and a ventricular fluid specimen were submitted for culture. *Citrobacter freundii* was recovered from all specimens using sheep blood and chocolate agar plates for primary isolation. The Gram-negative organism was identified using the differential media, R/B, of General Diagnostics, Inc. Negative reactions recorded were phenylalanine deaminase, indole, lysine decarboxylase, ornithine decarboxylase and raffinose. Positive reactions were hydrogen sulfide production, gas from glucose fermentation, motility, citrate utilization, lactose, rhamnose, sorbitol and arabinose fermentation.

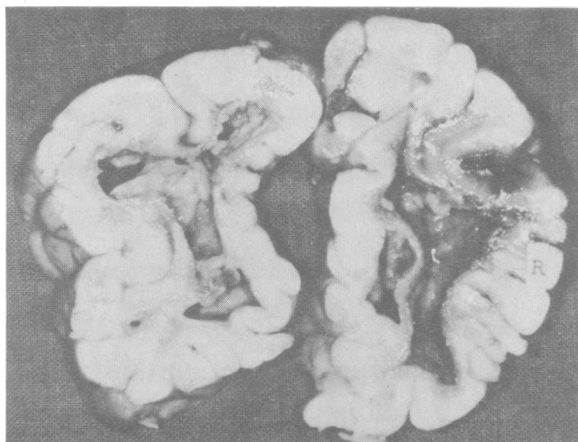

Figure 1.—Coronal section through the posterior parietal lobes showing bilateral abscesses.

Autopsy Findings

General autopsy findings included focal, healed pneumonitis; mild, focal, chronic pancreatitis; acute and chronic passive congestion of the liver, spleen, and adrenal glands; mild, focal, adrenal cortical nodular hyperplasia, and stress ulcers of the stomach.

The brain weighed 470 grams and showed moderate flattening of the gyral surfaces and focal areas of softening of the parietal lobe convexities on both sides. Approximately 25 ml of greenish, purulent material escaped from a cortical defect created through an area of softening in the left parietal lobe. Leptomeninges were cloudy over the convexities and thickened and opaque over the ventral aspect of the brain stem. Sections showed the presence of three separate large abscesses filled with yellowish, purulent exudate—one occupying the frontal white matter, antero-lateral to the anterior horn of the left lateral ventricle; a second largely replacing the white matter of the left parieto-occipital lobe with ventromedial displacement of the posterior horn of the lateral ventricle, and a third abscess occupying a similar position as the second but on the right side (Figure 1). Traces of purulent exudate were found throughout the lateral and third ventricles, and the fourth ventricle was nearly filled. The aqueduct of Sylvius was grossly occluded at its midpoint.

Studied microscopically, the abscesses were shown to be chronic with a content of necrotic debris and persistent acute inflammatory cells and a wall of a relatively wide zone of granulation tissue with prominent neovascularization sur-

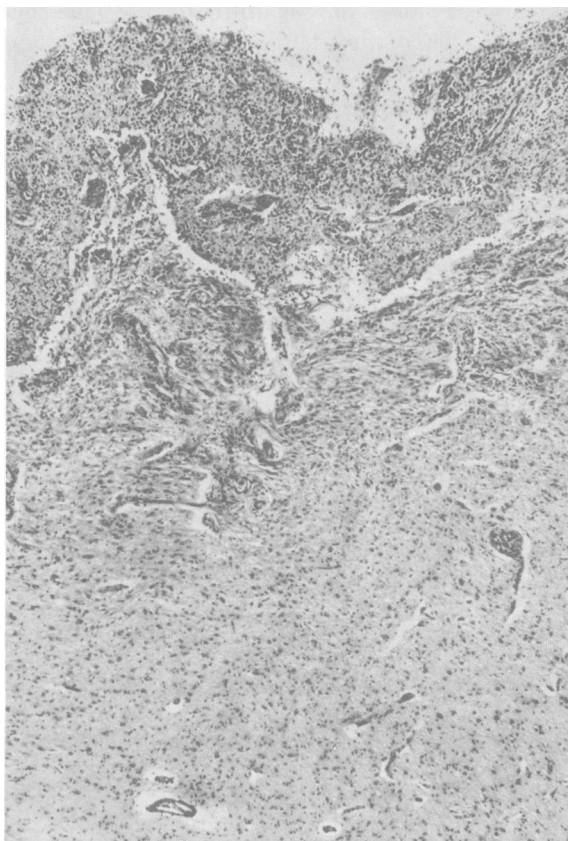

Figure 2.—Photomicrographs of abscess wall consisting of layers of inflammatory cells, zone of granulation tissue, and a wide zone of astrogliosis extending into surrounding white matter. (H and E $\times 42$)

rounded by an atypically wide zone of astrogliosis (Figure 2). In the latter zone, the astrocytes were rather numerous and hypertrophied. In other areas, the cerebral white matter showed diffuse astrogliosis, especially where white matter faced the ventricles. Rare, small foci of noninflammatory necrosis were noted, some with calcification. Leptomeninges were mildly fibrotic and the spaces contained sparse inflammatory cells. The ependyma of the lateral ventricles was greatly attenuated in areas, and the ventricles contained cellular debris and polymorphonuclear leukocytes. The cerebral cortex was intact for the most part except where the abscess approached the surface.

Comment

The classification of *Bacterium freundii* has been controversial since it was first isolated in 1928.¹¹ The organism has been reclassified variously as *Citrobacter freundii*, *Escherichia freundii*, *Colobactrum freundii* and *Paracolobactrum freundii*.¹² The accepted name today is *Citrobacter*

CASE REPORTS

freundii, but biochemically closely related microorganisms such as *Escherichia intermedium* and the Bethesda-Ballerup group have been assimilated into this genus. The genus is therefore heterogeneous, and at least two species exist by current classifications: *C. freundii* and *C. diversus*.¹³ *C. diversus* is considered to be heterogenous by some investigators and has been divided into *C. koseri* and a new genus, *Padlewski* or *Levinea*. The eighth edition of *Bergey's Manual of Determinative Bacteriology* speciates *Citrobacter* into *C. freundii* and two biotypes (a and b), or *C. intermedium* which is synonymous with *Padlewski* or *Levinea* and *C. koseri*, respectively.¹¹

A review of 13 cases of *Citrobacter* meningitis from the literature (Table 1) shows the following: 6 of 9 cases were males; 10 of 13 infants were either premature or of low birth weight; 10

of 13 had symptoms before 14 days of age, and, in general, the prognosis conformed to the universally poor statistics for neonatal meningitis with mortality approaching 50 percent and neurologic residua in 40 percent. Cerebral abscesses were reported to have occurred in at least two of the cases but are incomplete in details.

The diagnosis of this disease, as in all neonatal meningitides, was difficult. There is no characteristic clinical constellation of signs and only a high index of suspicion in a premature infant with vague symptoms may establish an early diagnosis. Radioisotope brain scan, as shown in this report, is a valuable tool and may be more sensitive than angiography in confirming the diagnosis of cerebral abscess.¹⁴ The treatment of choice is a combination of prolonged parenteral antibiotic treat-

TABLE 1.—Review of Cases of *Citrobacter* Meningitis

Author(s)	Age (Days)	Sex	Gestation/Weight (Week) (Grams)	Organism	Course	Postmortem Findings
Harris and Cone ⁵ 1960	49	♀	Term/—	<i>E. freundii</i> *	Seizures, hydrocephalus, psychomotor retardation, and rigidity	..
	2	♂	36/2,250	<i>E. freundii</i> *	Died	Acute leptomeningitis with abscess of the right cerebrum
Shortland-Webb ⁶ 1968	35	♂	32/1,800	<i>C. freundii</i>	Died	Purulent exudate covered the cerebellum and both cerebral hemispheres
Cavalieri and Piacentini ⁷ 1968 . .	4	♂	Term/3,500	<i>C. freundii</i>	Aqueductal stenosis with hydrocephalus	..
Gwynn and George ⁸ 1973	4	♂	33/2,000	<i>C. koseri</i>	Died	Widespread necrosis of right hemisphere with meningeal congestion and base exudate
	6	♀	Twin pregnancy	<i>C. koseri</i>	Superficial brain abscess, subdural empyema, hydrocephalus, and porencephalic cysts	..
	13	♂	Term/1,720	<i>C. koseri</i>	No sequelae	..
	9	♂	32/1,820	<i>C. koseri</i>	Hydrocephalus with extraventricular cystic cavities and subdural empyema	..
Gross et al ⁹ 1973	<7	?	Premature	<i>C. koseri</i>	Died	No postmortem examination done
	<7	?	Premature	<i>C. koseri</i>	Died	No postmortem examination done
	<7	?	Premature	<i>C. koseri</i>	No sequelae	..
Tamborlane and Soto ¹⁰ 1975 . . .	7	?	37/—	<i>C. koseri</i>	No data	..
	42	♀	38/2,532	<i>C. diversus</i>	Aqueductal stenosis with hydrocephalus	..
Present case	6	♀	Term/3,100	<i>C. freundii</i>	Died	See text for post-mortem findings

**Escherichia freundii*—former classification of *Citrobacter freundii*

CASE REPORTS

ment and early surgical management of neurologic complications.

The patient of this report was somewhat unusual in that she was born following a term pregnancy, birth weight and delivery were normal, and there were no predisposing obstetrical complications. There was no evidence of underlying cardiac or other disease, and the infant was immunologically intact. We conclude, as others have, that not all infections due to the *Citrobacter* group of organisms represent opportunistic infections in a host with compromised resistance, but rather that the *Citrobacter* group should be regarded as important pathogenetic organisms.

Summary

Bacterial meningitis developed in an infant during the neonatal period. Failure to respond to aggressive antibiotic therapy was shown at post-mortem examination to be due to multiple brain abscesses. The causative organism was proved to be *Citrobacter freundii*.

REFERENCES

1. Fields BN, Ywaydah MM, Kunz LJ, et al: The so-called "paracolon" bacteria: A bacteriologic and clinical reappraisal. *Am J Med* 42:89-106, Jan 1967
2. Barnes LA, Cherry WB: A group of paracolon organisms having apparent pathogenicity. *Am J Public Health* 36:481-483, May 1946
3. Grant MD, Horowitz HI, Lorian V: Gangrenous ulcer and septicemia due to *Citrobacter*. *N Engl J Med* 280:1286-1287, Jun 5, 1969
4. Williams RD, Simmons RL: *Citrobacter* perinephric abscess presenting as pneumoscrotum in transplant recipient. *Urology* 3:478-480, Apr 1974
5. Harris D, Cone TE: *Escherichia freundii* meningitis—Report of two cases. *J Pediatr* 56:774-777, Jun 1960
6. Shortland-Webb WR: *Proteus* and coliform meningoencephalitis in neonates. *J Clin Pathol* 21:422-431, Jul 1968
7. Cavalieri S, Piacentini I: Sopra un caso di meningite purulenta neonatale da *Citrobacter*. *Fracastoro* 61:37-46, Jan-Feb 1968
8. Gwynn CM, George RH: Neonatal *Citrobacter* meningitis. *Arch Dis Child* 48:455-458, Jun 1973
9. Gross RJ, Rowe B, Easton JA: Neonatal meningitis caused by *Citrobacter koseri*. *J Clin Pathol* 26:138-139, Feb 1973
10. Tamborlane WV Jr, Soto EV: *Citrobacter diversus* meningitis: A case report. *Pediatrics* 55:739-741, May 1975
11. Buchanan RE, Gibbons NE (Eds): *Bergey's Manual of Determinative Bacteriology*, 8th Ed. Baltimore, Williams & Wilkins Co, 1974
12. Edwards PR, Ewing WH: Identification of *Enterobacteriaceae*. Minneapolis, Burgess Publishing Co, 1972
13. Ewing WH, Davis BR: Biochemical characterization of *Citrobacter diversus* (Burkey) Werkman and Gillen and designation of the neotype strain. *Int J Syst Bacteriol* 22:12-18, 1972
14. Jordan CE, James AE, Hodges FJ: Comparison of the cerebral angiogram and the brain radionuclide image in brain abscess. *Radiology* 104:327-331, Aug 1972

Luring the Husband to Participate in Marital Counseling

If a marriage is troubled enough to involve both husband and wife in counseling, then you must lure him in. It's usually the husband who does not want to come in. And if she says, "Well, I know darned well he won't come in," then the trick, which works for almost all cases, is for you to intercede in the following fashion. . . . Call him up and say something like, "I saw your wife yesterday in the office. I think she's got some problems I should talk to you about." . . . And things like, "Well, I'll tell you. I know your wife and she hasn't been quite her smiling happy self lately and I know you'd like to change that. And I think you can help her out. So come in at such-and-such a time and we'll talk it over."

—BEVERLEY T. MEAD, MD, Omaha

Extracted from *Audio-Digest Obstetrics and Gynecology*, Vol. 23, No. 6, in the Audio-Digest Foundation's subscription series of tape-recorded programs. For subscription information: 1577 East Chevy Chase Drive, Glendale, CA 91206.