

Case report

Lymphogranuloma venereum: biopsy, serology, and molecular biology

D J Kellock, R Barlow, S K Suvarna, S Green, A Eley, K E Rogstad

A 21 year old woman presented with painful groin lymphadenopathy and malaise. Lymph node biopsy, to exclude atypical infection and malignancy, suggested the diagnosis of lymphogranuloma venereum. This diagnosis was confirmed by serology and polymerase chain reaction, with the patient subsequently admitting to a casual sexual contact within the United Kingdom. Alternative methods of investigation of this disease are discussed.

(*Genitourin Med* 1997;73:399-401)

Keywords: lymphogranuloma venereum; histology; polymerase chain reaction

Introduction

Lymphogranuloma venereum (LGV) is a sexually transmitted disease endemic in East and West Africa, India, South East Asia, and South America. It is uncommon in the United Kingdom, with a combined total of only 91 reports of chancroid, granuloma inguinale, or LGV from genitourinary medicine (GUM) clinics in 1995.¹ These cases usually occur following sexual contact abroad, with indigenous transmission being rare. We report a case of LGV, supported by histology, serology, and polymerase chain reaction (PCR) technology, following sexual intercourse within the United Kingdom.

Case report

A 21 year old white heterosexual woman presented with a 3 day history of lower abdominal discomfort, a painful right groin mass, frequency of micturition, and a 4 week history of general malaise, anorexia, and weight loss. Her past medical history consisted of a non-toxic goitre and a cholecystectomy. She was unemployed, and had no pets. She denied recreational drug use, and was not on any medication. She was known to be allergic to penicillin.

On examination she was pale, afebrile, and distressed with pain. There was a small smooth goitre. The cardiovascular and respiratory systems were unremarkable. Examination of the abdomen revealed a cholecystectomy scar, but no guarding or organomegaly. A 2 cm lymph node was identified in the right groin. A number of smaller non-tender nodes were present in the left groin, and there was a single palpable node in the left axilla. There was no other lymphadenopathy.

Full blood count, serum biochemistry, liver, and thyroid function tests on admission were all normal. The Monospot test for infectious mononucleosis was negative. Her plain abdominal x ray demonstrated "bowel loaded with faeces", but "no radiological evidence of bowel obstruction or perforation".

The following day, the patient described a 2 month history of offensive vaginal discharge

and offensive menstrual loss. Her last unprotected vaginal intercourse had been 4 weeks earlier with her regular partner of 6 weeks. Speculum examination showed a small cervical ectropion with closed external os, and no obvious infection. Bimanual examination was normal. It was felt the symptoms were not of gynaecological origin, but that infection (including HIV) should be excluded. Urinary β HCG was negative. Swabs for *Chlamydia trachomatis*, *Neisseria gonorrhoeae*, and *Trichomonas vaginalis* were negative, although β haemolytic group B streptococci and *Candida albicans* were isolated. The patient was seen by a counsellor who deemed the patient to be of "low risk" for HIV, and was consequently not tested.

In order to exclude atypical infection and neoplasia, the right groin was explored with an excisional lymph node biopsy. Two days post-operatively, the patient developed a wound haematoma requiring drainage. There was no demonstrable growth. Three days postoperatively, a urine sample taken at the time of the biopsy grew *Escherichia coli* which was sensitive to trimethoprim. In view of the histology report, the patient was transferred to the care of the Communicable Diseases Directorate.

The groin biopsy had demonstrated a reactive lymph node with marked paracortical and follicular hyperplasia, and many monocytoïd B cells in the subcapsular sinus. Scattered geographic microabscesses containing polymorph neutrophils and polymorph debris were seen through the nodal parenchyma with a surrounding rim of histiocytes (fig 1). Stains for infective agents (Gram/PAS/Giemsa) failed to identify an infective agent. Extranodal inflammation with fibrosis was also present. The differential diagnosis included LGV, yersinia infection, cat scratch disease, and systemic lupus erythematosus, although LGV was favoured given the site and clinical details.

On further questioning by a genitourinary physician, the patient admitted to having had three sexual partners within the past 12 months. The most recent of these was her current partner as above. Before this relationship, she had engaged in unprotected vaginal inter-

Directorate of Communicable Diseases, Royal Hallamshire Hospital, Sheffield

D J Kellock
S Green
K E Rogstad

Department of Medical Microbiology, University of Sheffield Medical School, Sheffield

R Barlow
A Eley

Department of Histopathology, Northern General Hospital, Sheffield
S K Suvarna

Correspondence to: Dr D J Kellock, Department of Genito-urinary Medicine, Royal Hallamshire Hospital, Glossop Road, Sheffield S10 2JF.

Accepted for publication 14 March 1997

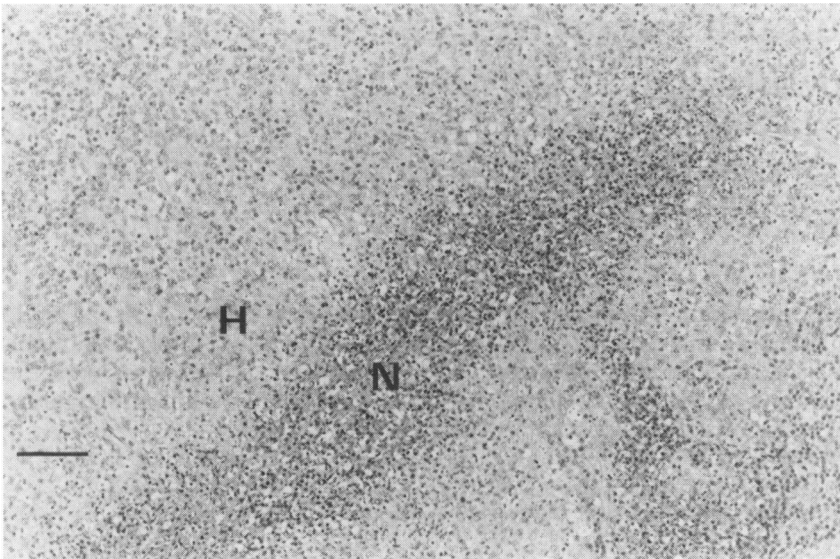

Figure 1 Section of the lymph node showing an irregular zone of necrobiosis (N) containing polymorph neutrophils and polymorph nuclear debris surrounded by a rim of histiocytes (H). (Haematoxylin and eosin, scale marker 100 µm).

course while drunk with a married white man she had met in a nightclub.

During this encounter, the contact admitted to recently returning from a holiday in Las Vegas, United States. The third contact had been her regular partner of 2½ years, before the past 3 months. The patient had only ever travelled to Greece, and denied previous foreign sexual partners.

Following her liaison with the casual contact, the patient had attended the GUM clinic with a history of itch in the pubic area and an offensive smelling vaginal discharge. Clinical examination at that time confirmed pediculosis pubis, and microscopy of the discharge suggested bacterial vaginosis. The patient was treated with a single oral dose of metronidazole 2 g, and malathion 1% topically for 24 hours. All other tests were normal. A follow up appointment was arranged, but the patient defaulted.

On examination there was swelling and bruising around the biopsy scar. A small punched out, non-tender ulcer was noted at the 7–8 o'clock position in the vaginal introitus. She also had a profuse yellow vaginal discharge.

Cultures for *N gonorrhoeae*, *C trachomatis*, *Haemophilus ducreyi*, and herpes simplex virus were all negative. Dark ground illumination (DGI) for *Treponema pallidum*, and antigen detection for *C trachomatis* were also negative. Swabs of the ulcer were taken for PCR testing, and blood was obtained for serology. PCR was also performed on the formalin fixed paraffin embedded original lymph node specimen.

Further investigations revealed Epstein-

Barr virus reactivation (IgM seroconversion in the presence of existing IgG), elevated liver transaminases, and elevated antinuclear antibody/smooth muscle antibody titres suggestive of a possible underlying connective tissue disorder. Blood counts and serum biochemistry remained normal throughout the clinical course, and serology for syphilis, HIV, hepatitis A, B, and C, *Toxoplasma*, cytomegalovirus, and *Yersinia* were all negative. Chest x ray and abdominal/pelvic ultrasound scans were unremarkable. A 4 cm diameter cystic mass was noted in the right groin, although aspiration was unsuccessful.

Given the clinical signs, the abnormal liver function tests, and the histology the presumptive diagnosis was of LGV with Fitz-Hugh-Curtis syndrome. The patient was commenced on minocycline 300 mg immediately, followed by 200 mg twice daily. The health advisers initiated contact tracing.

Over the following 2 weeks, the patient's genital lesions gradually healed, but around the posterior fourchette a crop of viral warts (DGI negative) were noted. These were

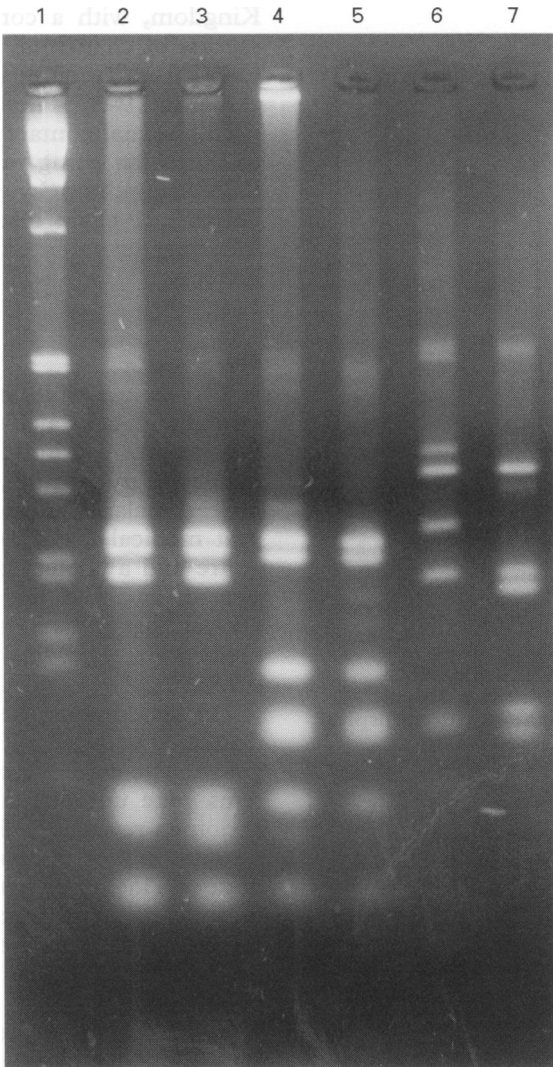

Figure 2 Digestion products from PCR based restriction fragment length polymorphism genotyping of various *C trachomatis* serotypes visualised on a 2% NuSeive gel with ethidium bromide staining. Lane 1, 1 kilobase molecular weight marker; lane 2, serovar L1 (control); lane 3, serovar L1 (index patient); lane 4, serovar E (control); lane 5, serovar E (index patient's friend); lane 6, serovar E (control); lane 7, serovar G (control).

Serial chlamydial serology

| | Day -19 | Day 1 | Day 12 | Day 15 | Day 28 | Day 36 |
|------------------------|---------|-------|--------|--------|--------|--------|
| LGV CFT (Bristol PHLS) | — | < 16 | 12 | — | — | 96 |
| WIF (Bristol PHLS) | — | 96 | 128 | — | — | 512 |
| MIF (Manchester PHLS) | — | — | neg | 32 | 128 | — |
| LGV (Sheffield PHLS) | 10 | — | 20 | — | — | — |

LGV = lymphogranuloma venereum; CFT = complement fixation tests; WIF = whole inclusion immunofluorescence test; MIF = microimmunofluorescence titres.

treated with podophyllin resin 15–40% in compound tincture of benzoin for 3–4 hours twice weekly. At 3 weeks, the patient developed an itchy erythematous rash which was macular on the arms, but papular on the trunk and buttocks. There was mild excoriation to the skin. The mouth was normal. A diagnosis of drug allergy was made, the minocycline was stopped, and the patient commenced on chlorpheniramine 4 mg three times daily. The rash resolved after 3 days.

At this stage, paired sera were forwarded to Bristol Public Health Laboratory Service for chlamydial serology by their whole inclusion immunofluorescence test (table).

The introital ulcer was *C trachomatis* DNA positive by single plasmid PCR,² but the nested major outer membrane protein (MOMP) PCR³ was negative, and could not therefore be typed by this latter method. The lymph node tissue DNA extract was *C trachomatis* DNA positive by single plasmid PCR, and was also positive by nested MOMP PCR. This latter method enabled serovar typing of the *C trachomatis*, and this was demonstrated to be serovar L1 (fig 2).

Discussion

Positive diagnosis of lymphogranuloma venereum is difficult, requiring a combination of good clinical acumen and supportive investigations.

The primary lesion of LGV usually appears 3 to 12 days after exposure to *C trachomatis* serovars L1–3. Classically, this is a transient ulcer or papule, commonly affecting the coronal sulcus, frenulum, or prepuce in men, and the posterior vaginal wall, fourchette, or posterior cervical lip in women. Other presentations during the primary stage may be urethritis, endometritis, or salpingitis.

Serovars L1–3 are lymphotropic, causing thrombolympangitis or perilymphangitis, while other *C trachomatis* serovars are trophic to squamocolumnar epithelium with limited localised lymphoproliferation (for example, induction of mucosal follicle formation). The secondary stage of LGV is thus characterised by inflammation and swelling of the regional lymph nodes. Development of lymphadenopathy may be delayed up to 6 months after exposure. The sites of involvement are usually the inguinal nodes in men (resulting in bubo formation), and the deep pelvic or inguinal nodes in women.

The secondary stage is also associated with systemic spread of *C trachomatis*, occasionally causing pneumonitis, arthritis, hepatitis, and more rarely perihepatitis (Fitz-Hugh-Curtis syndrome). The elevated liver transaminases in our patient were felt to be due to perihepatitis, since rapid improvement followed initiation of therapy.

The tertiary, or anorectogenital, stage is characterised by proctocolitis, perirectal abscesses, fistula formation, and rectal stricture/stenosis.

In the past, the diagnostic gold standard for LGV has been the culture of *C trachomatis* serovar L1–3 node from either the primary lesion or from a lymph aspiration. The specificity of cell culture is excellent, however its sensitivity is only about 50%.⁴

Histology of the lymph nodes in LGV show follicular hyperplasia and geographic abscesses.⁵ These changes are supportive of LGV within the clinical background, but are not pathognomonic. The differential diagnosis includes yersinia infection, systemic lupus erythematosus, cat scratch disease, and tularemia.

Serology provides a useful tool in the diagnosis of LGV. Documented seroconversion, however, is rarely seen since patients usually present after the acute stage. Micro-immunofluorescence (MIF) titres are usually high (> 1/512), but this test has broad cross reaction with other *C trachomatis* serovars.⁴ The whole inclusion immunofluorescence test (WIF) is more specific for LGV strains of *C trachomatis* since it uses the L2 serovar rather than the previously used E serovar. A rise of 1/64 or greater with LGV complement fixation tests (CFT) is seen in 50% of patients. This response, in conjunction with the elevated WIF, is indicative of LGV.

By using PCR primers selected from the nucleotide sequence of the endogenous plasmid of *C trachomatis*, the presence of *C trachomatis* can be specifically differentiated from other species.² The diagnosis in our patient was confirmed by serovar typing the major outer membrane protein gene of *C trachomatis* by PCR and restriction fragment length polymorphism analysis.³

The polymerase chain reaction may provide an accurate laboratory diagnosis of LGV in low prevalence areas, without the need for cell culture. However, it should be remembered that inhibitors of the PCR can be present in human material, including body fluids, and give rise to false negative reactions. Although PCR is rapid and sensitive, it cannot therefore totally replace current conventional laboratory methods, and should be viewed as a useful additional test to complement those that already exist. In conclusion, PCR is an exciting new test which should improve the diagnostic efficiency in cases of lymphogranuloma venereum.

1 Department of Health. New cases at genitourinary medicine clinics in England. Annual Figures 1995, summary information from KC60. London: DoH, 1996.

2 Claas HC, Melchers WJ, de Bruijn IH, de Graaf M, van Dijk WC, Lindeman J, *et al.* Detection of *Chlamydia trachomatis* in clinical specimens by the polymerase chain reaction. *Eur J Clin Microbiol Infect Dis* 1990;9:864–8.

3 Lan J, Walboomers JMM, Roosendaal R, van Doornum GJ, MacLaren DM, Meijer CJ, *et al.* Direct detection and genotyping of *C trachomatis* in cervical scrapes using polymerase chain reaction and restriction fragment length polymorphism analysis. *J Clin Microbiol* 1993;31:1060–5.

4 Van Dyke E, Piot P. Laboratory techniques in the investigation of chancroid, lymphogranuloma venereum and donovanosis. *Genitourin Med* 1992;68:130–3.

5 Stansfeld AG, d'Ardenne AJ. *Lymph node biopsy interpretation*. 2nd edn. Edinburgh: Churchill Livingstone, 1992: 55–115.