

Chronic microsporidian infection of the nasal mucosae, sinuses and conjunctivae in HIV disease

C J N Lacey, A M T Clarke, P Fraser, T Metcalfe, G Bonsor, A Curry

Abstract

A case of chronic infection of the nasal mucosae, sinuses and conjunctivae with a microsporidian parasite in association with HIV infection and immune deficiency is reported. This microsporidian resembles both *Encephalitozoon cuniculi* and the newly described *Encephalitozoon hellem* by electron microscopy. This occurred in an adult male resident in the UK with no history of foreign travel. Although there are previous descriptions of conjunctival infections from the USA, this is the first description of infection of the nasal epithelium. Further studies are underway to classify this protozoan.

Introduction

Microsporidia are obligate, intracellular, spore-forming protozoal parasites. They are widespread in the natural world and have long been recognised as a cause of disease in non-human hosts. However, only six microsporidian infections in patients without HIV infection have been documented.¹ Reports of microsporidian infection in patients with AIDS first appeared in 1985,^{2,3} describing a new genus and species *Enterocytozoon bienusi*, predominantly infecting the small intestine and usually presenting with chronic diarrhoea and weight loss. Studies have suggested that 30% of patients with HIV disease and pathogen negative chronic diarrhoea have *Enterocytozoon bienusi* infection.^{4,5} Recent work utilising duodenal biopsy specimens from HIV infected individuals with and without diarrhoea, and presumptively HIV negative individuals has provided evidence of the pathogenicity of *Enterocytozoon bienusi*, without evidence of a state of commensal carriage.⁶

Encephalitozoon cuniculi usually infects non-human mammals. Infection usually begins in intestinal epithelial cells, and in animals first liver and then other extra-intestinal sites are infected, presumably via blood, lymph, or infected macrophages.⁷ In late infection central nervous system vasculitis and interstitial nephritis predominate. Two non-HIV infected children with *encephalitozoon* infection and CNS involvement have been described.¹ Infection with protozoa morphologically identical to *Encephalitozoon cuniculi* was first described in HIV infection in association with a hepatic lesion,⁸ and then in a case of peritonitis.⁹

Reports of microsporidian ocular infection in patients with AIDS first appeared early in 1990.^{10,11} Ocular infection presents with symptoms of foreign-body sensation, blurred vision or photophobia. Ophthalmological examination discloses conjunctivitis, decreased visual acuity, and a diffuse punctate keratopathy. Corneal or conjunctival scrapings or biopsies stained with Giemsa reveal oval dark-staining spores. Confirmation of the identity of the infecting microsporidia in these cases of hepatitis, peritonitis, and kerato-conjunctivitis has been by demonstrating their morphological similarity to *Encephalitozoon cuniculi* by electron microscopy. However, Didier *et al* recently isolated such microsporidia in cell culture from AIDS patients with kerato-conjunctivitis. Three such isolates were shown to be a new species, *Encephalitozoon hellem*, morphologically similar to *Encephalitozoon cuniculi* by electron microscopy, but distinct by SDS-PAGE analysis.¹²

Case report

A 26 year old married bisexual man was first shown to be HIV antibody positive at routine screening in 1986. In January 1988 he remained well with CD4 $0.40 \times 10^9/l$, HIV p24 Ag +ve, β_2 -microglobulin 4.1 mg/l. He first developed bilateral conjunctivitis in October 1988. Nasal obstruction and discharge became prominent in February 1989. By this stage he was unwell with weight loss and relapsing fevers and investigations showed CD4 $0.19 \times 10^9/l$, HIV p24 Ag < 100 > 500 μ/ml , β_2 -microglobulin 4.6 mg/l. Zidovudine was commenced at 1 g/day with a good initial response. However, he continued to have episodic conjunctivitis, chronic nasal obstruction and discharge, as well as clinical and radiological evidence of sinusitis. This condition failed to respond to multiple courses of antibiotics and nasal decongestants. In June 1990 a diffuse punctate keratopathy was noted in both eyes, ENT examination showed multiple nasal polyps, and CT showed extensive opacities in the maxillary antra, and ethmoid and sphenoid sinuses, as well as minor cerebral atrophy. A full description of the ophthalmological findings and subsequent ocular response to treatment is being published elsewhere.¹³ He was admitted to hospital in October 1990 with *Pneumocystis carinii* pneumonia and treated with intravenous pentamidine. Following recovery a formal nasal polypectomy was performed under general anaesthesia. After formalin fixation nasal polypectomy specimens

Department of
Genitourinary
Medicine

C J N Lacey
P Fraser

Department of
Pathology

A M T Clarke

Department of
Ophthalmology

T Metcalfe

Department of
Radiology

G Bonsor

General Infirmary,
Great George St,
Leeds LS1 9N2, UK

Department of
Pathology, Withington
Hospital, Manchester

A Curry

Address correspondence to:
Dr C Lacey

Accepted for publication
13 February 1992

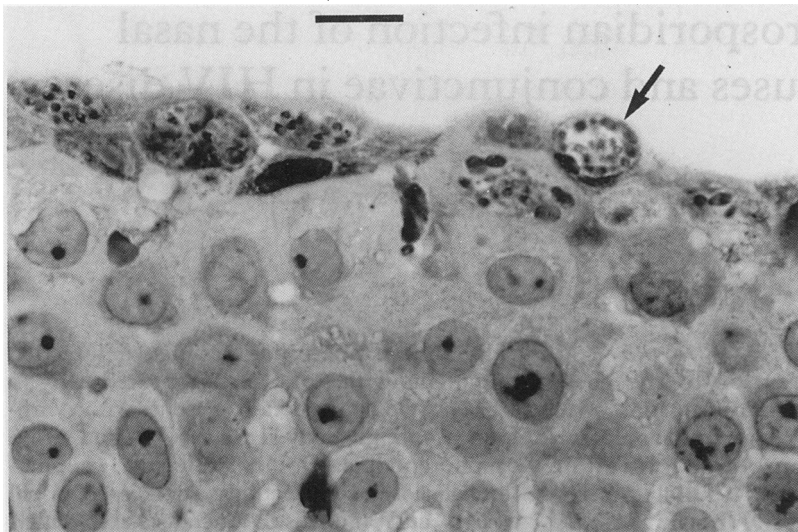

Figure 1 Nasal epithelium showing surface epithelial cells with cytoplasmic vacuoles containing multiple spores (arrowed). Scale bar represents 10 μ m.

were embedded in paraffin wax (Ralwax 1, BDH) and 4 μ m sections were stained with haematoxylin and eosin, PAS and Grocott stains. A specimen was also embedded in methacrylate derived plastic (Immunobed, Park Scientific Ltd, Northampton) and 2 μ m sections were stained by a two-stage May-Grunwald-Giemsa method. These preparations were examined by light microscopy. They revealed a polypoid nasal mucosa with a neutrophil infiltrate within the epithelium and a neutrophil, lymphocyte and plasma cell infiltrate in the adjacent submucosa. Many superficial epithelial cells contained numerous round

to oval organisms within the cytoplasm demonstrated by Giemsa staining (fig 1). These organisms measured approximately 1 μ m in diameter, were gram positive and did not stain with either PAS or Grocott stains. These light microscopic appearances were those of a protozoan infection of the nasal mucosa.

Corneal and nasal specimens were also examined by electron microscopy. This showed a species of encephalitozoon infecting both epithelia. A full description of the ultrastructure is being published separately.¹⁴

In January 1991 the patient developed AIDS dementia complex with spastic paraparesis of the legs and memory loss. Repeat CT and MRI showed dilatation of third and lateral ventricles, generalised involutional change and high signal material filling the nasal airway (fig 2).

By May 1991 nasal obstruction and discharge were again problematic with multiple nasal polyps present on examination. Further polypectomy was therefore performed. In view of the observation of some degree of response of intestinal microsporidiosis to oral albendazole (Blanshard C, personal communication) therapy with this agent was instituted. Albendazole 400 mg bd was given for one month and obliquely oriented coronal CT was performed to demonstrate the nasal airway and sinuses pre- (fig 3) and post- (fig 4) medical therapy. Both scans revealed erosion of the medial walls of the maxillary antra. During the course of treatment the patient's nasal symptoms improved, and there was significant regression of sinus opacification. The patient remained free of nasal symptoms until his death in October 1991 from AIDS dementia complex.

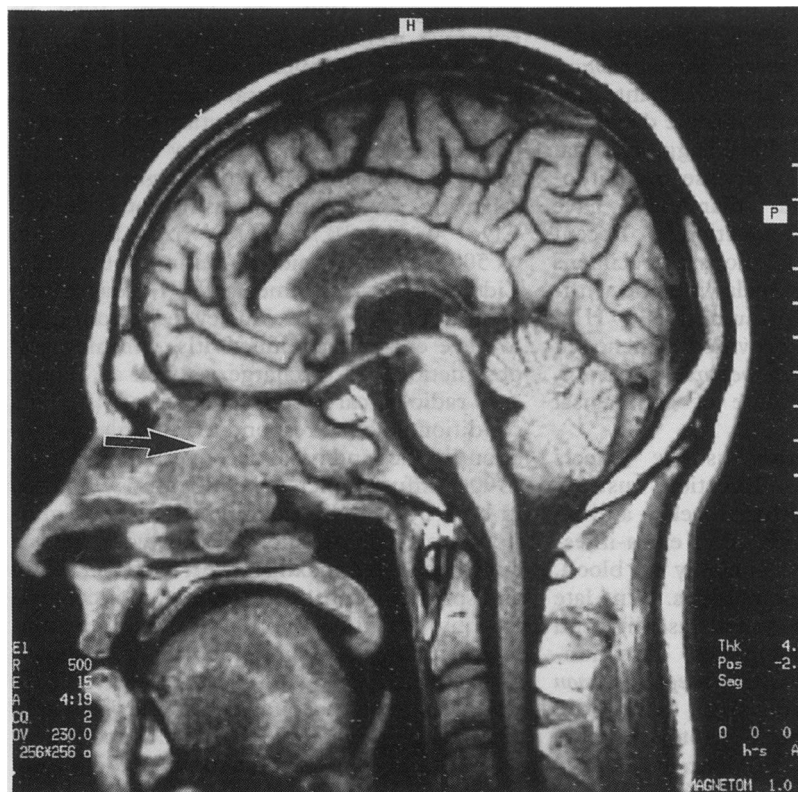

Figure 2 Sagittal magnetic resonance image showing inflammatory mass filling the nasal airway (arrowed) and sphenoid sinus.

Discussion

The recent demonstration that three microsporidial isolates from cases of kerato-conjunctivitis similar to our patient are distinct from, but closely related to *Encephalitozoon cuniculi*, underlies our limited knowledge concerning the epidemiology of microsporidiosis in humans. Bergquist and colleagues, for example, investigated 30 Swedish homosexual men at risk of AIDS in 1984 using a serologic assay for antibodies to *Encephalitozoon cuniculi* and found a 33% antibody prevalence.¹⁵ Didier showed that antibodies against *E hellem* can cross react with *E cuniculi*⁵ while any antibody response against *Enterocytozoon bienusi* has not been defined.

We have therefore described a man with HIV infection and immune deficiency who has an opportunistic infection of the cornea, conjunctiva and nasal mucosae with a microsporidian parasite similar to *Encephalitozoon cuniculi* and *Encephalitozoon hellem*. He has also radiological, computed tomographic and magnetic resonance imaging evidence of opacification of the maxillary antra, ethmoid and sphenoid sinuses unresponsive to conventional antibacterial therapy or nasal polypectomy, presumably caused by infection with the same organism. Late in the course of his microsporidian infection there was clear com-



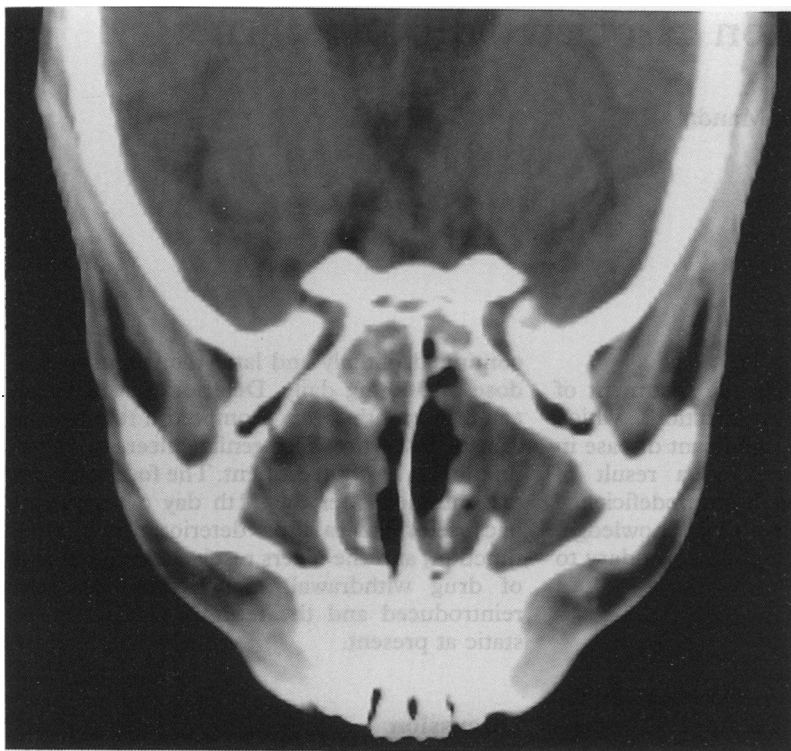

Figure 3 Oblique coronal CT post-second polypectomy pre-albendazole showing opacification of the maxillary antra and ethmoid sinuses.

puted tomographic evidence of bony destruction of the maxillary antra. Administration of albendazole produced symptomatic improvement and radiological regression of sinus infection. The manifestations of his ocular pathology are typical of previously described cases but this is the first case in an HIV infected subject described outside the USA. This subject has frequent contact with cats and dogs in his home environment and has never

travelled outside the UK. We know that *Encephalitozoon cuniculi* can spread horizontally among mammals via contaminated excreta¹⁶ and one could postulate domestic animals as a source of this patient's infection.

This subject's symptoms of ocular and nasal infection were first noted up to 2 years prior to demonstration of his microsporidian infection. This symptom complex developed relatively early in the course of his immune deficiency, in parallel with symptoms of systemic HIV disease at a time when his CD4 count was of the order of $0.200 \times 10^9/l$. We found encephalitozoon easy to demonstrate by Giemsa stains or electron microscopy once suitable tissue specimens were obtained.

This case report extends the known tissue tropism of these organisms. This case appears to be a rarity, but precise definition of the frequency of microsporidian upper respiratory tract infection may depend on the development of serological assays. This in turn may depend upon propagation of such organisms and currently protozoa derived from the patient's polypectomy specimens are growing in tissue culture (Canning E U, personal communication). This man's infection appeared to respond well to albendazole. *Encephalitozoon* may be overlooked using light microscopy with certain stains and electron microscopy is at present vital in identification.

The authors thank Dr J T Lamb and Mr J D Fenwick for advice and assistance, Clare Midgley for secretarial services, and Stephen Toms for help with the illustrations.

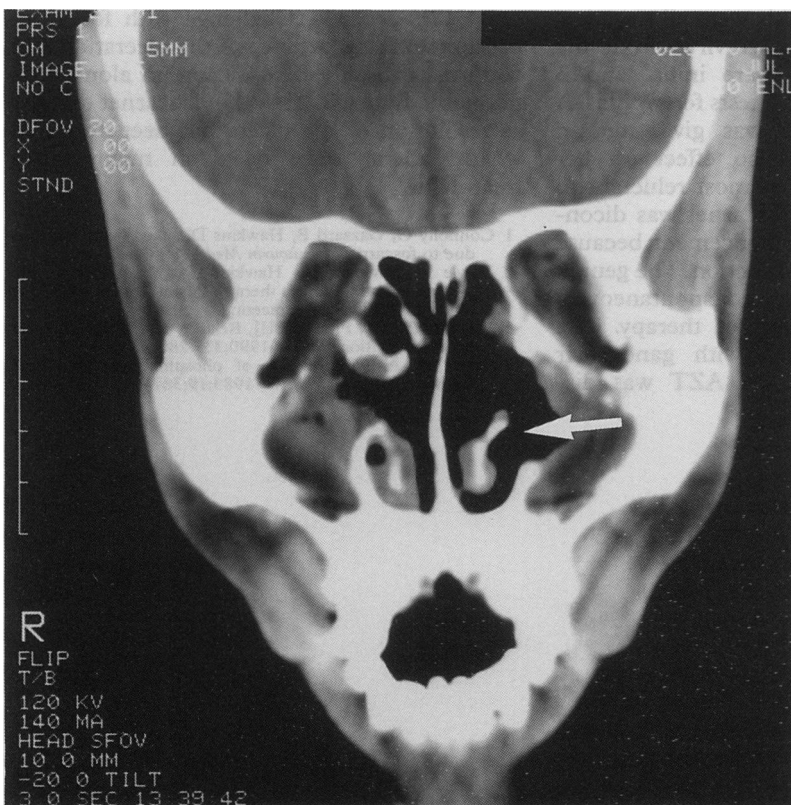

Figure 4 Oblique coronal CT post albendazole showing regression of opacification and deficiency of the medial wall of the left maxillary antrum (arrowed).

- 1 Bryan RT. Microsporidia. In: Mandell GL, Douglas RG, Bennett, JE eds. *Principles and Practice of Infectious Diseases*. 3rd ed. New York: Churchill Livingstone, 1990:2130-4.
- 2 Modigliani R, Bories C, Le Carpentier Y, et al. Diarrhoea and malabsorption in acquired immune deficiency syndrome: A study of four cases with special emphasis on opportunistic protozoan infestations. *Gut* 1985;26:179-87.
- 3 Dobbins WO III, Weinstein WM. Electron microscopy of the intestine and rectum in acquired immunodeficiency syndrome. *Gastroenterology* 1985;88:738-59.
- 4 Orenstein JM, Chiang J, Steinberg W, Smith PD, Rotterdam H, Kotler DP. Intestinal microsporidiosis as a cause of diarrhoea in Human Immunodeficiency Virus-infected patients: a report of 20 cases. *Hum Pathol* 1990;21:475-81.
- 5 Van Gool T, Hollister WS, Schattenkerk JE, et al. Diagnosis of *Enterocytozoon bienusi* microsporidiosis in AIDS patients by recovery of spores from faeces. *Lancet* 1990;336:697-8.
- 6 Schattenkerk JKME, Van Gool T, Van Ketel RJ, et al. Clinical significance of small-intestinal microsporidiosis in HIV-1 infected individuals. *Lancet* 1991;337:895-8.
- 7 Canning EU, Lom J. *The Microsporidia of Vertebrates*. London: Academic Press; 1986:208.
- 8 Terada S, Reddy R, Jeffers LJ, et al. Microsporidian hepatitis in the acquired immunodeficiency syndrome. *Ann Intern Med* 1987;107:61-2.
- 9 Zender HO, Arrigoni E, Eckert J, Kapanci Y. A case of *Encephalitozoon cuniculi* peritonitis in a patient with AIDS. *Am J Clin Pathol* 1989;92:3526.
- 10 Lowder CY, Meisler DM, McMahon JT, Longworth DL, Rutherford I. Microsporidian infection of the cornea in an HIV-positive man. *Am J Ophthalmol* 1990;109:242-4.
- 11 Anon. Microsporidian kerato-conjunctivitis in patients with AIDS. *MMWR* 1990;39(11):188-9.
- 12 Didier ES, Didier PJ, Friedberg DN, et al. Isolation & characterization of a new human microsporidian, *Encephalitozoon hellem* (n.sp) from three AIDS patients with kerato-conjunctivitis. *J Infect Dis* 1991;163:617-21.
- 13 Metcalfe T, Doran R, Rowland P, Curry A, Lacey CJN. Microsporidian kerato-conjunctivitis in a British patient with AIDS. *Br J Ophthalmol* 1992 (in press).
- 14 Canning EU, Curry A, Lacey CJN, Fenwick JD. Ultrastructure of encephalitozoon sp. infecting the conjunctival, corneal and nasal epithelia of a patient with AIDS. *Eur J Protistology* 1992 (in press).
- 15 Bergquist R, Morfeldt-Mansson L, Pehrson PO, et al. Antibody against *Encephalitozoon cuniculi* in Swedish homosexual men. *Scand J Infect Dis* 1984;16:389-91.
- 16 Cox JC, Gallichio HA, Walden HB. Application of immunofluorescence to the establishment of an *Encephalitozoon cuniculi*-free rabbit colony. *Lab Anim Sci* 1977;27:204-9.