

present for the past 25 days. No history of sexual assault was forthcoming. There were no genital or extragenital warts either in the parents or any of the close family members seen presently or in the past. Local examination revealed a single, asymptomatic, pedunculated, pink coloured, warty papule, 5 mm in size, situated at the coronal sulcus at 7 o'clock position (fig). There was no regional lymphadenopathy. No other wart was seen on the body. Histology confirmed the diagnosis of condylomata acuminata. Follow up four weeks after the excision biopsy did not show any recurrence.

Genital warts are not uncommon in children.³ The reported age of onset varies from one day to 13 years.² Our patient had exclusive involvement of the genitalia without any evidence of anal involvement or extragenital lesions. The exact mode of contracting the infection is not known. Probably, it was a non-sexual mode, a close intimate contact in the past with a person having warts elsewhere. Although genital and non-genital strains of HPV are different, in some cases the wart virus present on the non-genital sites is responsible for the genital lesion.⁴ In most of the reported cases, sexual assault was suspected despite a clear cut history,^{5,6} but there are

views that non-sexual transmission is possible.¹

We are reporting this case because of the rarity of presence of warts on the penis of a child, which certainly could not have been used for sexual purposes. To the best of our knowledge, such a case has not been reported previously in the literature.

BHUSHAN KUMAR
RAJIV GUPTA
S C SHARMA

Department of Dermatology,
Postgraduate Institute of Medical Education
and Research, Sector—12, Chandigarh—
160012, India.

- Oriel JD. Anogenital papillomavirus infection in children. *Br Med J* 1988;296:1484-5.
- Oriel JD. Genital papillomavirus infections: Clinical manifestations. *Recent Advances in Sexually Transmitted Diseases*. 3rd ed. London: Churchill Livingstone, 1986:127-45.
- Stumpf PG. Increasing occurrence of condylomata acuminata in premenarchal children. *Obstet Gynecol* 1980; 56:262-4.
- Chuang Tsu-Yi. Condylomata acuminata (Genital Warts). An epidemiologic view. *J Am Acad Dermatol* 1987;16: 376-84.
- Schachner L, Hankin DE. Assessing child abuse in childhood condylomata acuminata. *J Am Acad Dermatol* 1985; 72:157-60.
- Shelton TB, Jerkins GR, Norman H. Condylomata Acuminata in the Pediatric patient. *J Urol* 1986;135: 548-9.

Accepted 23 January 1990



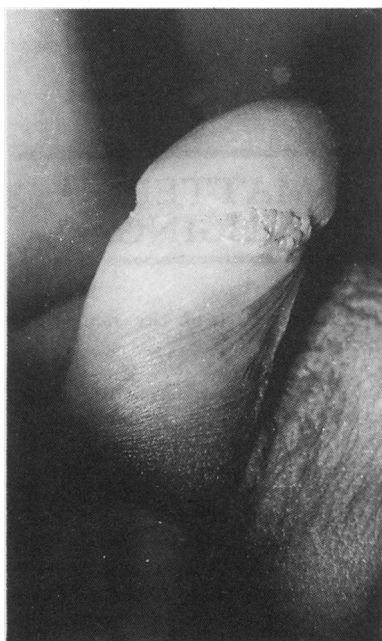

Figure Penile wart in a 6 year old child.

Penicillin concentrations in CSF during repository treatment for syphilis

Van der Valk *et al*¹ detected treponemical levels of penicillin in cerebrospinal fluid (CSF) after the first daily injection in only 23 of 40 patients treated with daily injections of 2.4 MIU procaine penicillin IM and probenecid 500 mg 6 hourly by mouth.

The findings indicate the likelihood that accumulation of penicillin in CSF would occur, to produce higher levels following the second injection of the daily treatment. Thus at 24 hours after the first injection three of ten patients had treponemical levels in CSF. In these patients with treponemical levels (and in those with sub-treponemical levels), the second

injection would produce a concentration of penicillin superimposed upon the existing level from the first injection.

It was for this reason that each penicillin level in our assessment of the regimen for outpatients² was measured after the second to the ninth daily IM injection of procaine penicillin with probenecid by mouth. All our 50 patients had treponemical levels in the CSF: 38 after 2.4 MIU daily and 12 after only 1.8 MIU daily: all 50 received probenecid 500 mg 6 hourly by mouth. The lowest concentration of penicillin achieved in CSF was 0.06 mg/l in one of the 12 patients receiving 1.8 MIU procaine penicillin daily, a level providing an appreciable margin. There was no evidence of summation of levels following the second to the ninth injection.

Another difference is that all our patients were ambulant so that the results could be applied to outpatients. Van der Valk *et al*¹ tested their patients after complete bed rest following the first injection and considered that they had followed "the same regimen" as we had² although the differences are material.

It is of interest that van der Valk *et al*¹ found a serum penicillin range of only 0.3-25 mg/l compared with our 1.5-30.4 in the 38 patients who had received 2.4 MIU of procaine penicillin G IM daily with probenecid by mouth. The average was 9.1 mg/l in serum and 0.28 mg/l in CSF in nine patients over 80 kg in weight, with a CSF concentration of 3.1% of serum concentration.

In 8 patients who weighed less than 60 kg the corresponding levels were appreciably higher at an average 13.8 mg/l, 0.5 mg/l and 5.5%. So weight may also be a factor in the lower levels found by van der Valk *et al*.²

Previously we had treated 31 patients with an in-patient regimen of 500,000 IU benzyl penicillin G im 6 hourly and probenecid 500 mg 6 hourly by mouth.³ All were shown to have achieved treponemical levels in CSF with this intramuscular regimen.

The work of Fishman⁴ is sometimes quoted against the use of probenecid with penicillin for the treatment of patients with neurosyphilis. But he was considering the use of probenecid in the treatment of "penicillin-sensitive bacterial infections" for which high levels of penicillin are indicated at all infected sites; provided

the treponemicidal level is achieved and maintained there is no evidence that higher levels are more effective against the treponeme.

Fishman⁴ showed, in the experimental animal, that treatment with probenecid in addition to penicillin in equimolecular amounts increased the level of penicillin in the brain by X1.9. This was accompanied by a rather greater increase of X2.9 in plasma, so that the ratio of brain to plasma penicillin decreased from 5.4% to 3.5%.

Probenecid with penicillin or amoxycillin⁵ should be as effective in the treatment of neurosyphilis, providing treponemicidal levels are produced and maintained, as the more complicated intravenous regimens. The matter deserves further examination.

ERIC MC DUNLOP*

SAFWAT S AL-EGAILY†

ELIZABETH T HOANG‡

*Retired from the Ambrose King Centre (Whitechapel Clinic), The London Hospital, (present address for correspondence:

26 Old School Lane, Milton, Cambridge CB4 4BS, UK

†Huddersfield Royal Infirmary; formerly Ambrose King Centre (Whitechapel Clinic), The London Hospital

‡Department of Medical Microbiology, Queen Charlotte's and Chelsea Hospital; formerly Department of Medical Microbiology, The London Hospital

1 van der Valk PGM, Kraai EJ, van Vóorst Vader PC, Haaxma-Reiche H, Snijder JAM. Penicillin concentrations in cerebrospinal fluid (CSF) during repository treatment regimen for syphilis. *Genitourin Med* 1988;64:223-5.

2 Dunlop EMC, Al-Egaily SS, Houang ET. Production of treponemicidal concentration of penicillin in cerebrospinal fluid. *Br Med J* 1981; 283:646.

3 Dunlop EMC, Al-Egaily SS, Houang ET. Penicillin levels in blood and CSF achieved by treatment of syphilis. *JAMA* 1979;241:2538-40.

4 Fishman RA. Blood-brain and CSF barriers to penicillin and related organic acids. *Arch Neurol* 1966; 15:113-24.

5 Faber WR, Bos JD, Rietra PJGM, Fass H, van Eijk RVW. Treponemicidal levels of amoxycillin in cerebrospinal fluid after oral administration. *Sex Transm Dis* 1983;10:148-50.

Colposcopy in Teenagers

The incidence of pre-invasive squamous carcinoma of the cervix

Age distribution against cervical biopsy

Age	No	Cervical biopsy results				
		Normal or inflammatory	HPV histology	CIN 1	CIN 2	CIN 3
15	1	—	—	1	—	—
16	12	2	5	3	2	—
17	15	2	5	6	1	1
18	32	5	14	9	4	—
19	36	11	15	9	1	—
Totals	96	20	39	28	8	1

among younger women is increasing steadily in England and Wales.^{1,2} It has been suggested that these lesions progress rapidly to invasive cancer in younger women.³ We screened, cytologically, colposcopically and histologically, 96 teenagers with genital warts for cervical intraepithelial neoplasia, whose mean age was 17.9 (range 15 to 19 years). Seventy (73%) of them were smokers and 69 (72%) of them used an oral contraceptive pill; only 15 (15.6%) used barrier methods. The majority of them were having regular sexual intercourse from the age of 16 and continued to have multiple sexual partners. Histological evidence of cervical intraepithelial neoplasia was found in 37 (38.5%) patients (table).

Epidemiological studies indicate that principal risk factors for cervical neoplasia are early engagement in sexual intercourse, multiple partners⁴ and cigarette smoking.⁵ Recent data have suggested that long term use of oral contraceptive increases the risk of cervical cancer.⁶ It has also been established that a close link exists between cervical intraepithelial neoplasia and human papilloma virus.⁷

The detection of a high incidence of cervical intraepithelial neoplasia among teenagers is rather alarming. Our study has shown that the majority of these teenagers have multiple risk factors for cervical neoplasia. We feel strongly that a colposcopic examination and regular follow-up is mandatory in these groups of patients. Our results support the argument that cervical screening should start from an earlier age than currently recommended.

K SIVAKUMAR
AH DE SILVA
R BASU ROY

Department of Genito-Urinary Medicine
Royal Victoria Hospital,
Gloucester Road,
Bournemouth BH7 6JF, UK

- 1 Roberts A. Cervical cytology in England and Wales 1965-80. *Health Trends* 1982;14:41-5.
- 2 Wolfendale MR, King S, Usherwood MM. Abnormal smears; are we in for an epidemic? *Br Med J* 1983;287: 526-8.
- 3 Patterson MEL, Peel KB, Joslin CAF. Cervical smear histories of 500 women with invasive cancer in Yorkshire. *Br Med J* 1984;289:896-8.
- 4 Kessler I. Venereal factors in human cervical cancer: evidence from marital cluster. *Cancer* 1977;39: 1912-9.
- 5 Harris RWC, Brinton LA, Cowdell RH, et al. Characteristics of women with carcinoma in situ of cervix uteri. *Br J Cancer* 1980;42:359-69.
- 6 Beral V, Hannaford P, Kay C. Oral contraceptive use and malignancies of the genital tract. *Lancet* 1988;ii:1331-4.
- 7 McCance DJ, Campion MJ, Clarkson PK, Chesters PM, Jenkins D, Singer A. Prevalence of human papilloma-virus type 16 DNA. Sequence in cervical intraepithelial neoplasia and invasive carcinoma of cervix. *Br J Obstet Gynaecol* 1985;92:1101-5.

MATTERS ARISING

Genital warts and the need for screening

Griffiths *et al* reviewed 100 consecutive women with genital warts to determine the prevalence of associated lower genital tract infection.¹ He concludes that screening all women with genital warts for other sexually transmitted diseases, whilst ignoring a similar risk in women without warts, may be inappropriate. In an attempt to assess the situation for ourselves, we looked at 127 consecutive women and 145 consecutive men, presenting dur-