

# Staging of the Axilla in Breast Cancer

## Accurate *In Vivo* Assessment Using Positron Emission Tomography With 2-(Fluorine-18)-Fluoro-2-Deoxy-D-Glucose

Ian C. Smith, MB, ChB,\* Keith N. Ogston, MB, ChB,\* Phillippa Whitford, MD, FRCS (Ed),\* Francis W. Smith, MD, FRCP,† Peter Sharp, BSc (Hons), PhD, FRSE,† Murdoch Norton, BSc (Hons), MSc, PhD,† Iain D. Miller, MB, ChB, MRC Path,‡ Antoine K. Ah-See, ChM, FRCS (Ed),\* Stephen D. Heys, MD, PhD, FRCS (Glas),\* Jibril A. Jibril, MBBS, FRCS (Ed),\* and Oleg Eremin, MD, FRCS (Ed), FRACS\*

From the Departments of \*Surgery, †Bio-Medical Physics, and ‡Pathology, University of Aberdeen, Aberdeen, Scotland

### Objective

To evaluate the ability of positron emission tomography (PET) with  $^{18}\text{F}$ -fluoro-2-deoxy-D-glucose ( $^{18}\text{F}$ -FDG) to determine noninvasively axillary lymph node status in patients with breast cancer.

### Background

The presence of axillary lymph node metastasis is the most important prognostic factor in women with breast cancer. It signifies the presence of occult metastatic disease and indicates the need for adjuvant therapy. The only reliable way in which this important prognostic information may be obtained is by performing axillary dissection, which may be associated with significant complications and delay in discharge from the hospital. PET with  $^{18}\text{F}$ -FDG can visualize primary cancers in the breast and metastatic tumor deposits.

### Methods

Fifty patients with untreated breast cancer had clinical examination of their axilla performed (graded as positive or negative), followed by PET of the axilla and midthorax. PET data were analyzed blindly and graded as positive or negative, depending on the presence or absence of axillary nodal metas-

tases. Cytopathologic assessment of the axillary nodes was carried out within 1 week of PET, by fine-needle aspiration cytology in 5 patients and axillary dissection in 45; the excised specimens were examined by a single pathologist.

### Results

The overall sensitivity of PET in 50 patients was 90% and the specificity was 97%. Clinical examination of the same patients had an overall sensitivity of 57% and a specificity of 90%. In the 24 patients with locally advanced breast cancer (T3, T4, TxN2), PET had a sensitivity of 93% and a specificity of 100%. In T<sub>1</sub> tumors (seven patients), the sensitivity and specificity were 100%. PET had a high predictive value (>90%) and accuracy (94%) in staging the axilla.

### Conclusions

PET is a sensitive and specific method of staging the axilla in patients with breast cancer. It may obviate the need for axillary surgery in women with small primary tumors, define the women likely to benefit from axillary dissection, or allow radiotherapy to be substituted for surgery, particularly in postmenopausal women.

Breast cancer is the most common malignancy to affect women, representing 20% of all cancers in women and accounting for 14,000 deaths per year in the United Kingdom.<sup>1</sup> It is widely accepted that axillary lymph node in-

volvement with metastatic tumor is the single most important prognostic indicator in women with breast cancer<sup>2–4</sup> and that a knowledge of axillary lymph node status is necessary for the effective management of patients with this condition. There is no reliable noninvasive method of evaluating regional lymph node status and possible tumor invasion in patients with neoplasms of the breast.<sup>5–12</sup> Surgical removal of axillary lymph nodes does not influence overall survival but is widely practiced to achieve locoregional control of disease and to obtain prognostic data, thus determining any subsequent adjuvant therapy (locoregional or

Supported by the Scottish Home and Health Department, Edinburgh, Scotland.

Address reprint requests to Professor O. Eremin, Regius Professor of Surgery, Department of Surgery, University of Aberdeen, Medical School, Polwarth Bldg., Foresterhill, Aberdeen, Scotland, AB25 2ZD.

Accepted for publication October 22, 1997.

systemic).<sup>13</sup> However, axillary surgery not only delays discharge from the hospital but also can result in significant complications, which may be worsened by subsequent radiotherapy.<sup>14–17</sup> It would be of great benefit (clinically and economically) if a reliable, noninvasive method of determining regional lymph node status could be found and introduced into clinical practice.

Positron emission tomography (PET) produces images based on the biochemical and physiologic processes occurring in the tissues being imaged.<sup>18–21</sup> This is in contrast to conventional imaging modalities, which primarily reflect the anatomic morphology of the structures being visualized. PET uses tracers labeled with short-lived positron-emitting radionuclides. The decay of the latter results in the production of two gamma rays, which are emitted in opposite directions. By recording the simultaneous arrival of pairs of gamma rays in ring detectors surrounding the patient, it is possible to construct a tomographic image of the distribution of the radiotracer. The positron decay process is found in several biologically important elements, such as oxygen, carbon, nitrogen, and fluorine. Thus, a variety of biologic substrates can be labeled with positron-emitting radionuclides while retaining the chemical properties of the parent compound and can, therefore, be followed through various metabolic pathways and biologic processes by this imaging modality.

Malignant cells are known to have a higher glycolytic rate than nonneoplastic cells.<sup>22,23</sup> Therefore, imaging *in vivo* glycolysis, using a positron-emitting substrate, provides an important means of studying the metabolic characteristics of neoplastic tissues. 2-[<sup>18</sup>F]fluoro-2-deoxy-D-glucose (<sup>18</sup>F-FDG) is a positron-emitting glucose analogue that has been shown to be useful in PET studies involving a variety of malignancies.<sup>18–20</sup> In particular, preliminary investigations, with small study populations, of PET using <sup>18</sup>F-FDG have demonstrated it to be a sensitive and specific technique for imaging *in vivo* both primary and secondary breast carcinomas.<sup>24–26</sup>

The aim of this study, therefore, was to establish the diagnostic accuracy of PET in the evaluation of the histologic status of axillary lymph nodes in patients with known malignant tumors of the breast.

## PATIENTS AND METHODS

### Patients

Women attending the Professorial Breast Clinic in Aberdeen Royal Infirmary with a diagnosis of breast cancer were invited to take part in this study. Patients underwent PET imaging of the axilla on the ipsilateral side of the tumor before undergoing treatment. In all patients, a histologic evaluation of the primary breast lesion and axillary nodal status was carried out within 1 week after PET imaging. Patients were deemed ineligible for inclusion in this study if they were younger than 18 years old, were pregnant, had

diabetes mellitus, or were unable to lie still within the PET imager. The Joint Ethics Committee of the University of Aberdeen and Grampian Health Board approved the study protocol. Patients were asked to provide informed written consent. Fifty patients were included in this study; their characteristics are shown in Table 1.

### PET Imaging

To standardize blood glucose levels, patients were required to fast for  $\geq 6$  hours before PET imaging. PET imaging was performed using a Siemens EXACT 31 scanner (Aberdeen PET centre, Aberdeen). This equipment has an axial field of view of 10.8 cm and produces 31 tomographic planes simultaneously with a spatial resolution of 6 mm in the axial and both transaxial directions. Positron emission imaging commenced 40 minutes after the administration of a bolus dose of 185 MBq of <sup>18</sup>F-FDG injected into a vein on the arm contralateral to the primary breast lesion. The <sup>18</sup>F-FDG was synthesized in the BioMedical Cyclotron Imaging Centre using the method developed by Haaparanta et al.<sup>27</sup>

Patients remained in the prone position with their arms by their sides while in the imager. Imaging was carried out over a 20-cm span below the midpoint of the ipsilateral clavicle to the breast lesion. This required data collection at two bed positions over a 45-minute period, allowing the primary breast lesion, axilla, and internal mammary chain to be imaged.

### Image Analysis

The images were analyzed by two experienced observers (PS, FS), without prior knowledge of the patient's clinical assessment, results of staging investigations, surgical find-

**Table 1. CHARACTERISTICS OF PATIENTS ENROLLED INTO STUDY**

Characteristic	Number
Age (in years)	
Mean	67
Range	26–89
Menopausal status	
Premenopausal	7
Perimenopausal	5
Postmenopausal	38
TNM classification	
T <sub>1</sub>	10
T <sub>2</sub>	21
T <sub>3</sub>	9
T <sub>4</sub>	10
N <sub>0</sub>	35
N <sub>1</sub> , N <sub>2</sub>	15
M <sub>0</sub>	47
M <sub>1</sub>	3



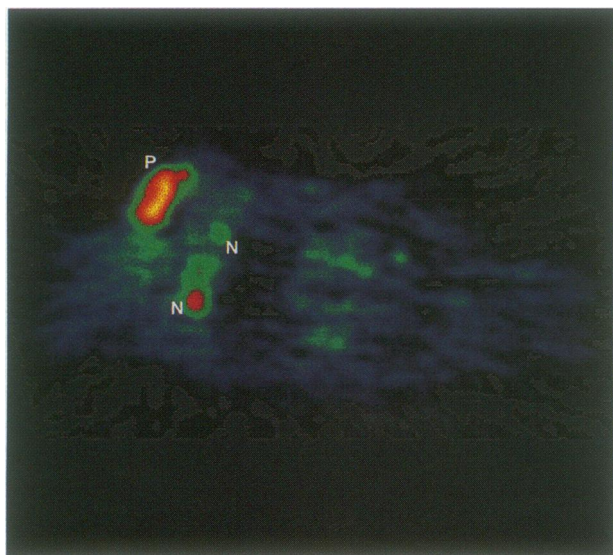

**Figure 1.** Transaxial PET image. The primary breast tumor is clearly visible (P). Tumor involved axillary lymph nodes can also be seen (N).

ings, or pathologic evaluation. Images were displayed using proprietary software on a personal computer that allowed the observer to display single slices in any of the three



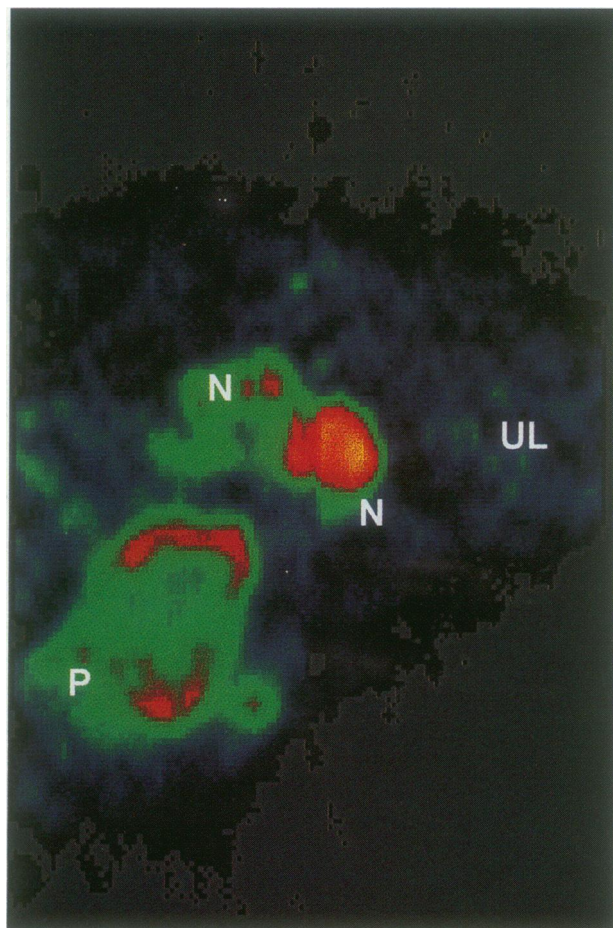

**Figure 2.** Coronal PET image. Primary breast tumor (P) and tumor axillary nodes (N) are clearly demonstrated. The upper limb is indicated by UL.

orthogonal directions. The data set was initially viewed as a sequence of transaxial slices. Possible abnormal areas were first identified on a slice; using a mouse-controlled cursor, slices could be immediately reconstructed through the abnormality or two other orthogonal directions. Consensus opinion was reached as to the presence or absence of abnormal uptake in the breast and axillary lymph nodes, as well as on the degree of uptake, ranked on a simple three-point scale relative to cardiac uptake. Other significant observations regarding the PET images were also recorded.

### Patient Assessment and Treatment

In all patients, a diagnosis of a malignant breast lesion was obtained in the 2 weeks before PET imaging using established triple assessment (clinical evaluation, imaging [mammography, ultrasonography], and fine-needle aspiration cytology). Clinical examination of each patient was repeated immediately before PET imaging by the same clinician (IS). Primary tumor size was measured using calipers and recorded.

The presence or absence of palpable axillary lymph nodes was documented. After PET imaging, patients underwent various investigations to ascertain the extent of disease (liver function tests and liver ultrasound, as indicated; plain radiography of the chest, lumbar spine, and pelvis; and a bone scan). Each patient's breast tumor was classified according to the standard TNM classification.<sup>28</sup> The results of this assessment are shown in Table 1. Most patients underwent primary surgery to the breast (lumpectomy or mastectomy) and axilla (axillary sample [at least four lymph nodes removed] or clearance [level III]).<sup>29,30</sup> Patients with large or locally advanced cancers, and who were scheduled for primary chemotherapy, underwent core biopsy of the breast



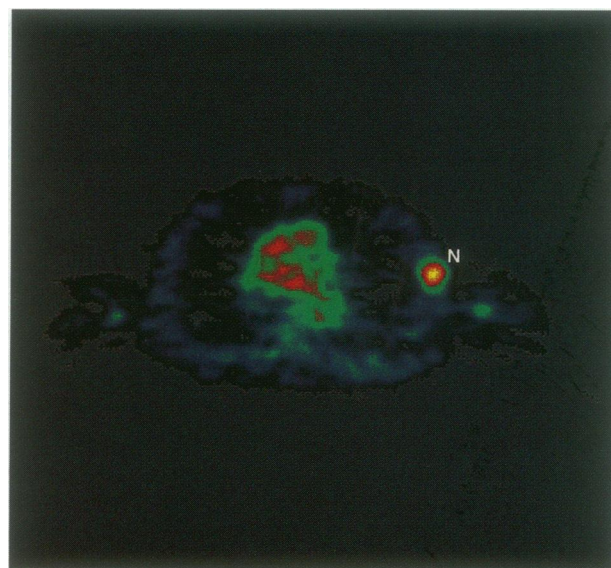

**Figure 3.** Transaxial PET image showing a tumor involved axillary lymph node (N).

lesion to obtain histopathologic evidence of invasive cancer. All these patients had clinically involved axillary lymph nodes, which were assessed and confirmed with fine-needle aspiration cytology.

## Histopathologic Evaluation

Specimens for histopathologic and cytologic evaluation were obtained from each patient's primary breast tumor (core or excision biopsy, mastectomy) and axillary lymph nodes (fine-needle aspiration cytology, axillary sample or clearance) within 7 days after PET imaging. A careful evaluation of the axillary contents was performed to ascertain as accurately as possible the nodal content of the excised axillary specimen. Multiple lymph nodes were embedded in paraffin blocks. Sections of each node were cut at two to four levels, depending on the size of the node. A single pathologist (IM) examined the histopathologic specimens using standard preparation and histochemical techniques.

## Statistical Analysis

Sensitivity, specificity, positive and negative predictive values, and accuracy of the PET imaging technique were analyzed using standard statistical analyses.<sup>31</sup>

## RESULTS

### Histopathology

All 50 patients in this study were known to have malignant tumors in the breast. Two patients had high-grade ductal carcinoma *in situ* with no evidence of an invasive component. Five patients did not undergo primary surgery but had palpable, clinically involved axillary lymph nodes; fine-needle aspiration cytology confirmed the presence of metastatic disease. In these five patients, core biopsy of the breast tumor documented invasive cancer. Axillary dissection was carried out in 45 patients, of whom 21 had lymph node involvement with metastatic tumor on histologic assessment. The pathology of the primary breast tumor was identified by histopathologic examination of the surgical specimen in all 45 patients. These results are summarized in Table 2.

### Patient Assessment

Clinical examination established that 15 patients had clinically involved axillary lymph nodes. On histopathologic examination, the axillary nodes from 12 of these 15 patients were found to contain metastatic tumor. Thirty-five patients had no clinical evidence of lymph node involvement. Nine patients in this group of 35 had pathologic evidence of lymph node involvement. Thus, clinical examination (in this group of patients) had an overall sensitivity

**Table 2. HISTOPATHOLOGIC ASSESSMENT**

Method of establishing axillary node status	No.
Fine needle aspiration cytology	5
Axillary dissection	45
Total number of axillary nodes examined by dissection	425
Average number of nodes examined by dissection	9
Total number of patients with involved axillary nodes	21
Total number of involved nodes documented in axillary specimens	51
Primary tumor pathology (in all patients)	
Invasive ductal	39
Invasive lobular	3
Medullary	1
Mucinous	3
Tubular	1
Pagets	1
Carcinoma- <i>in-situ</i>	2

of 57% and a specificity of 90%. Staging investigations found evidence of distant metastases in three patients. These results are summarized in Tables 1, 3, and 4.

### PET Findings

Thirty patients had no evidence of nodal disease on PET imaging. Of these, 28 patients had no histopathologic evidence of axillary lymph node involvement with metastatic tumor. Data from the PET images in 20 patients documented nodal invasion. One of these patients had no histopathologic evidence of lymph node involvement. These results give PET an overall sensitivity of 90% and a specificity of 97% in the detection of axillary lymph node metastases (see Table 3). When the results of patients who did not undergo primary surgery are excluded, PET had a sensitivity of 88% and a specificity of 97% (see Table 4).

One patient had clinically and pathologically involved axillary nodes but a negative PET scan. Both patients who had negative PET scans but histopathologic evidence of tumor-involved axillary lymph nodes had T2 tumors. These results are summarized in Table 5. If the results from patients with clinically involved lymph nodes assessed by fine-needle aspiration cytology are excluded, all patients who had a single node metastasis identified after axillary node dissection had positive PET scans (see Table 5). The total number of lymph nodes removed from this group of 45 patients was 425 (mean of 9), of which 51 contained metastatic tumor. The smallest metastatic focus of disease identified histopathologically and demonstrated on PET was 0.8 cm in diameter.

Staging investigations revealed evidence of distant metastases in two patients. A chest radiograph in one of these patients demonstrated destruction of the anterior end of one



**Table 3. RESULTS OF CLINICAL EXAMINATION AND POSITRON EMISSION TOMOGRAPHY IN ALL PATIENTS**

Description	Clinical Examination (n = 50)	Axillary PET Imaging (n = 50)
True-positive	12	19
True-negative	26	28
False-positive	3	1
False-negative	9	2
Sensitivity, %	57	90
Specificity, %	90	97
Positive predictive value, %	80	95
Negative predictive value, %	74	96
Accuracy, %	76	94

PET = positron emission tomography.

left rib, although the bone scan showed no abnormality in this area. The PET image from this patient showed focal uptake of  $^{18}\text{F}$ -FDG in the area that corresponded to the abnormality on the chest radiograph. The second patient had evidence of multiple bony metastases throughout the thoracic region on the bone scan. The PET image from this patient demonstrated multiple areas of  $^{18}\text{F}$ -FDG uptake corresponding to the abnormal areas on the bone scan. This patient's PET images also showed focal  $^{18}\text{F}$ -FDG uptake in the mediastinum.

## DISCUSSION

The results from this study show that PET can accurately (94%) and reliably (predictive value >90%) stage the axilla in patients with breast cancer. The overall sensitivity of PET was found to be 90% and the specificity 97% in 50 patients with breast cancer. The study population represents the spectrum of patients who may be encountered in routine clinical practice, although there was a preponderance of patients with large or locally advanced cancers. If the patients with locally advanced breast carcinoma are consid-

ered in isolation, PET was found to have a sensitivity of 93% and a specificity of 100%.

In three patients studied, PET gave erroneous results. Two patients had histopathologic evidence of axillary lymph node metastases but negative PET scans. One of these patients had clinically palpable lymph nodes. Both patients had T2 tumors in the upper outer quadrant of the breast. The levels at which the involved lymph nodes were present in the axilla are difficult to establish. Both of these patients had lymph node metastases whose sizes were within the imaging resolution of PET (25 mm and 12 mm). A possible reason for the erroneous results is patient positioning in the imager. While in the imager, patients were positioned with their arms by their sides. This may have made it difficult to differentiate level I axillary lymph nodes from breast tumors in the upper outer quadrant. We propose, in subsequent studies, that patients position their hands behind their head while undergoing imaging. One patient with a positive PET scan had no histopathologic evidence of lymph node involvement by metastatic tumor. On pathologic examination of the surgical specimen, six lymph nodes were identified; the primary tumor measured 2 cm in

**Table 4. RESULTS OF CLINICAL EXAMINATION AND POSITRON EMISSION TOMOGRAPHY IN PATIENTS WHO RECEIVED AXILLARY DISSECTION**

Description	Clinical Examination (n = 45)	Axillary PET Imaging (n = 45)
True-positive	7	14
True-negative	26	28
False-positive	3	1
False-negative	9	2
Sensitivity, %	44	88
Specificity, %	90	97
Positive predictive value, %	70	93
Negative predictive value, %	74	93
Accuracy, %	73	93

PET = positron emission tomography.

**Table 5. POSITRON EMISSION TOMOGRAPHIC RESULTS AND TNM TUMOR STAGING**

TNM Stage	Axillary PET Results					Specificity %
	True Positive	True Negative	False Positive	False Negative	Sensitivity %	
T <sub>1</sub>	1	7	0	0	100	100
T <sub>2</sub>	7	11	1	2	78	92
T <sub>3</sub>	5	4	0	0	100	100
T <sub>4</sub>	6	4	0	0	100	100
N <sub>1</sub> and N <sub>2</sub>	10	3	0	1	91	100
T <sub>3</sub> , T <sub>4</sub> , T <sub>x</sub> N <sub>1</sub> , T <sub>x</sub> N <sub>2</sub>	14	10	0	1	93	100

diameter. The technique we use to sample the axilla is that documented by Steele et al.<sup>29</sup> This is an accurate and well-validated surgical procedure with a low error rate.<sup>30</sup> An audit of our practice (approximately 275 breast cancers per annum) has documented that the incidence of axillary recurrence is low (<1%) on 5-year follow-up (unpublished findings). Therefore, we believe that in this case it was the PET result that was incorrect rather than a deficiency of surgical staging.

Several groups of investigators have postulated that PET using <sup>18</sup>F-FDG may be a useful method of noninvasively staging the axillae of patients with breast cancer, with reported sensitivities ranging from 57% to 100% and specificities from 66% to 100%. The published data are summarized in Table 6. However, in most publications, the study populations evaluated have been small. The present comprehensive evaluation of PET using <sup>18</sup>F-FDG confirms that this imaging modality is indeed an accurate method of noninvasively staging the axillae of patients with malignant breast neoplasms and, as such, may have several important clinical applications in the management of patients with breast cancer.

As previously stated, a knowledge of axillary lymph node status is essential to plan appropriate systemic adjuvant therapy, particularly in premenopausal women. At present,

this information is obtained by carrying out some form of axillary dissection. However, surgery to the axilla is associated with a not insignificant morbidity rate (*e.g.*, lymphedema, cellulitis, neurovascular damage, impaired shoulder mobility), delay in hospital discharge, and prolonged post-surgical rehabilitation.<sup>14,17,32,33</sup>

It has been suggested that axillary surgery may be avoided or minimized in subgroups of patients who are unlikely to have lymph node metastases (*i.e.*, those with small primary tumors or noninvasive disease).<sup>34-38</sup> However, this approach may result in metastases remaining *in situ* in up to 25% of patients with small invasive cancers and, thus, the loss of important prognostic information.<sup>39</sup> An imaging modality that could noninvasively identify patients without involved axillary nodes would be of great clinical benefit. In the present study, PET of the axilla had a sensitivity and specificity of 100% in the seven patients who had clinical T1N0 tumors and the two patients who had noninvasive disease. However, a study conducted by Avril et al.<sup>40</sup> demonstrated a sensitivity of only 33% in 18 patients with pathologic stage T1 tumors. Therefore, more of such patients need to be evaluated before a conclusion can be made regarding the use of PET as an alternative approach to surgery in this group of women.

In an attempt to minimize the complications resulting

**Table 6. PET STUDIES PUBLISHED, EVALUATING AXILLARY LYMPH NODE STATUS**

Study	True Positive	True Negative	False Positive	False Negative	Sensitivity (%)	Specificity (%)
Minn et al. (1989) <sup>24</sup>	6	8	1	3	75	89
Wahl et al. (1991) <sup>56</sup>	3	NA	NA	NA	NA	NA
Tse et al. (1992) <sup>57</sup>	4	7	0	3	57	100
Nieweg et al. (1993) <sup>58</sup>	5	NA	0	0	NA	NA
Hoh et al. (1993) <sup>59</sup>	6	5	0	3	67	100
Adler et al. (1993) <sup>51</sup>	9	14	1	1	90	93
Bassa et al. (1996) <sup>60</sup>	10	3	0	3	77	100
Avril et al. (1996) <sup>40</sup>	19	26	1	5	79	96
Adler et al. (1997) <sup>61</sup>	19	21	11	1	95	66
Sceidhauer et al. (1996) <sup>62</sup>	9	8	1	0	100	89

PET = positron emission tomography; NA = not applicable.

from axillary surgery, limited forms of axillary dissection have been carried out (e.g., sentinel lymphadenectomy, axillary sample or level I axillary dissection).<sup>29,41,42</sup> However, it has been reported that some patients with uninvolved level I nodes have metastatic tumor in nodes at levels II and III.<sup>43-47</sup> Therefore, there is a likelihood that low axillary dissections, particularly if not performed according to validated criteria,<sup>29,30</sup> may fail to determine true nodal status. Sentinel lymph node biopsy, guided by surgical vital dye infiltration of tumor or presurgical infiltration with gamma ray-emitting agents,<sup>48</sup> has been less reliable in staging the ipsilateral axillary lymph nodes in breast cancer than in melanoma because of biotechnologic difficulties with these techniques. On the evidence obtained to date, PET could help determine treatment options in postmenopausal women, accepting that approximately 5% of patients would have unnecessary radiotherapy to the axilla (in the absence of surgery) and up to 10% may have axillary "recurrence" in due course (in the absence of any form of treatment). In patients properly informed, counseled, and carefully evaluated, such an approach may be justified, particularly with small tumors.

Primary chemotherapy has an important role in the management of patients with locally advanced breast cancer. It is widely used both to downstage the primary tumor and to treat occult systemic metastases before local surgery. The presence of metastatic tumor in regional lymph nodes after a course of neoadjuvant chemotherapy is of considerable prognostic importance.<sup>2</sup> Evidence suggests that tumor cells that metastasize have a lower sensitivity to systemic chemotherapy than cells that remain *in situ* in the breast.<sup>49,50</sup> Thus, the ability to identify metastatic tumor in patients with locally advanced breast cancer and monitor its response to cytotoxic agents may be of considerable benefit. The present study showed that PET imaging of the axilla had a sensitivity of 93% and a specificity of 100% in patients with large or locally advanced breast cancers. Previous published studies have also demonstrated the ability of PET imaging to identify metastatic tumor in patients with large breast neoplasms.<sup>40,51</sup> If appropriate quantitative imaging techniques are used, PET may be used to monitor malignant tumor response to cytotoxic therapy.<sup>52-54</sup> This may prove to be one of the most important applications of PET imaging in the management of patients with breast cancer.

In the present study, PET provided additional information about the extent of disease in 2 of the 50 patients imaged. Similar cases have been reported in the other previously published investigations.<sup>40,55</sup> PET, therefore, may have the advantage of obviating the need for additional staging investigations when used to image patients with breast cancer.

In summary, PET appears to be the most accurate and reliable noninvasive method of determining axillary lymph node status in patients with breast cancer and, thus, may either obviate the need for or selectively define women (particularly postmenopausal women) who require axillary surgery. PET may also have an important role in the man-

agement of patients with locally advanced breast cancer receiving primary chemotherapy—for example, in determining the duration of treatment and the most efficacious regimen.

## References

1. Cancer Research Campaign. Breast cancer—UK: fact sheet, 1996.
2. McCready DR, Hortobagyi GN, Kau SW, Smith TL, Buzdar AU, Balch CM. The prognostic significance of lymph node metastases after preoperative chemotherapy for locally advanced breast cancer. *Arch Surg* 1989; 124:21-25.
3. Fisher B, Bauer M, Wickerham L, Redmond CK, Fisher ER. Relation of the number of positive axillary nodes to the prognosis of patients with primary breast cancer. *Cancer* 1983; 52:1551-1557.
4. Henderson IC, Canellos GP. Cancer of the breast. The last decade. *N Engl J Med* 1980; 302:17-30.
5. Wallace IWI, Champion HR. Axillary nodes in breast cancer. *Lancet* 1972; 1:217-218.
6. Schottenfeld D, Nash AG, Robbins GF, Beattie EJ. Ten-year results of the treatment of operable breast carcinoma. *Cancer* 1976; 38:1001-1007.
7. Cutler SJ, Myers MH. Clinical classification of extent of disease in cancer of the breast. *J Natl Cancer Inst* 1967; 39:193-207.
8. Bruneton JN, Caramella E, Hery M, Aubanel D, Manzino JJ, Picard JL. Axillary lymph node metastases in breast cancer: preoperative detection with US. *Radiology* 1986; 158:325-326.
9. Kendall BE, Arthur JF, Patey DH. Lymphangiography in carcinoma of the breast. A comparison of clinical, radiological, and pathological findings in axillary lymph nodes. *Cancer* 1963; 16:1233-1242.
10. Christensen B, Blichert-Toft M, Siemssen OJ, Nielsen SL. Reliability of axillary lymph node scintiphography in suspected carcinoma of the breast. *Br J Surg* 1980; 67:667-668.
11. Kalisher L. Xeroradiography of axillary lymph node disease. *Radiology* 1975; 115:67-71.
12. March DE, Wechsler RJ, Kurtz AB, Rosenberg AL, Needleman L. CT/pathologic correlation of axillary lymph nodes in breast carcinoma. *J Comput Assist Tomogr* 1991; 15:440-444.
13. Steele RJC. The axillary lymph nodes in breast cancer. Seven years on. *J R Coll Surg Edinb* 1983; 28:282-291.
14. Temple WJ, Ketcham AS. Preservation of the intercostobrachial nerve during axillary dissection for breast cancer. *Am J Surg* 1985; 150:585-588.
15. Lotze MT, Duncan MA, Gerber LH, Woltering EA. Early *versus* delayed shoulder motion following axillary dissection. *Ann Surg* 1981; 193:288-295.
16. Tadych K, Donegan WL. Postmastectomy seromas and wound drainage. *Surg Gynecol Obstet* 1987; 74:1187.
17. Aitken RJ, Gaze MN, Rodger A, Chetty U, Forrest APM. Arm morbidity within a trial of mastectomy and either node sample with selective radiotherapy or axillary clearance. *Br J Surg* 1989; 76:568-571.
18. Hawkins RA, Hoh C, Glaspy J, Rege S, Choi Y, Phelps ME. Positron emission tomography scanning in cancer [review]. *Cancer Invest* 1994; 12:74-87.
19. Council on Scientific Affairs. Positron emission tomography in oncology. *JAMA* 1988; 259:2126-2131.
20. Strauss LG, Conti PS. The applications of PET in clinical oncology. *J Nucl Med* 1991; 32:623-664.
21. Phelps ME, Huang SC, Hoffman EJ, Selin C, Sokoloff L, Kuhl DE. Tomographic measurement of local cerebral glucose metabolic rate in humans with (F-18)2-fluoro-2-deoxy-D-glucose: validation of method. *Ann Neurol* 1979; 6:371-388.
22. Warburg O. On the origin of cancer cells. *Science* 1956; 123:309-314.

23. Flier JS, Mueckler MM, Usher P, Lodish HF. Elevated levels of glucose transport and transporter messenger RNA are induced by *ras* or *src* oncogenes. *Science* 1987; 235:1492–1495.
24. Minn H, Soini I. [<sup>18</sup>F] fluorodeoxyglucose scintigraphy in diagnosis and follow-up of treatment in advanced breast cancer. *Eur J Nucl Med* 1989; 15:61–66.
25. Pietrzyk U, Scheidhauer K, Scharl A, Schuster A, Schicha H. Presurgical visualization of primary breast carcinoma with PET emission and transmission imaging. *J Nucl Med* 1995; 36:1882–1884.
26. Crowe JP Jr, Adler LP, Shenk RR, Sunshine J. Positron emission tomography and breast masses: comparison with clinical, mammographic, and pathological findings. *Ann Surg Oncol* 1994; 1:132–140.
27. Haaparanta M, Bergman J, Solin O, Roeda D. Remote controlled system for the routine synthesis of <sup>18</sup>F-2-fluoro-L-2 deoxy-D-glucose. *Nucl Med* 1985; (Suppl)21:823.
28. Spiessl B, Beahrs OH, Hermanek P, et al. TNM atlas; illustrated guide to the TNM/pTNM-classification of malignant tumors. New York: Springer-Verlag; 1989:173–183.
29. Steele RJC, Forrest APM, Gibson T, Stewart HJ, Chetty U. The efficacy of lower axillary sampling in obtaining lymph node status in breast cancer: a controlled randomized trial. *Br J Surg* 1985; 72:368–369.
30. Forrest APM, Everington D, McDonald C, Steele RJC, Chetty U, Stewart HJ. The Edinburgh randomized trial of axillary sampling or clearance after mastectomy. *Br J Surg* 1995; 82:1504–1508.
31. Altman DG. Practical statistics for medical research. London: Chapman & Hall, 1991.
32. Simon MS, Cody RL. Cellulitis after axillary lymph node dissection for carcinoma of the breast. *Am J Med* 1992; 93:543–548.
33. Walsh JS, Dixon JM, Chetty U, Paterson D. Colour Doppler studies of axillary node metastases in breast carcinoma. *Clin Radiol* 1994; 49: 189–191.
34. Walls J, Boggis CR, Wilson M, et al. Treatment of the axilla in patients with screen-detected breast cancer. *Br J Surg* 1993; 80:436–438.
35. Silverstein MJ, Gierson ED, Waisman JR, Senofsky GM, Colburn WJ, Gamagami P. Axillary lymph node dissection for T1a breast carcinoma: is it indicated? *Cancer* 1994; 73:664–667.
36. Cady B. The need to reexamine axillary lymph node dissection in invasive breast cancer [editorial]. *Cancer* 1994; 73:505–508.
37. Seidman JD, Schnaper LA, Aisner SC. Relationship of the size of the invasive component of the primary breast carcinoma to axillary lymph node metastasis. *Cancer* 1995; 75:65–71.
38. Giuliano AE, Dale PS, Turner RR, Morton DL, Evans SW, Krasne DL. Improved axillary staging of breast cancer with sentinel lymphadenectomy. *Ann Surg* 1995; 222:394–400.
39. Recht A, Houlihan MJ. Axillary lymph nodes and breast cancer: a review. *Cancer* 1995; 76:1491–1512.
40. Avril N, Dose J, Janicke F, et al. Assessment of axillary lymph node involvement in breast cancer patients with positron emission tomography using radiolabeled 2-(fluorine-18)-fluoro-2-deoxy-D-glucose. *J Natl Cancer Inst* 1996; 88:1204–1209.
41. Kinne DW. Controversies in primary breast cancer management [review]. *Am J Surg* 1993; 166:502–508.
42. Giuliano AE, Kirgan DM, Guenther JM, Morton DL. Lymphatic mapping and sentinel lymphadenectomy for breast cancer. *Ann Surg* 1994; 220:391–400.
43. Veronesi U, Rilke F, Luini A, et al. Distribution of axillary node metastases by level of invasion. An analysis of 539 cases. *Cancer* 1987; 59:682–687.
44. Forrest A, Stewart H, Roberts M, Steele R. Simple mastectomy and axillary node sampling (pectoral node biopsy) in the management of primary breast cancer. *Ann Surg* 1982; 196:371–378.
45. Boova R, Bonanni R, Rosato F. Patterns of axillary nodal involvement in breast cancer: predictability of level one dissection. *Ann Surg* 1982; 196:642–644.
46. Kitchen P, McLennan R, Mursell A. Node-positive breast cancer: a comparison of clinical and pathological findings and assessment of axillary clearance. *Aust NZ J Surg* 1980; 50:580–583.
47. Pigott J, Nichols R, Maddox W, Balch C. Metastases to the upper levels of the axillary nodes in carcinoma of the breast and its implications for nodal sampling procedures. *Surg Gynecol Obstet* 1984; 158:255–259.
48. Albertini JJ, Lyman GH, Cox C, et al. Lymphatic mapping and sentinel node biopsy in the patient with breast cancer. *JAMA* 1996; 276:1818–1822.
49. Fidler IJ, Hart IR. The origin of metastatic heterogeneity in tumours. *Eur J Cancer* 1981; 17:487–494.
50. Rubens RD. The management of locally advanced breast cancer. *Br J Cancer* 1992; 65:145–147.
51. Adler LP, Crowe JP, al-Kaisi NK, Sunshine JL. Evaluation of breast masses and axillary lymph nodes with [F-18] 2-deoxy-2-fluoro-D-glucose PET. *Radiology* 1993; 187:743–750.
52. Nagata Y, Yamamoto K, Hiraoka M, et al. Monitoring liver tumor therapy with [18F] FDG positron emission tomography. *J Comput Assist Tomogr* 1990; 14:370–374.
53. Okazumi S, Isono K, Enomoto K, et al. Evaluation of liver tumors using fluorine-18-fluorodeoxyglucose PET: characterization of tumor and assessment of effect of treatment. *J Nucl Med* 1992; 33:333–339.
54. Findlay M, Young H, Cunningham D, et al. Noninvasive monitoring of tumor metabolism using fluorodeoxyglucose and positron emission tomography in colorectal cancer liver metastases: correlation with tumor response to fluorouracil. *J Clin Oncol* 1996; 14:700–708.
55. Hoh C, Hawkins RA, Glaspy J, et al. PET total body imaging of breast cancer with F-18 ion and FDG [abstract]. *Clin Nucl Med* 1990; 15: 763.
56. Wahl RL, Cody RL, Hutchins GD, Mudgett E. Primary and metastatic breast carcinoma: initial clinical evaluation with PET with radiolabeled glucose analogue 2-[<sup>18</sup>F]-fluoro-2-deoxy-D-glucose. *Radiology* 1991; 179:765–770.
57. Tse N, Hoh C, Hawkins R, et al. The application of positron emission tomographic imaging with fluorodeoxyglucose to the evaluation of breast disease. *Ann Surg* 1992; 216:27–34.
58. Nieweg OE, Kim EE, Wong WH, et al. Positron emission tomography with fluorine-18-deoxyglucose in the detection and staging of breast cancer. *Cancer* 1993; 71:3920–3925.
59. Hoh CK, Hawkins RA, Glaspy JA, et al. Cancer detection with whole-body PET using 2-[<sup>18</sup>F]fluoro-2-deoxy-D-glucose. *J Comput Assist Tomogr* 1993; 17:582–589.
60. Bassa P, Kim E, Inoue T, et al. Evaluation of preoperative chemotherapy using PET with fluorine-18-fluorodeoxyglucose in breast cancer. *J Nucl Med* 1996; 37:931–938.
61. Sickles EA. Periodic mammographic follow-up of probably benign lesions: results in 3,184 consecutive cases. *Radiology* 1992; 184:409–414.
62. Scheidhauer K, Scharl A, Pietrzyk U, et al. Qualitative [<sup>18</sup>F] FDG positron emission tomography in primary breast cancer: clinical relevance and practicability. *Eur J Nucl Med* 1996; 23:618–623.