

Treatment of large airway obstruction in lung cancer using expandable metal stents inserted under direct vision via the fiberoptic bronchoscope

G E Wilson, M J Walshaw, C R K Hind

Abstract

Background – Self-expanding metal stents have been used successfully to overcome large airway obstruction due to malignant pulmonary disease. The technique has been modified to place stents under direct vision using the fiberoptic bronchoscope. The effect of this procedure on lung function and patient well being was investigated in a large series of patients.

Methods – Fifty six patients with malignant tracheobronchial tumours were treated for symptoms of life threatening airways obstruction or collapse of a lung by the insertion of an expandable metal stent(s) under local anaesthetic using a fiberoptic bronchoscope. All had inoperable cancer and 33 had relapsed after or failed to respond to radiotherapy, chemotherapy, or surgery. Forty seven had primary bronchial carcinomas and nine had metastases from other tumour sites. All but two patients had the stents inserted at one sitting. Measurements were performed in most of the patients before and after stenting and included objective measures (pulmonary function tests, arterial blood gas tensions) and non-objective measures (patient well being, performance status).

Results – Overall, 77% of patients showed symptomatic improvement. In those patients in whom measurements were performed two thirds showed improvement in forced expiratory volume in one second (FEV₁), forced vital capacity (FVC), peak expiratory flow rate (PEFR) and arterial oxygen tension (PaO₂). Medical Research Council dyspnoea score (MRC), Karnofsky, and visual analogue scores (for both breathing and well being) improved in 81% of patients. There were no peri-operative deaths. Fifty one patients have died since the procedure with a mean survival of 77 days (range 1–477), and five patients are still alive after a mean of 207 days (range 135–274).

Conclusions – In suitable patients with either extraluminal or intraluminal tumour, or both, the insertion of expandable metal stents using a fiberoptic bronchoscope and local anaesthetic is a valuable addition to other palliative therapies in the treatment of lung cancer.

(Thorax 1996;51:248–252)

Large airway obstruction due to primary lung cancer or spread from non-bronchial malignancies can produce life threatening and distressing breathlessness, either as an acute presenting symptom of the underlying disease or when recurrence occurs after other treatment. Expandable metal stents have been used successfully to relieve airway obstruction in such patients.^{1,2} In these case reports the procedure was carried out under general anaesthesia using a rigid bronchoscope and fluoroscopic imaging. This approach limits its use to centres where rigid bronchoscopy is available, and to those patients who are well enough to withstand general anaesthesia.

To overcome these difficulties we have modified the procedure by inserting these expandable stents under direct vision using a fiberoptic bronchoscope and local anaesthesia only. We report here our experience of this novel approach in 56 patients, and our assessment of the effectiveness of this therapy in the palliation of inoperable lung cancer.

Methods

A total of 56 patients with respiratory distress due to malignant obstruction of the trachea and/or a main bronchus have now undergone this procedure (33 men) of mean age 64 years (range 30–82). Forty seven had primary bronchial carcinomas and nine had endobronchial metastases from a cancer elsewhere in the body (table 1). Of the 56 patients 33 had suffered relapse after conventional treatment with radio-

Table 1 Histological type of primary bronchial carcinomas (n=47), primary site of tracheobronchial metastases (n=9), and previous treatment in patients with malignant tracheobronchial disease (n=33)

	No of patients
Primary tumour type (n=47)	
Squamous cell	25
Non-small cell	3
Small cell	6
Adenocarcinoma	4
Adenosquamous	1
Presumed carcinoma	9
Secondary tumour (n=9)	
Oesophagus	3
Breast	2
Thyroid	2
Melanoma	1
Colon	1
Previous treatment (n=33)	
Radiotherapy	17
Pneumonectomy	5
Chemotherapy	4
Oesophagogastrrectomy	3
Mastectomy	2
Wedge resection	1
Sigmoid colectomy	1

The Cardiothoracic
Centre, Liverpool
L14 3PE, UK
G E Wilson
M J Walshaw
C R K Hind

Correspondence to:
Dr C R K Hind.

Received 12 October 1994
Returned to authors
21 February 1995
Revised version received
29 June 1995
Accepted for publication
23 October 1995

Keywords: stents, tracheobronchial tumours, fiberoptic bronchoscopy.

Table 2 Site of malignant obstruction in the 56 patients

Site of obstruction	No of patients
Trachea	20
Right bronchial tree	10
Left bronchial tree	12
Both main bronchi	3
Trachea and left main bronchus	4
Trachea and right main bronchus	3
Trachea and both main bronchi	6

therapy, chemotherapy or surgery (table 1), and the remainder (23 patients) were undergoing stent insertion as a primary procedure. The sites of obstruction within the tracheo-bronchial tree are shown in table 2.

The 56 patients were treated over a three year period. The stents used (see below) are available in a range of widths and lengths. In this study we used the following sizes: 20 mm (width) \times 25 mm (length), 20 mm \times 50 mm, 30 mm \times 25 mm, and 30 mm \times 50 mm. In general the 20 mm width stents were used for obstruction in the main bronchi and 30 mm stents for obstruction in the trachea.

Response to treatment was firstly assessed by the patient's account of their symptoms (using a visual analogue score for breathing and another for well being). The Medical Research Council (MRC) score of breathlessness³ and the Karnofsky index⁴ were then completed by a doctor. Secondly, the results of lung function studies before and after stenting were recorded including forced expiratory volume in one second (FEV₁), forced vital capacity (FVC), and peak expiratory flow rate (PEFR) measured on a Jaeger Masterlab system. Arterial blood gas tensions were also measured before and after stenting. However, not all of the pre-stenting assessments could be completed in some patients because of extreme breathlessness or where the stenting was carried out as an emergency when the facilities were not available. Where measurements were able to be carried out the pre-stenting values were obtained within the preceding 24 hours (or less), and the post-stenting values were obtained up to 72 hours after stenting. The visual analogue scores of breathlessness and well being consist of a 100 mm analogue scale.⁵ The ends of the scale are marked "very, very breathless" and "not at all breathless" and "very, very ill" and "very, very well", respectively. The patients placed a mark on the 100 mm scale to indicate how they felt at the time of each assessment. A score of 0 mm was the worst possible and 100 mm the best.

The results were analysed using the Student's *t* test for paired samples on Minitab statistical software. A *p* value of 0.05 was considered significant.

Each patient received our standard regimen of intravenous sedation with droperidol and fentanyl (neuraleptanalgesia), a transtracheal injection of 5% cocaine, and spraying of the pharynx with topical xylocaine. All patients received supplementary oxygen via nasal cannulae (6 l/min), and oxygen saturation was monitored using an oximeter attached via a finger probe.

TECHNIQUE

The fiberoptic bronchoscope was passed through the mouth via a gum shield and positioned above the obstructing lesion in the trachea or main bronchus. A flexible guide wire (Teflon coated, 260 cm \times 0.035"; Cordis Corporation, Miami, Florida, USA) was then inserted through the biopsy channel of the bronchoscope and pushed beyond the malignant narrowing. The bronchoscope was then removed whilst threading the wire through the



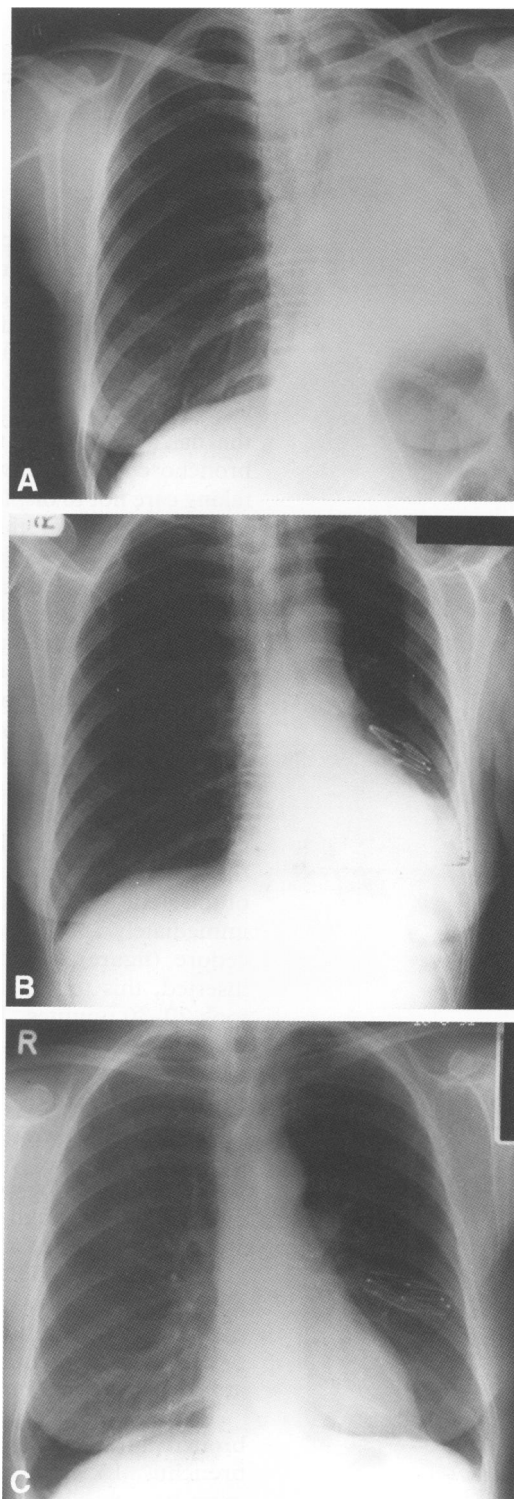

Chest radiographs taken (A) before stenting showing the collapse of the left lung secondary to oesophageal carcinoma, (B) immediately after insertion of two 20 mm \times 50 mm and one 20 mm \times 25 mm stents, and (C) 24 hours after stenting showing complete re-expansion of the left lung.

Table 3 Comparison of mean (SD) values for spirometric parameters, PEFR, and arterial blood gases before and after stenting in all 33 patients, in those with tumours involving the trachea only (n=16) and the main bronchi (n=17)

	Before stenting	After stenting	p value	Increase	95% CI
All patients (n=33)					
FEV ₁ (l)	1.13 (0.41)	1.38 (0.57)	0.001	0.25 (0.4)	0.11 to 0.39
FVC (l)	1.96 (0.7)	2.15 (0.76)	<0.05	0.19 (0.48)	0.02 to 0.35
PEFR (l/min)	134 (12)	158 (14)	0.05	24 (65)	0 to 48
Pao ₂ (kPa)	8.81 (2.7)	10.24 (3.14)	<0.05	1.43 (3.2)	0.16 to 2.69
Paco ₂ (kPa)	5.33 (1.0)	5.4 (1.2)	NS	0.06 (0.8)	-0.25 to 0.36
pH	7.45 (0.03)	7.37 (0.43)	NS	0.09 (0.4)	-0.08 to 0.26
Tracheal tumours (n=16)					
FEV ₁ (l)	1.2 (0.5)	1.53 (0.72)	<0.01	0.4 (0.5)	0.13 to 0.67
FVC (l)	2.19 (0.8)	2.38 (0.94)	NS	0.19 (0.63)	-0.15 to 0.53
PEFR (l/min)	124 (63)	173 (96)	0.02	49 (75)	9 to 89
Pao ₂ (kPa)	8.47 (2.1)	11.1 (3.65)	0.005	2.61 (3.0)	0.93 to 4.3
Bronchial tumours (n=17)					
FEV ₁ (l)	1.06 (0.32)	1.18 (0.25)	NS	0.11 (0.22)	0 to 0.22
FVC (l)	1.75 (0.47)	1.93 (0.49)	0.02	0.18 (0.29)	0.03 to 0.33
PEFR (l/min)	146 (62)	142 (44)	NS	4.3 (36)	-25 to 16

FEV₁=forced expiratory volume in one second; FVC=forced vital capacity; PEFR=peak expiratory flow rate; Pao₂, Paco₂=arterial oxygen and carbon dioxide tensions; NS=not significant.

suction channel to ensure the wire was left in position in the tracheobronchial tree. The bronchoscope was then reinserted through the mouth and positioned just above the vocal cords. The stent loading catheter (Gianturco Z stent 11.0 French, 90 cm radio opaque Teflon introducer; William Cook Europe, Denmark) was threaded over the wire and placed beyond the narrowing under the direct vision of the bronchoscopist. The wire was then removed, taking care not to displace the loading catheter. The inner part of the loading catheter was withdrawn and a collapsed stent (Gianturco self-expandable stainless steel Z stent; William Cook Europe, Denmark) was inserted into the proximal end of the loading catheter. This was then pushed to the distal end of the loading catheter using the supplied trocar. Under direct vision through the fiberoptic bronchoscope the stent was pushed out of the loading catheter and expanded as it was released. Initial immediate dilatation is followed by a further gradual increase in diameter of the narrowed airway over the next 24 hours. The position and opening of the stent was checked by a chest radiograph immediately and 24 hours following the procedure (figure). Where multiple stents were inserted, this took place at one sitting which took 20–30 minutes. The degree of bronchial/tracheal obstruction was assessed visually by bronchoscopy.

Results

In most patients the stenting was carried out at one session, although two patients had further stenting carried out at a separate sitting.

Thirty patients (53%) had >90% obstruction of a main bronchus and the remaining 26 had partial obstruction (over 50%) of their trachea or of a main bronchus (or both main bronchi) at bronchoscopic examination.

The stents were placed in the tracheobronchial tree as follows: trachea, 19; left main bronchus, 13; right main bronchus, 10; both main bronchi, 7; trachea and left main bronchus, 6; trachea and right main bronchus, 2; and trachea and both main bronchi, 1. The stents can be overlapped and placed in continuity with each other if the length of tumour is extensive. In this study a total of 117 stents

were inserted (mean two stents per patient, range 1–4). As each introducer and guide wire currently cost £85, and each stent currently costs £250, the average cost per patient in our study was £585 (range £335–1085).

CHEST RADIOGRAPHS

Of the 13 patients with radiological evidence of complete lung collapse, four showed complete re-expansion after stenting (figure) and in the remainder there was some, albeit incomplete, expansion.

LUNG FUNCTION STUDIES

Of all the patients who underwent stenting, complete physiological data are available for 33. For all patients, irrespective of the site of the obstruction or whether stenting was a primary or secondary procedure, the results are shown in table 3. There were significant improvements in the FEV₁ (p=0.001), FVC (p<0.05), PEFR (p=0.05), and Pao₂ (p<0.05). The changes in Paco₂ and pH did not reach a level of significance.

The effect of the tumour site was studied by dividing the patients into those with tumours involving the trachea (n=32) and those with involvement of the main bronchi alone (n=24). In those with tracheal tumours (n=16 with complete data) the improvement in FEV₁ (p<0.01) was greater than in PEFR (p=0.02); there was no significant change in the FVC. The Pao₂ (air) increased by a mean of 2.61 kPa (p=0.005). In contrast, in patients with tumours involving the main bronchi alone (n=17) the FVC increased significantly (p=0.02), but there was no significant change in the PEFR, FEV₁ or Pao₂.

We also compared the lung function in those patients who underwent stenting as a primary procedure for their underlying cancer with the group of patients in whom previous therapy had been carried out at some time in the past (table 4). The patients undergoing stenting as a primary procedure in whom complete physiological data were available (n=13) showed a significant increase in FEV₁ (p<0.01) and FVC (p<0.01). In those patients in whom stenting was carried out as a secondary pro-

Table 4 Comparison of mean values for spirometric parameters and PEFR in patients undergoing stenting as a primary procedure (n=13) and as a secondary procedure (n=20)

	Before stenting	After stenting	p value	Increase	95% CI
Primary procedure:					
FEV ₁ (l)	1.02 (0.42)	1.4 (0.64)	<0.01	0.38 (0.43)	0.12 to 0.64
FVC (l)	2.09 (0.89)	2.35 (0.92)	<0.01	0.26 (0.3)	0.08 to 0.44
PEFR (l/min)	97 (47)	134 (77)	NS	37 (66)	-4.6 to 79
Secondary procedure:					
FEV ₁ (l)	1.2 (0.4)	1.37 (0.53)	NS	0.17 (0.38)	-0.01 to 0.34
FVC (l)	1.88 (0.55)	2.02 (0.63)	NS	0.14 (0.57)	-0.13 to 0.4
PEFR (l/min)	159 (60)	175 (74)	NS	15 (65)	-17 to 48

FEV₁ = forced expiratory volume in one second; FVC = forced vital capacity; PEFR = peak expiratory flow rate.

Table 5 Comparison of mean values for MRC, Karnofsky, and visual analogue scores before and after stenting in 11 patients

	Before stenting	After stenting	p value	Increase	95% CI
MRC	5 (0)	4 (1)	0.02	0.8 (1)	0.16 to 1.5
Karnofsky	29.1 (11.4)	51.8 (21.4)	0.002	22.7 (18)	10.7 to 34.8
VAS (B)	40 (23)	63 (22)	<0.05	23.2 (30.7)	2.56 to 43.8
VAS (W)	51 (23)	65 (25)	<0.05	14 (18)	2.18 to 26

VAS (B) = visual analogue score (breathing); VAS (W) = visual analogue score (walking).

cedure (n=20) none of the mean measured physiological parameters changed significantly.

The proportion of patients who achieved a change of 0.21 (or greater) in the FEV₁ and FVC in the primary and secondary groups was also assessed. In the primary group this level of improvement was seen in 24% for FVC and 21% for FEV₁. In the secondary group it was 30% for both FVC and FEV₁. When the difference in the proportions was tested by the χ^2 test it was found not to be significant.

PATIENT ORIENTATED MEASURES

Of the 56 patients who underwent stenting 11 had complete data on patient orientated measures. The MRC (p=0.02), Karnofsky (p=0.002), and visual analogue scores for walking (p<0.05) and breathing (p<0.05) all changed significantly from the levels before stenting (table 5).

COMPLICATIONS

Four patients died within 24 hours of undergoing stenting; two had undergone a pneumonectomy in the past (one of whom developed a 30% contralateral pneumothorax treated by insertion of an intercostal drain), a third had a complete collapse of one lung, and the fourth had poor lung function before the procedure with an FEV₁ of 25% predicted. This patient had six perioperative respiratory arrests from which she had been successfully resuscitated. She was then transferred to another hospital for radiotherapy and died after transfer. Two patients had acute myocardial infarction recorded as the cause of death although no necropsy was carried out.

One patient developed a chest infection within 48 hours that was treated with appropriate antibiotics; one had a 5% ipsilateral pneumothorax, and another had a hydro-pneumothorax, both of which were treated conservatively with recovery.

FOLLOW UP AND SURVIVAL

The median length of hospital stay was five days (range 1–24 days), although in several patients the stay was prolonged so that they could receive further treatment or because of unfavourable social circumstances. Sixteen patients went on to receive radiotherapy and seven chemotherapy. Of the 56 patients stented, five are alive after a mean of 207 days (range 135–274) and 51 have died with a mean survival of 77 days (range 1–477).

Discussion

There are now a number of treatment options available for the relief of distressing breathlessness due to major airway compression from inoperable carcinomas. These include endoscopic surgery,⁶ cryotherapy,⁷ laser photoresection,⁸ and the insertion of silastic⁹ or self-expanding metal stents.^{1,2} All are usually undertaken via a rigid bronchoscope using general anaesthesia, thereby limiting their application to centres where these facilities are available.

The results presented here demonstrate that self-expanding metal stents can be inserted under local anaesthesia using the direct vision afforded by a fiberoptic bronchoscope. In our view this could be carried out in any centre where fiberoptic bronchoscopy is available. However, facilities to transfer a patient to a centre offering rigid bronchoscopy should be available in case patients cannot tolerate a fiberoptic bronchoscopy. Rigid bronchoscopy is also indicated for the removal of stents that have been positioned incorrectly. As reported previously,¹⁰ these stents can be removed up to two weeks after their insertion using rigid bronchoscopy forceps. Thereafter, the stent is covered with tracheobronchial mucosa and, indeed, may not be visible endoscopically after a few months.

In our series stenting was carried out either as a primary palliative procedure or secondary after other therapies. Equally it could be used

as stand alone therapy or combined with a series of other palliative treatments. For patients treated before external or endobronchial radiotherapy, stenting provides protection of the airway and thereby may reduce the risk of sudden death due to complete airway obstruction as a result of post-irradiation oedema.¹¹ This technique has two other potential advantages when compared with other palliative endoscopic procedures for inoperable tracheobronchial cancer. The first is that the insertion of the stent often results in an immediate improvement in the patient's breathlessness and/or stridor. This improvement occurs in cases with either intraluminal or extraluminal compression, or both, in contrast to laser photoresection or cryotherapy which is only of value with intraluminal tumours. Secondly, the radio-opaque metal stents can act as markers for planning of such radiotherapy.

In the previous case report on the use of self-expanding metal stents inserted in a patient with a fiberoptic bronchoscope¹² no details of objective measurements of improvement were given. In the 33 patients reported here in whom measurements were made both before and after stenting, significant improvement was seen in mean FVC, FEV₁, PEFR, and PaO₂ following stent insertion. The use of the Karnofsky and MRC scores for performance status and degree of breathlessness in 11 patients also demonstrated a response which paralleled the subjective clinical impression shown by the improved visual analogue scores after stenting.

We thank all of the consultant colleagues in the Mersey region and North Wales who have referred patients to The Cardiothoracic Centre, Liverpool for stenting – namely, CC Evans and A Morris (Royal Liverpool University Hospital); T Baker (Wrexham Maelor Hospital); G Benfield (Ysbyty Gwynedd, Bangor); P Calverley, J Earis, P Davies, M Pearson, D Cave-Bigley and J Mercer (Aintree Hospital); I Casson, P Choudhury, A Ellis and B Walker (Broadgreen Hospital); B Cottier and J Littler (Clatterbridge Centre for Oncology); R Donnelly, J Drakeley and A Soorae (The Cardiothoracic Centre, Liverpool); D Graham (Whiston Hospital); I Keeping (Countess of Chester Hospital); D Lawrence (Wirral Hospital); B Linaker (Warrington Hospital); M Serlin (Southport Hospital), and J Williams (Halton Hospital).

- 1 Simmonds AK, Irving JD, Clarke SW, Dick R. Use of expandable metal stents in the treatment of bronchial obstruction. *Thorax* 1989;44:680-1.
- 2 George PJM, Irving JD, Mantell BS, Rudd RM. Covered expandable metal stent for recurrent tracheal obstruction. *Lancet* 1990;335:582-4.
- 3 Medical Research Council. Questionnaire on respiratory symptoms. Medical Research Council, 1966.
- 4 Karnofsky DA, Burchenal JH. The clinical evaluation of chemotherapeutic agents in cancer. In: *Evaluation of chemotherapeutic agents*. New York: Columbia University Press, 1948.
- 5 Aitkin RCB. Measurement of feelings using visual analogue scales. *Proc R Soc Med* 1969;62:989-93.
- 6 Grillo HC. Management of tracheal tumours. *Am J Surg* 1982;143:697-700.
- 7 Maiwand MO. Cryotherapy for advanced carcinoma of the trachea and bronchi. *BMJ* 1986;293:181-2.
- 8 Dumon JF, Reboud E, Garbe L, Aucomte F, Meric B. Treatment of tracheobronchial lesions by laser photoresection. *Chest* 1982;81:278-84.
- 9 Westaby J, Jackson JW, Pearson FG. A bifurcated silicone rubber stent for relief of tracheobronchial obstruction. *J Thorac Cardiovasc Surg* 1982;83:414-7.
- 10 Donnelly RJ, Hind CRK. Expandable metal stents for tracheal obstruction: permanent or temporary? A cautionary tale. *Thorax* 1992;47:757-8.
- 11 Hetzel MR. Treatment of tracheal tumours. In: Brewis RAL, Gibson GJ, Geddes DM, eds. *Respiratory Medicine*. London: Bailliere Tindall, 1990:828.
- 12 Coolen D, Slabbynck H, Galdermans D, Van Schaardenburg C, Mortelmans LL. Insertion of a self-expandable endotracheal metal stent using topical anaesthesia and a fiberoptic bronchoscope: a comfortable way to offer palliation. *Thorax* 1994;49:87-8.