

Megalocornea-mental retardation syndrome: report of a new case

Ingeborg Barišić, Ivo Ligutić, Ljiljana Zergollern

Abstract

Megalocornea-mental retardation syndrome (MMR) is a rare autosomal recessive disorder presenting with megalocornea, mental and motor retardation, hypotonia, seizures, short stature, and characteristic dysmorphic traits (MIM 249310). We present a new case in order to delineate with more accuracy the typical phenotype.

(*J Med Genet* 1996;33:882-883)

Key words: megalocornea; mental retardation; Neuhäuser syndrome.

The proband is the second child of healthy, non-consanguineous parents. The neonatal period was complicated by convulsions and phenobarbital was introduced.

We examined the patient at the age of 2 years. Her length was 76 cm (-3 SD), weight 8250 g (-3 SD), and OFC 48 cm (50th centile). Dysmorphic traits such as mild frontal bossing, large eyes with a slight antimongoloid slant and small epicanthic folds, depressed nasal base, short philtrum, long upper lip with downward slanting corners, and micrognathia were noted (fig 1). Ophthalmological examination showed megalocornea with corneal diameters of 13 mm without other ocular abnormalities. The heart, lungs, liver, and spleen were normal. Mild joint hyperlaxity and kyphoscoliosis were present. Of slender build and markedly hypotonic, she was not able to stand or walk without support. She had undeveloped speech, stereotypic hand movements, poor appetite, and difficulty in swallowing solid

food. On psychological testing at this time her development was equivalent to 8-9 months.

All laboratory examinations performed were normal. EEG showed slow baseline activity and auditory evoked potentials showed delayed brainstem conduction. On magnetic resonance imaging of the brain, symmetrical delay of myelination in the parieto-occipital regions was observed. The karyotype was 46,XX (prometaphase chromosomes).

Megalocornea-mental retardation syndrome was first reported by Neuhäuser *et al*¹ in 1975. Megalocornea, psychomotor retardation, and hypotonia are considered to be major clinical manifestations of MMR syndrome.² Although descriptions of sporadic cases include discordant findings concerning facial dysmorphic features, some traits such as frontal bossing (83%), antimongoloid eye slant (64%), epicanthus (77%), open mouth appearance (92%), high/narrow palate (60%), and small chin (82%) appear in the majority of reports making the diagnosis in the presence of major diagnostic signs likely. Among central nervous system symptoms, clumsiness and retardation of speech development are particularly often reported (table 1).¹⁻⁴

Various clinical features present in patients reported so far raise questions regarding the variable expressivity as opposed to aetiological heterogeneity of this syndrome. Verloes *et al*⁴ proposed a clinical classification into five subtypes. Our patient has typical features of and bears most similarity to type 1, but does not have iris hypoplasia which is required for inclusion in this group. We think that the variable extent of ocular involvement is probably the expression of the same developmental eye defect and therefore should not be taken as a discriminating criterion for classification. Growth retardation cannot be a discriminative feature for type 2 as proposed, because it is present in about half of the patients belonging in different subgroups.

The number of cases reported so far is, in our opinion, too small to permit reliable classification into clinical or aetiological subgroups. Additional reports are needed to delineate the phenotype allowing perhaps the recognition of specific phenotypic/genotypic subtypes and in this way helping diagnosis and family counselling in this rare condition.

Department of
Medical Genetics,
Children's Hospital
Zagreb, 16 Klaićeva
Street, 10 000 Zagreb,
Croatia
I Barišić
I Ligutić
L Zergollern

Correspondence to:
Dr Barišić.

Received 22 December 1995
Revised version accepted for
publication 18 March 1996

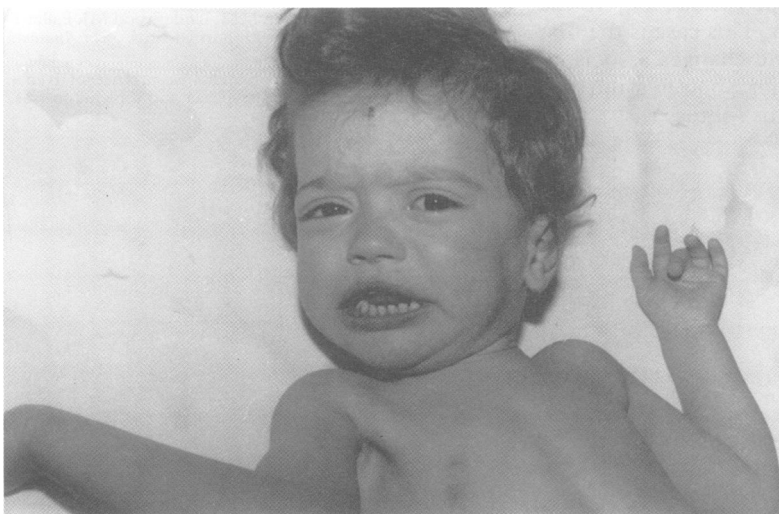

Figure 1 Facial features of the patient with MMR syndrome: antimongoloid eye slant, mild epicanthus, depressed nasal bridge, short philtrum, long upper lip with downward slanting corners, and small mandible.

- 1 Neuhäuser GE, Kaveggia G, France TD, *et al*. Syndrome of mental retardation, seizures, hypotonic cerebral palsy and megalocorneae, recessively inherited. *Z Kinderheilkd* 1975; 120:1-18.
- 2 Santolaya JM, Grijalbo A, Delgado A, *et al*. Additional case of Neuhäuser megalocornea and mental retardation syndrome with congenital hypotonia. *Am J Med Genet* 1992;43:609-11.
- 3 Grønbech-Jensen M. Megalocornea and mental retardation syndrome: a new case. *Am J Med Genet* 1989;32:468-9.

Table 1 Clinical manifestations in patients with MMR syndrome

Clinical manifestations	Patient	Published reports	Total	%
Sex (M:F)	F	13:10	13:11	
Mental retardation	+	23/23	24/24	100
Motor retardation	+	23/23	24/24	100
Short stature	+	9/23	10/24	42
Ocular				
Megalocornea	+	21/23	22/24	92
Iris hypoplasia	-	6/22	6/23	26
Iridodonesis	-	4/22	4/23	17
Refractive error	-	7/15	7/16	44
Other	-	6/21	6/22	27
Neurological				
Hypotonia	+	21/23	22/24	92
Spastic diplegia	-	2/19	2/20	10
Ataxia	-	4/15	4/15	27
Clumsiness	+	8/ 9	9/10	90
Abnormal movements	+	4/11	5/12	42
Seizures/abnormal EEG	+	10/23	11/24	46
Speech development retardation	+	10/10	11/11	100
ADD	-	6/13	6/14	43
Craniofacial				
Microcephaly	-	7/23	7/24	29
Macrocephaly	-	5/23	5/24	21
Frontal bossing	+	14/17	15/18	83
Antimongoloid slant	+	6/10	7/11	64
Hypertelorism/telecanthus	-	7/13	7/14	50
Hypotelorism	-	2/13	2/14	14
Epicanthus	+	9/12	10/13	77
Depressed/broad nasal base	+	9/17	10/18	56
Abnormal auricle	-	7/16	7/17	41
Long upper lip	+	6/14	7/15	47
Mouth open/drooling	+	10/11	11/12	92
High/narrow palate	-	9/14	9/15	60
Small chin/micrognathia	+	13/17	14/17	82
Osteoarticular				
Hyperlaxity of joints	+	7/12	8/13	62
Kyphosis/scoliosis	+	5/14	6/15	40
Genua vara recurvata	-	5/12	5/13	39
Planovalgus/tarsovalgus feet	+	6/14	6/15	40
Other radiographic anomalies	-	6/12	6/13	46

- 4 Verloes A, Journel H, Elmer C, *et al.* Heterogeneity versus variability in megalocornea-mental retardation (MMR) syndromes: report of new cases and delineation of 4 probable types. *Am J Med Genet* 1993;46:132-7.